Sectiones – collum, thorax, abdomen, pelvis

Prof. MUDr. Jiří Ferda, Ph.D.

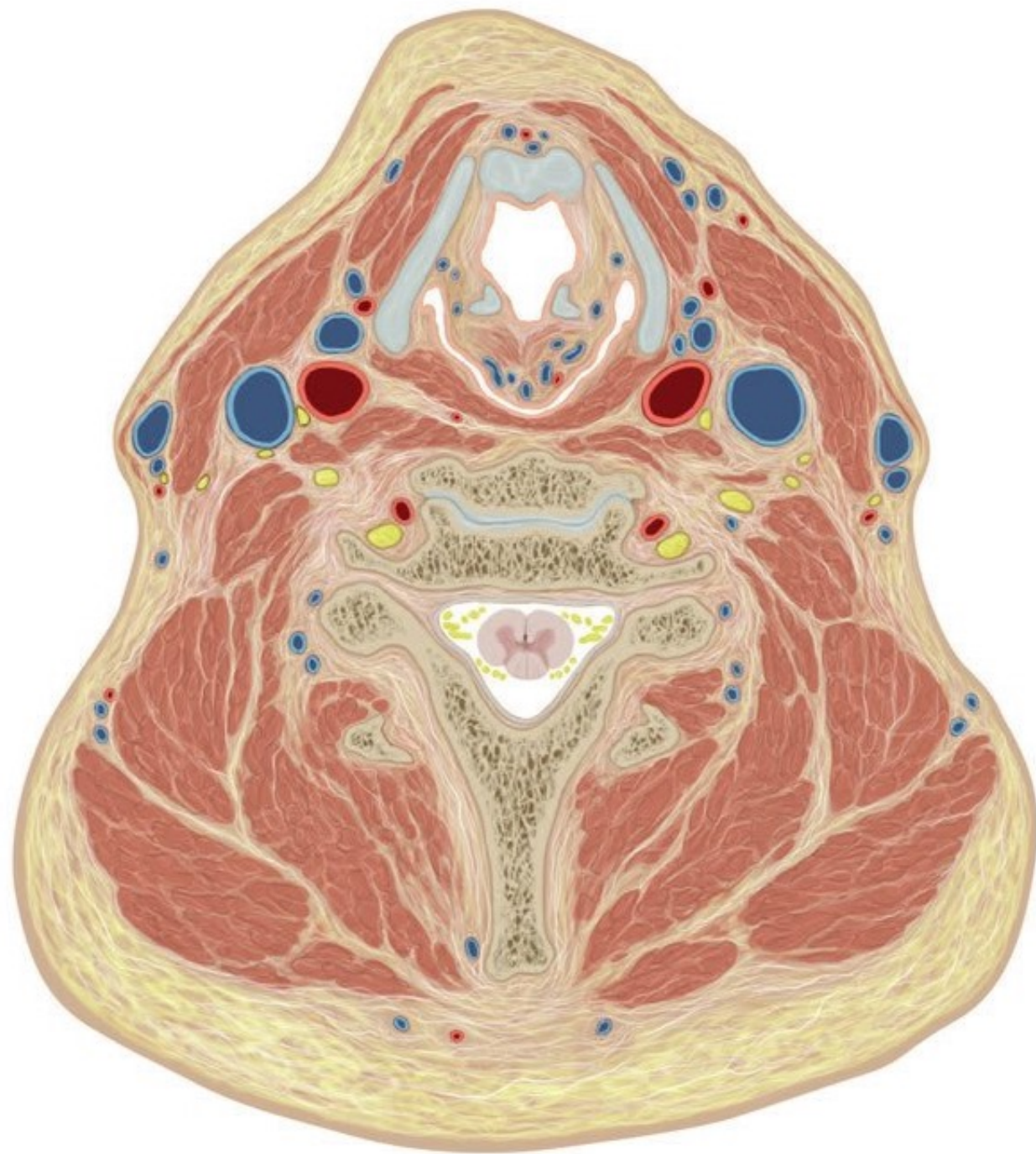

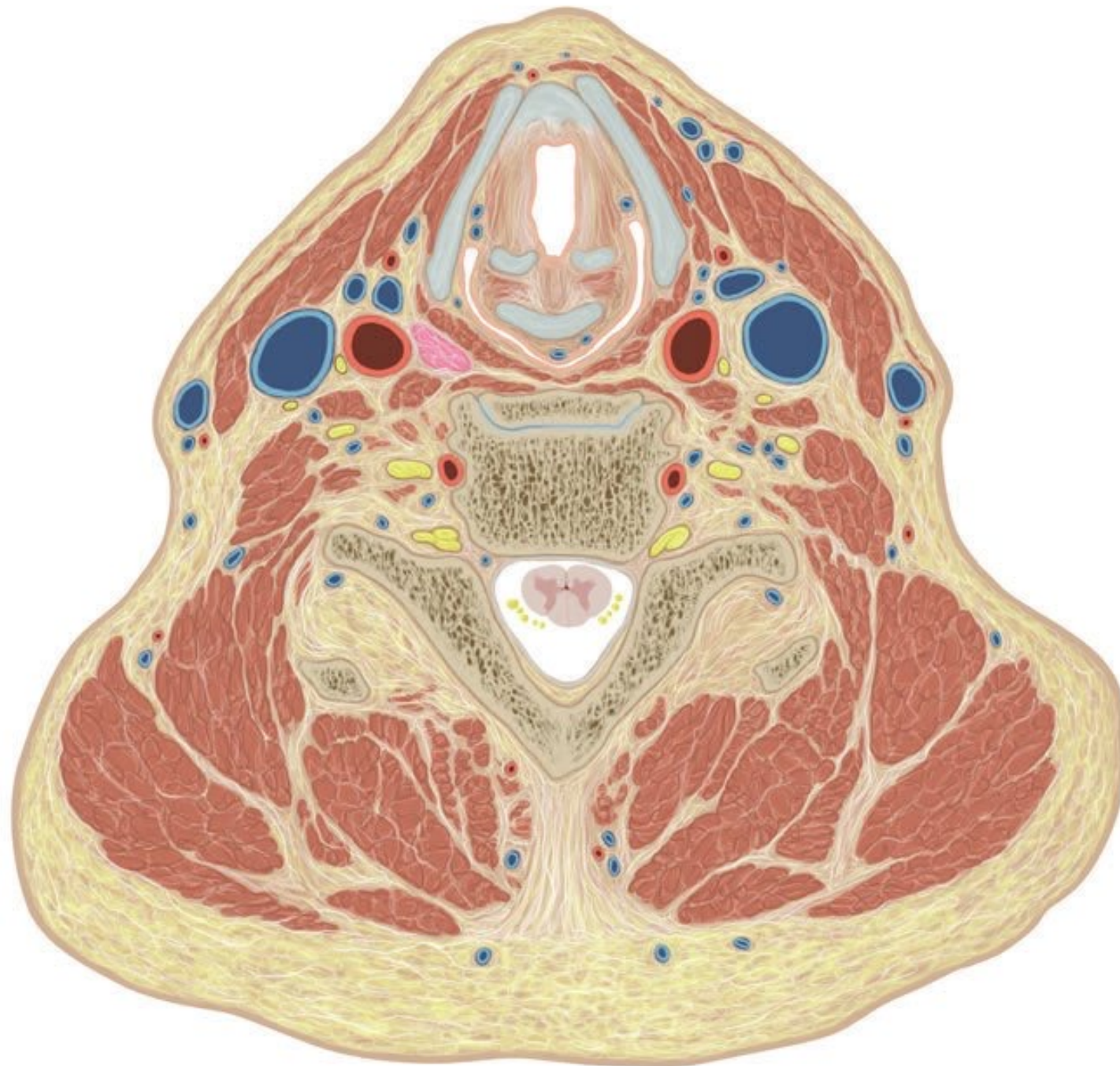

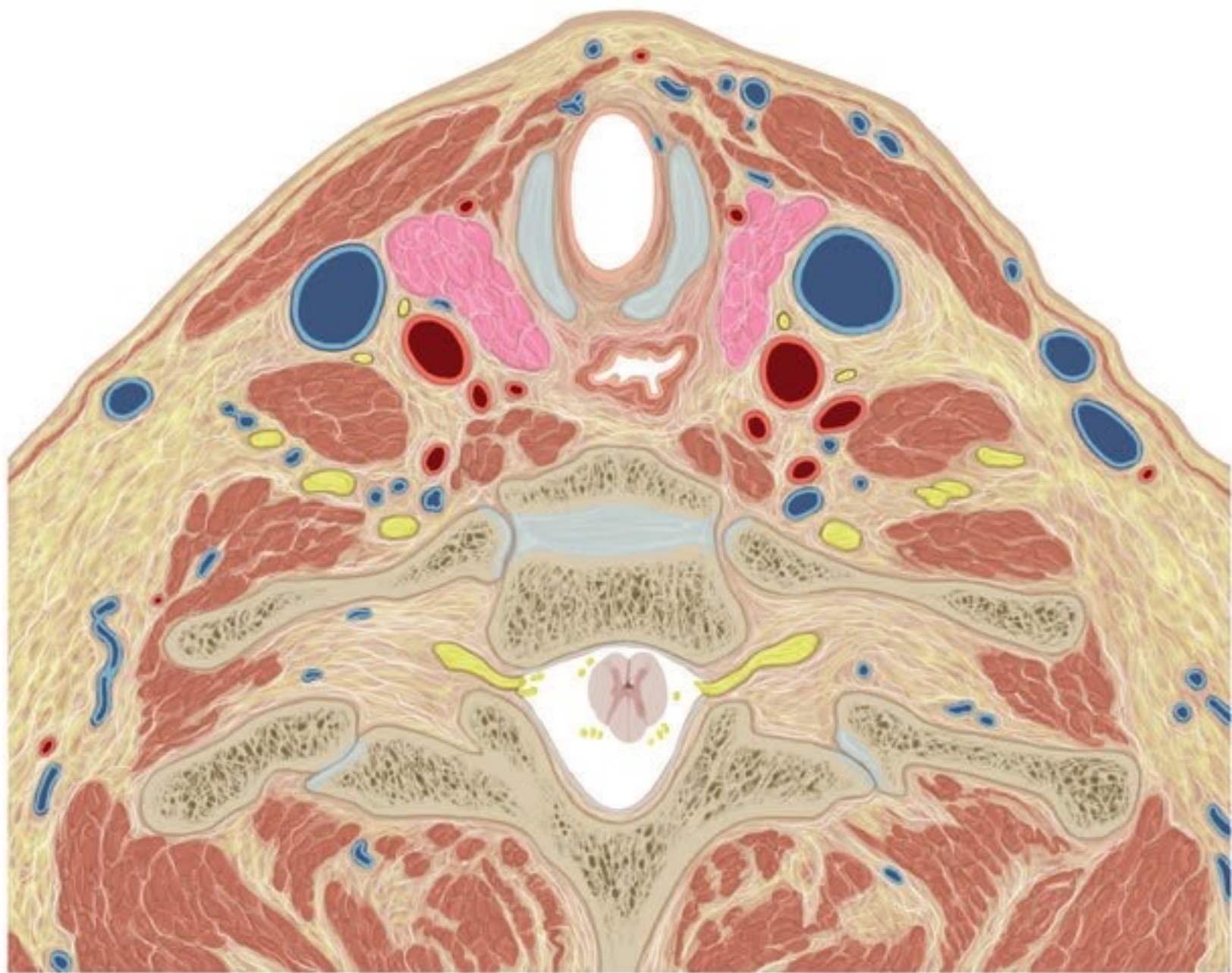

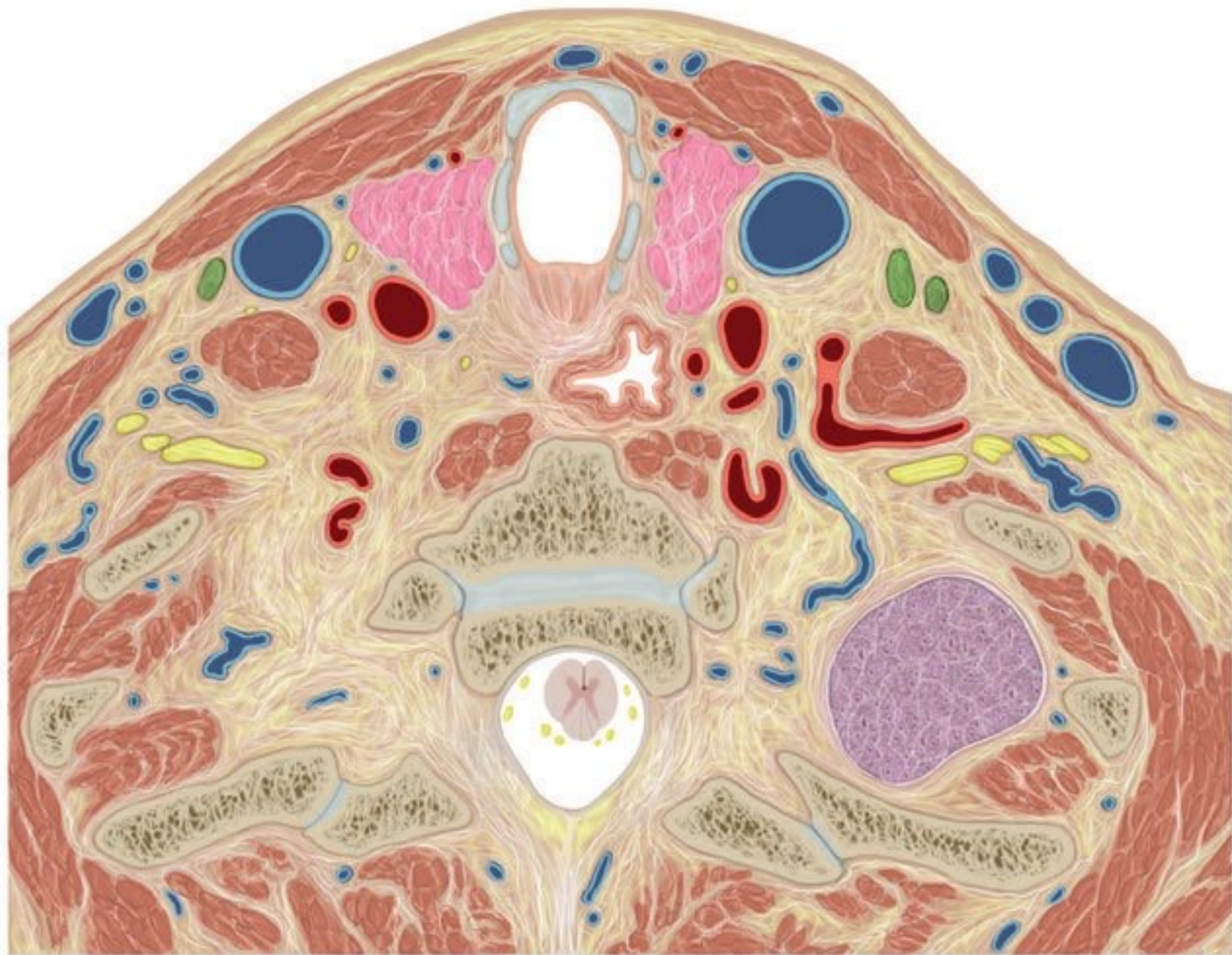

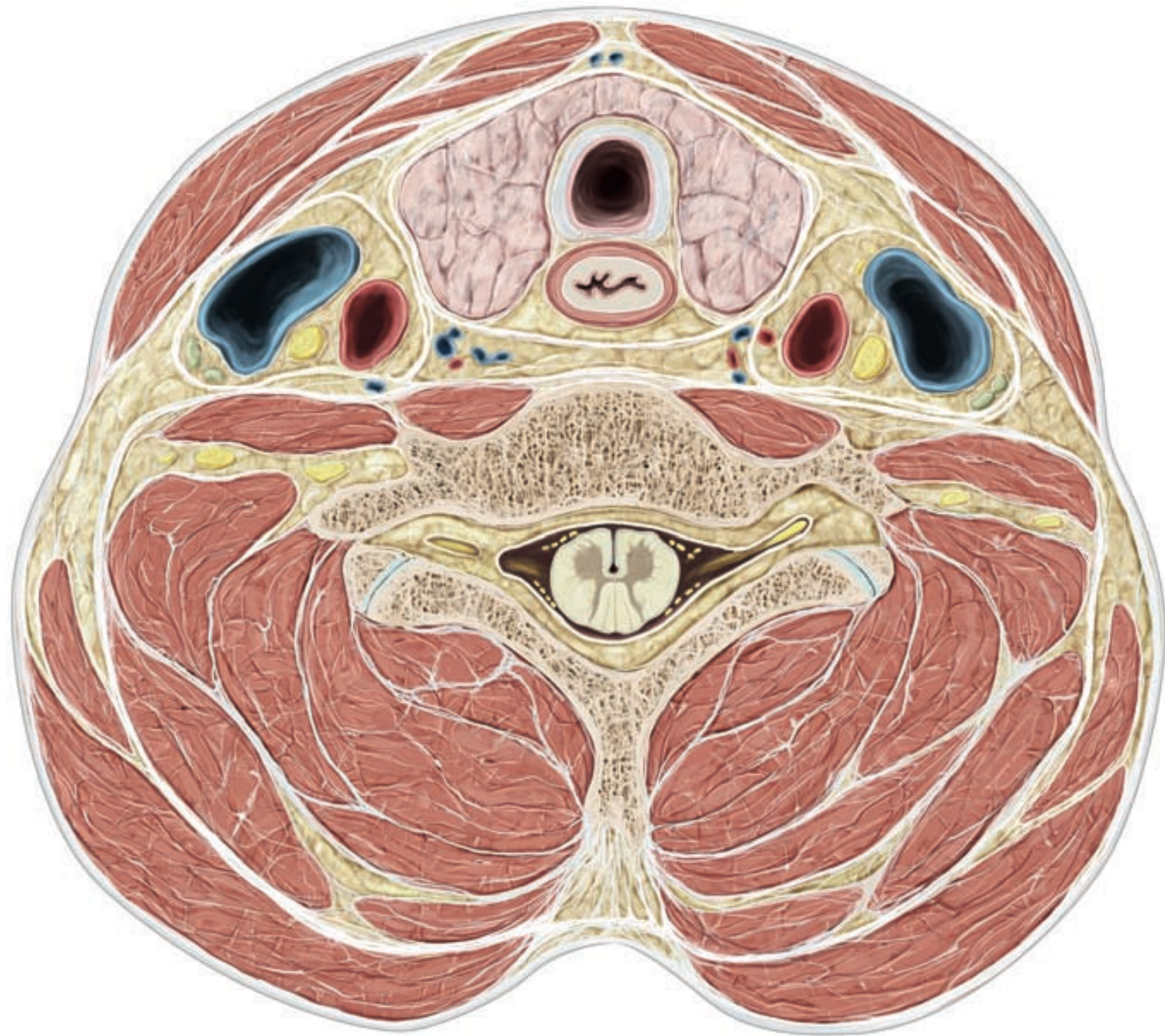

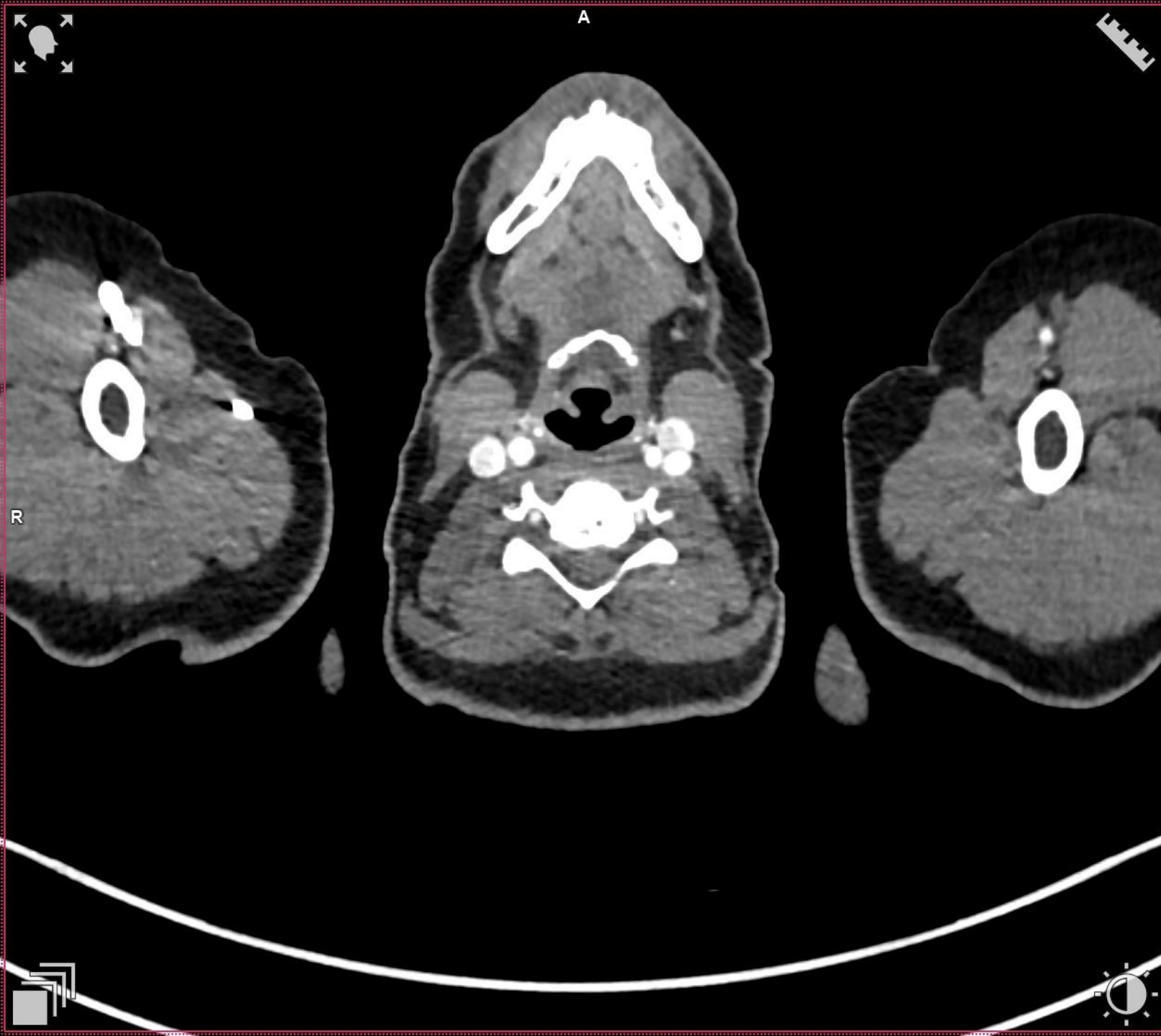

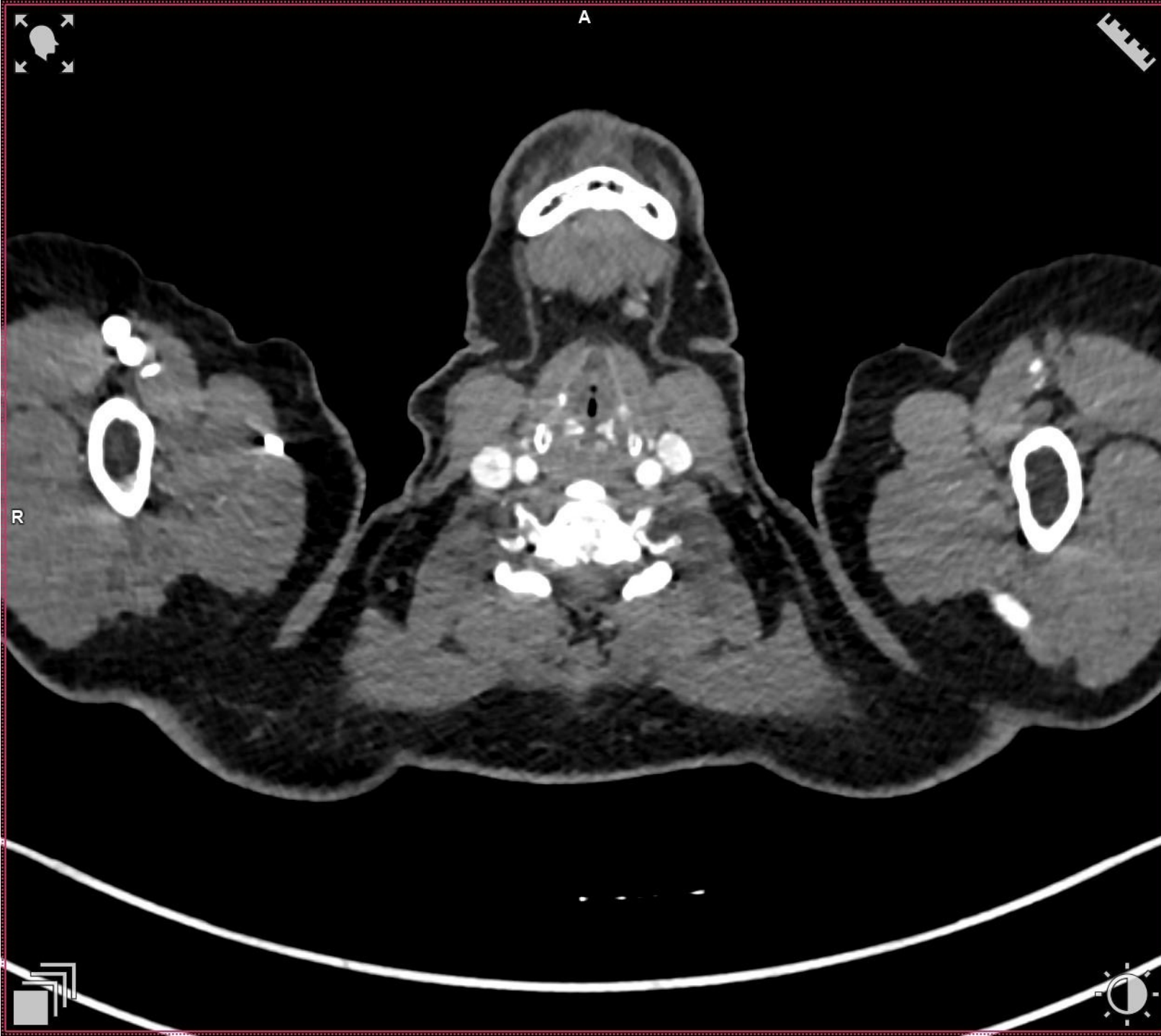

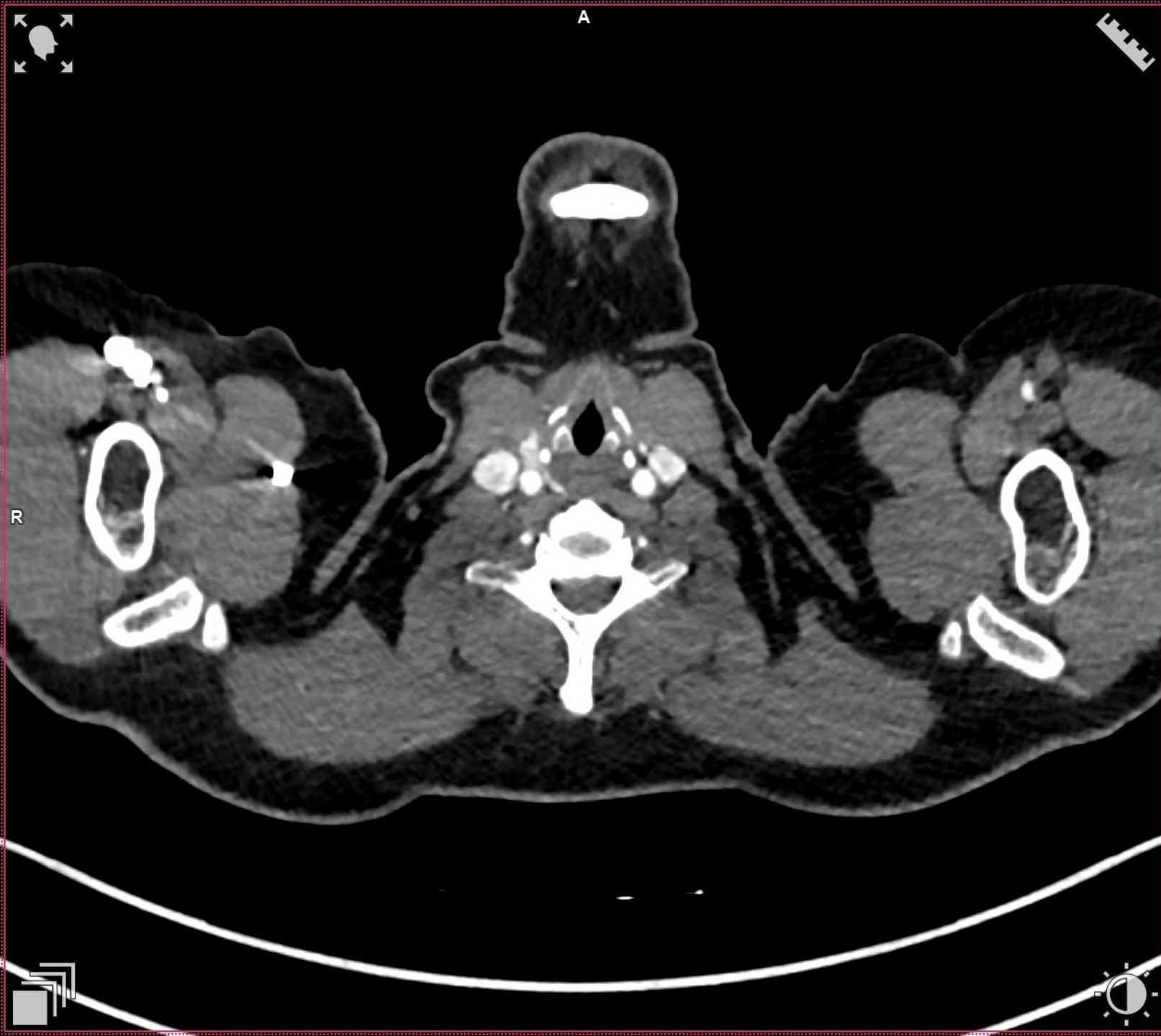

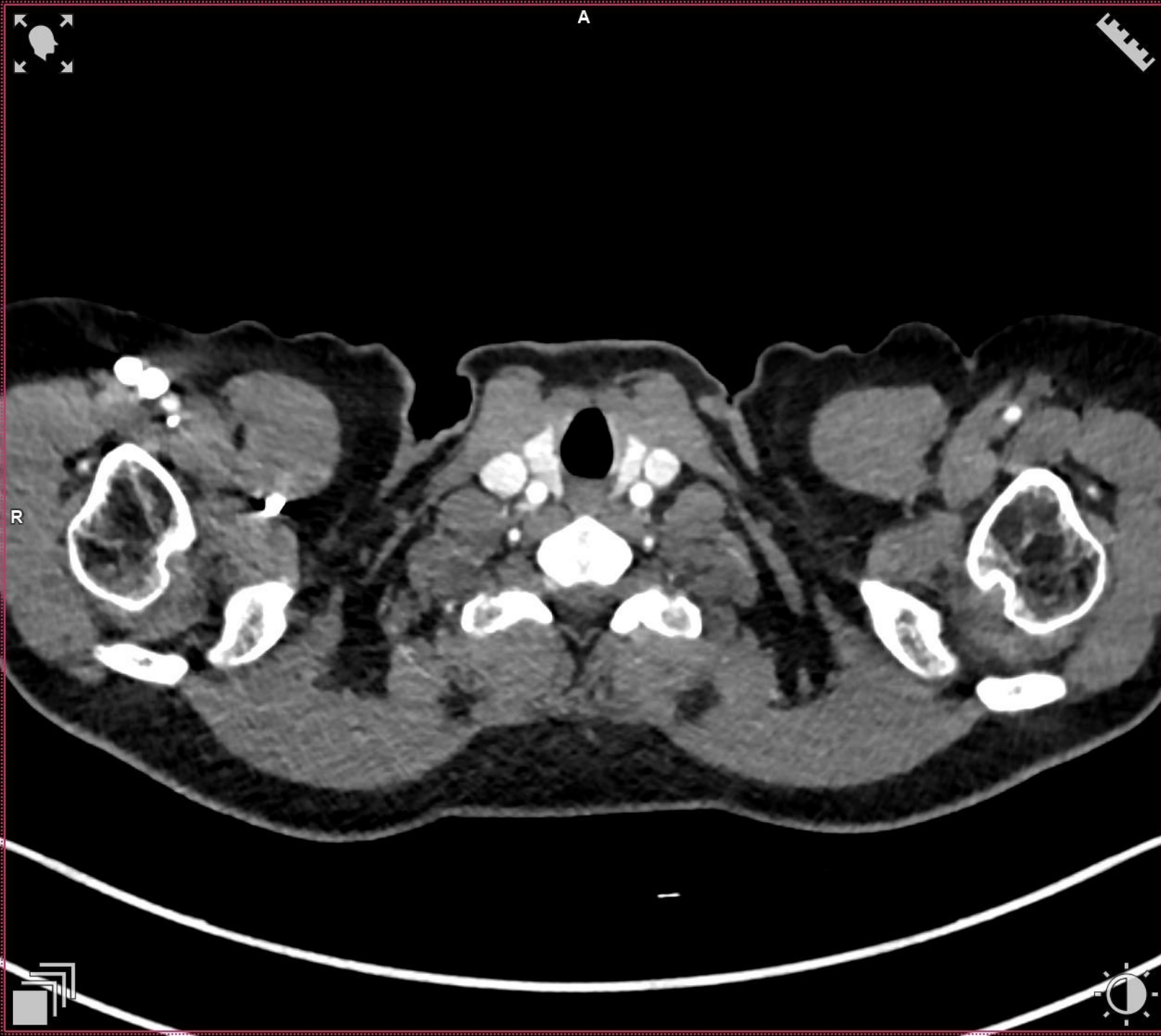

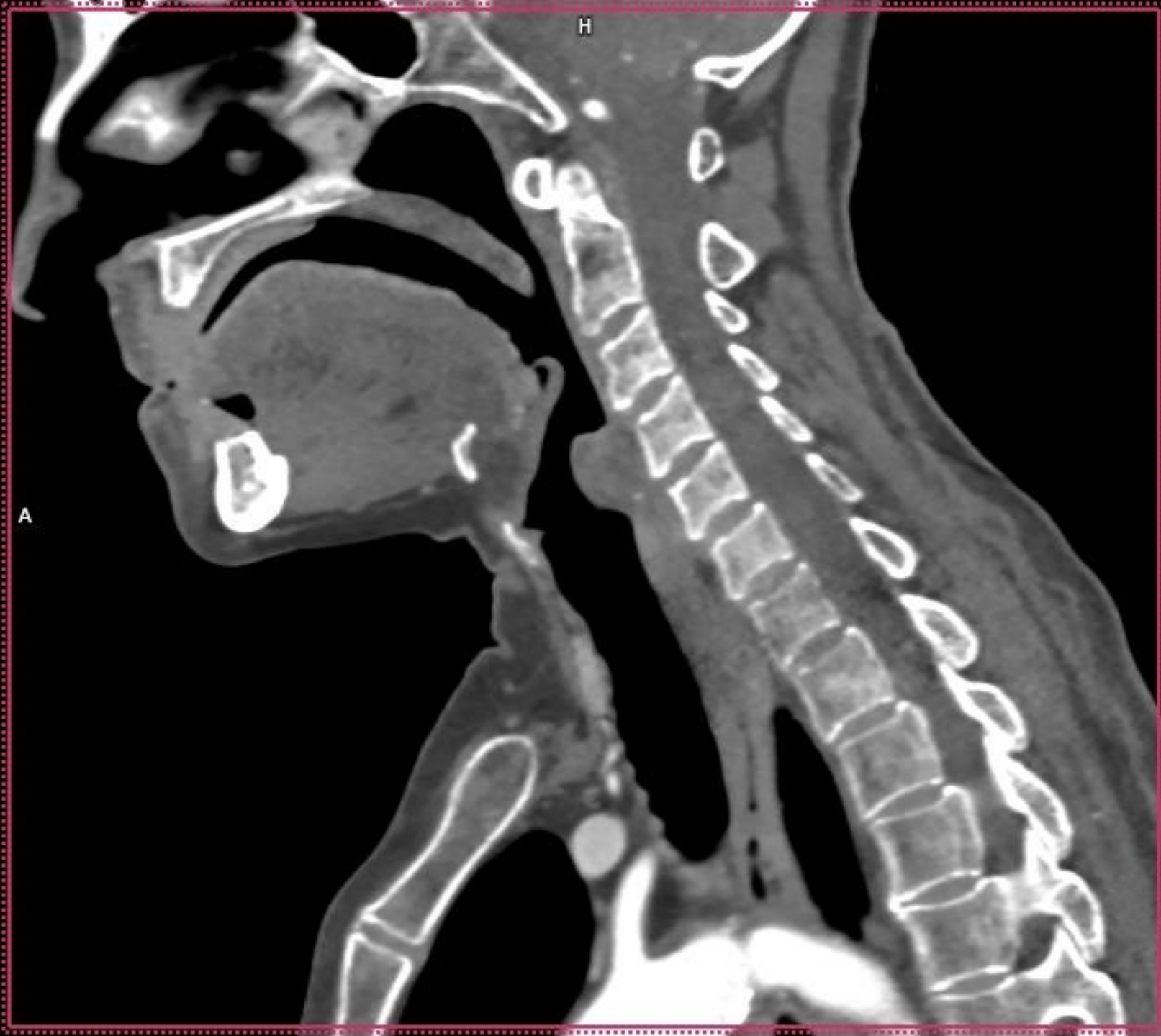

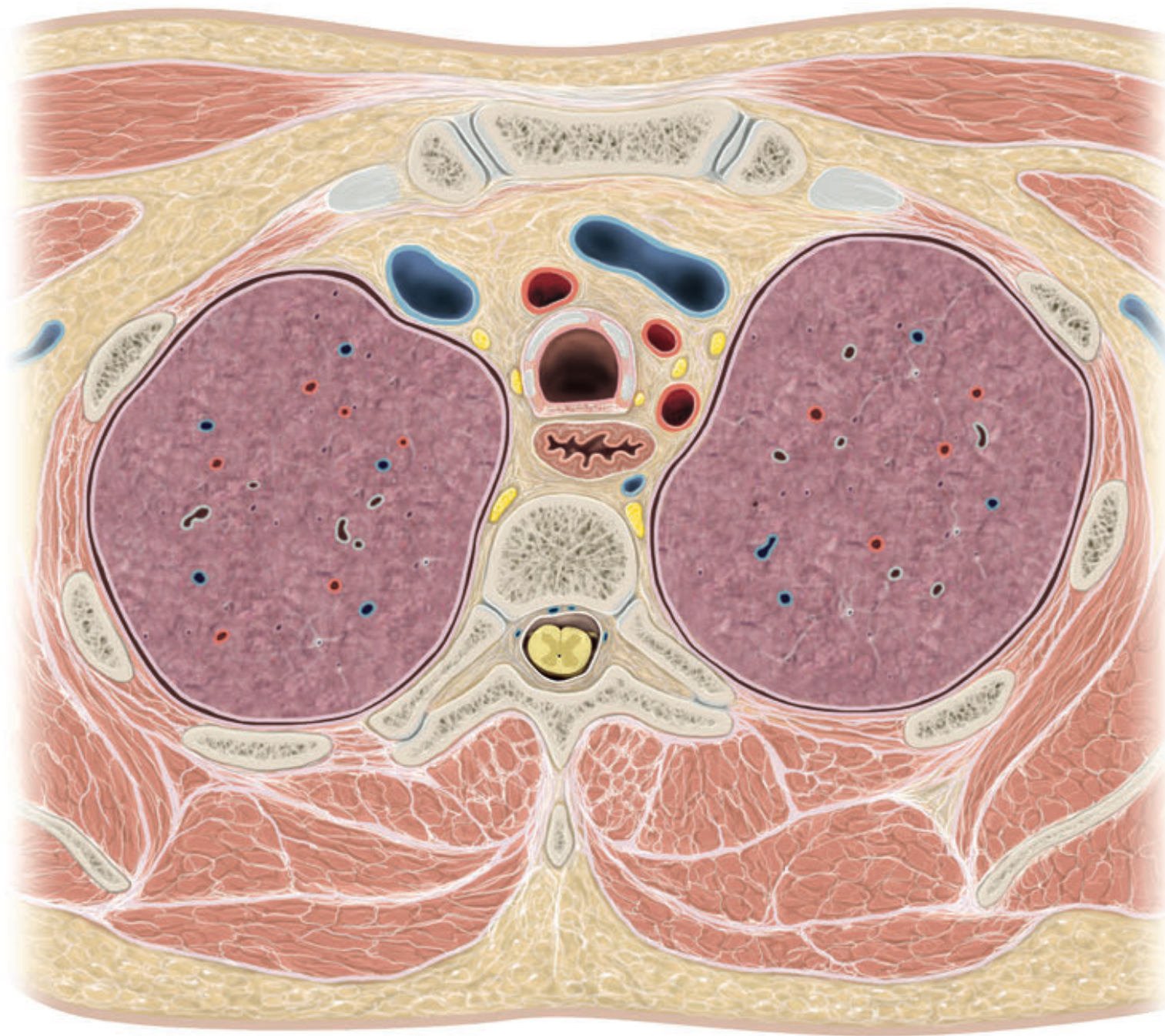

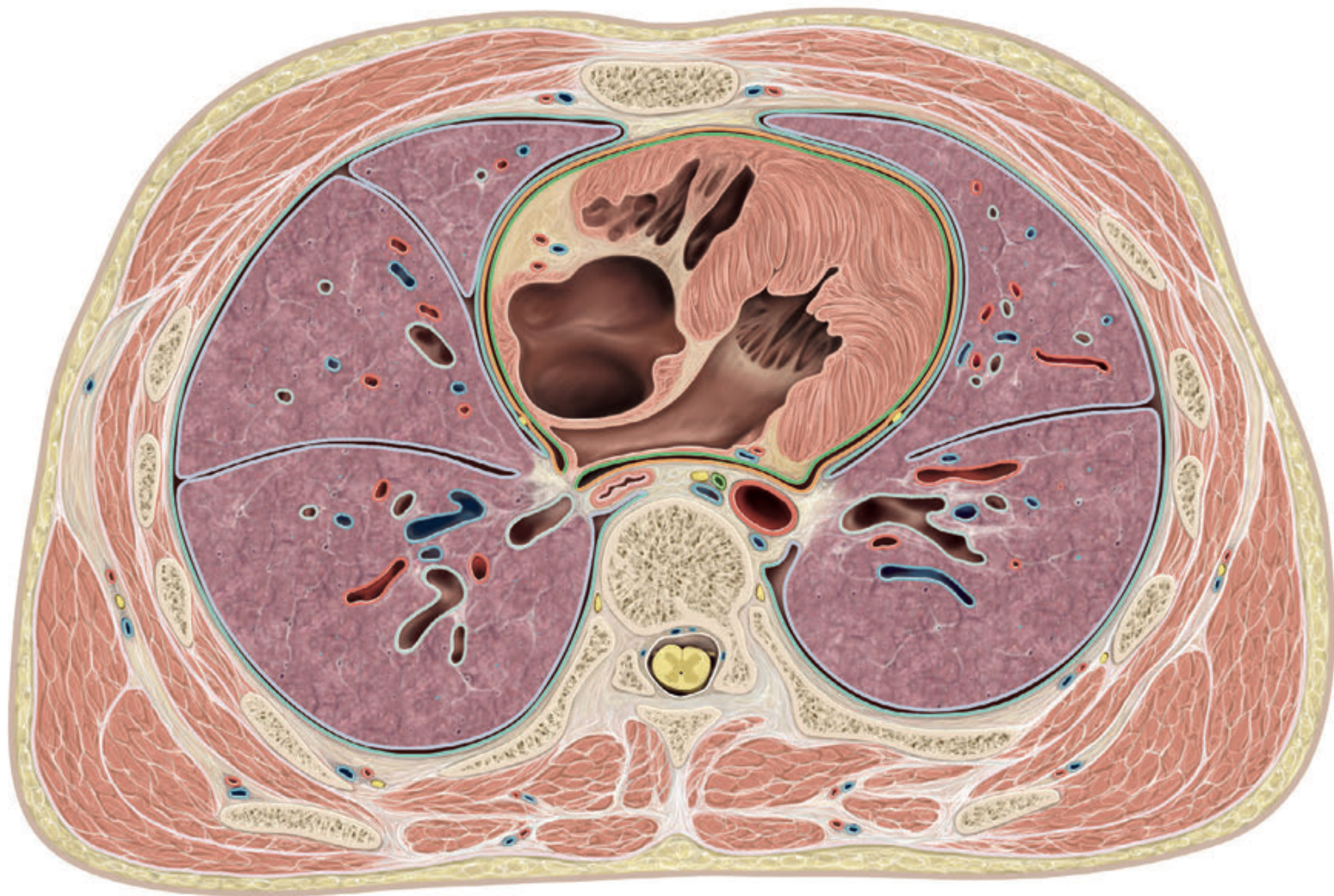

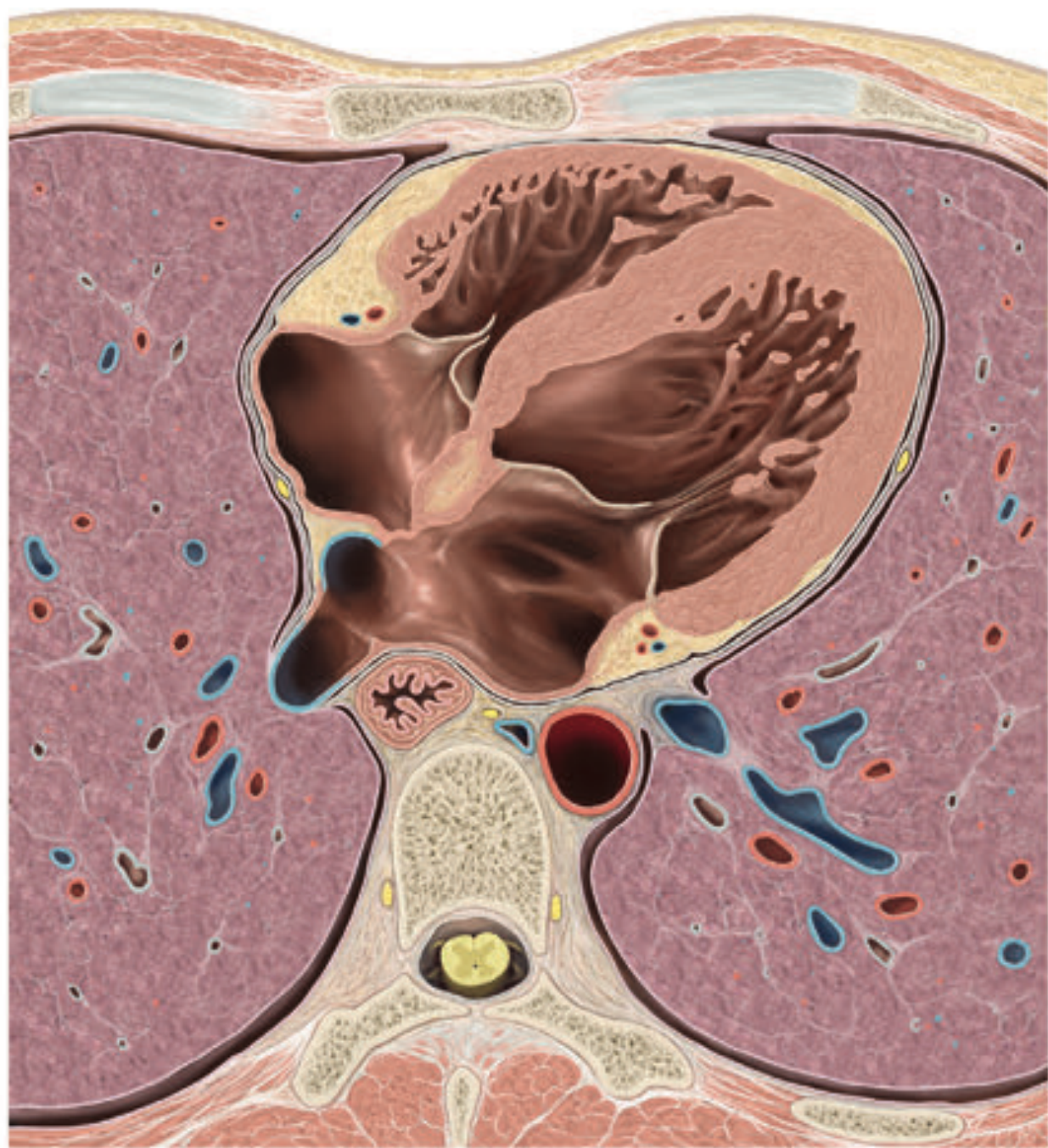

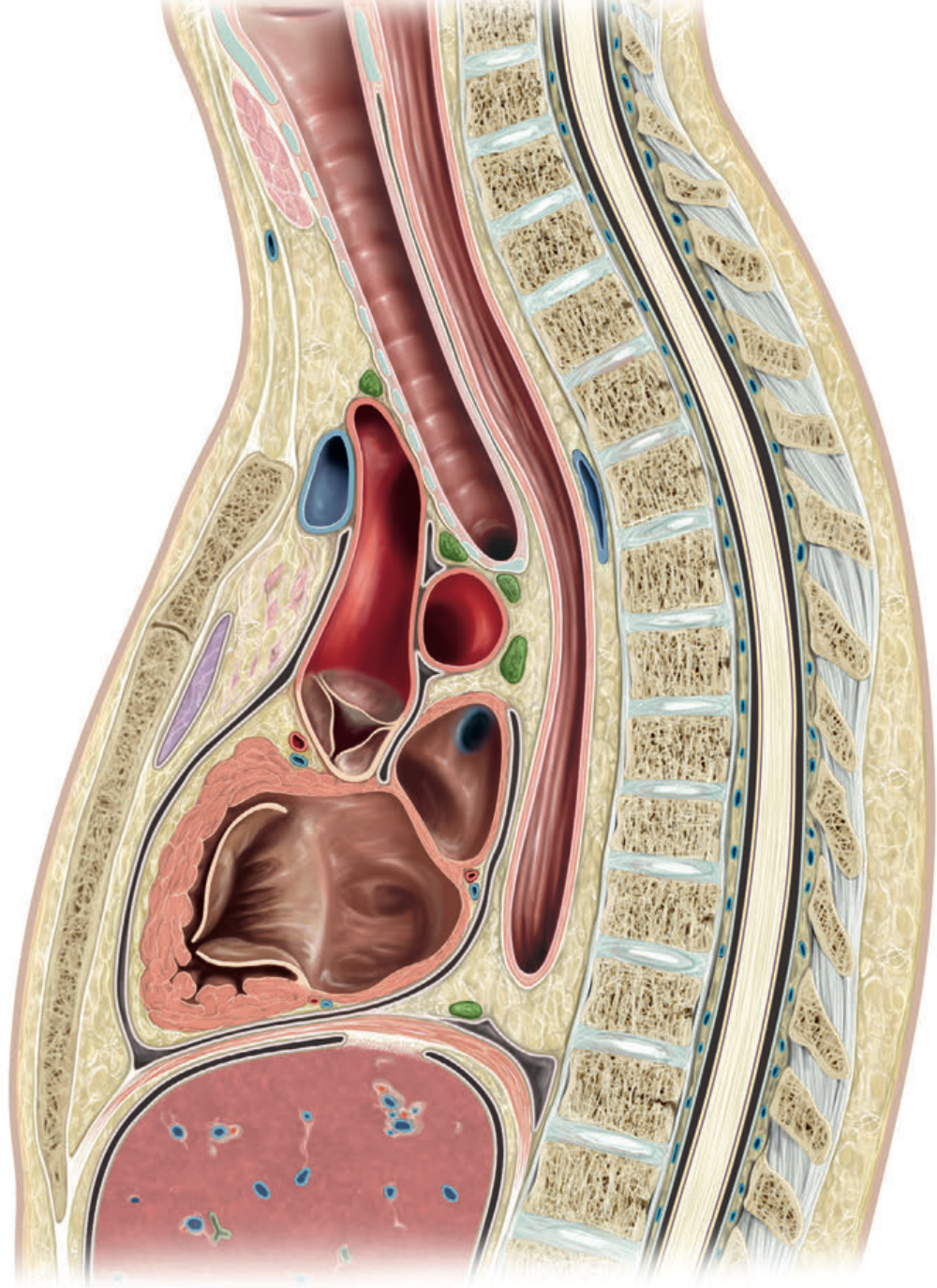

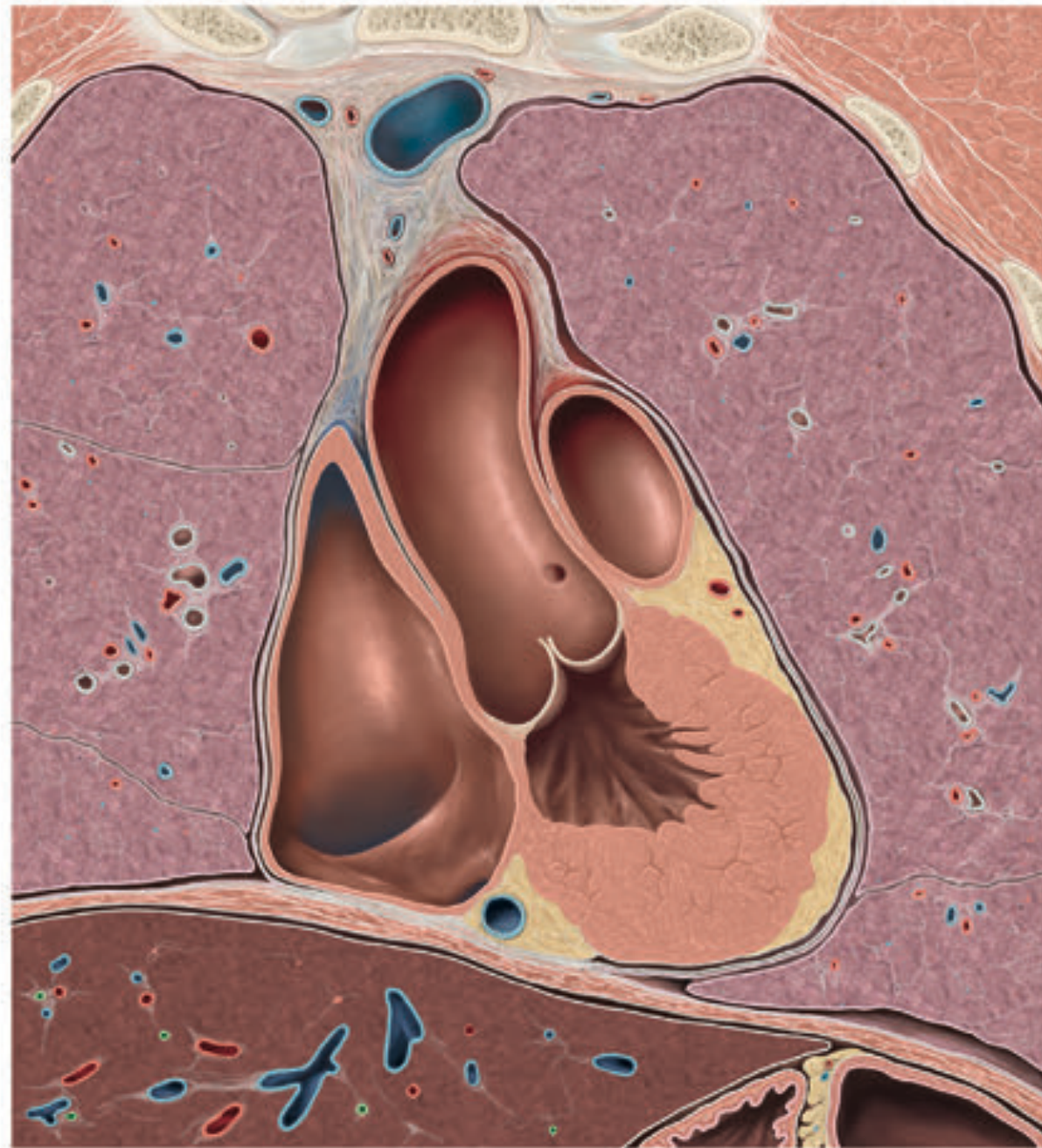

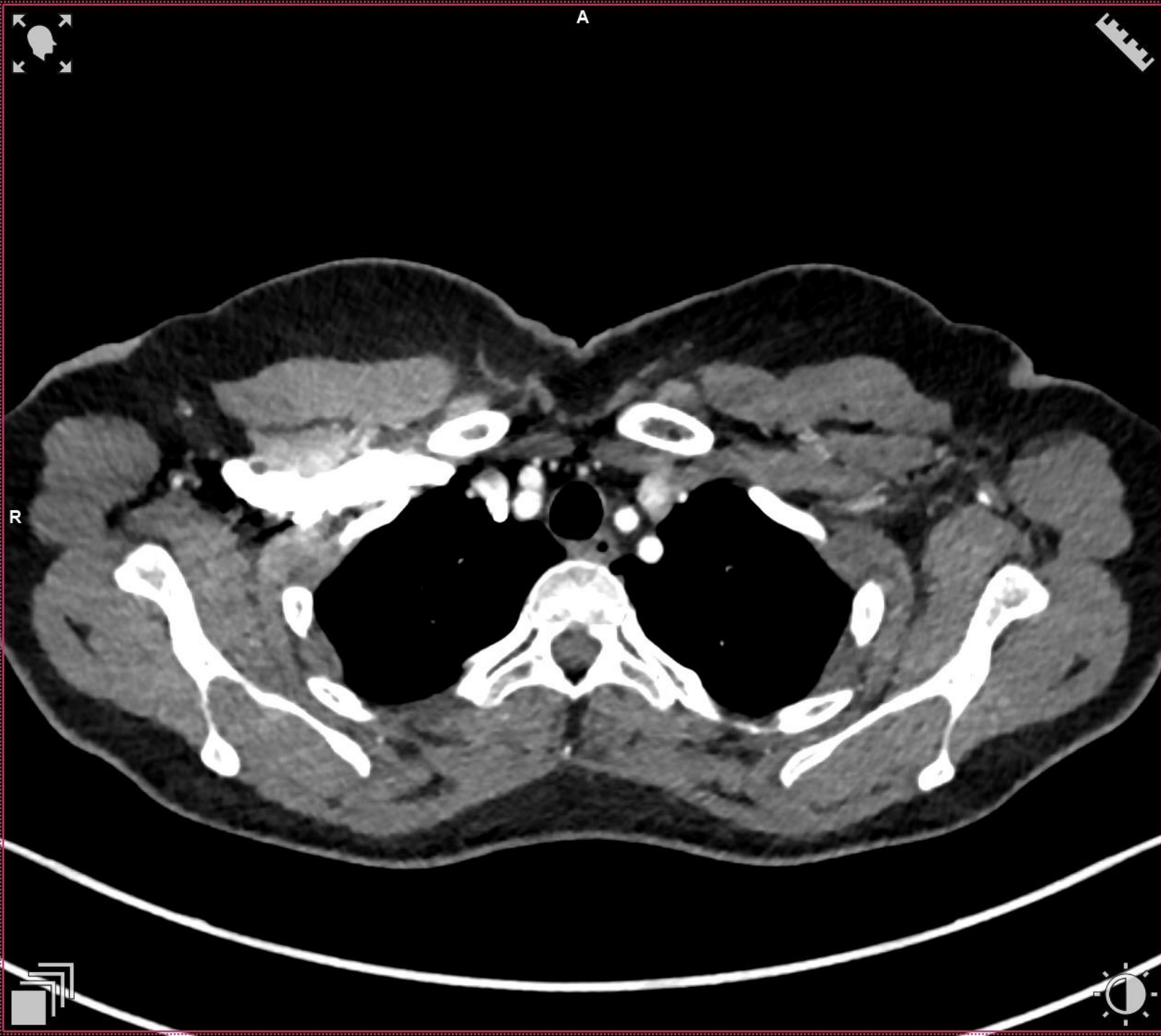

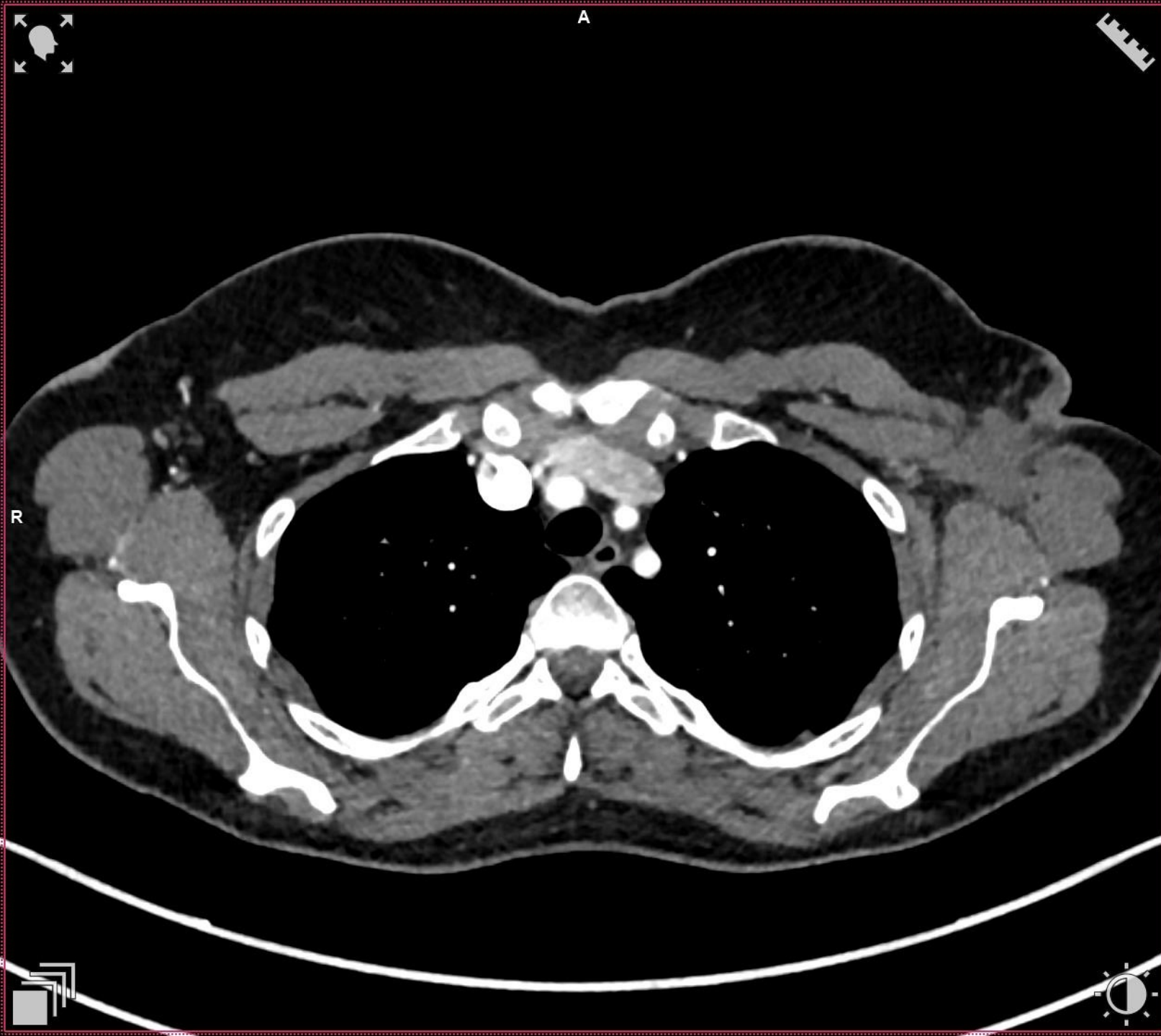

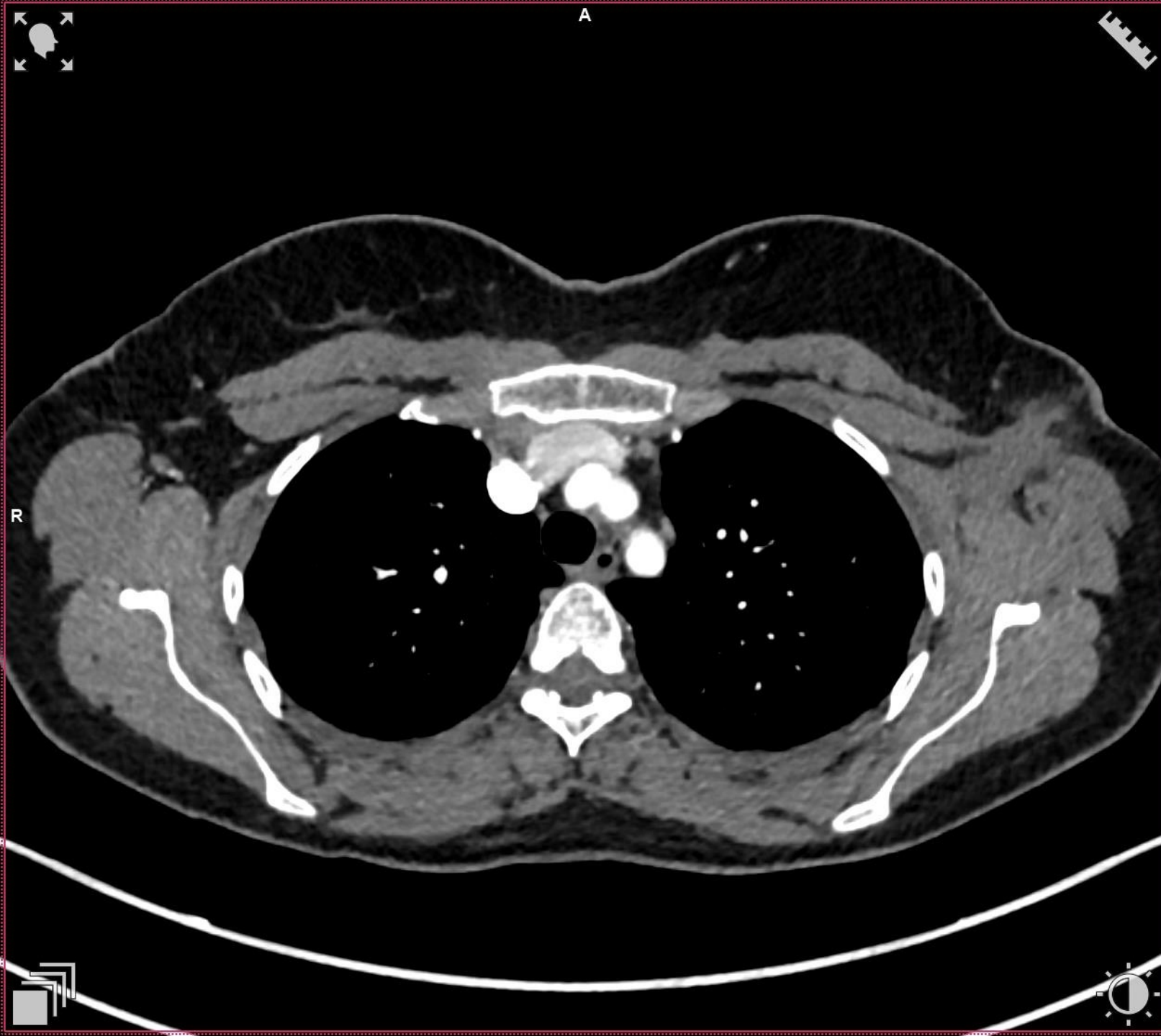

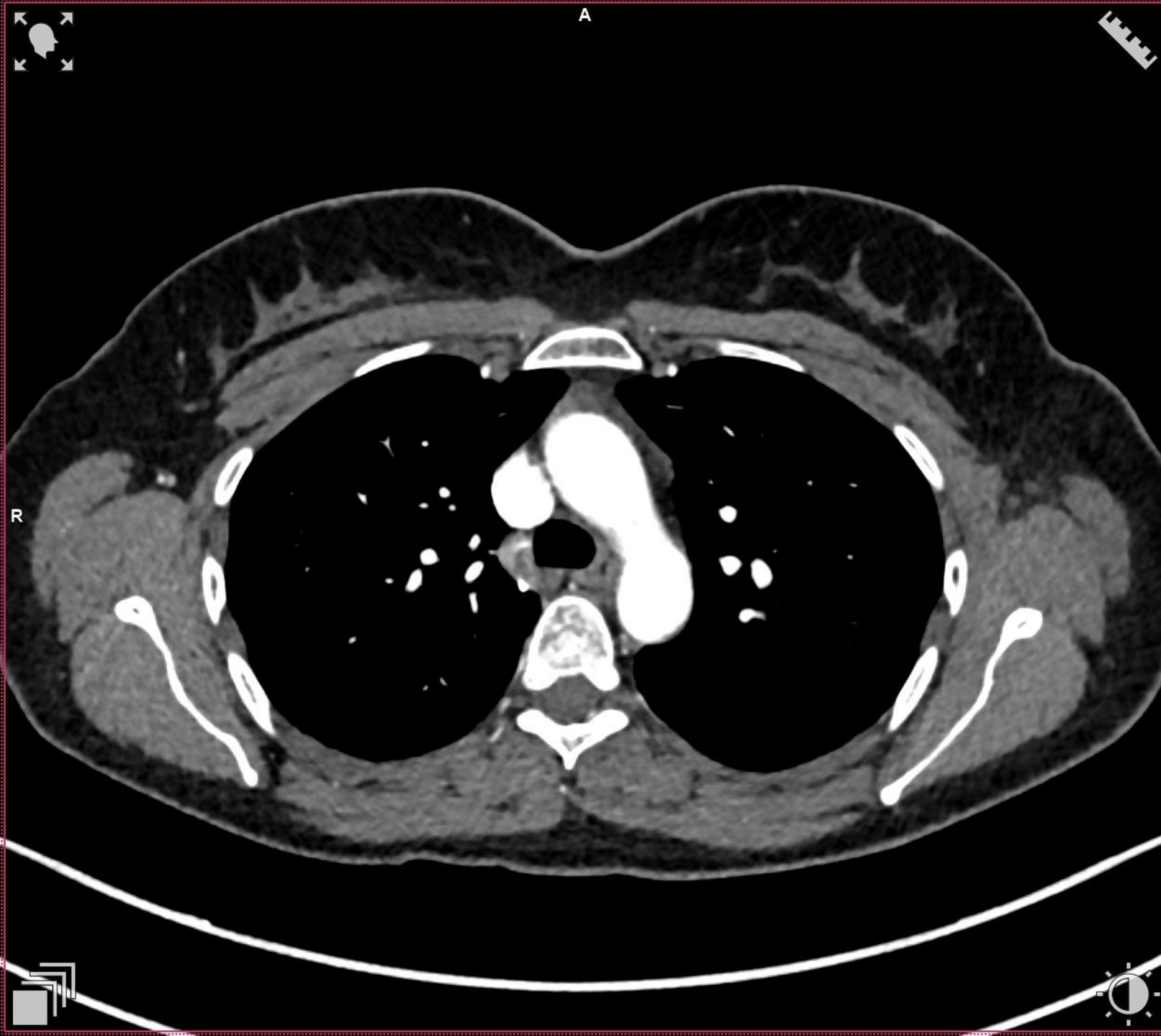

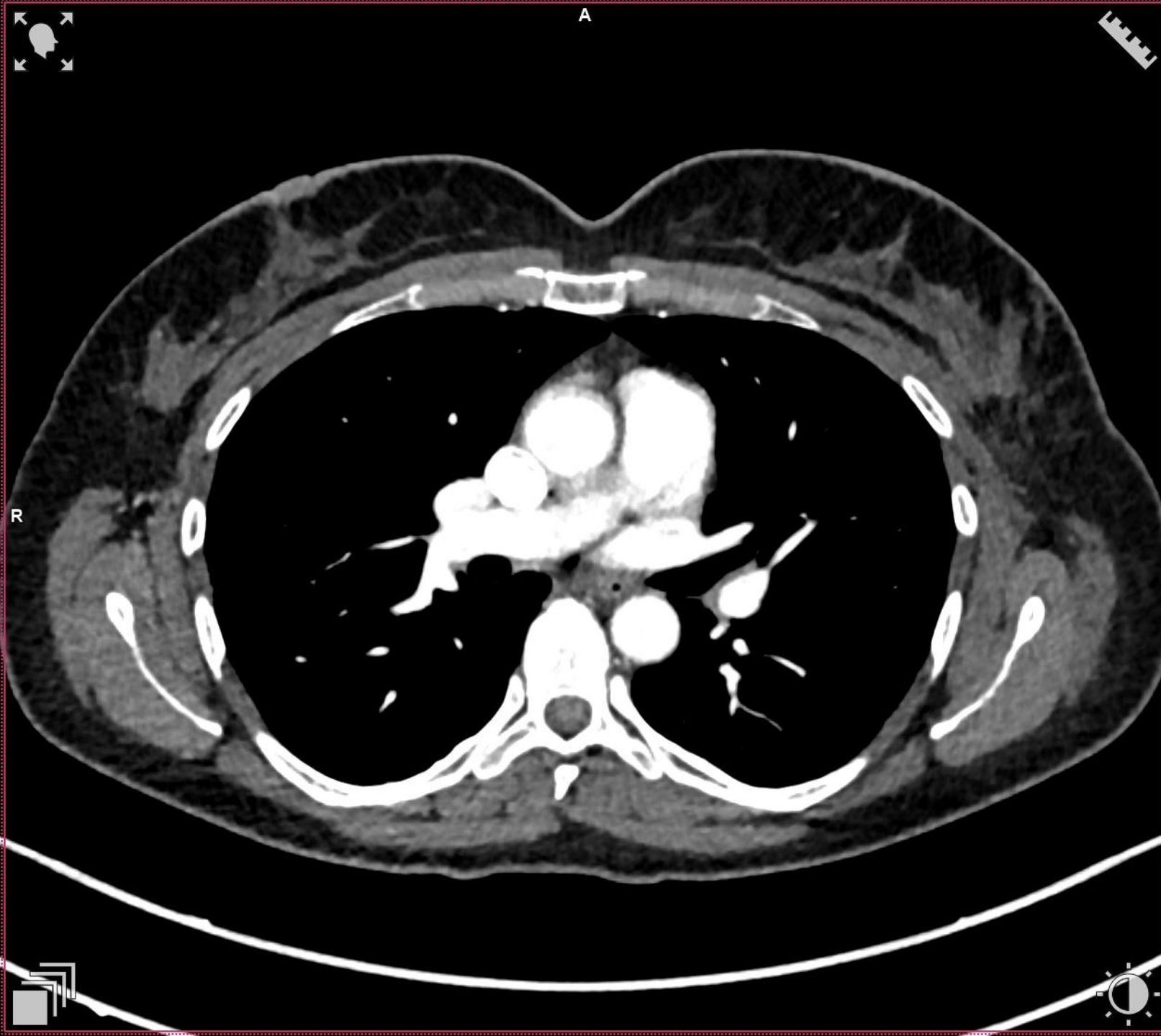

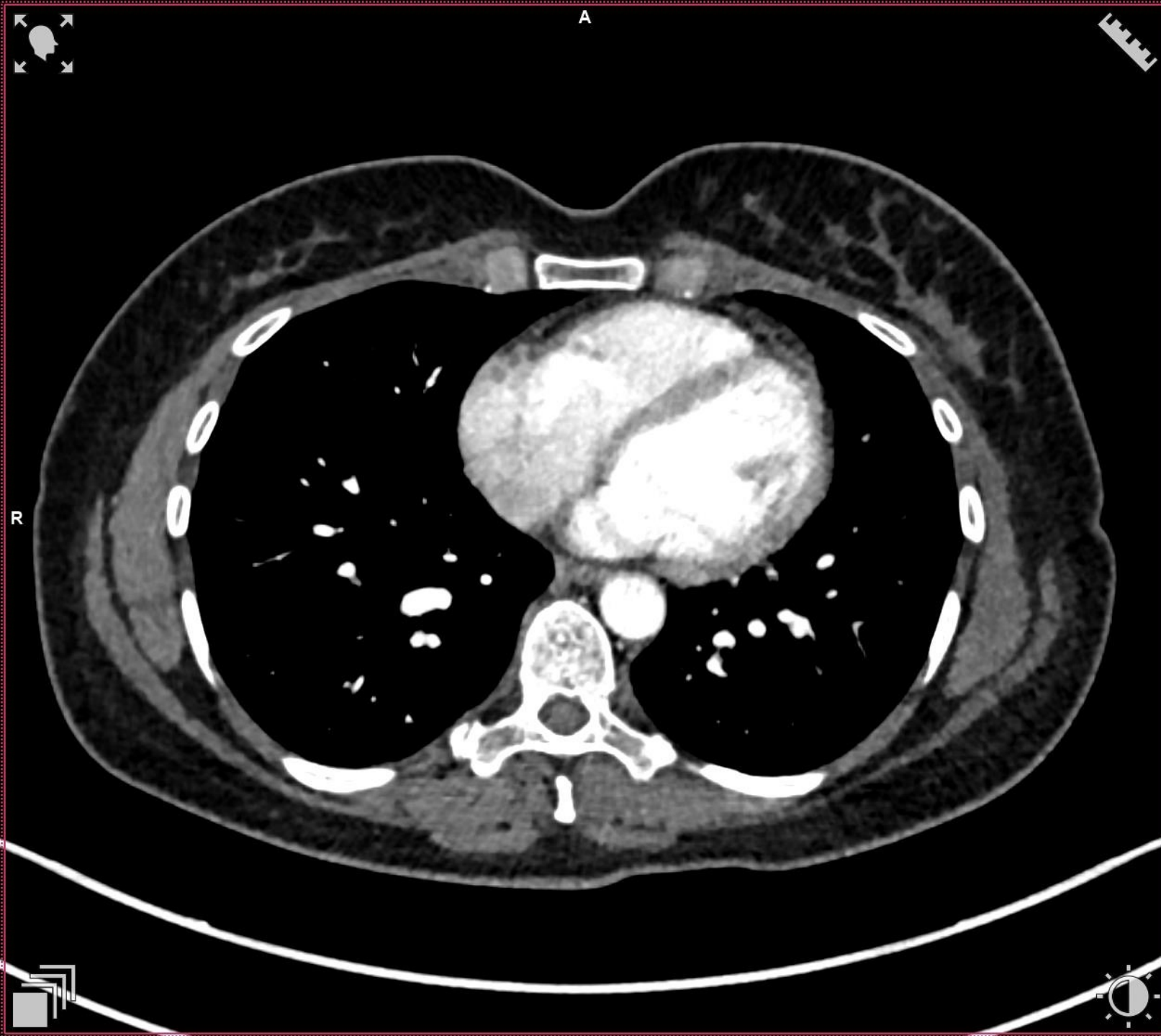

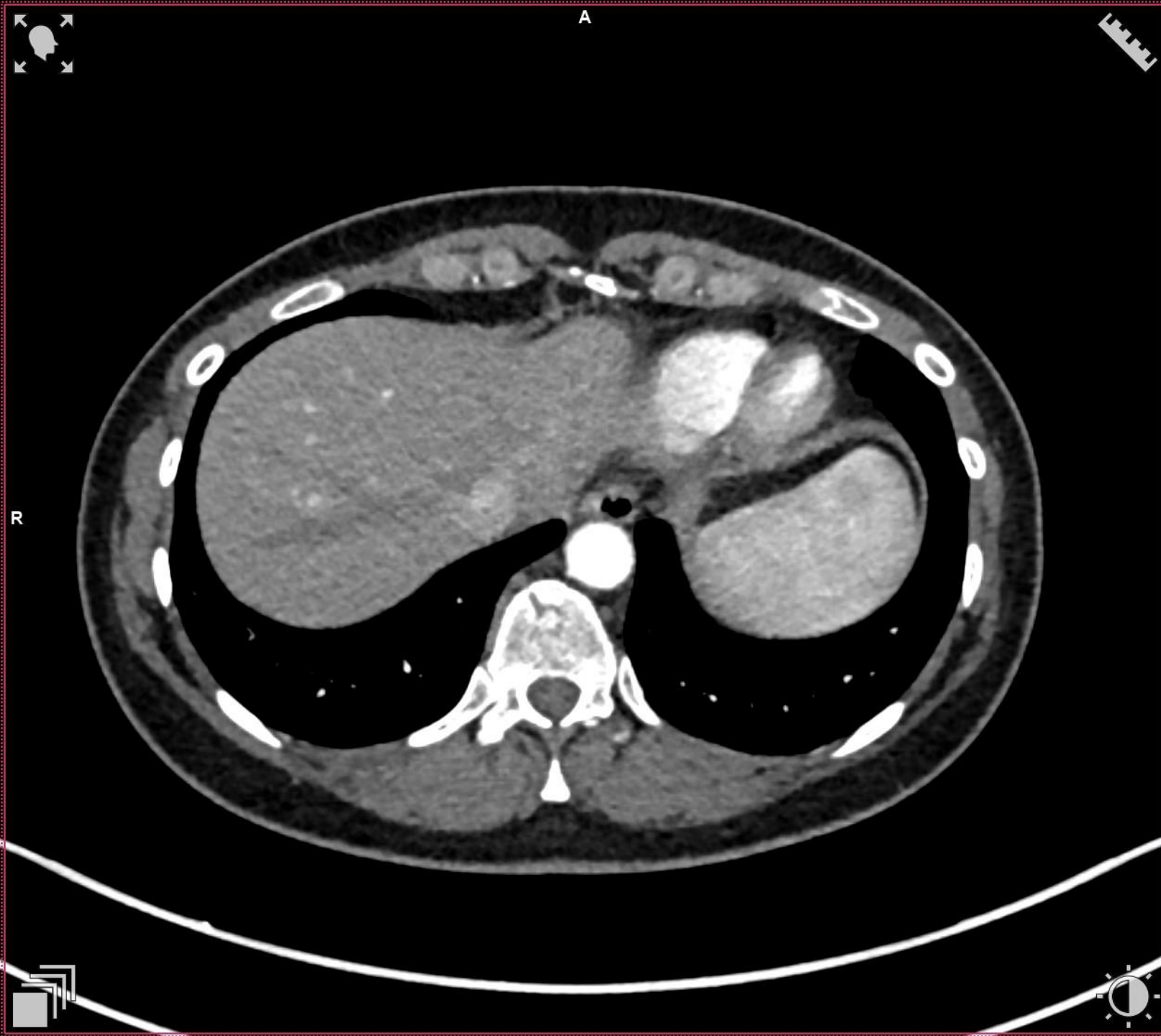

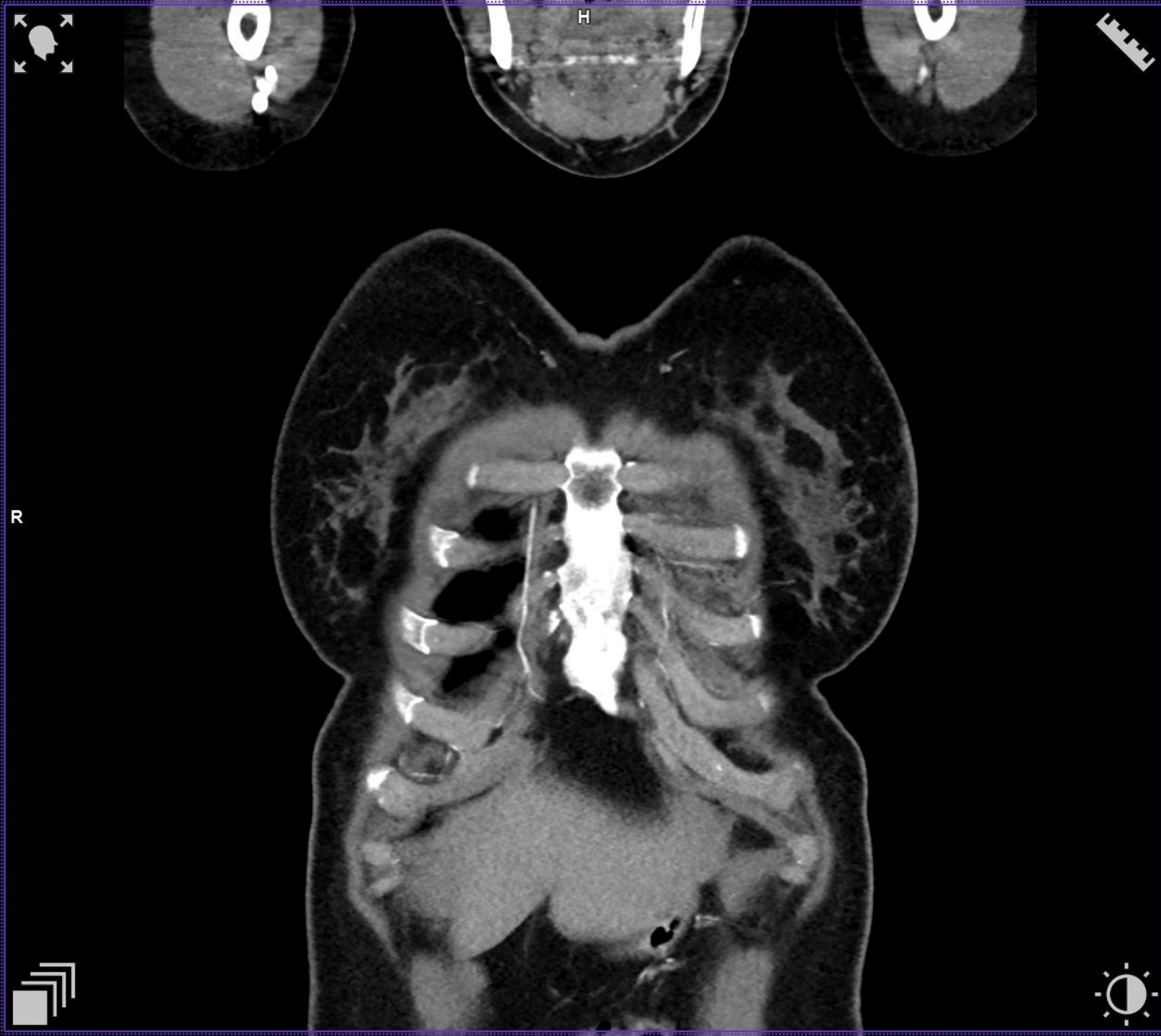

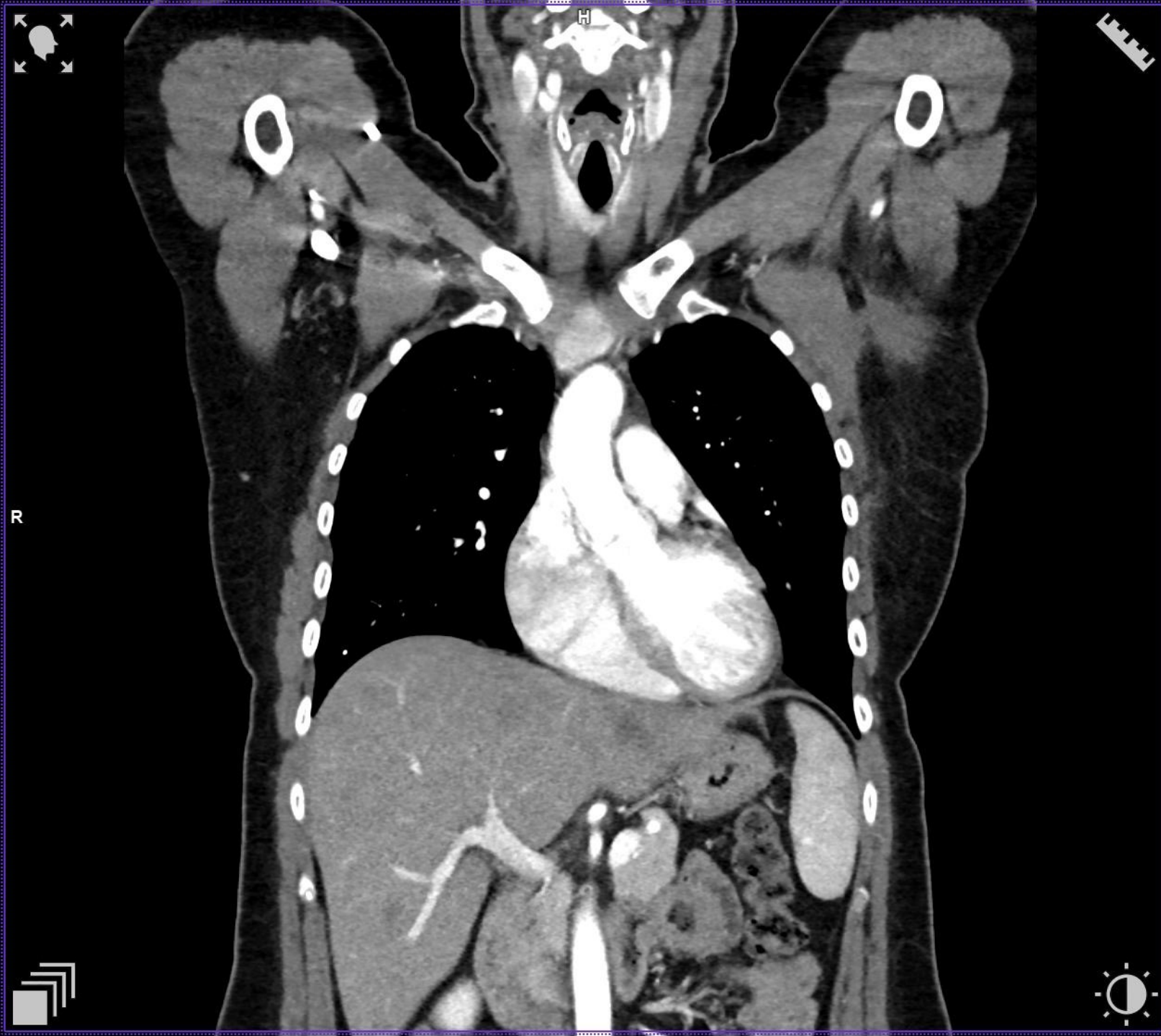

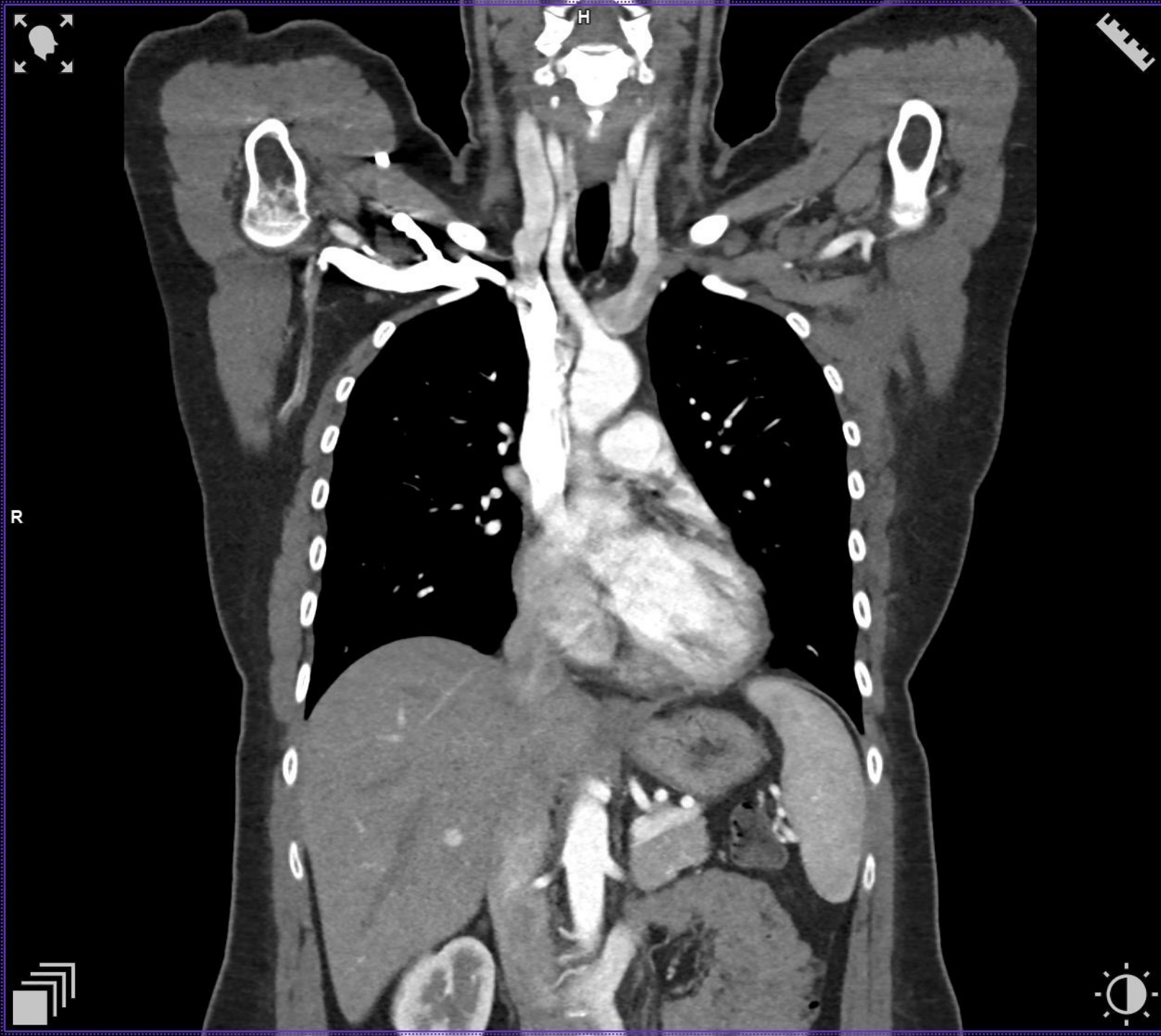

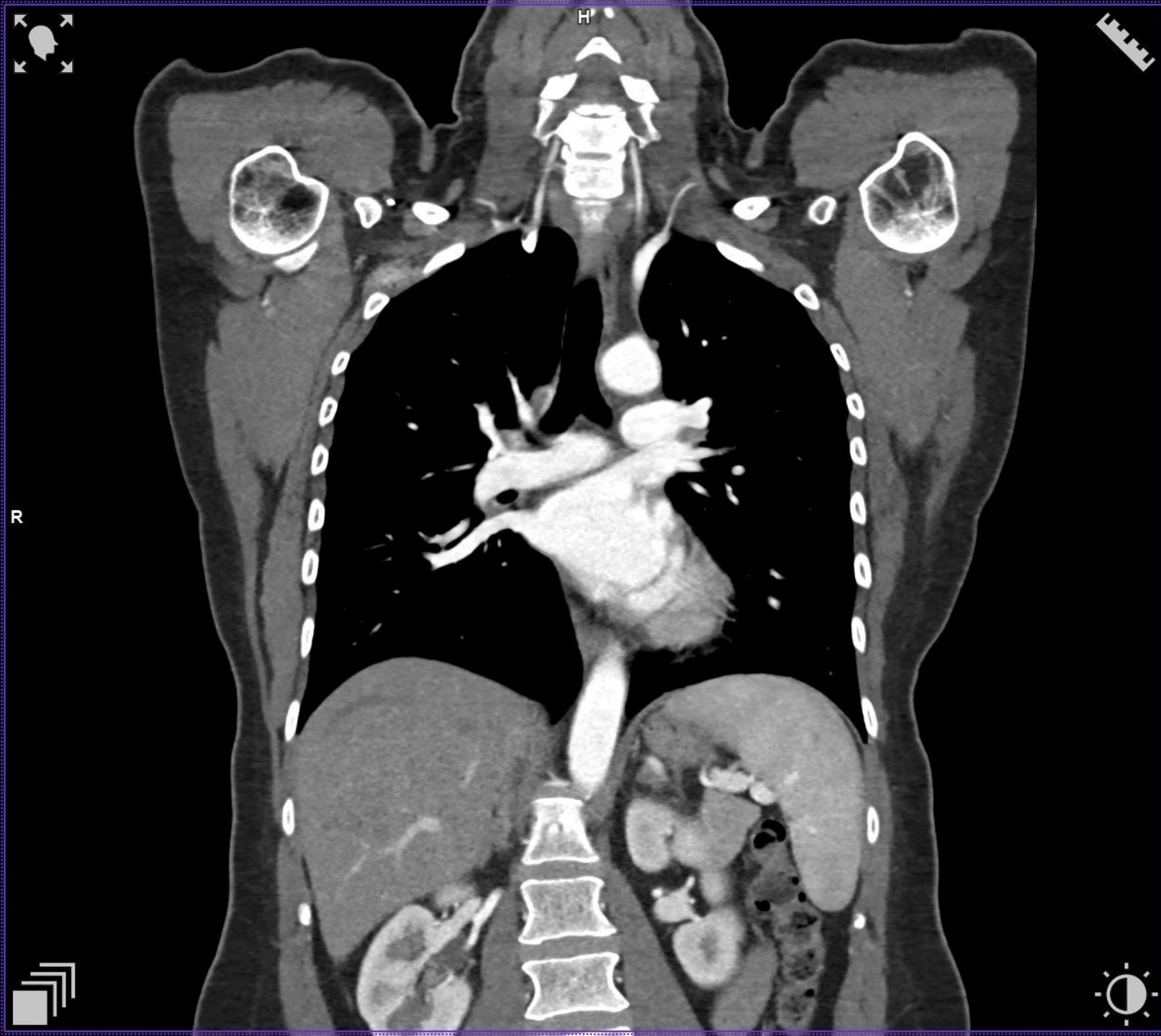

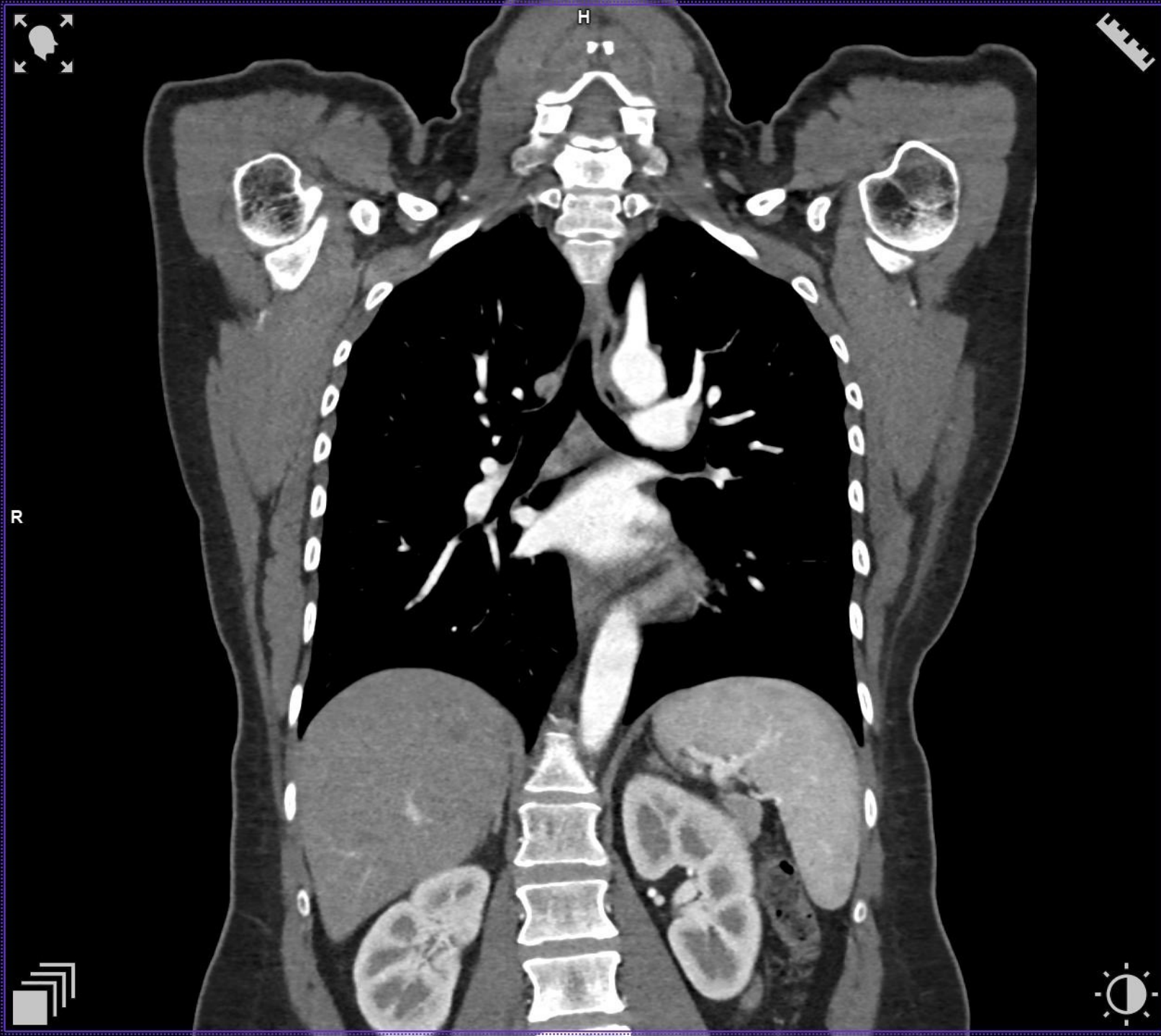

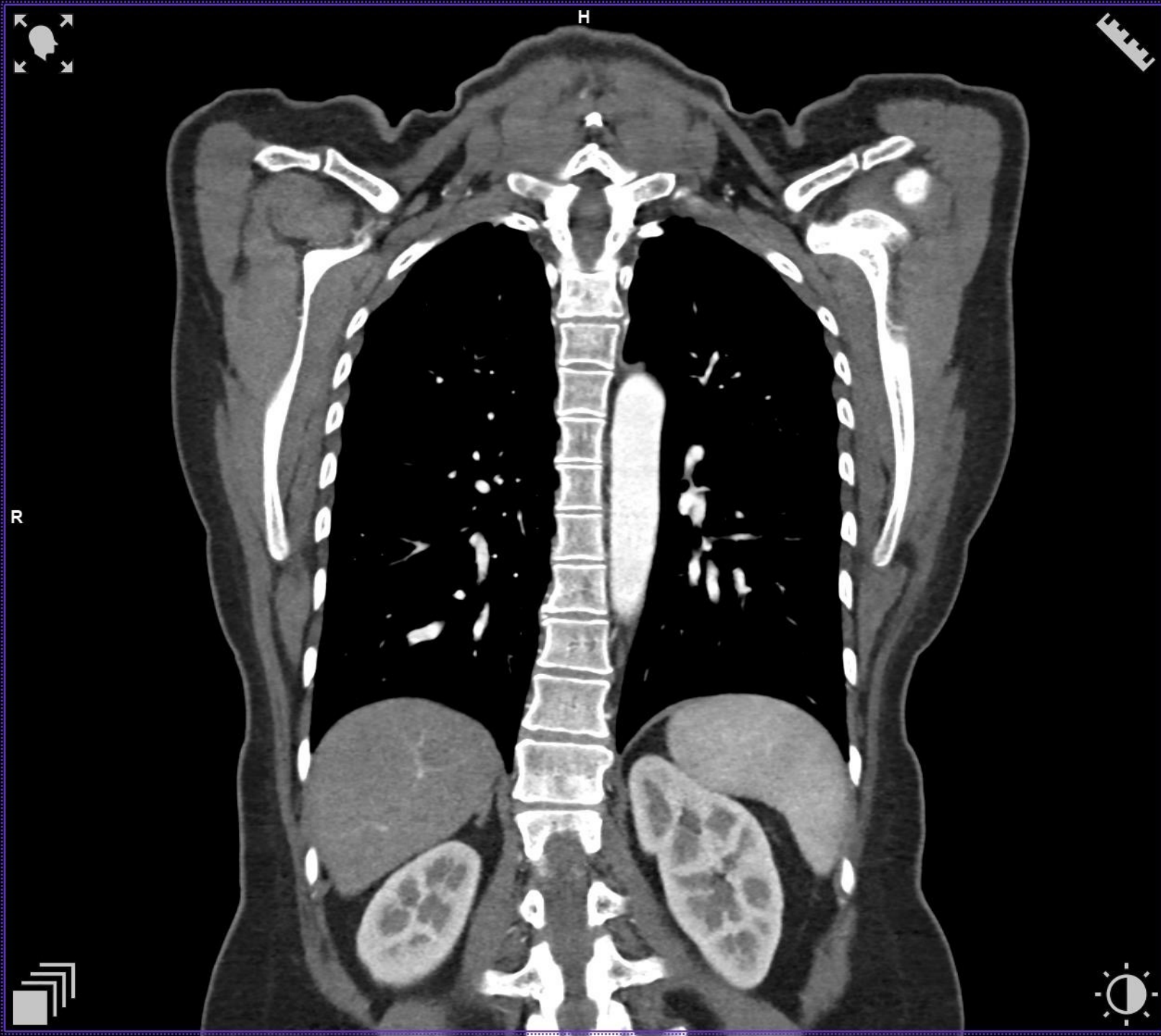

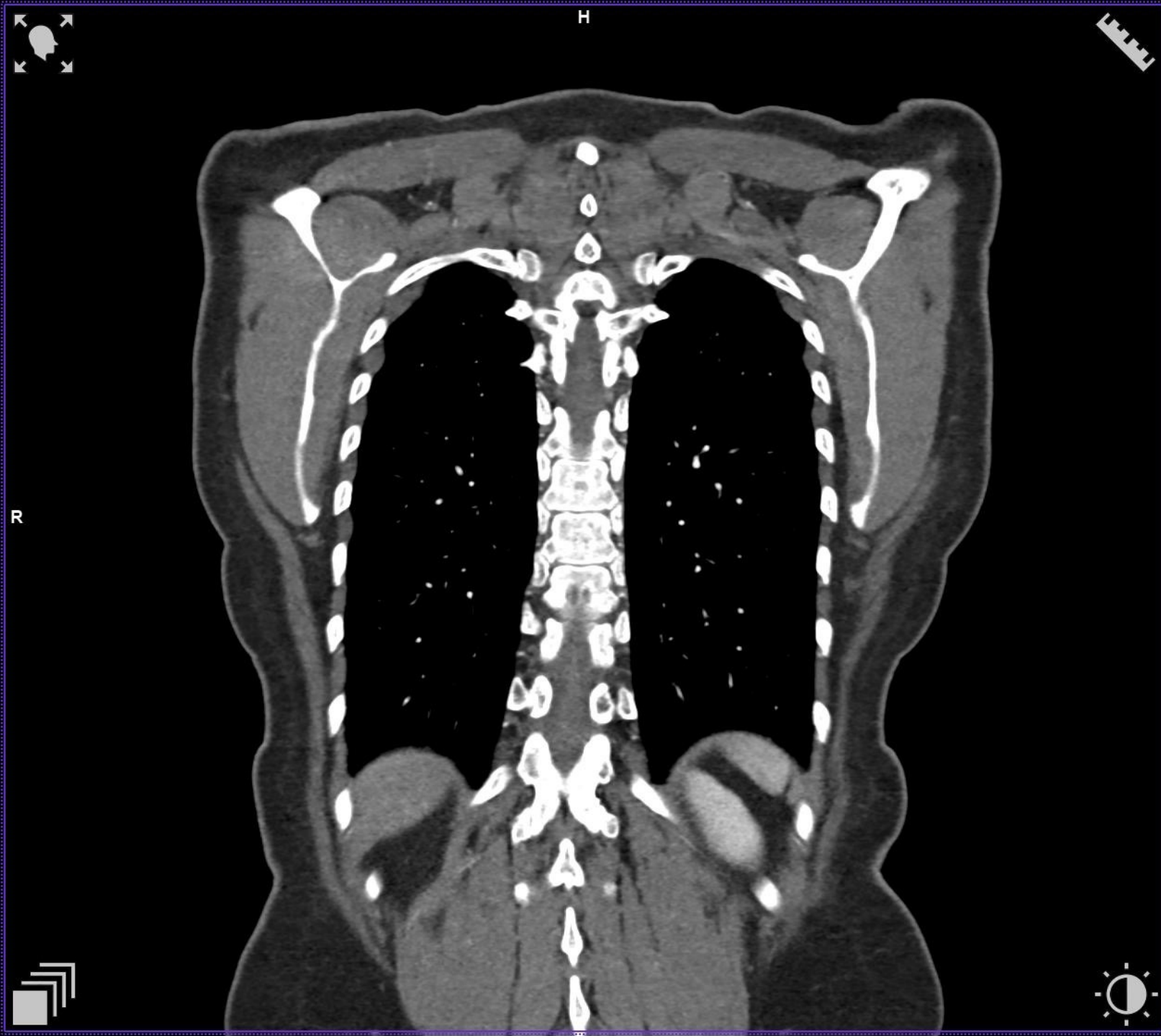

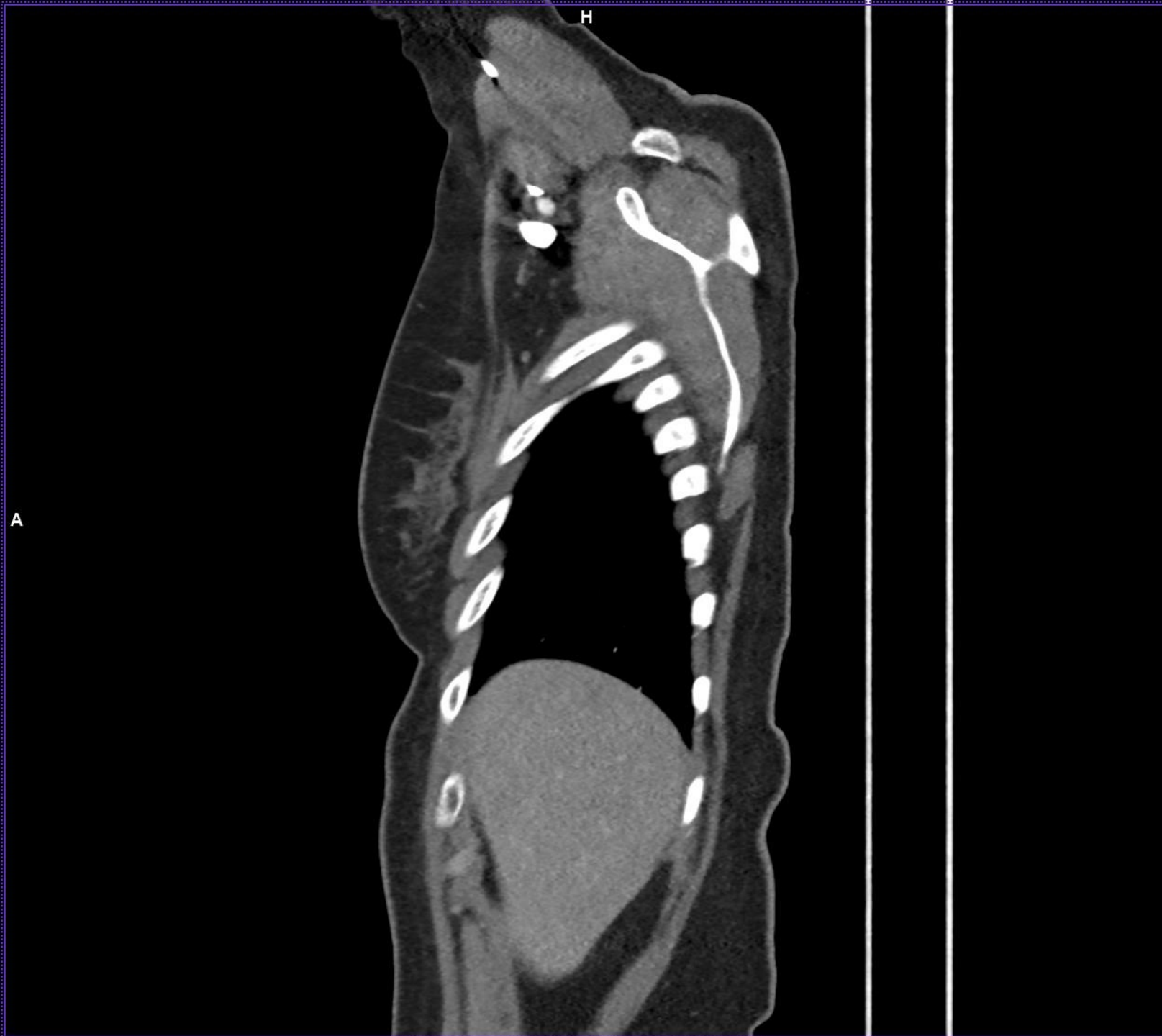

H

A

















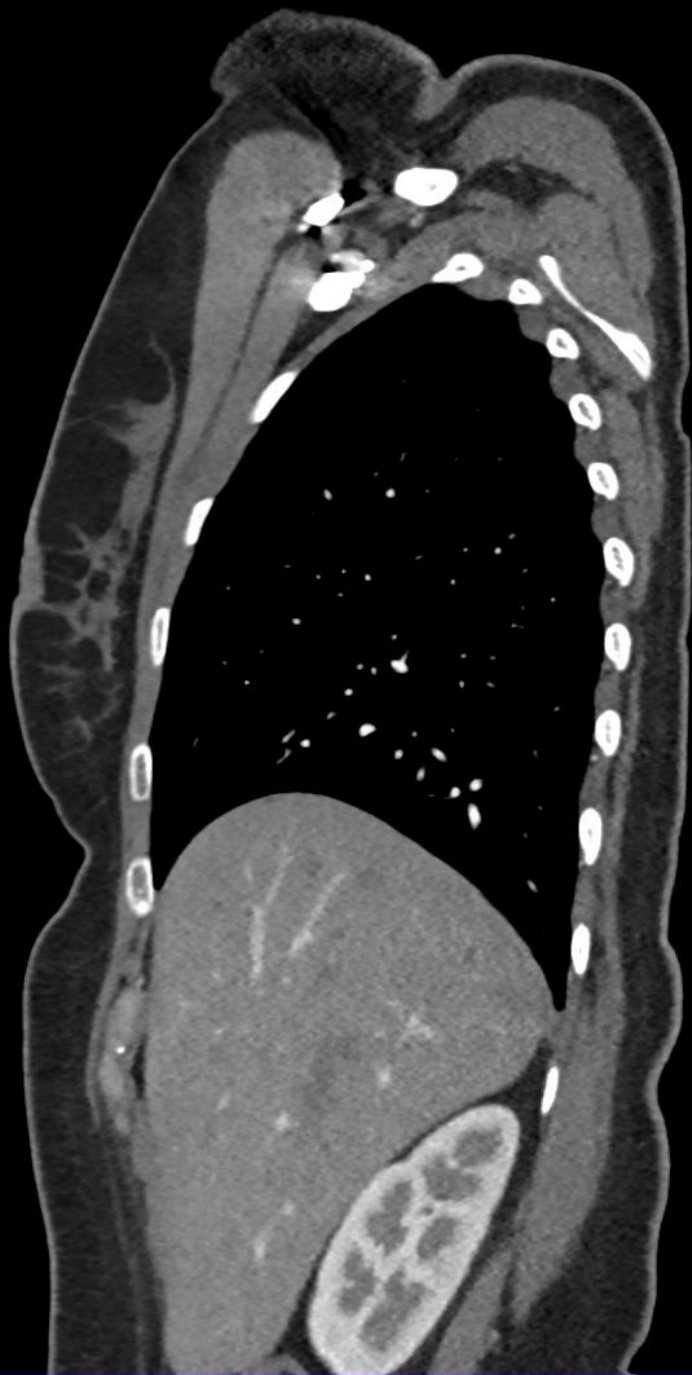

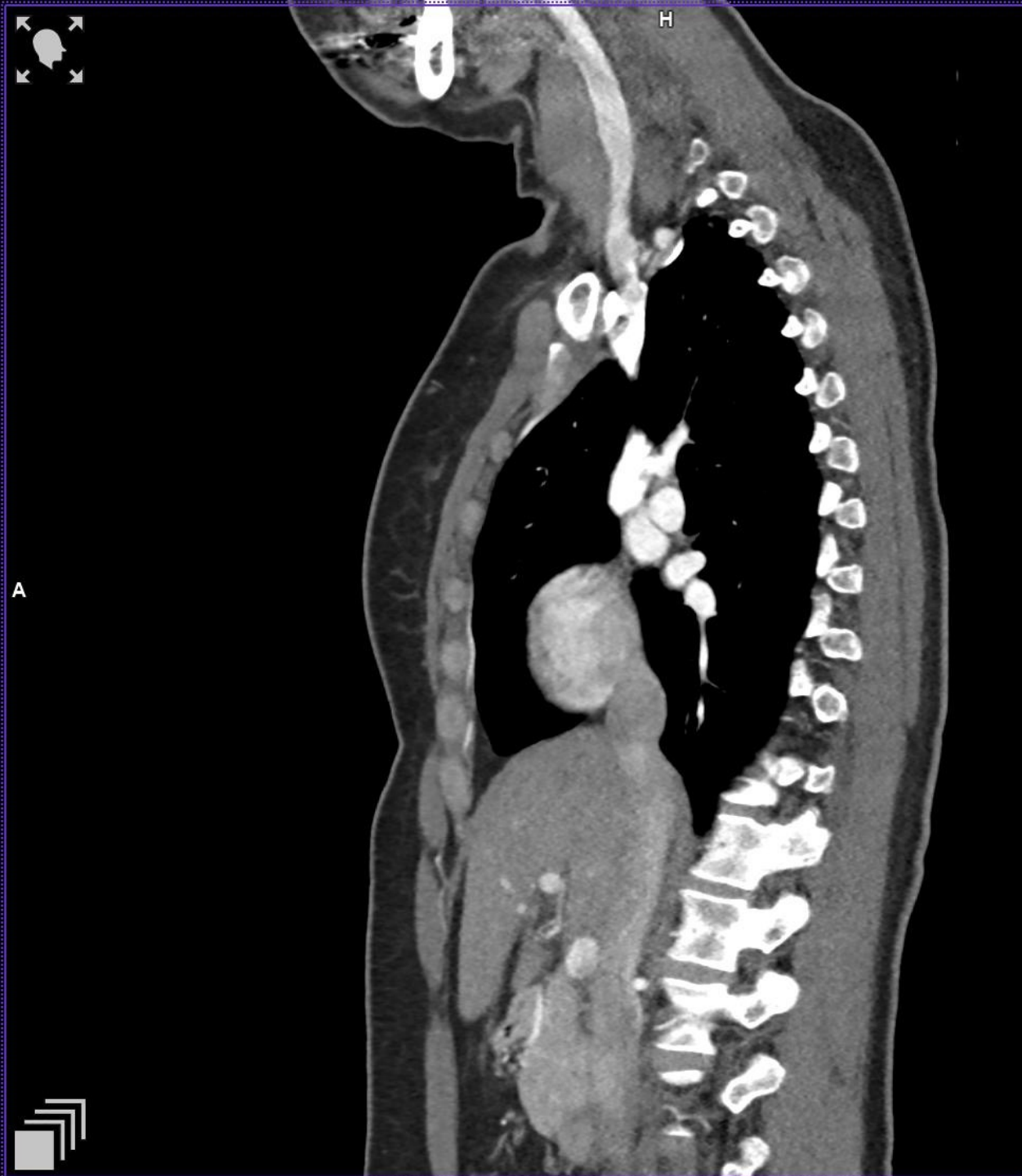

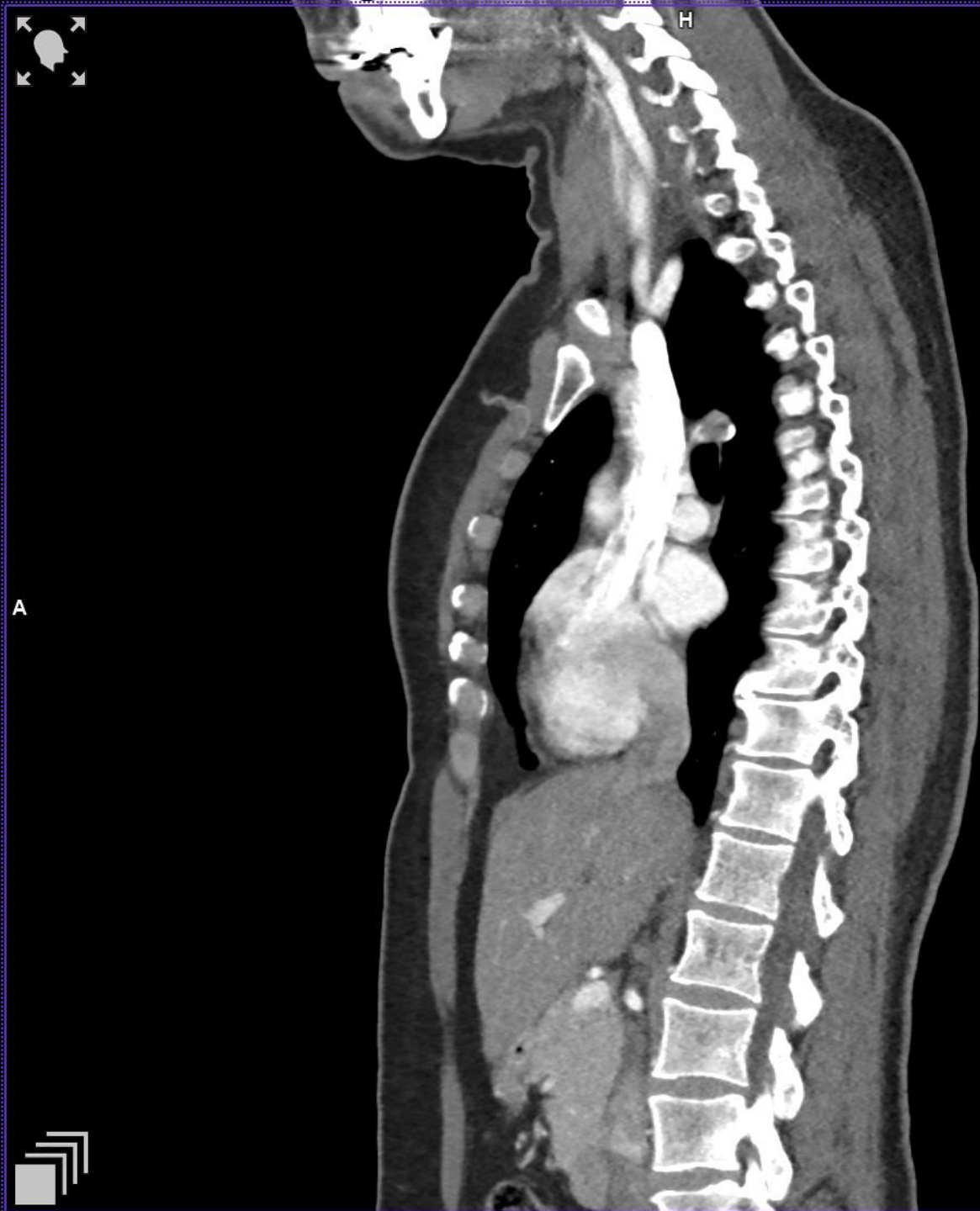

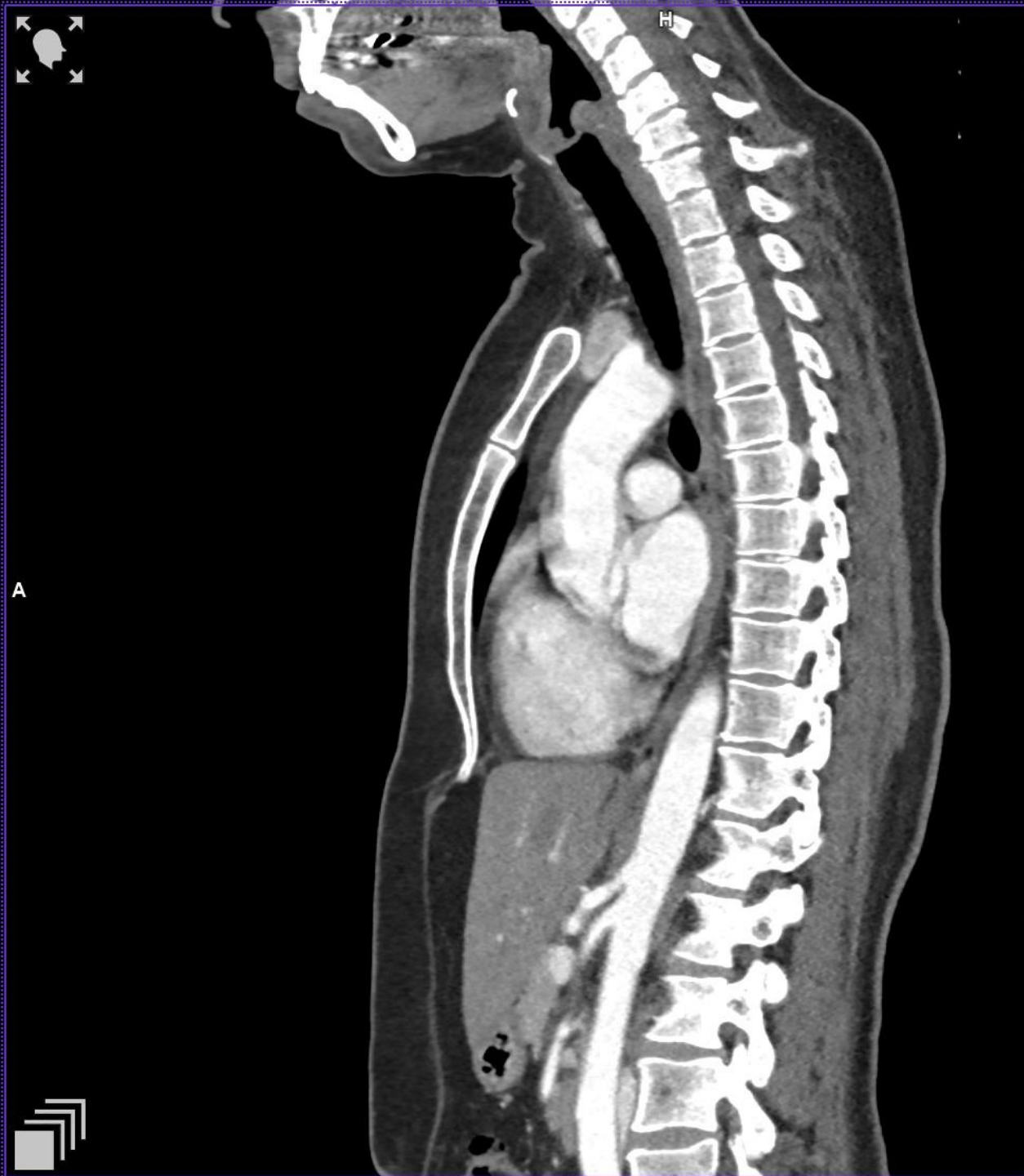

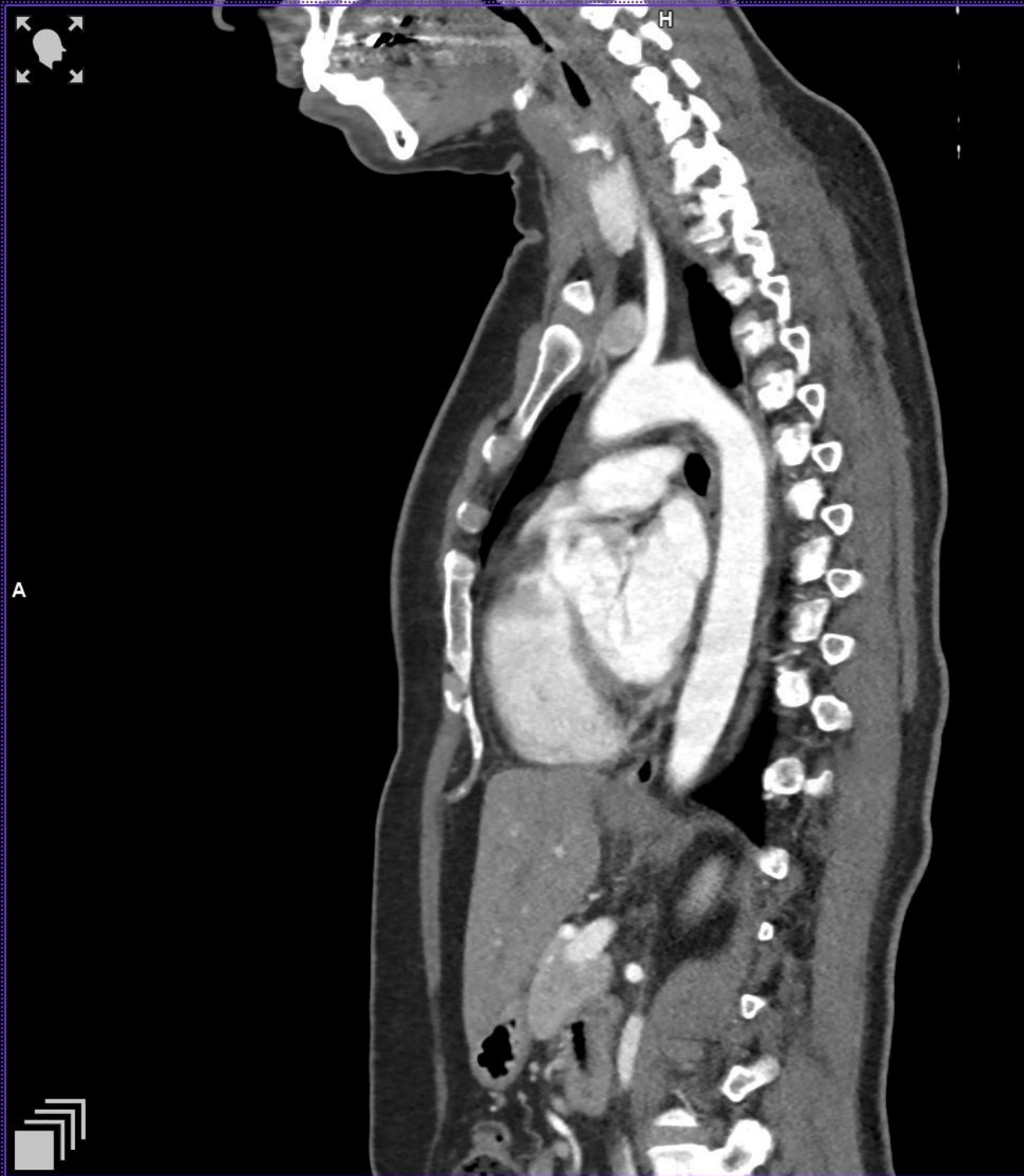

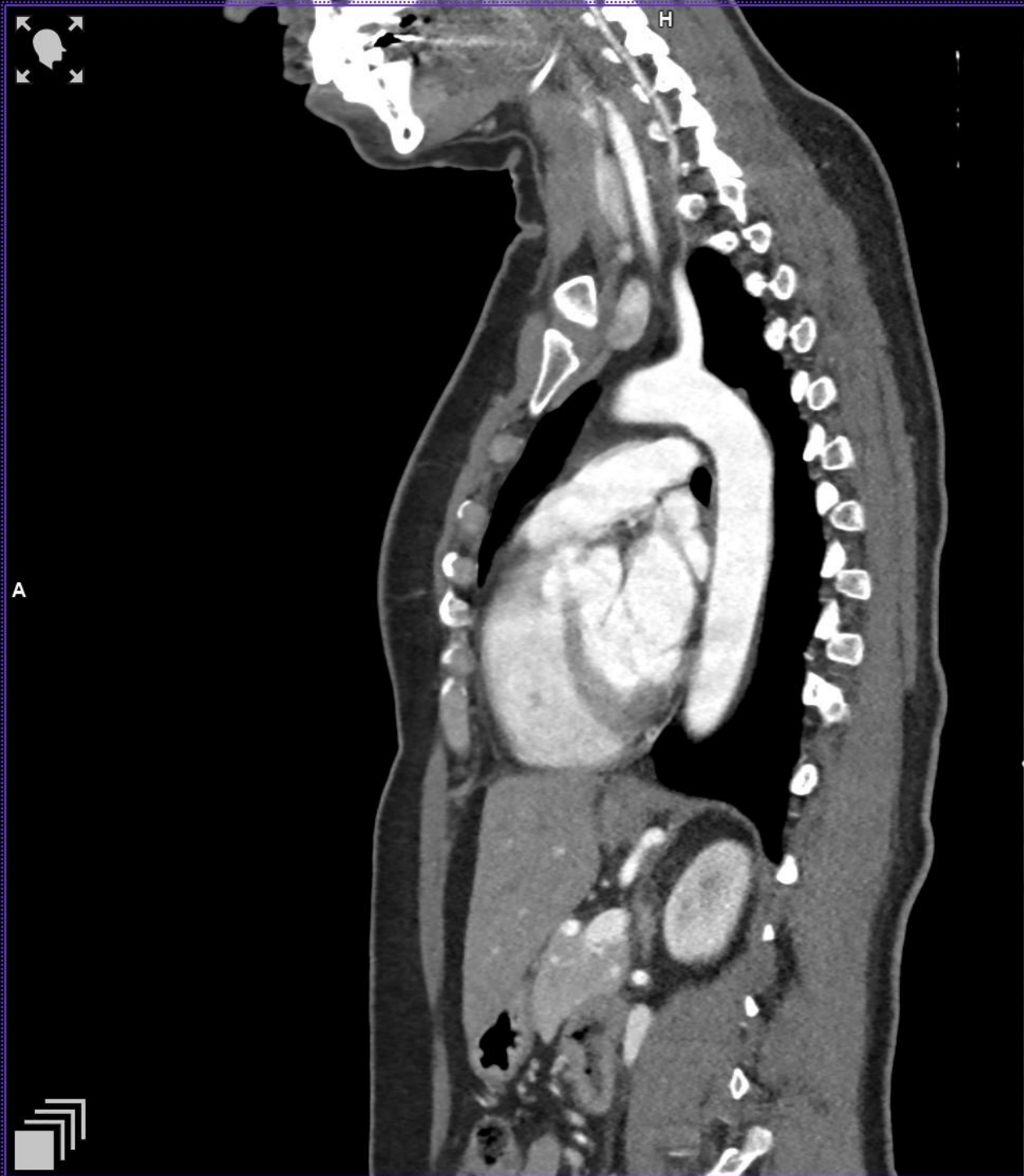

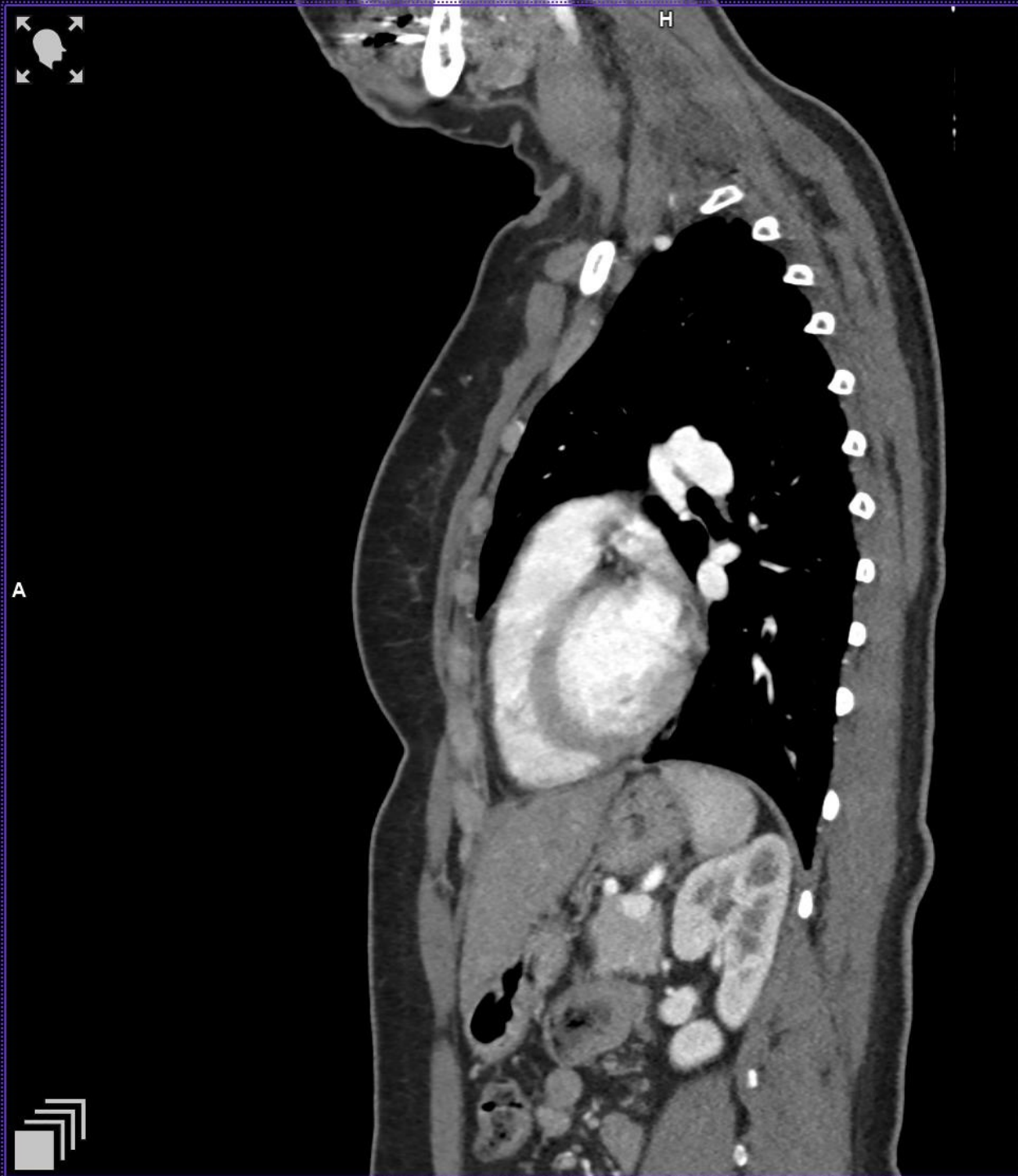

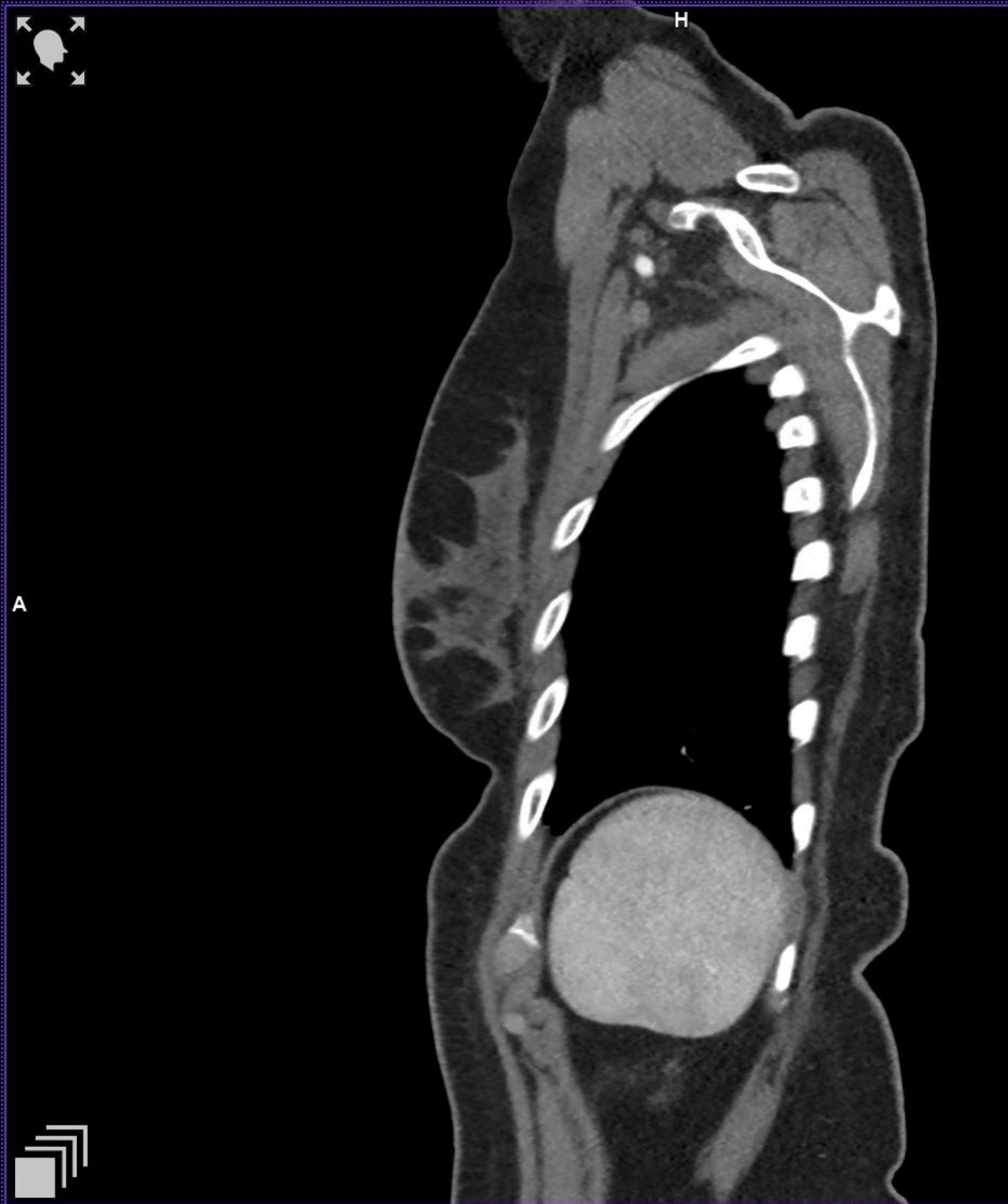



A

R

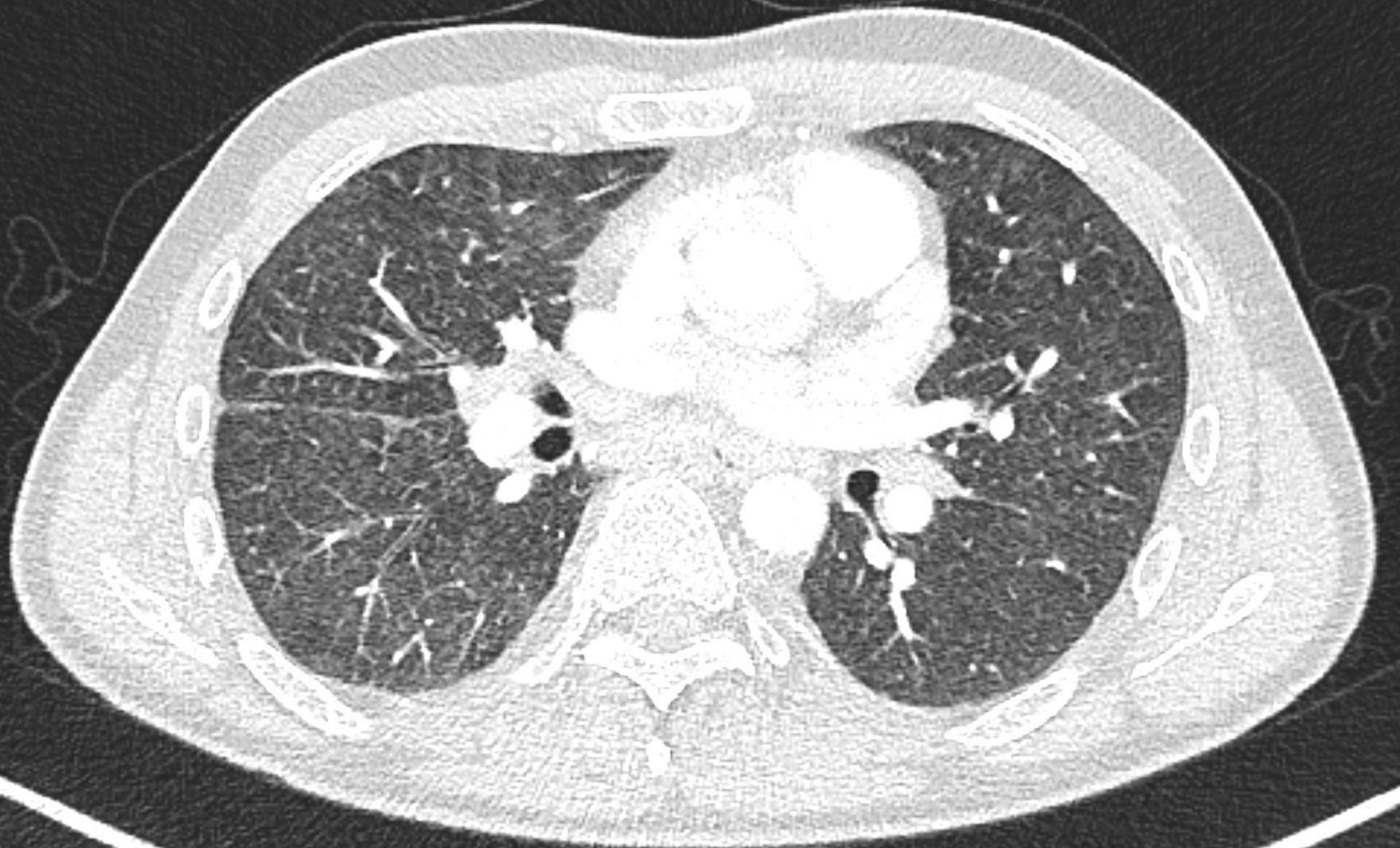

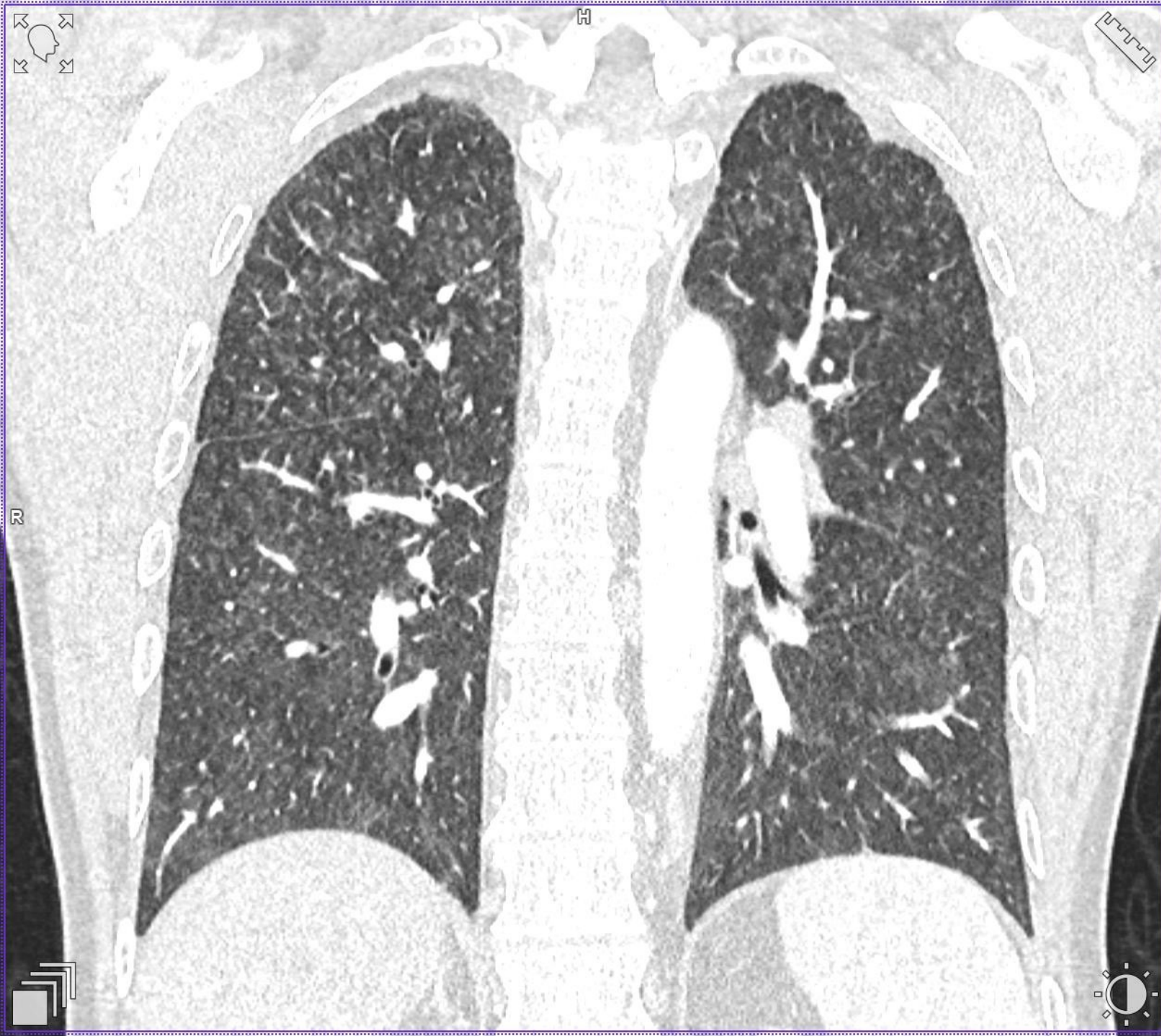

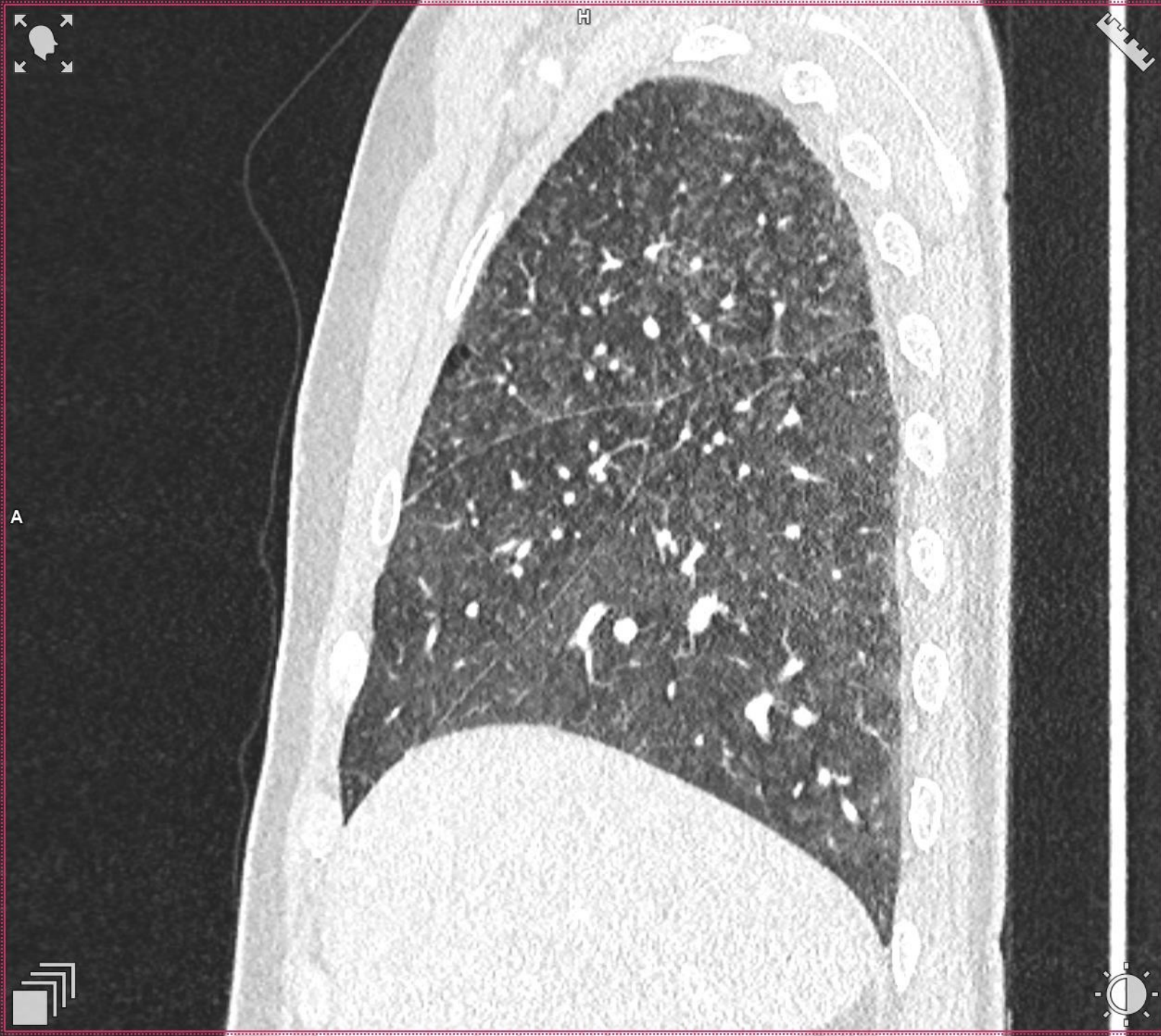

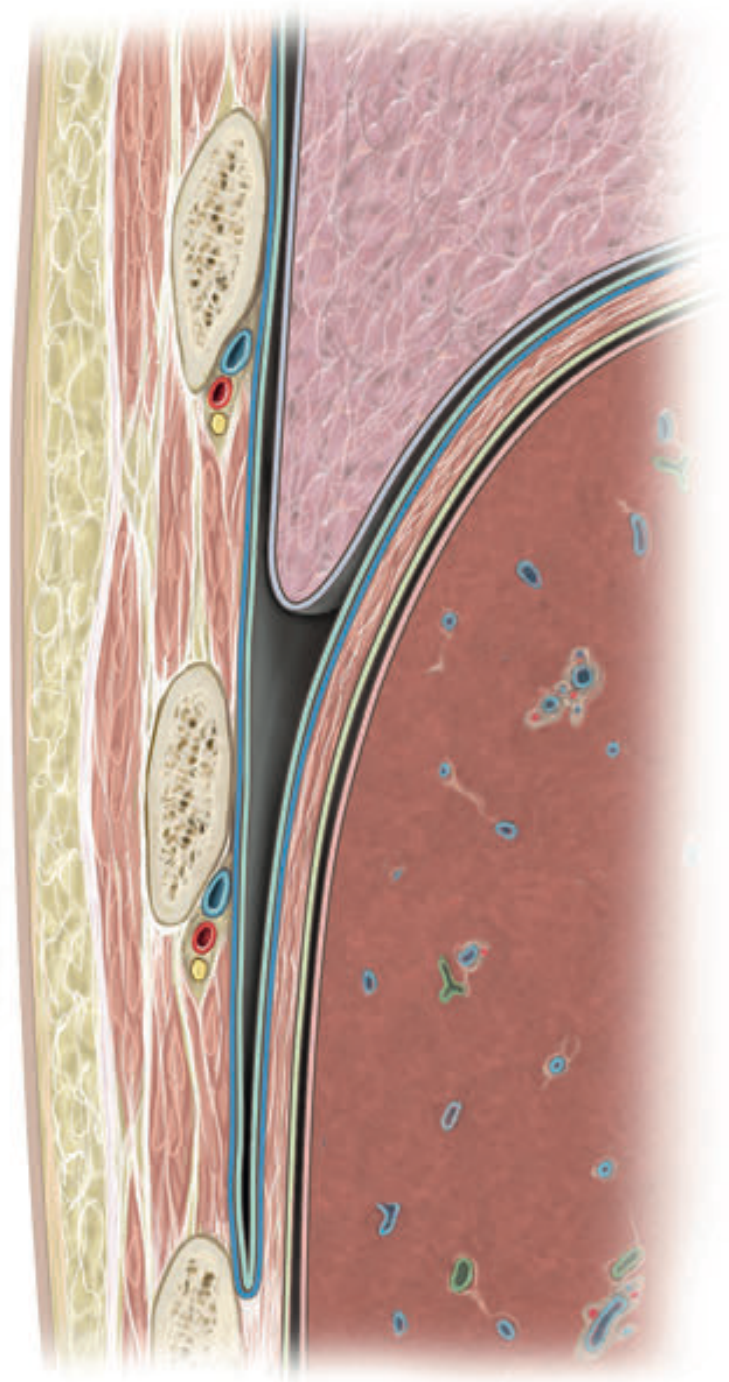

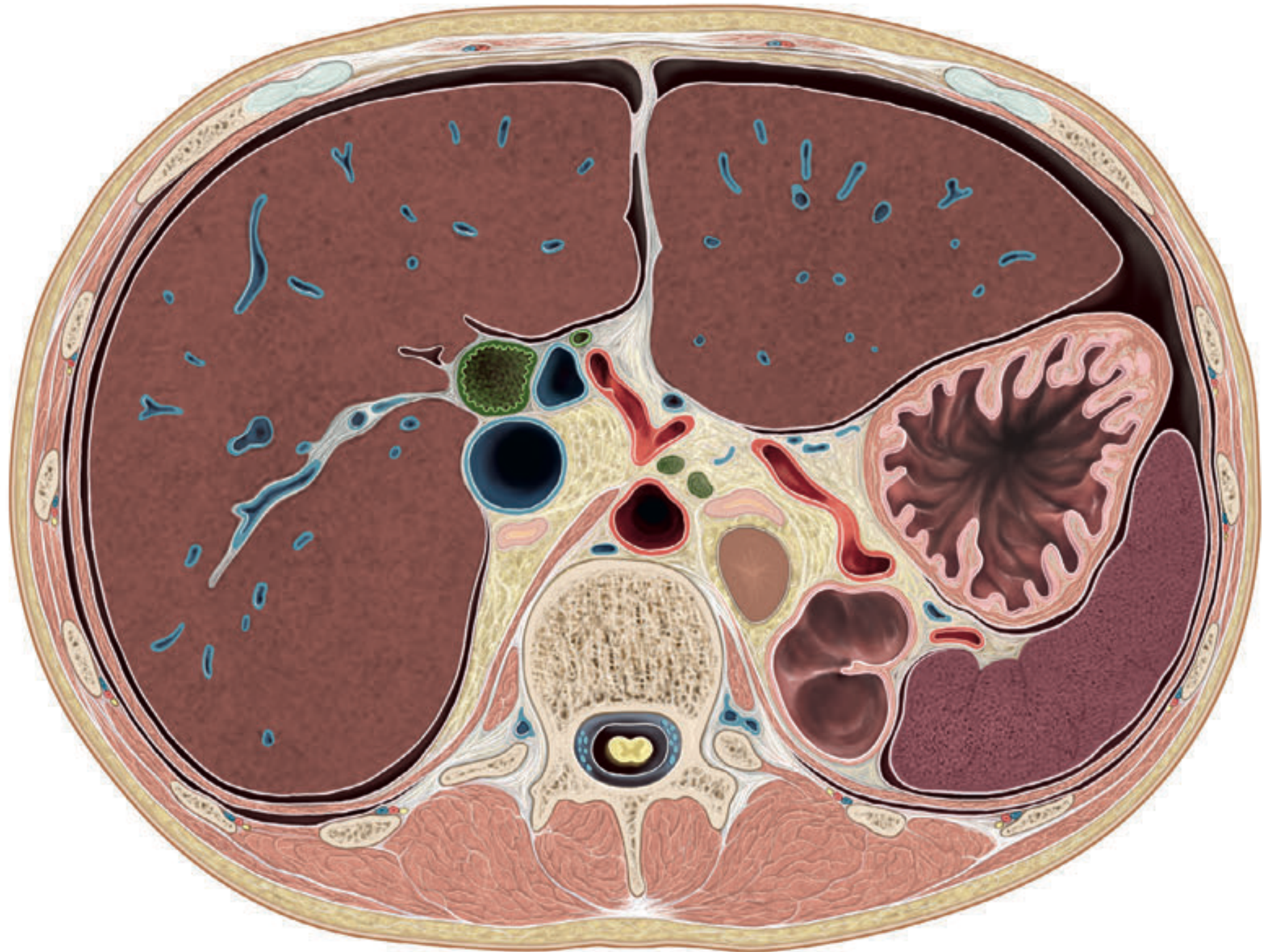

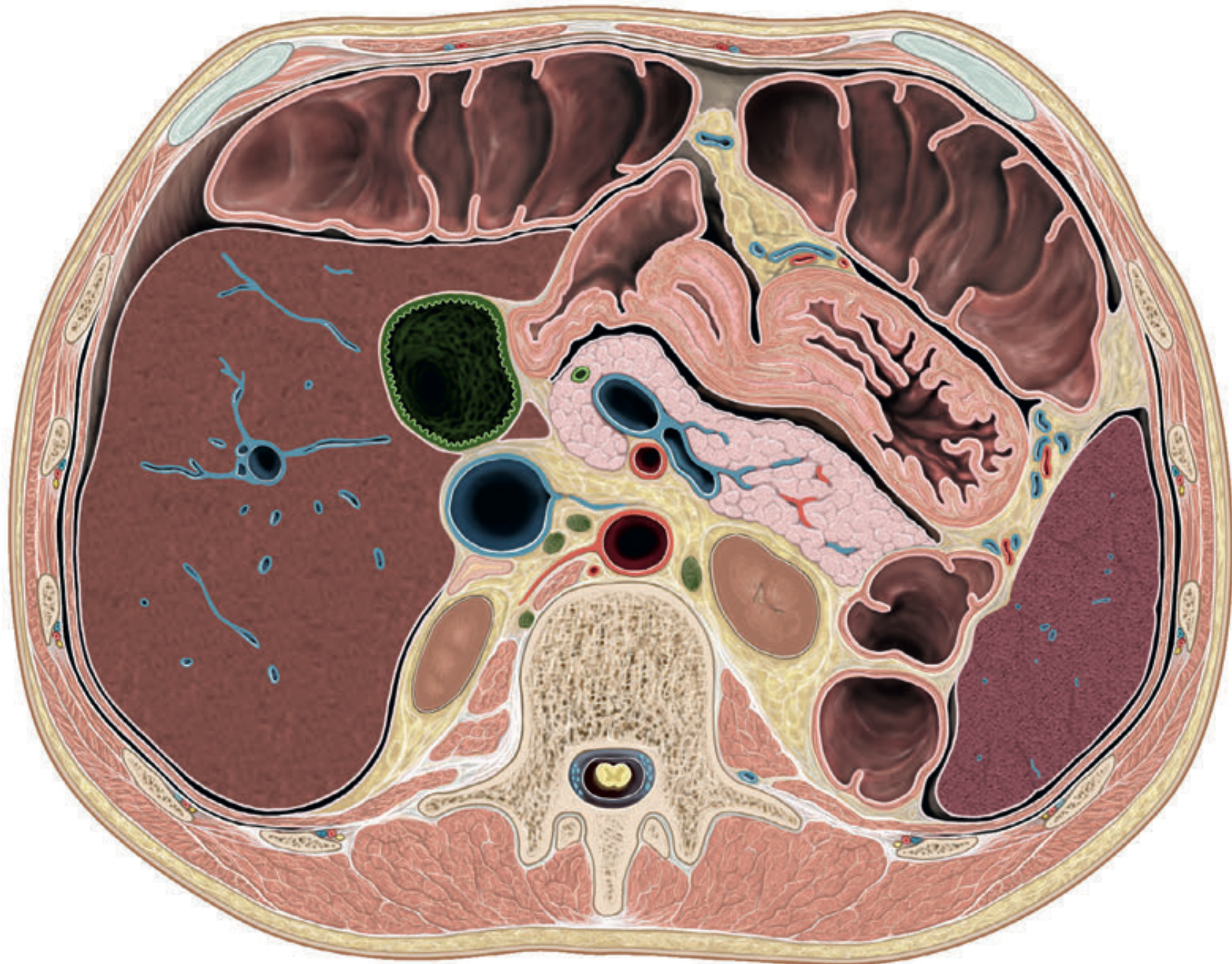

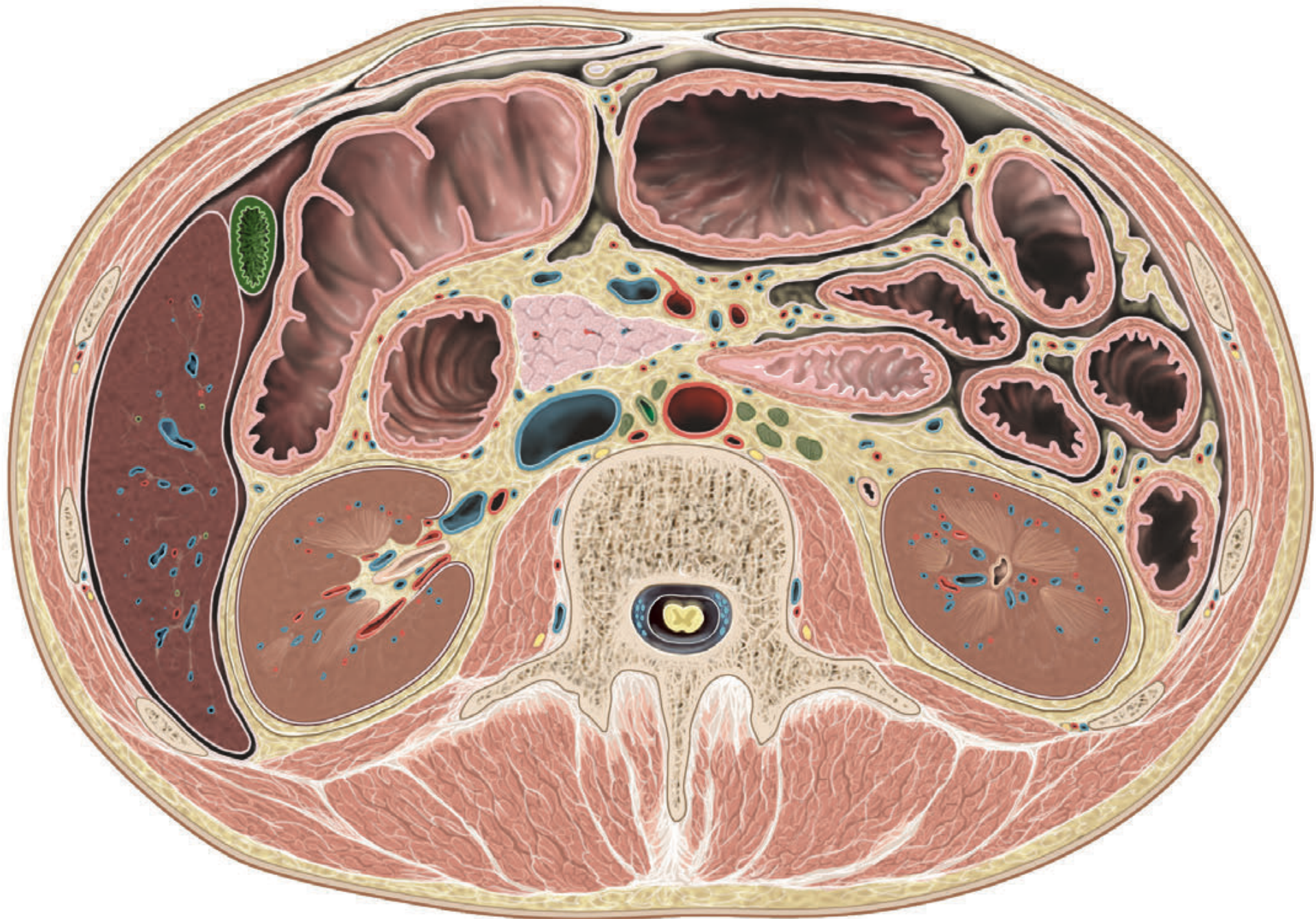

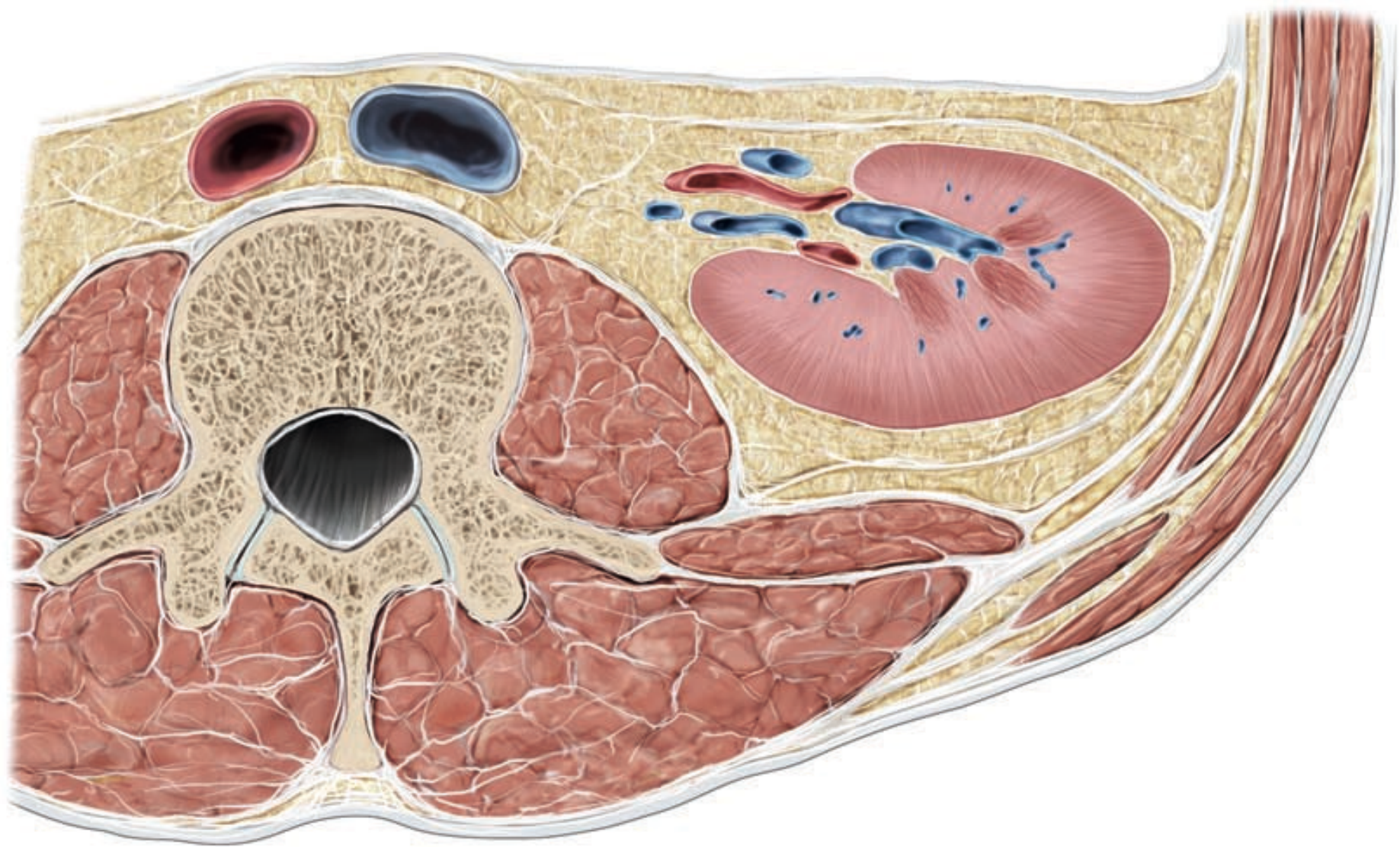

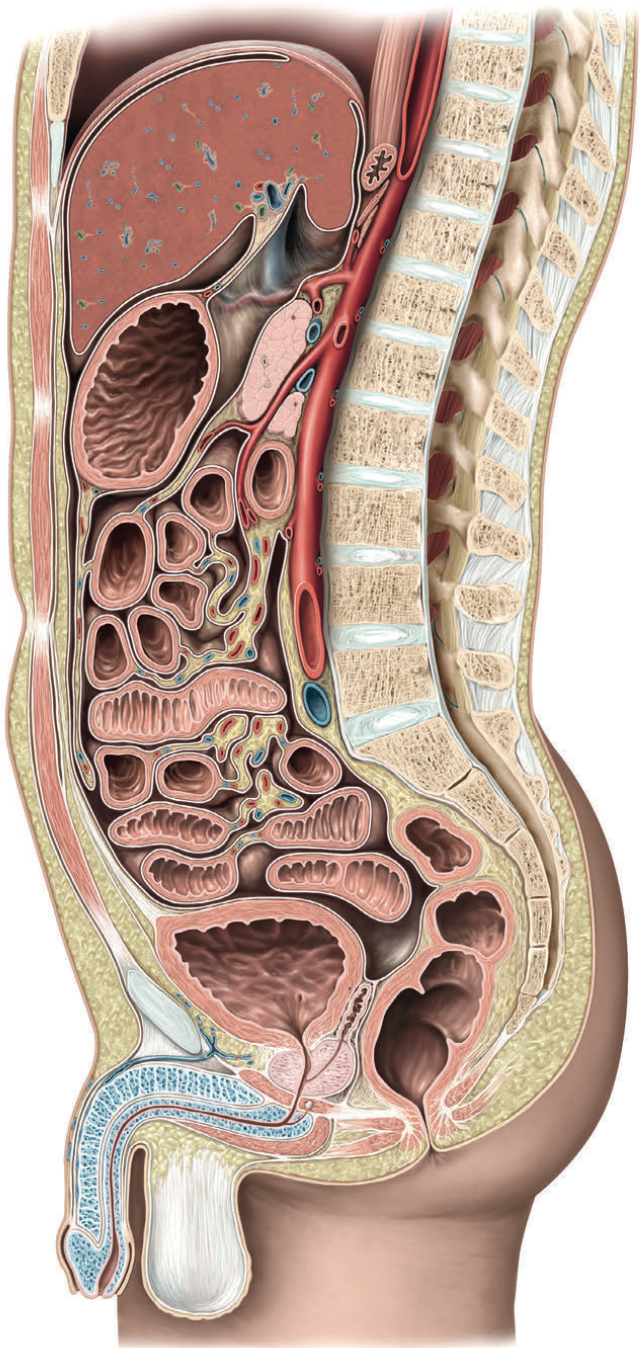

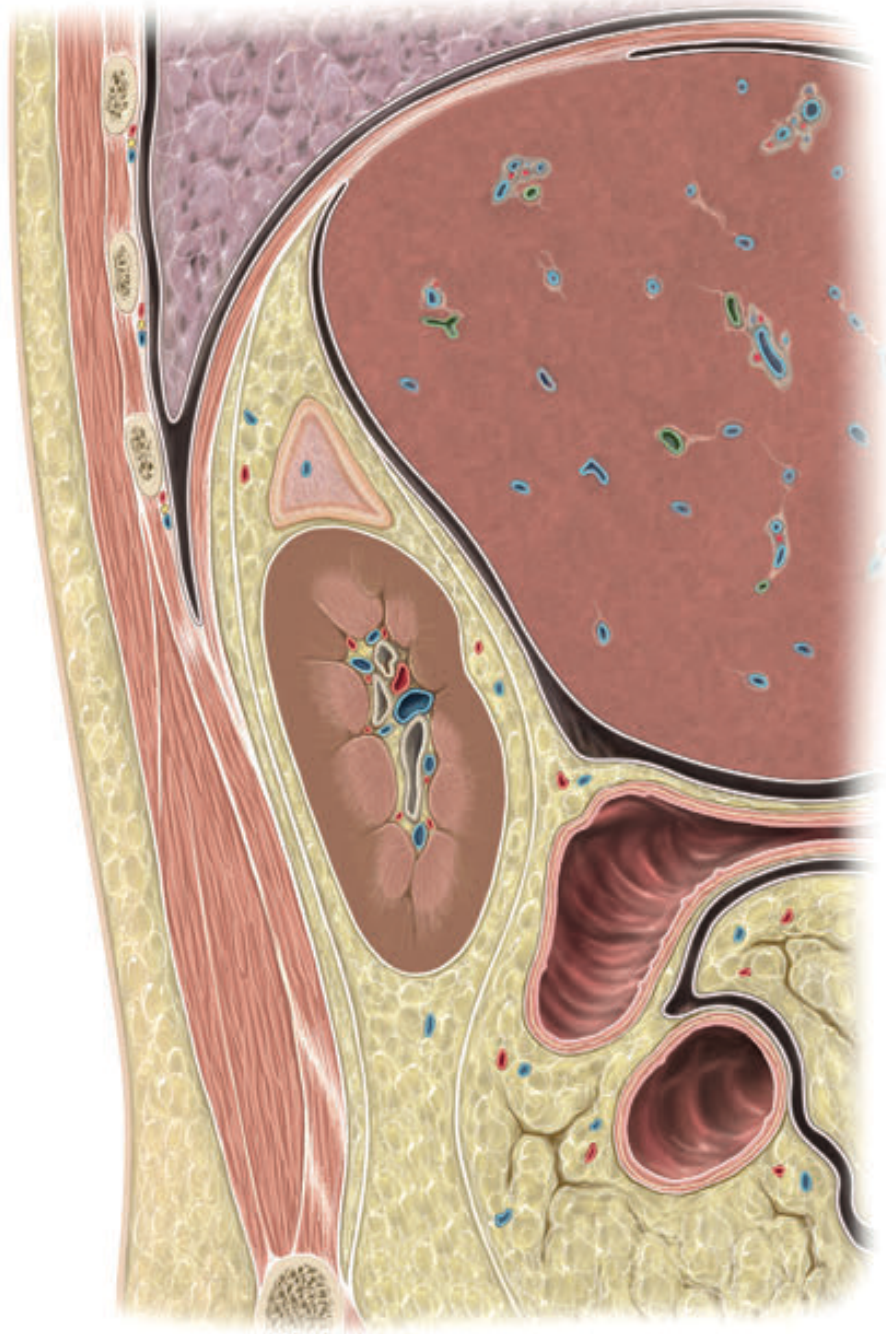



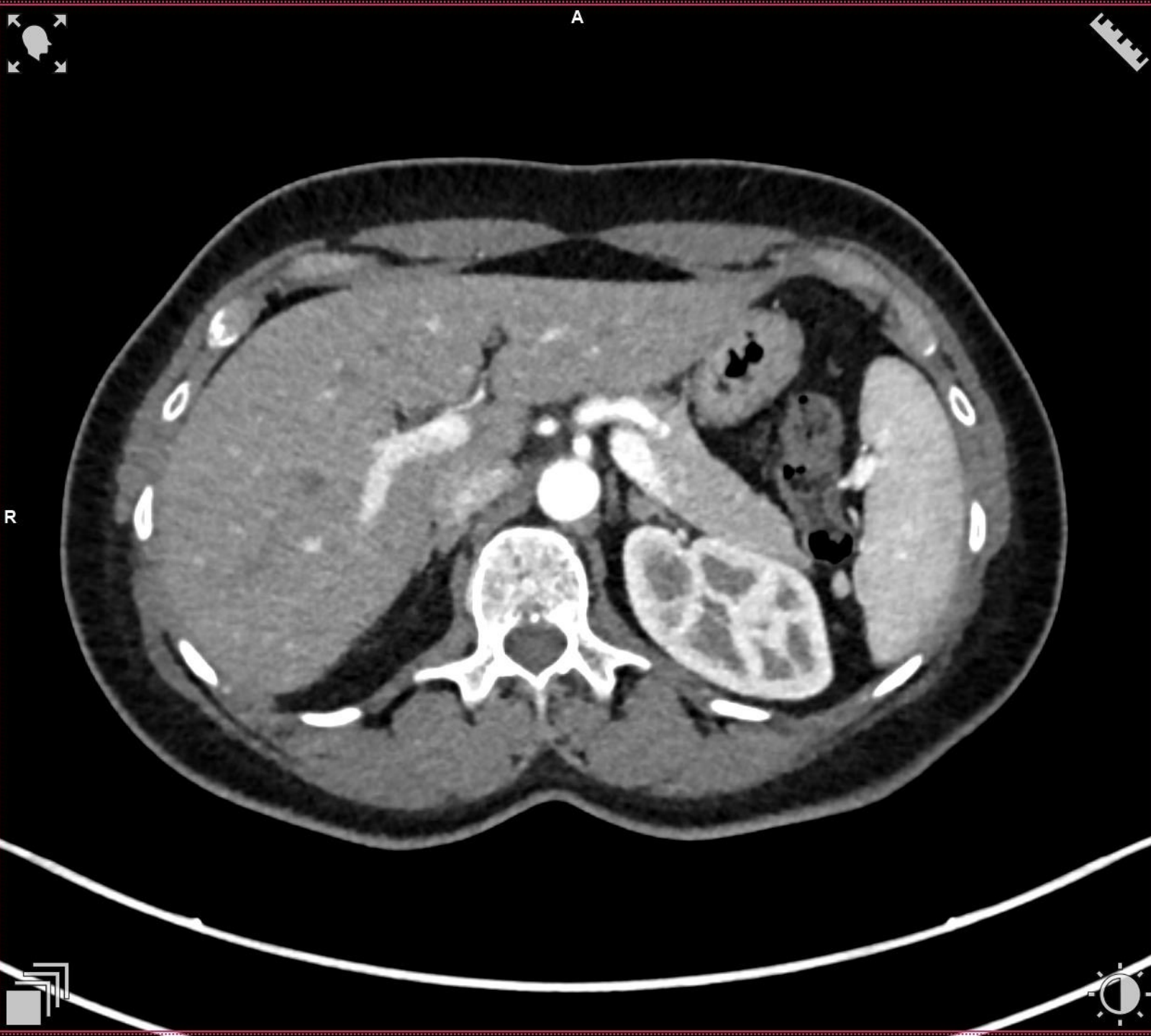

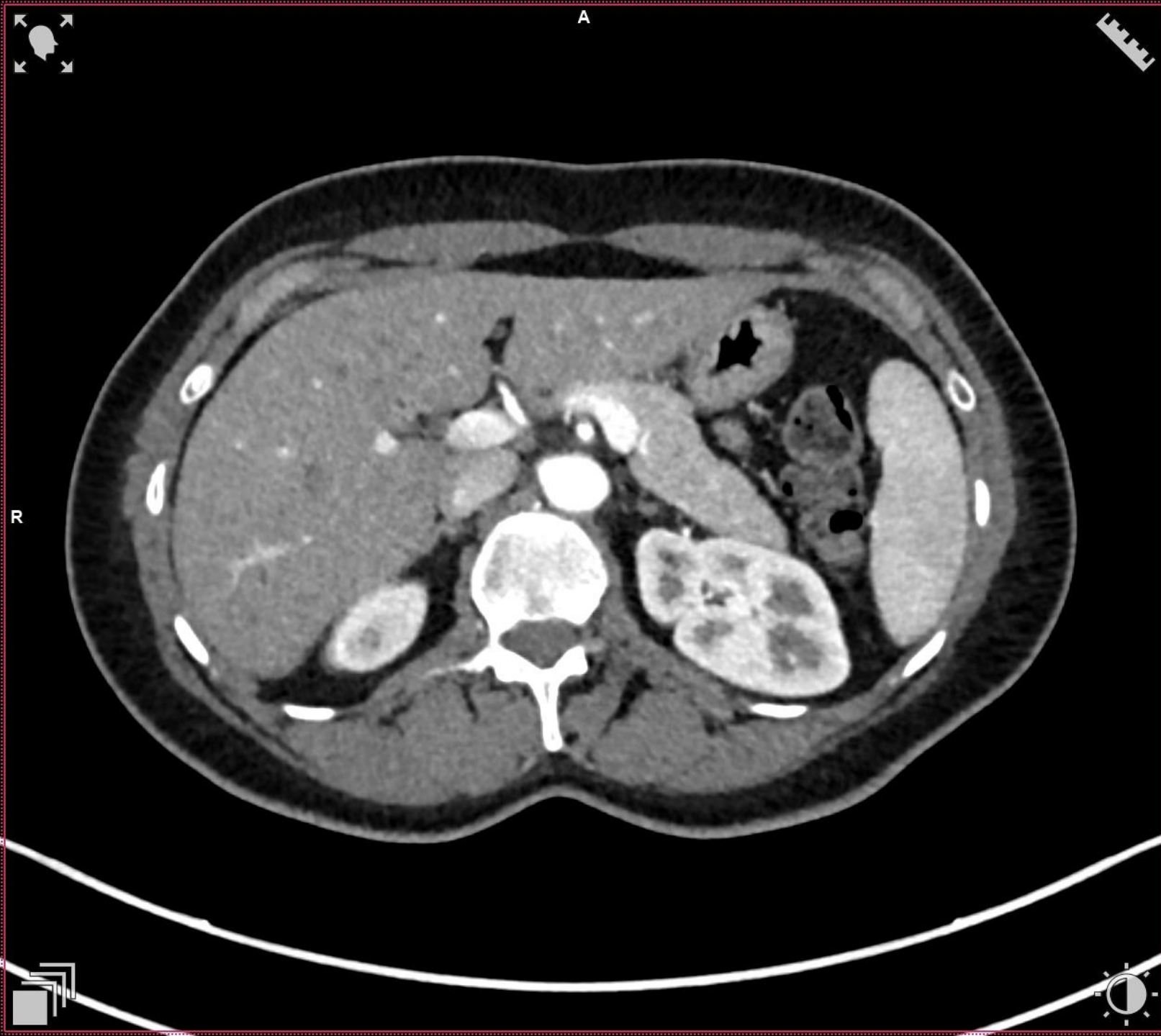

A



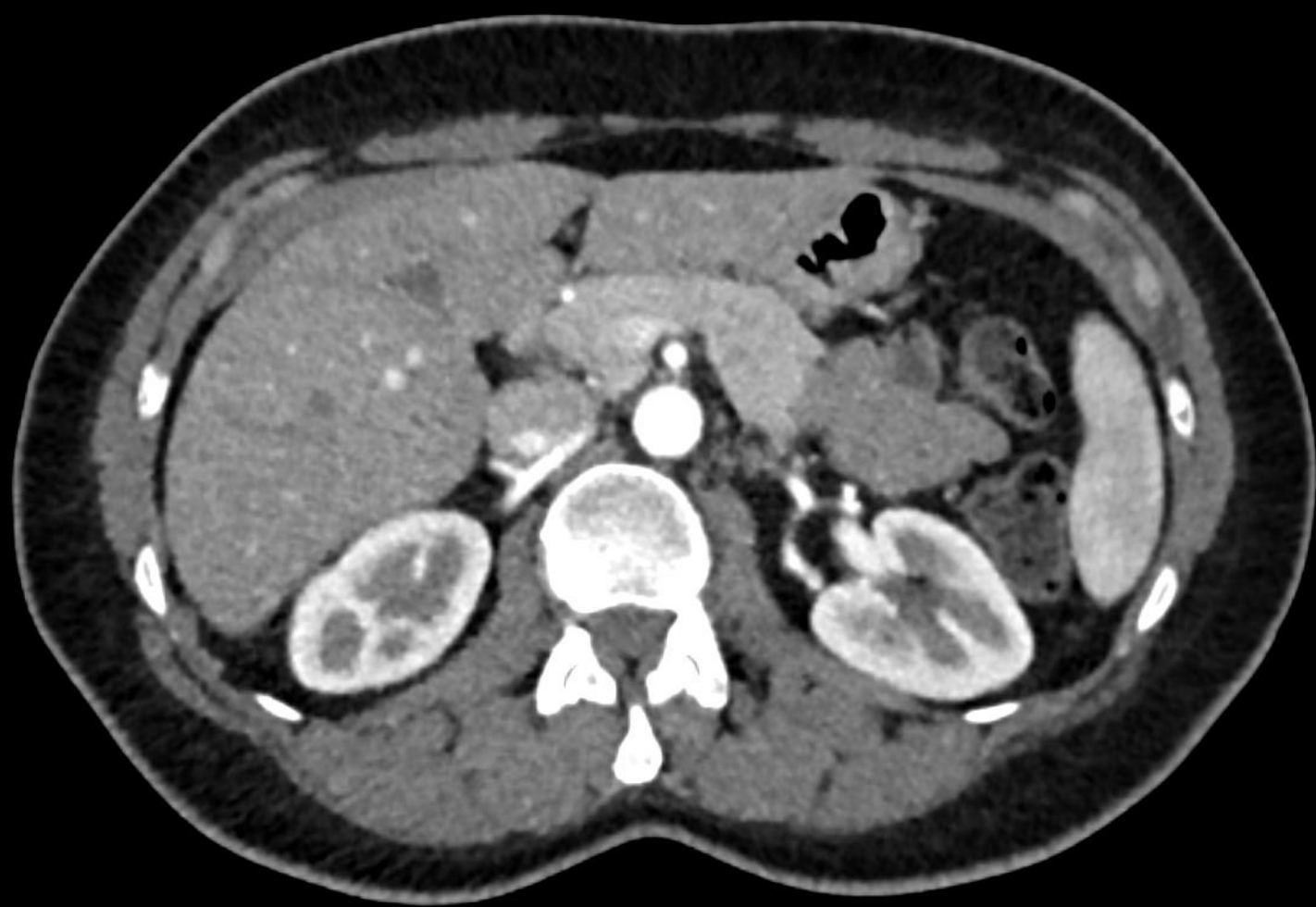

R















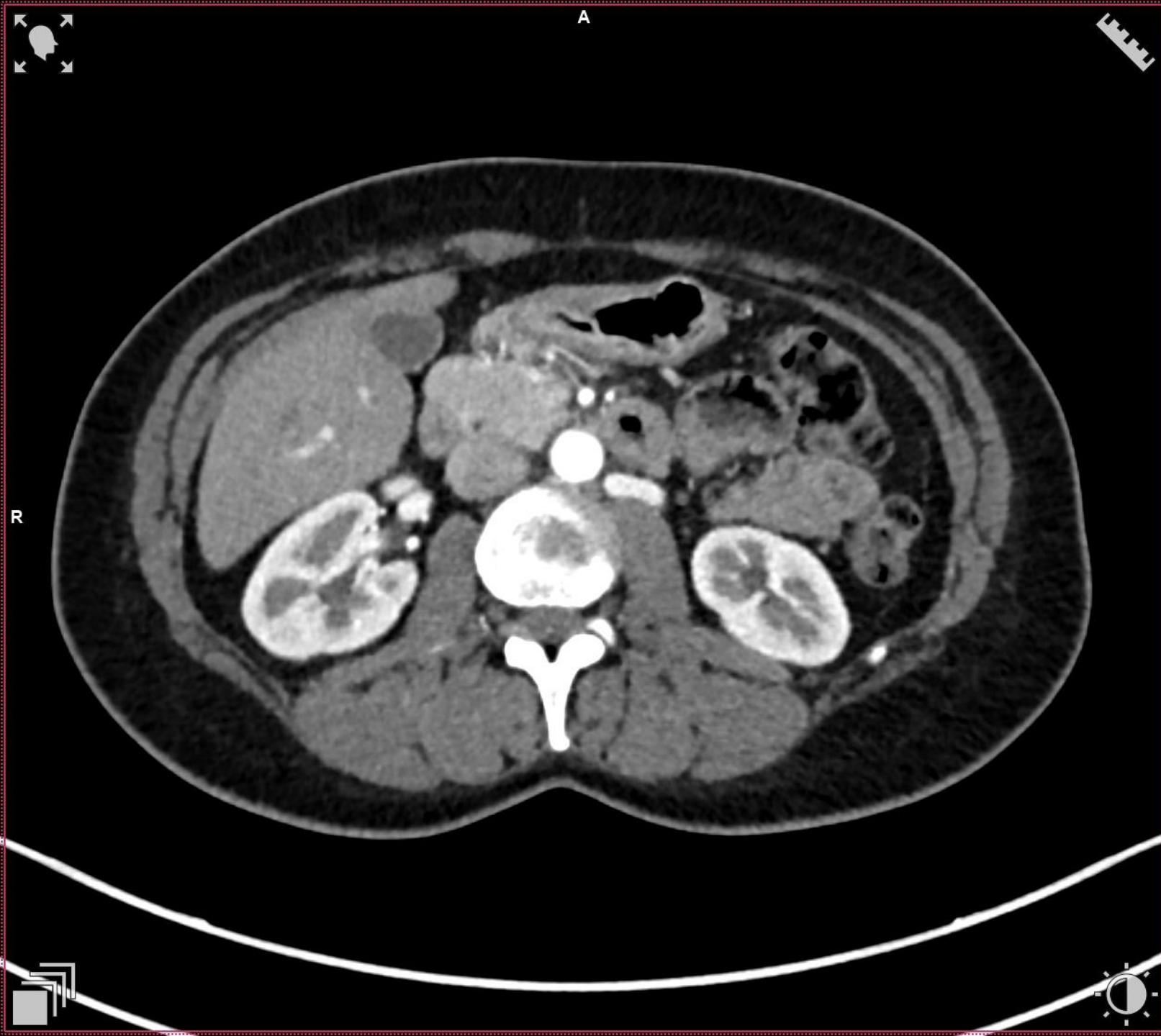

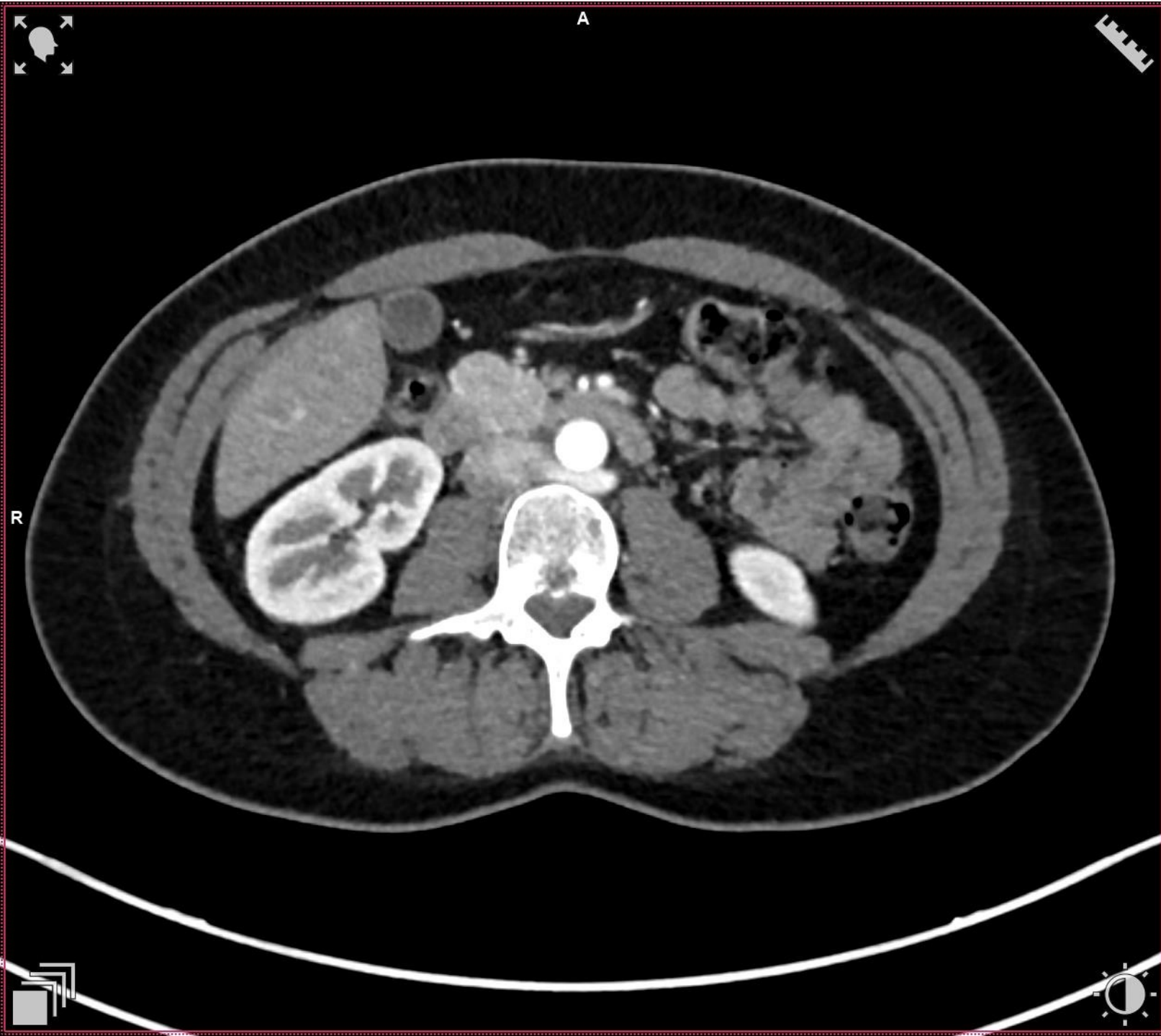

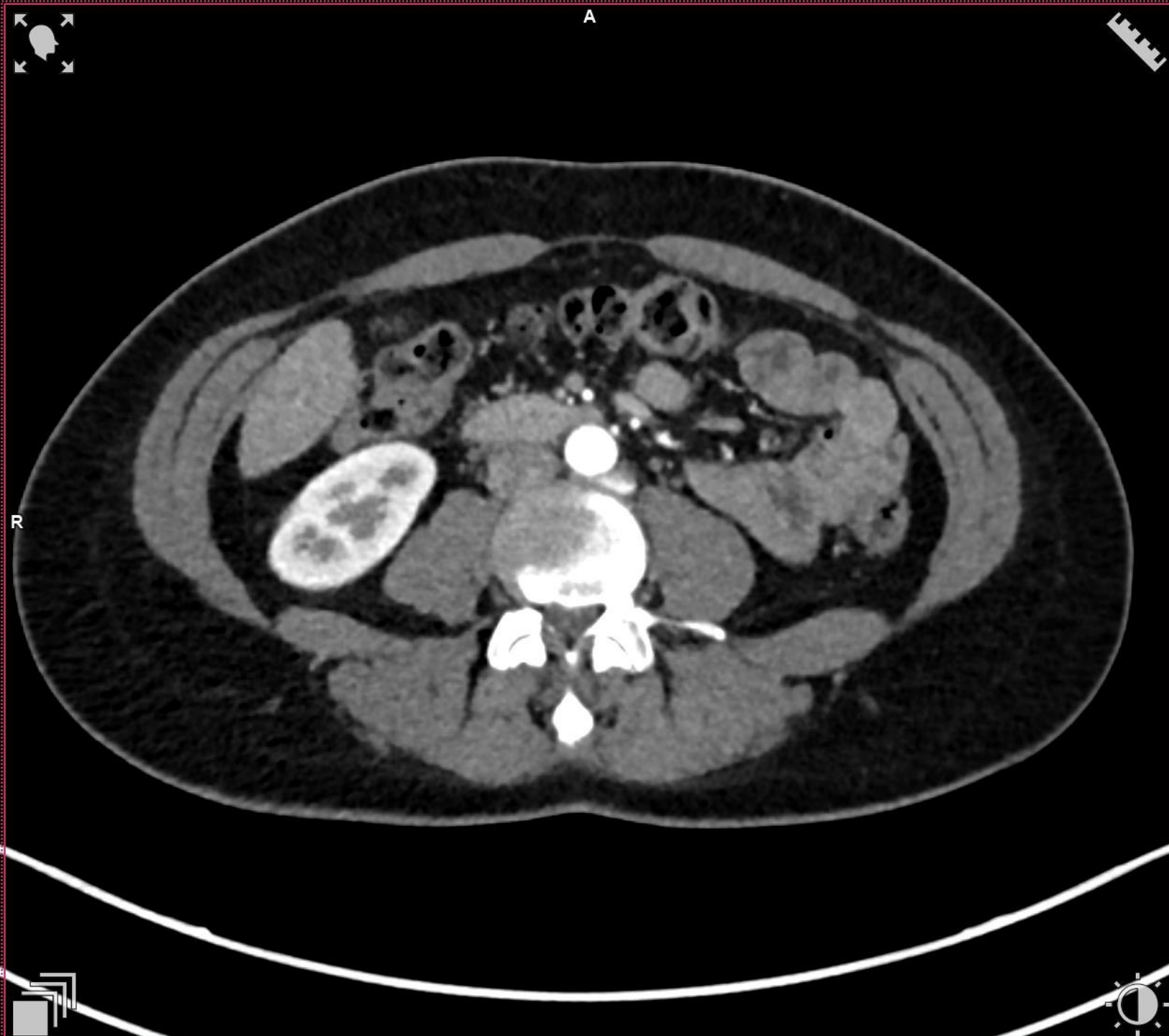

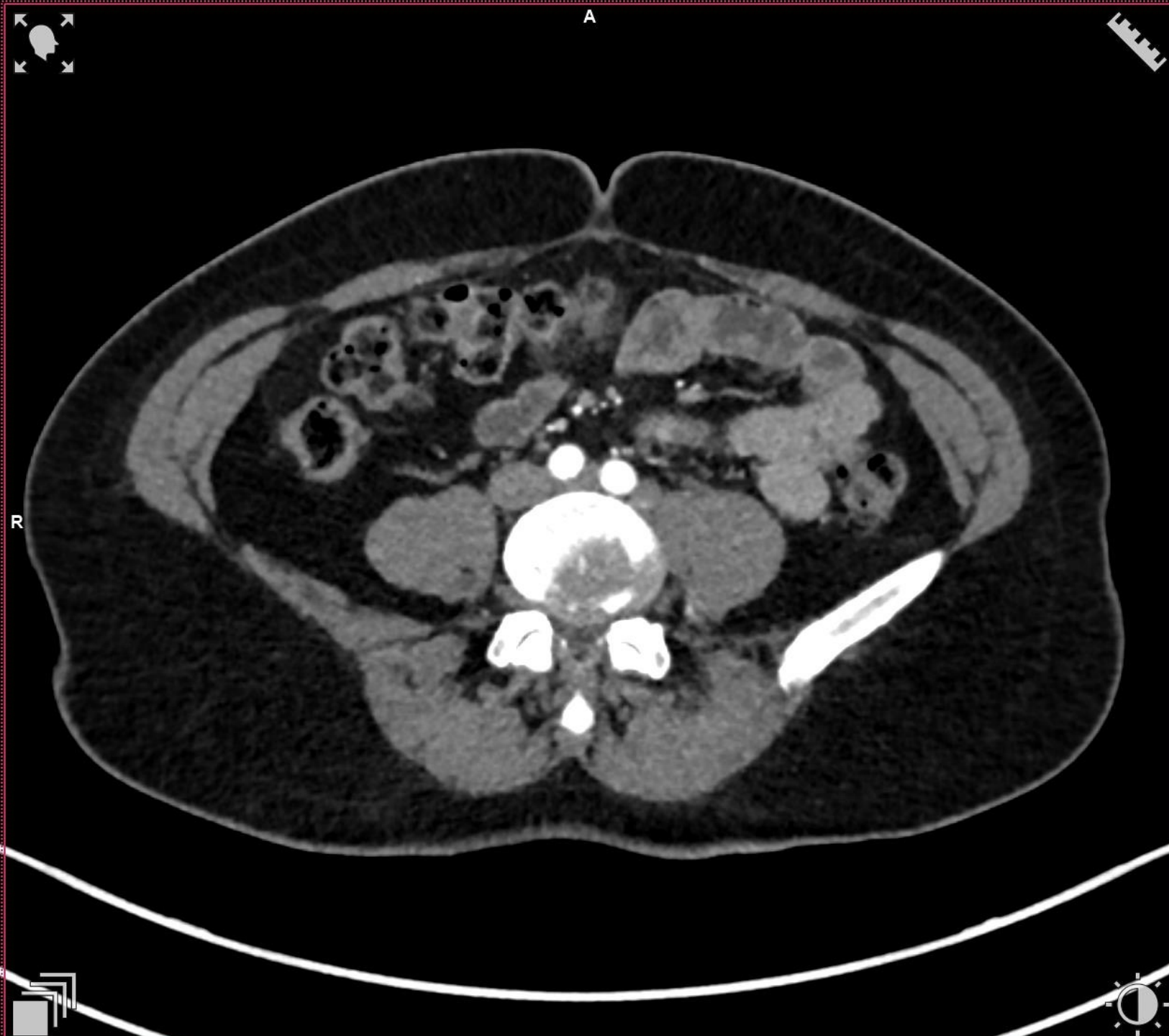

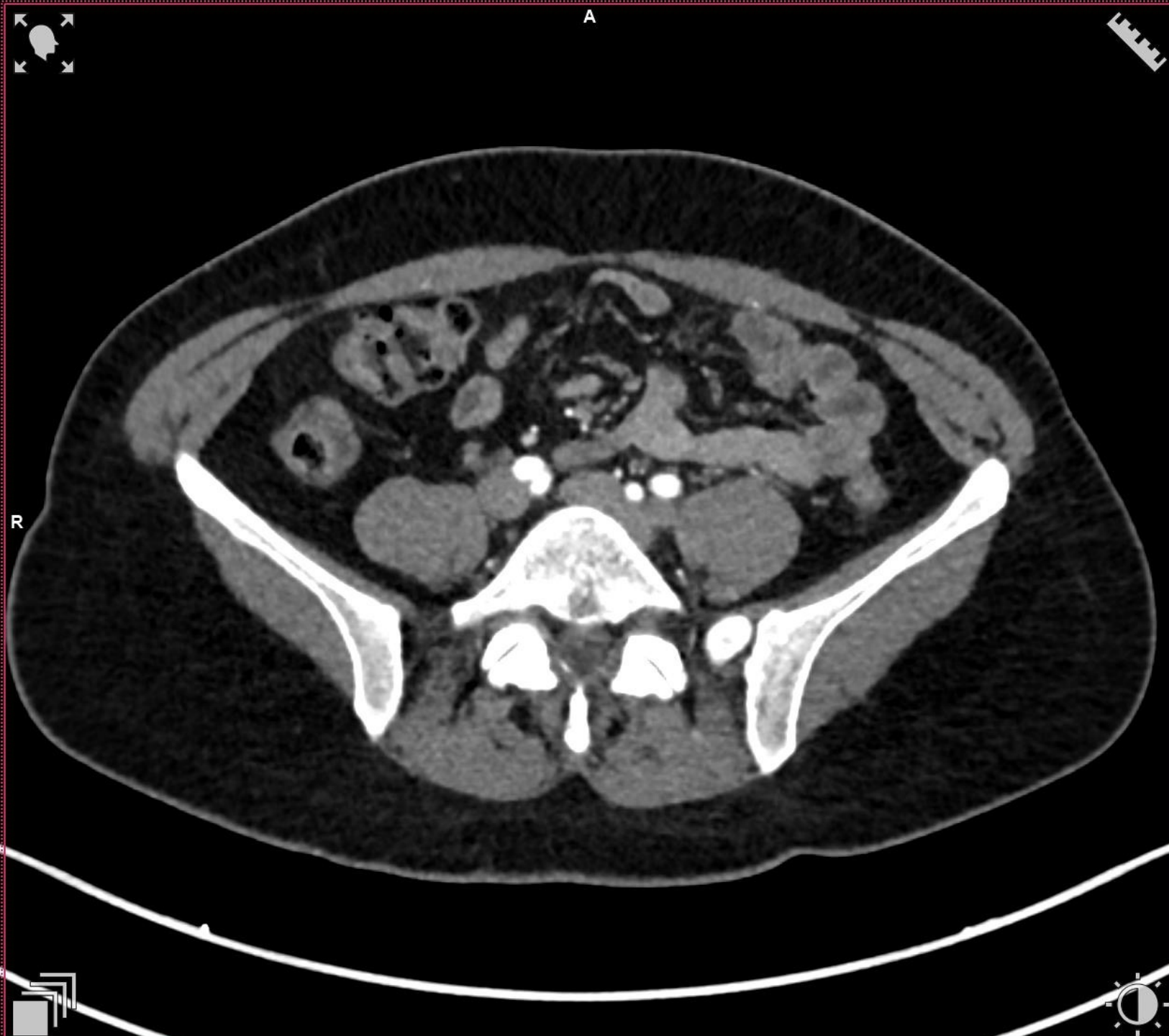

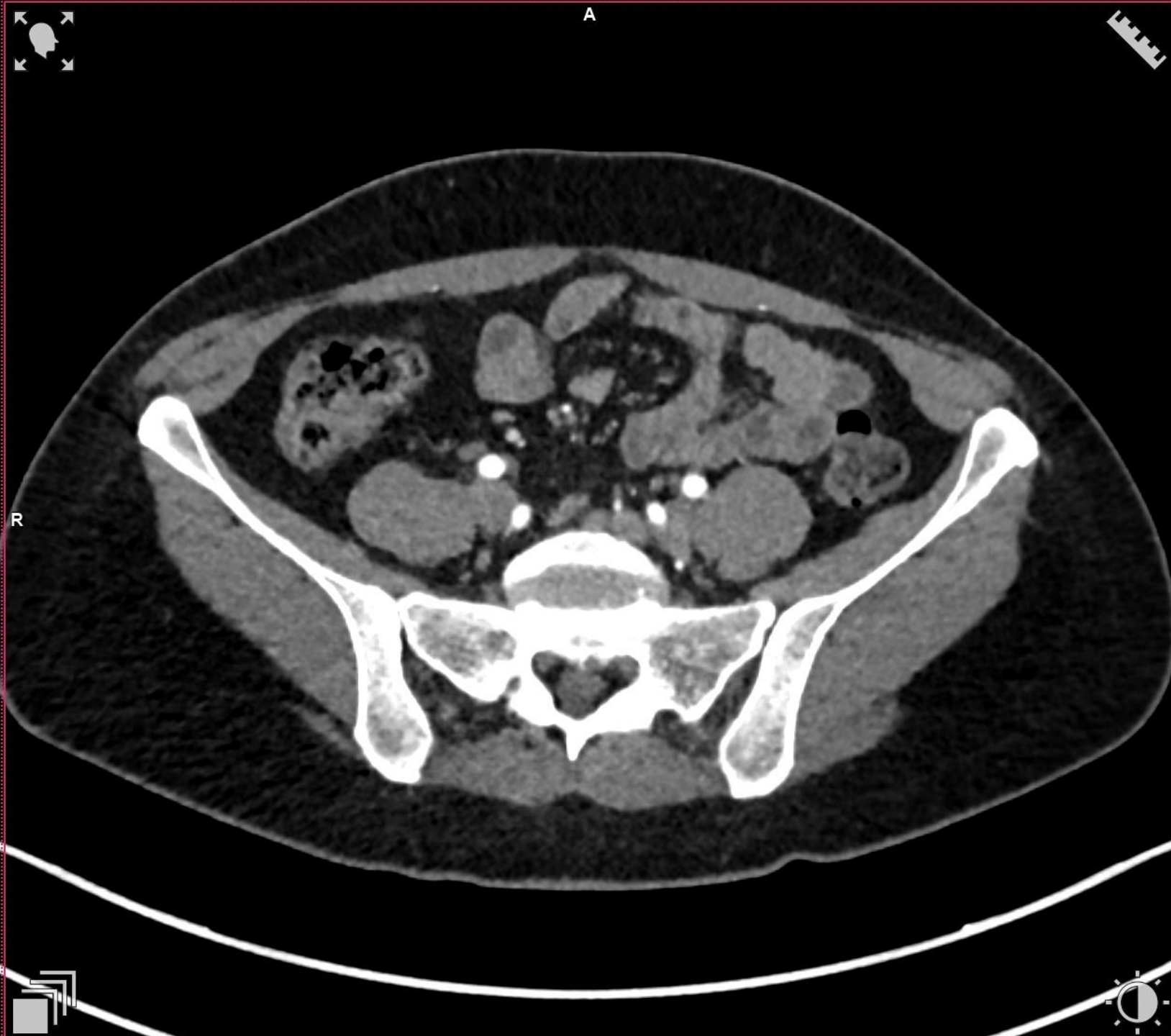

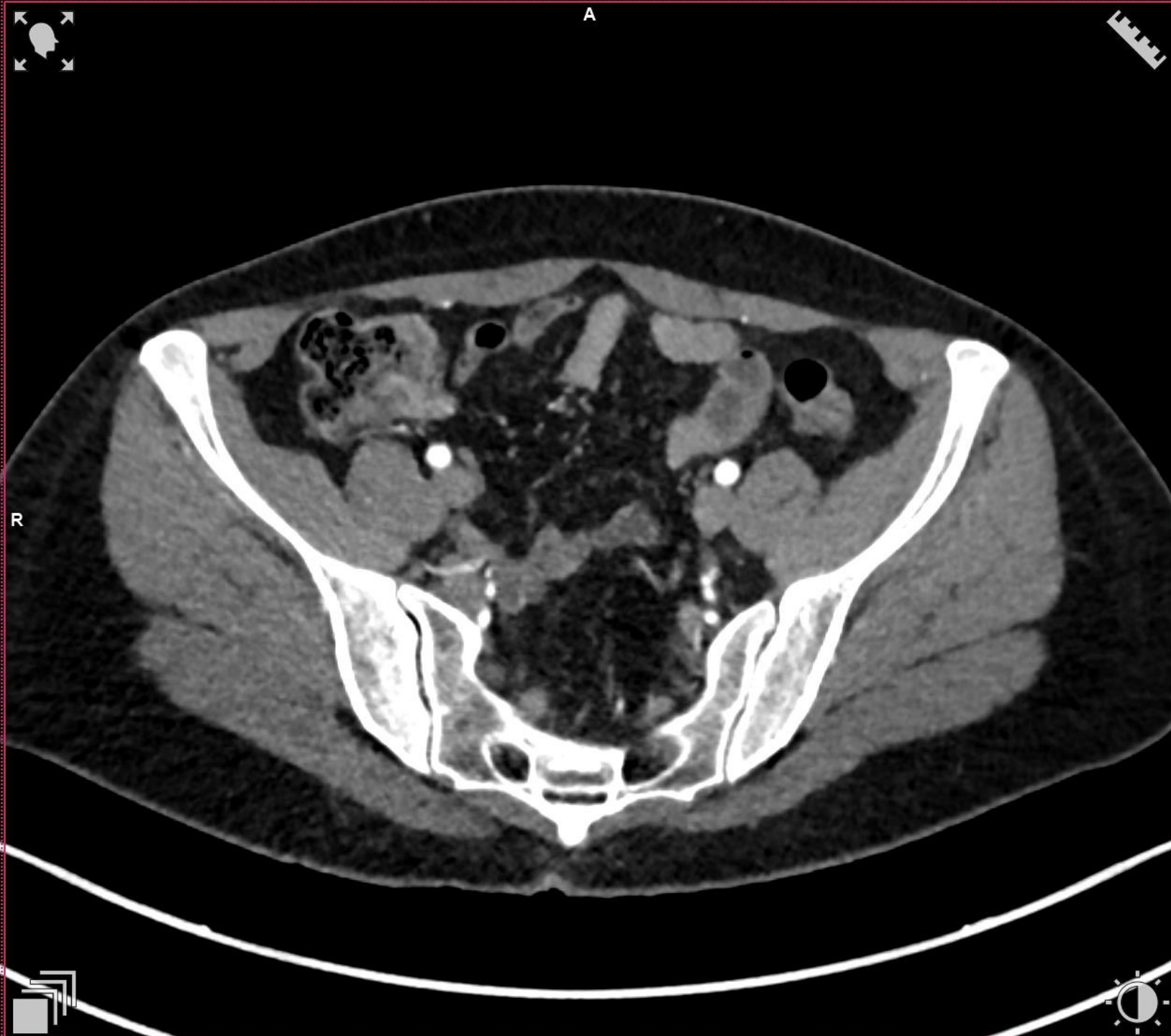

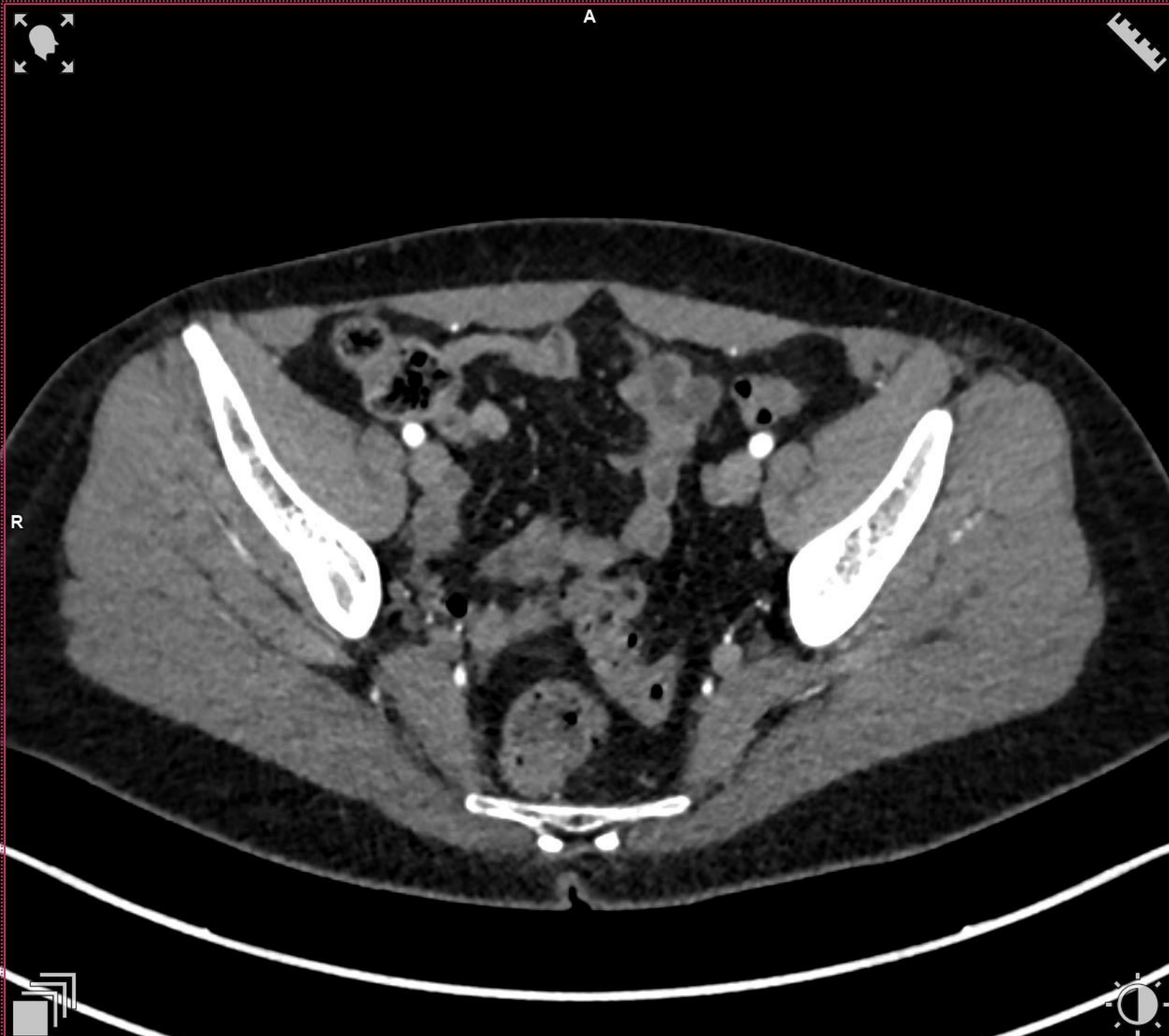

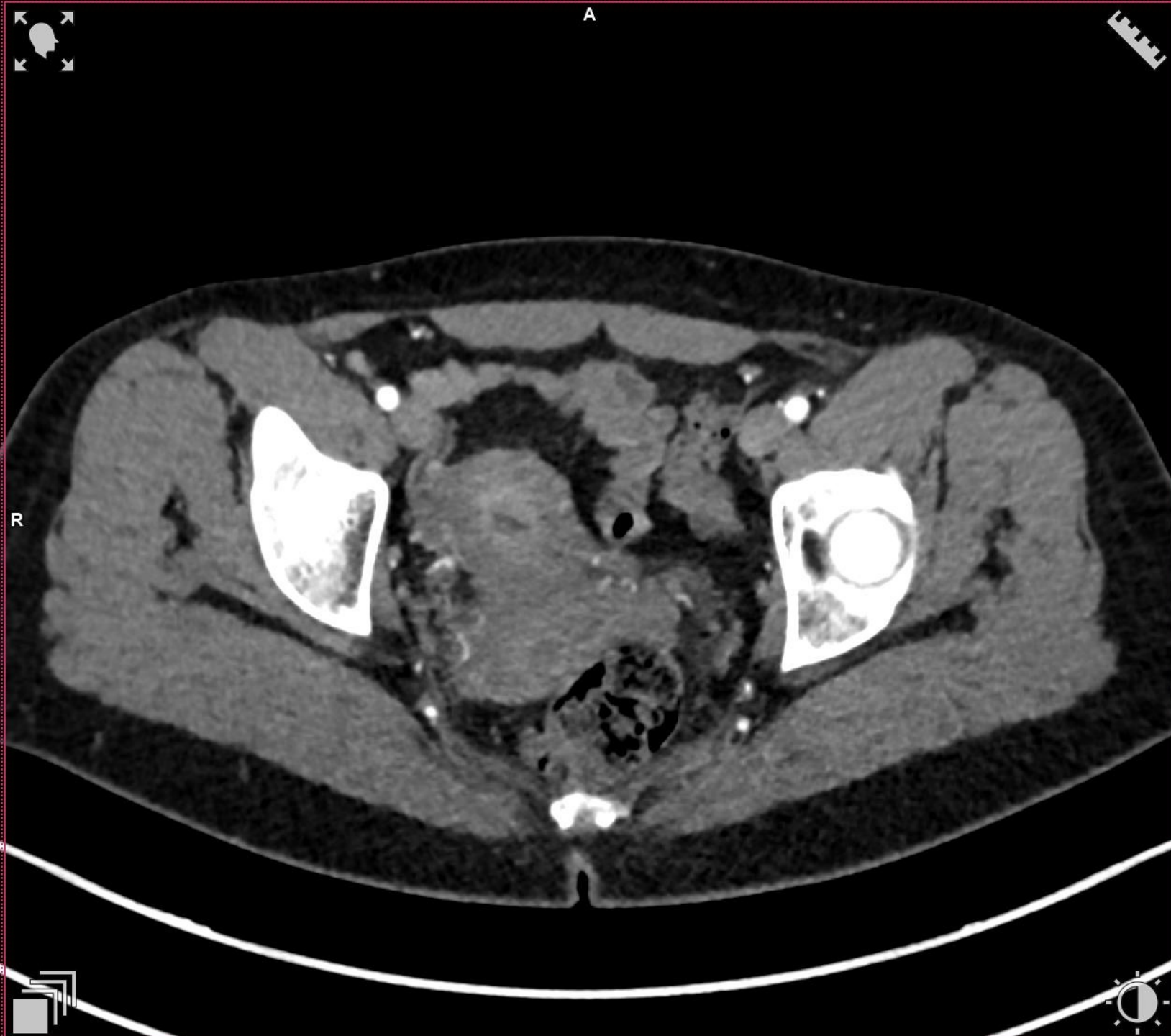

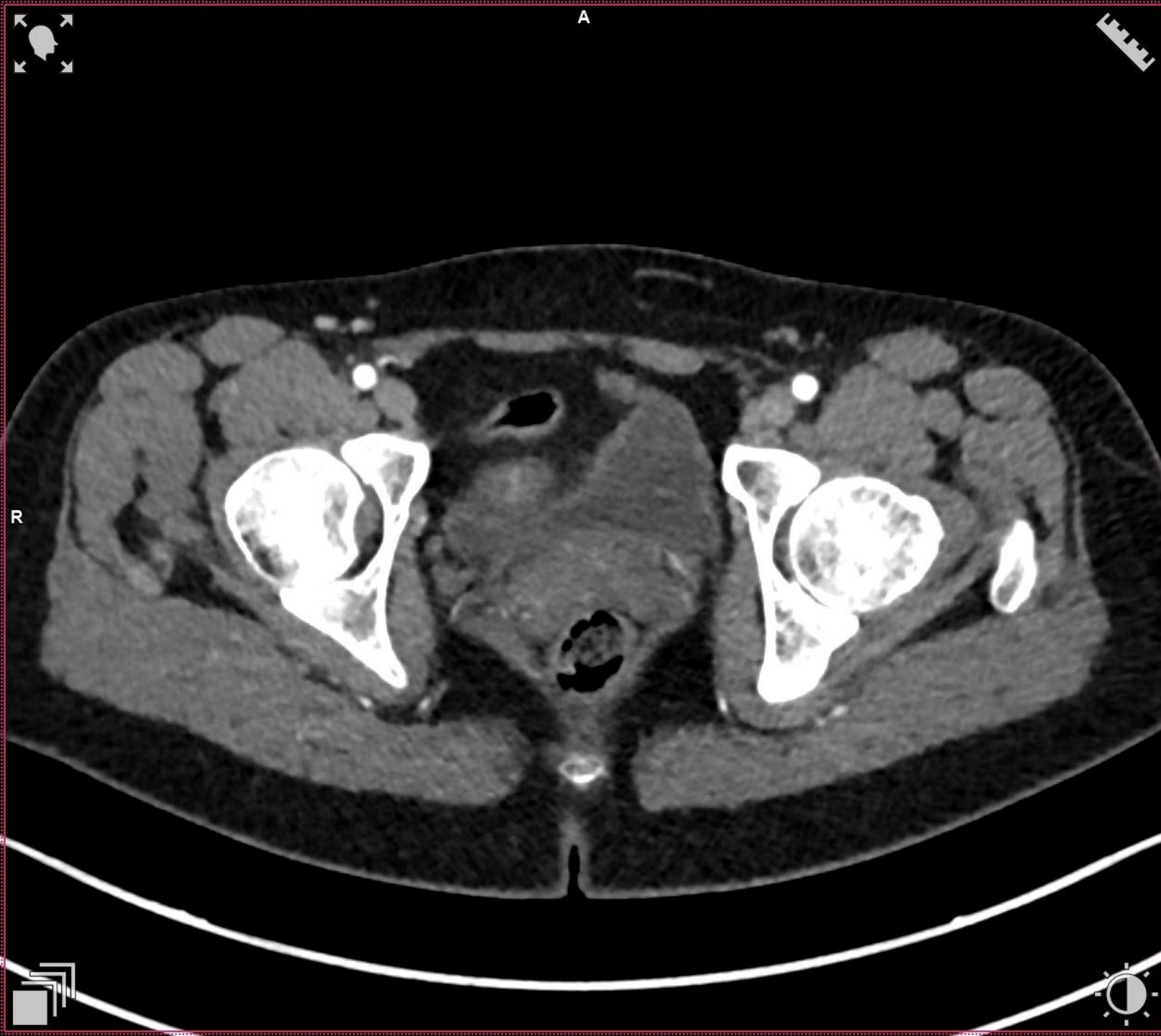

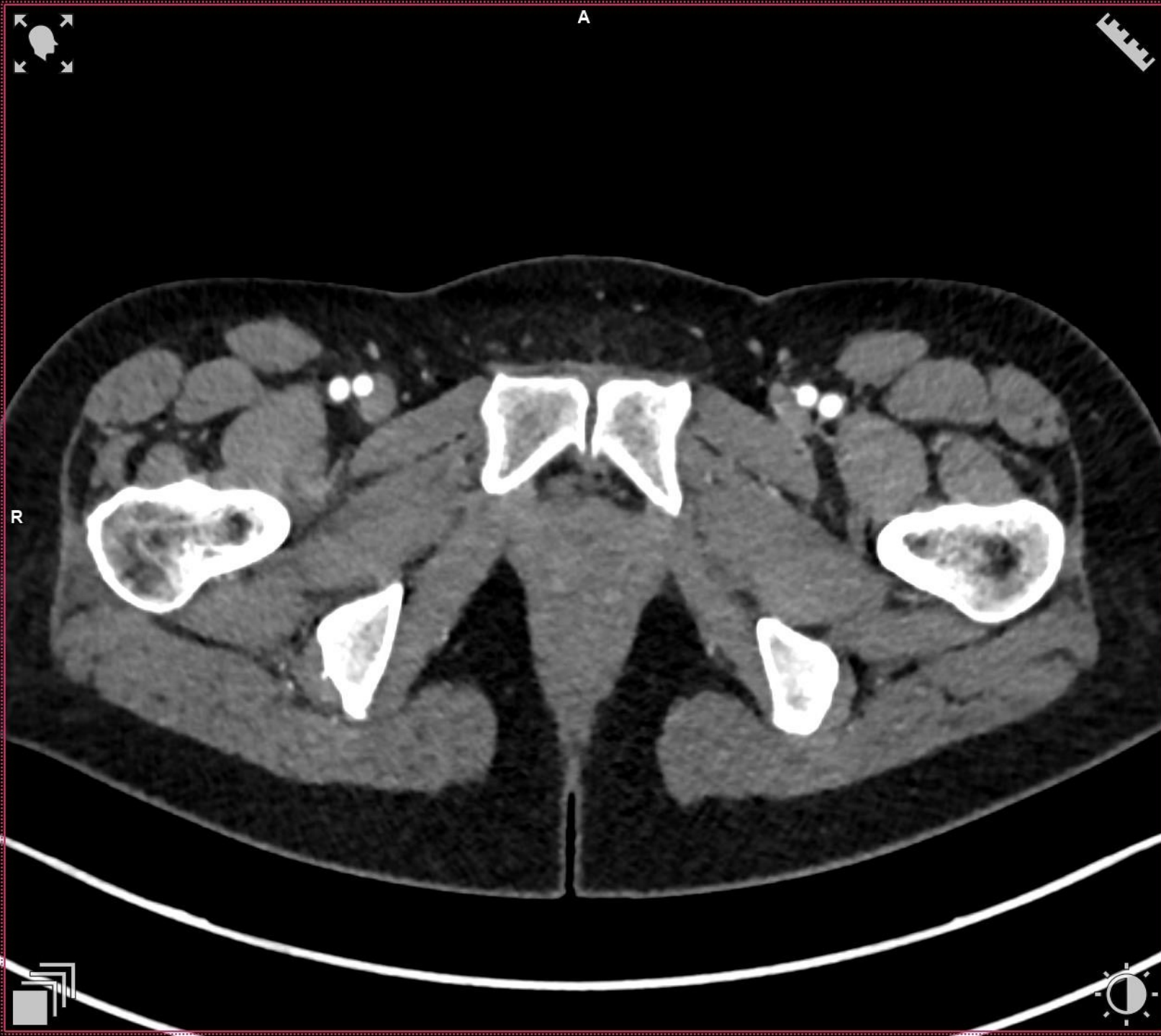

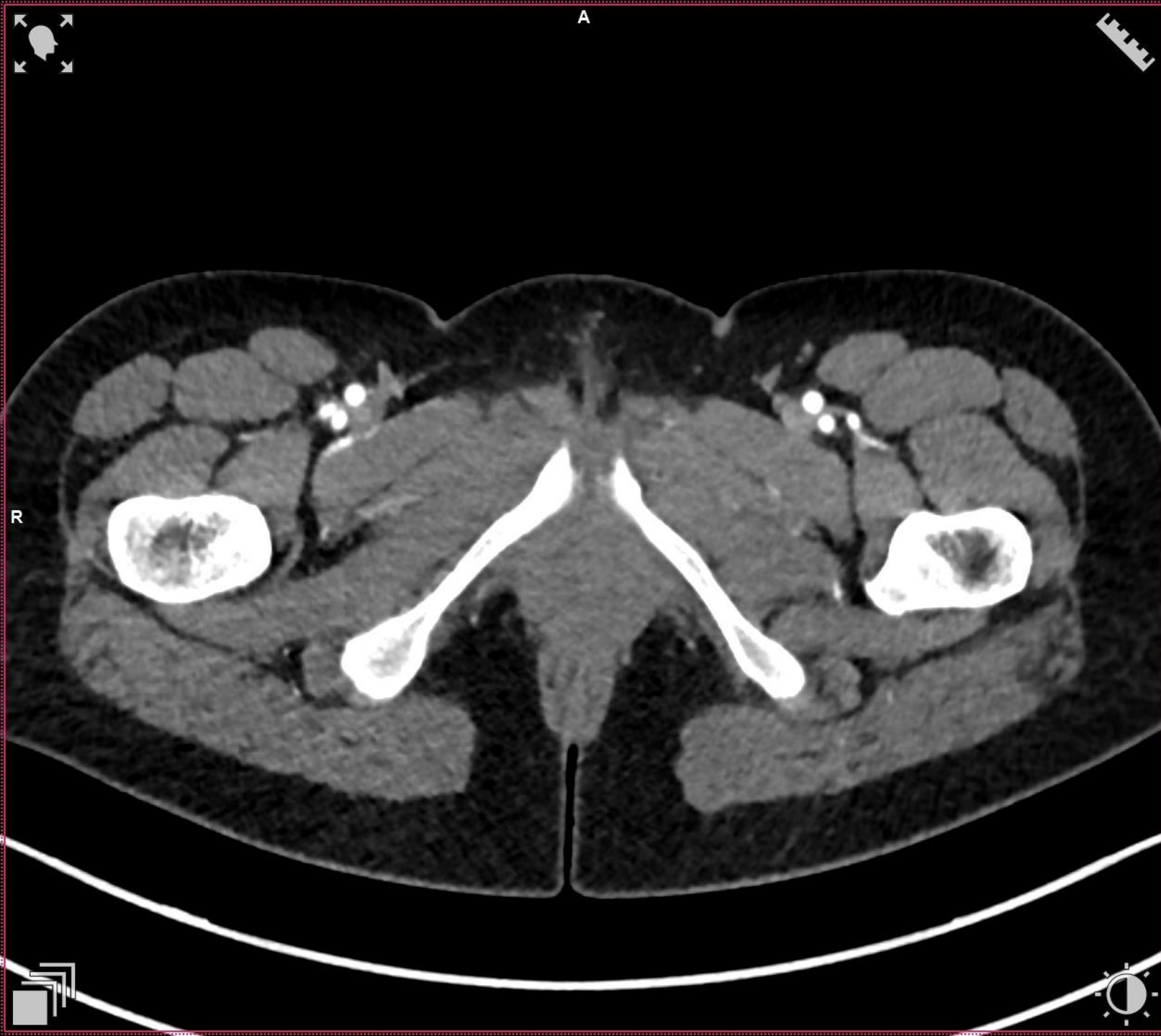

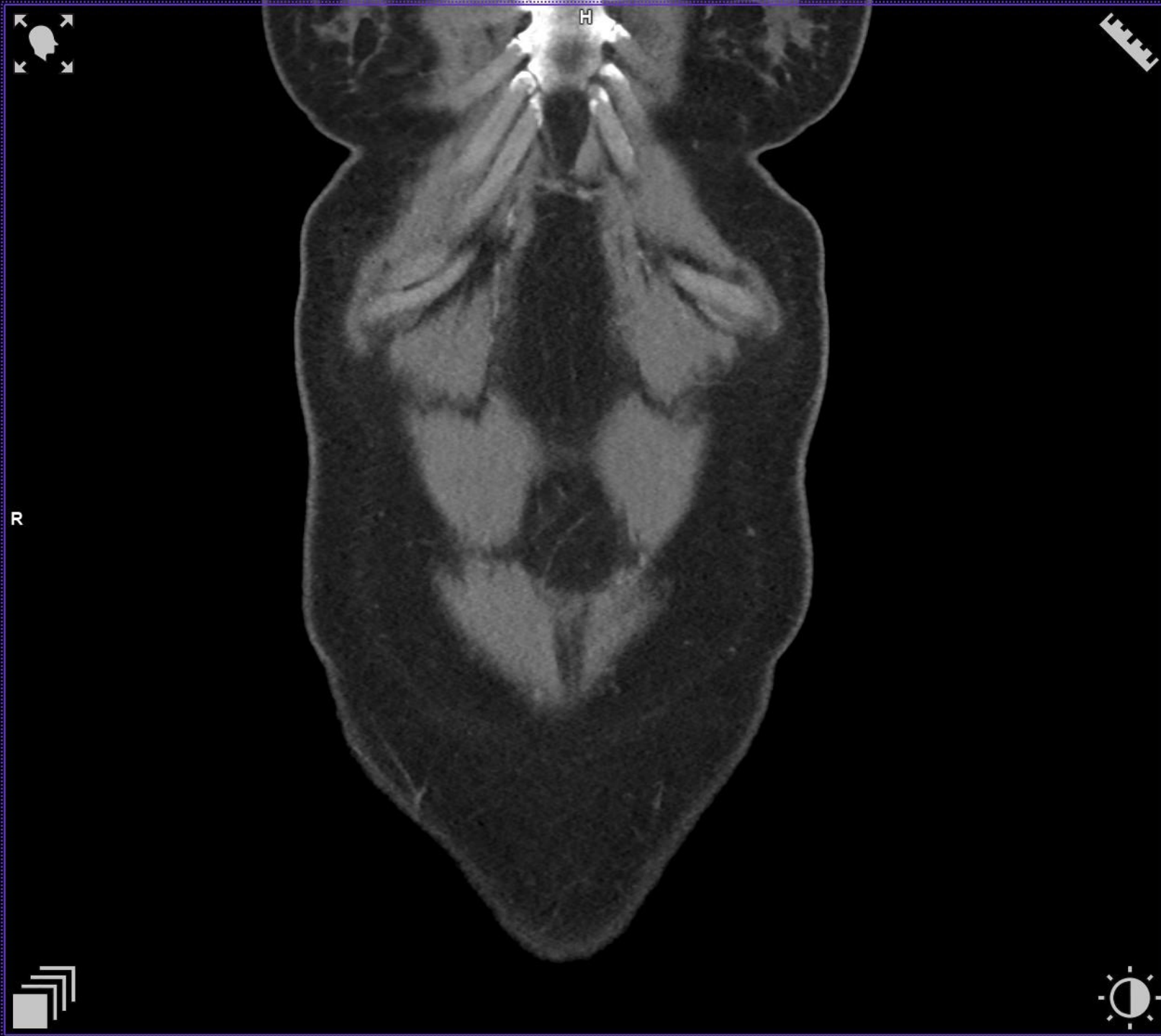

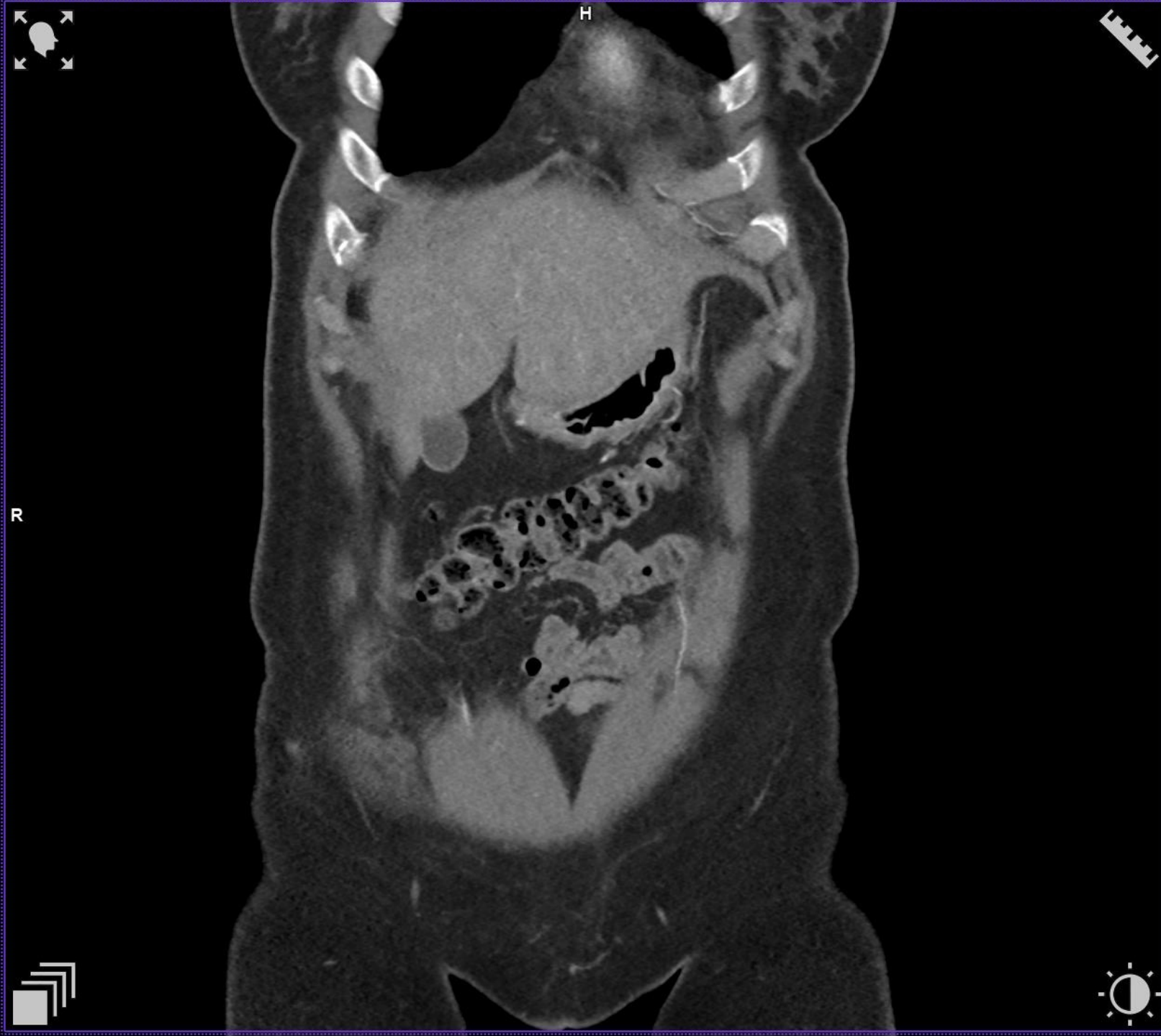

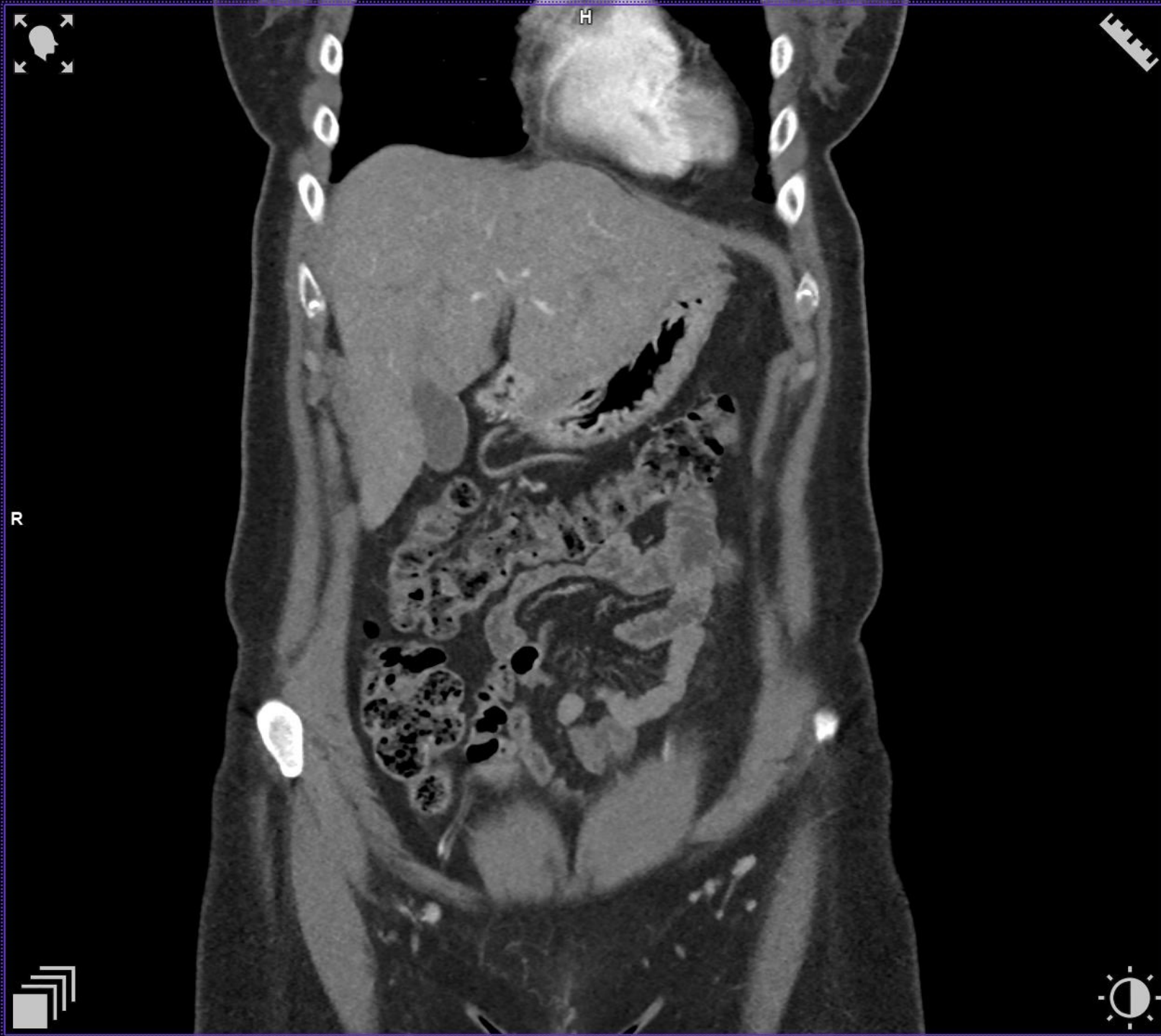

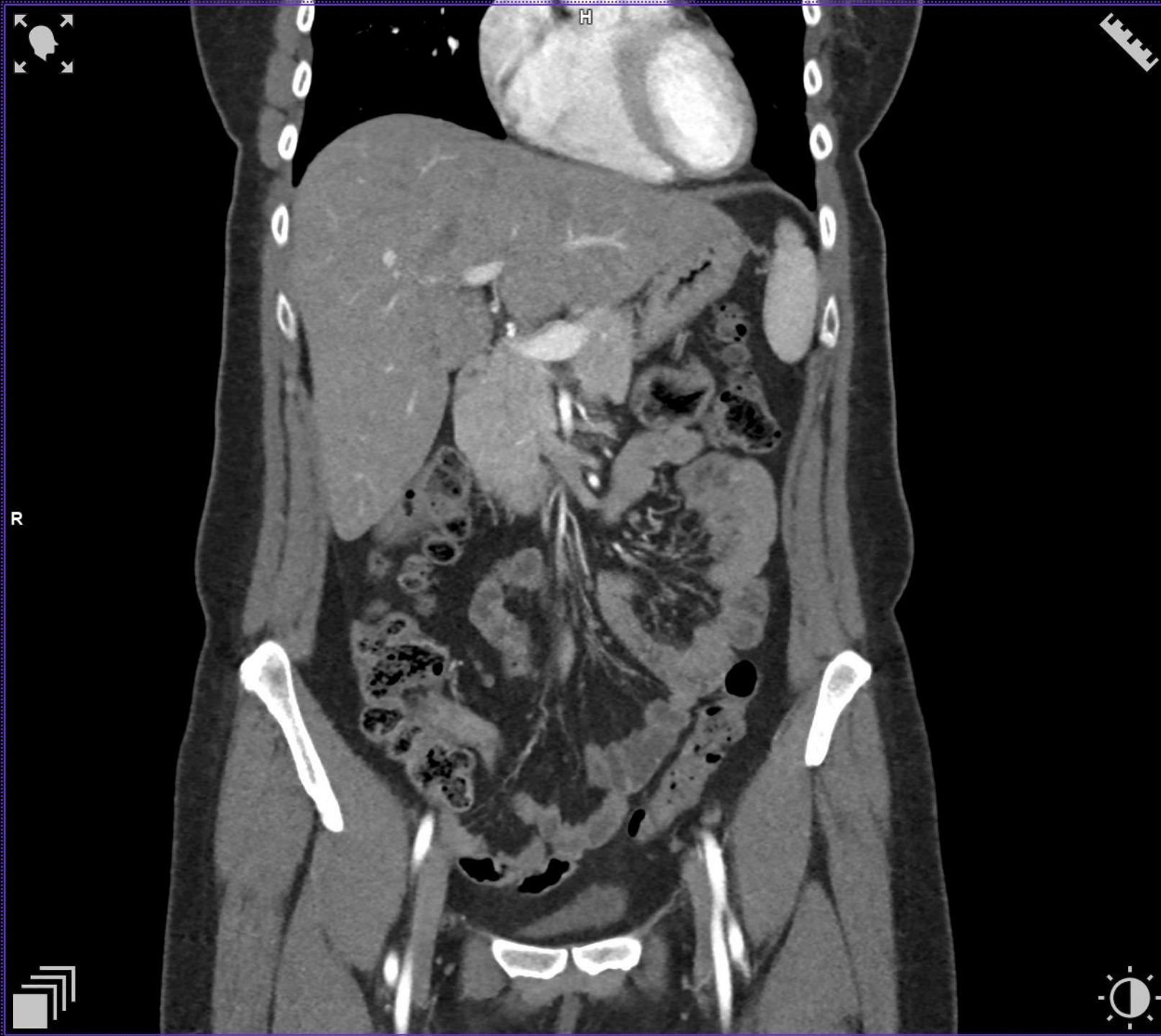

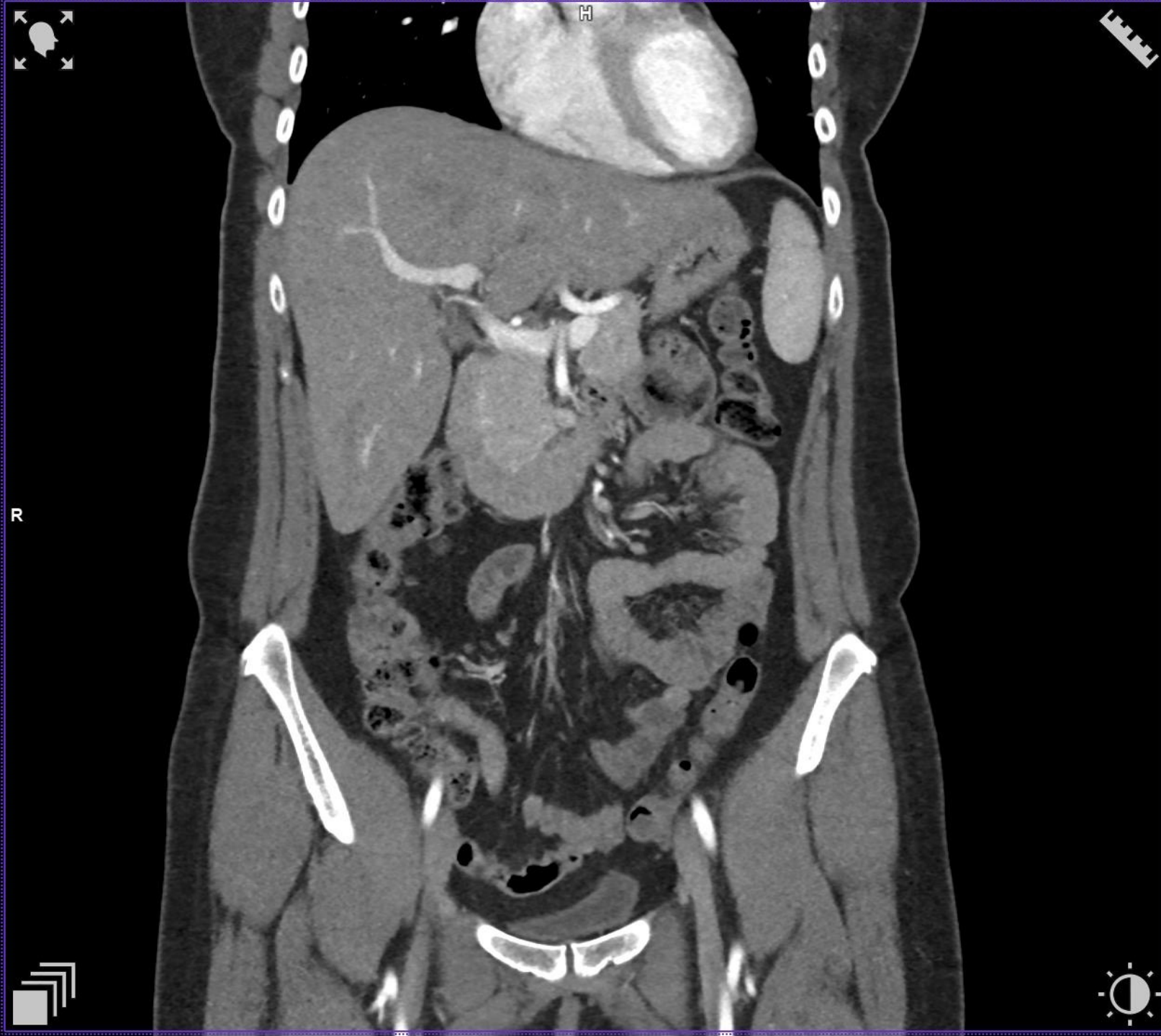

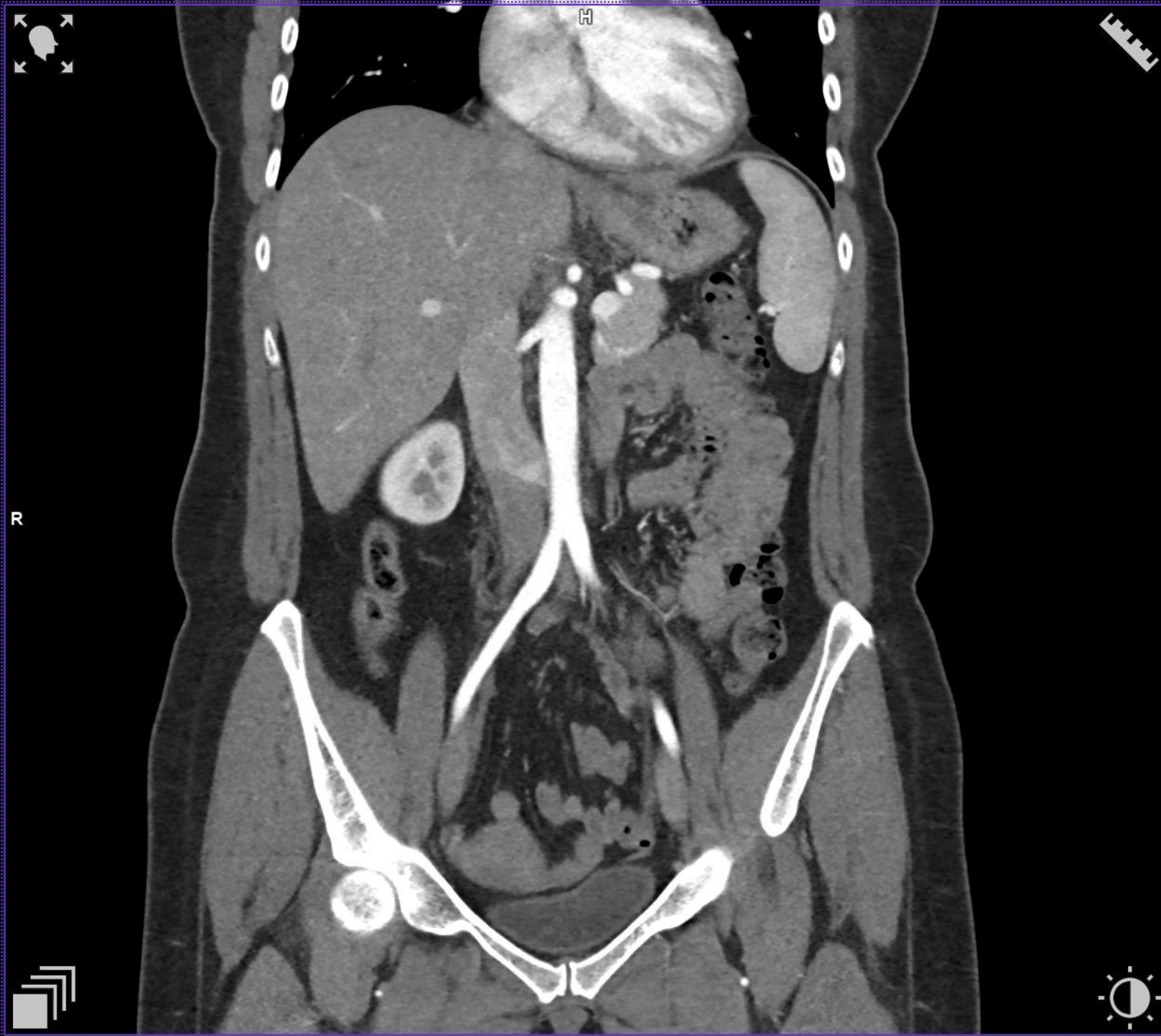

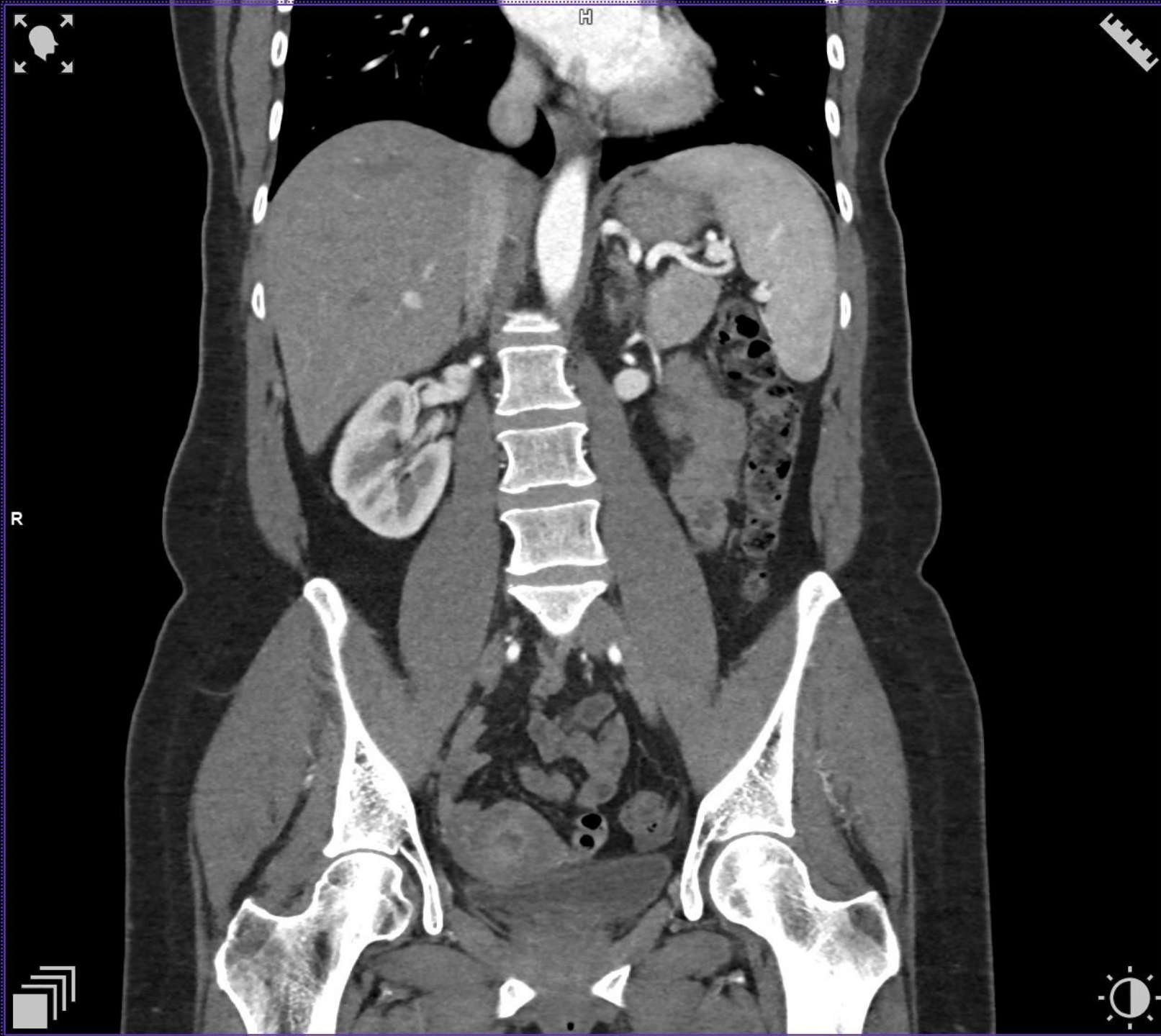

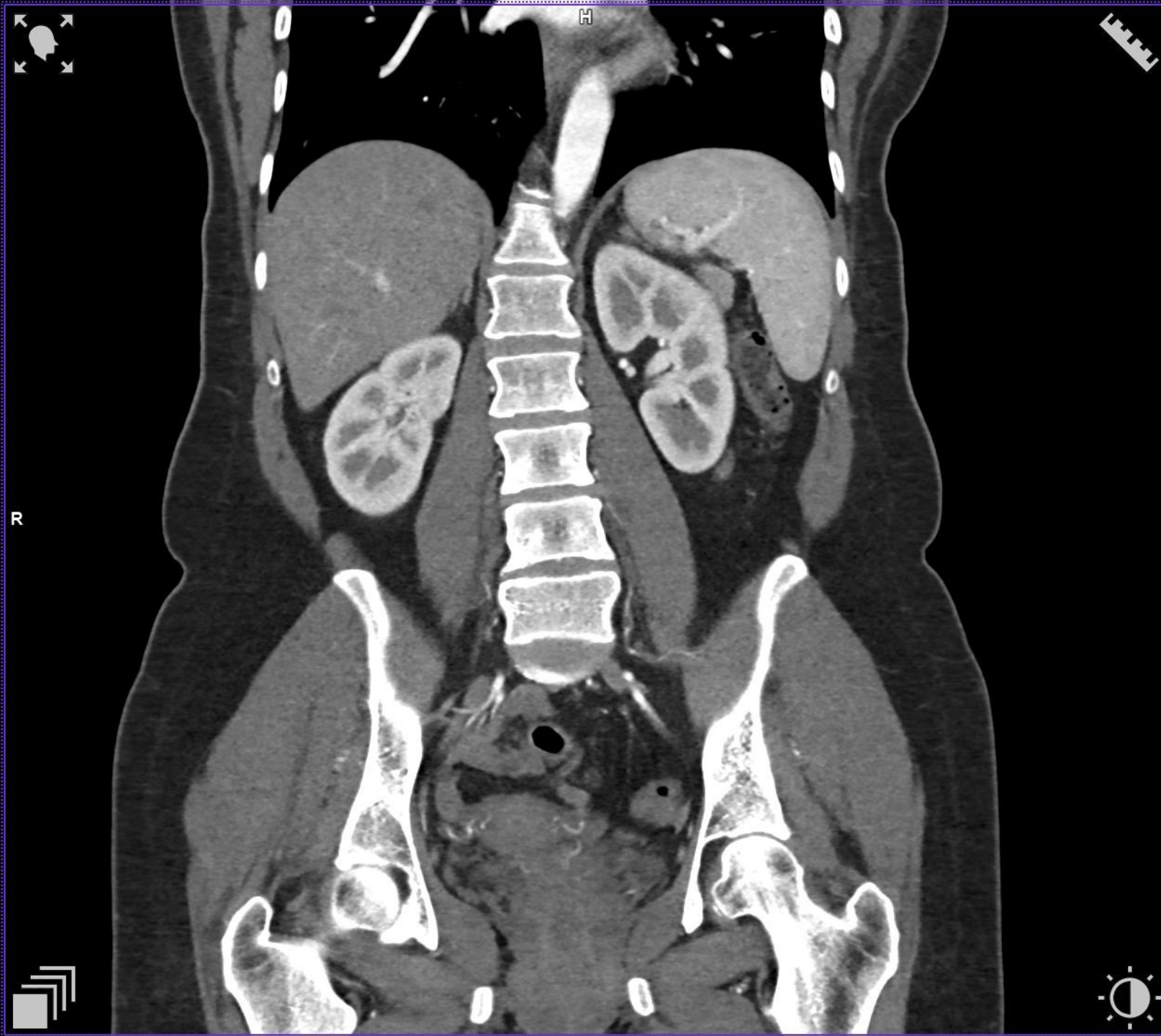

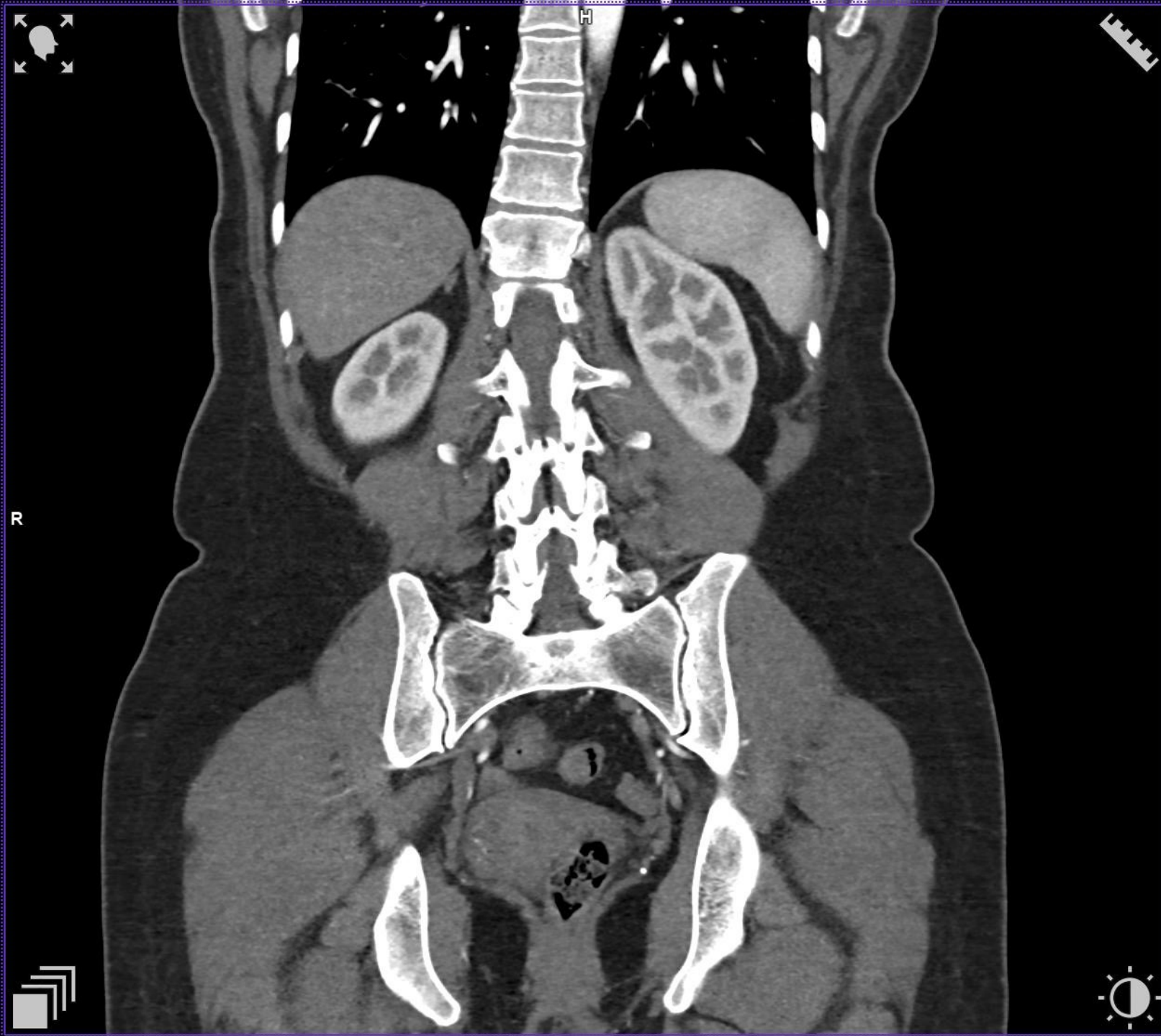

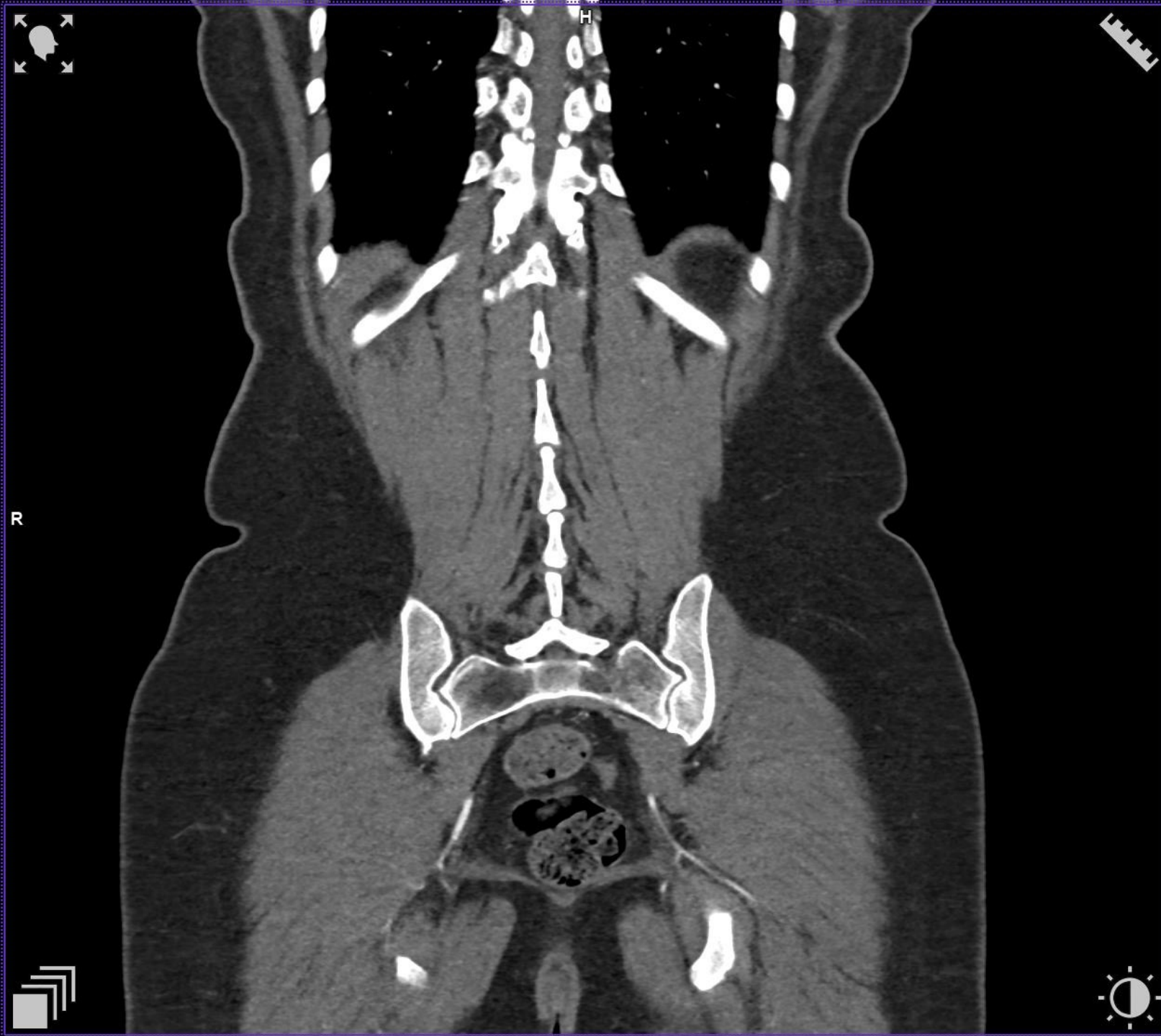

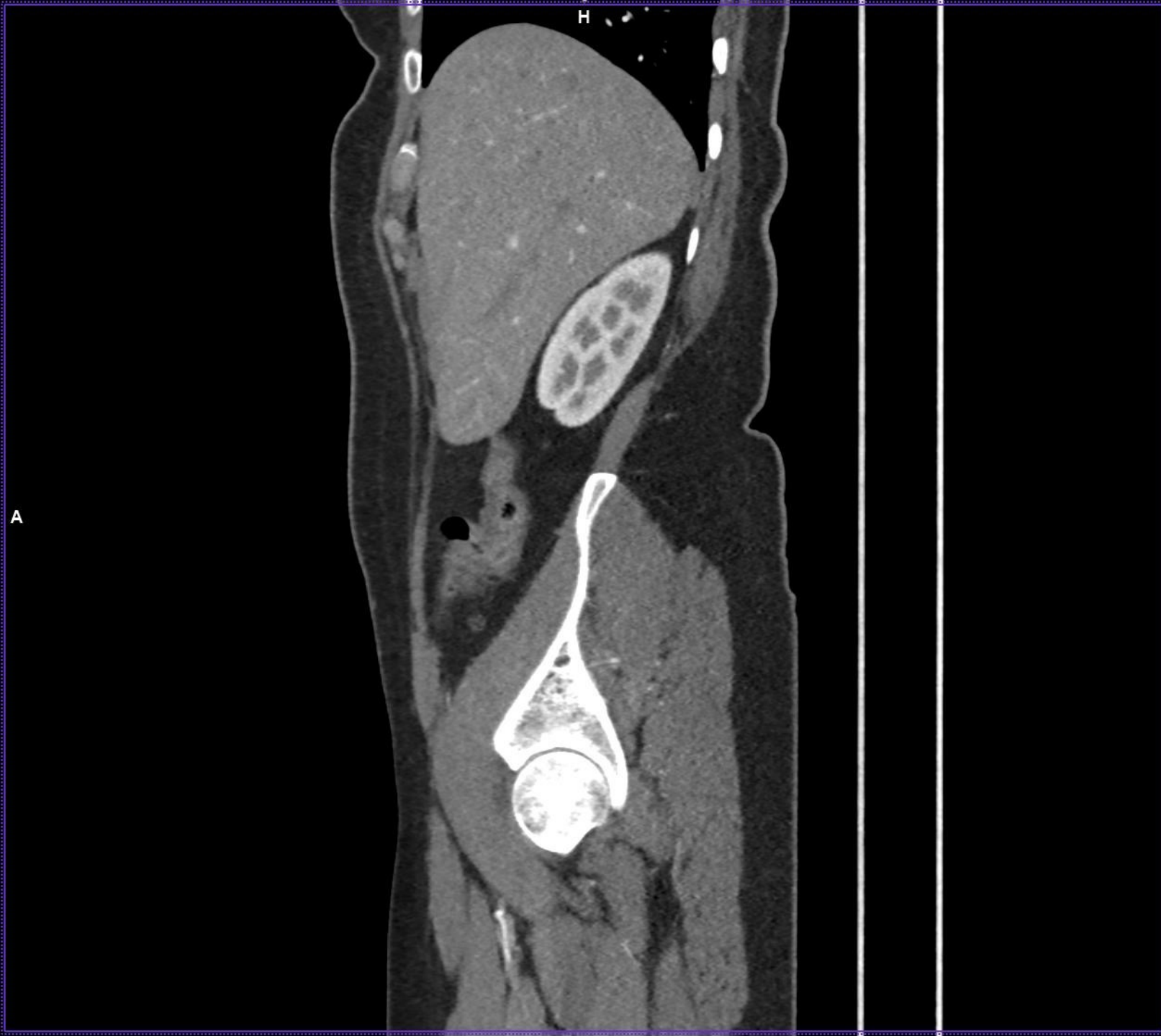

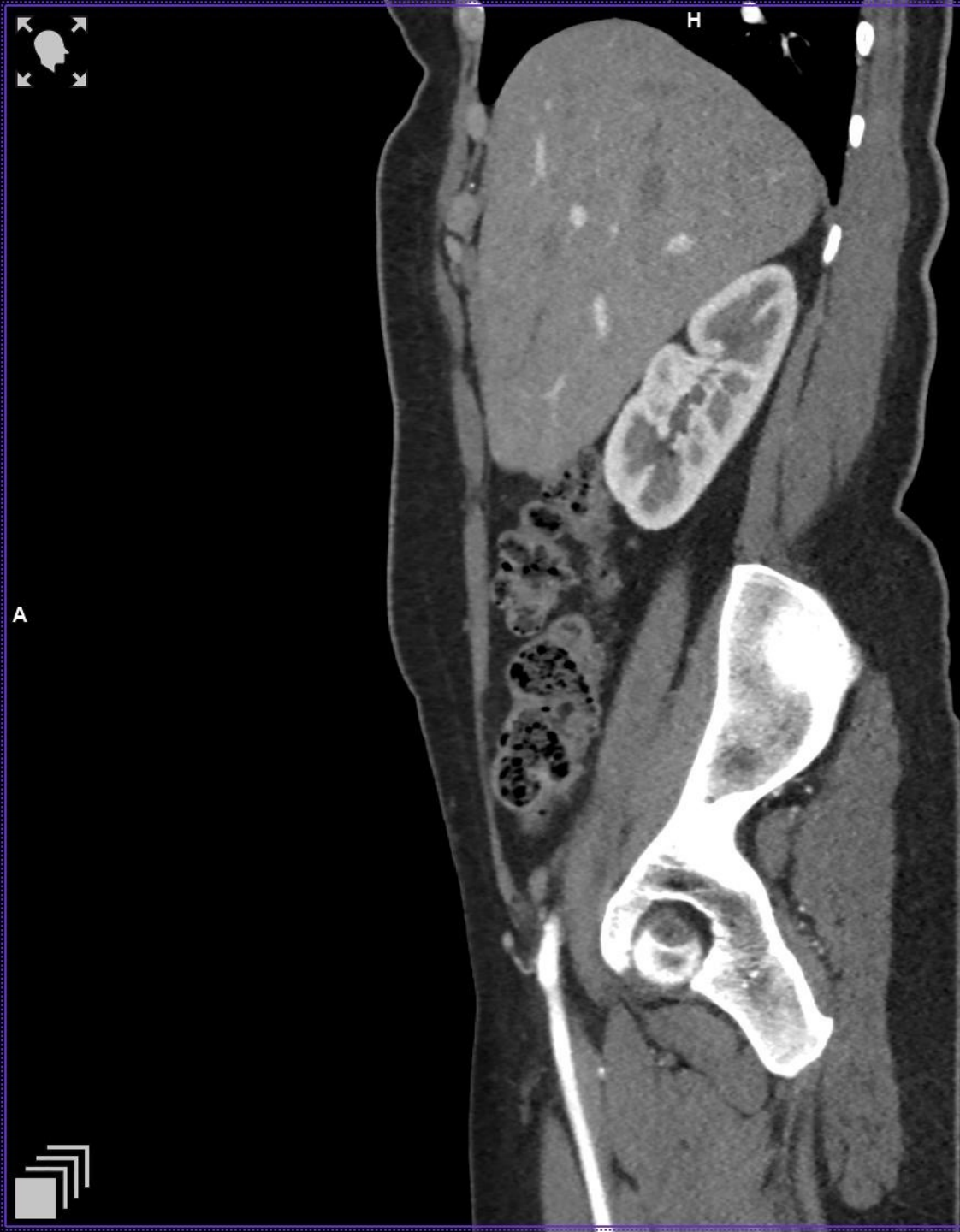

A

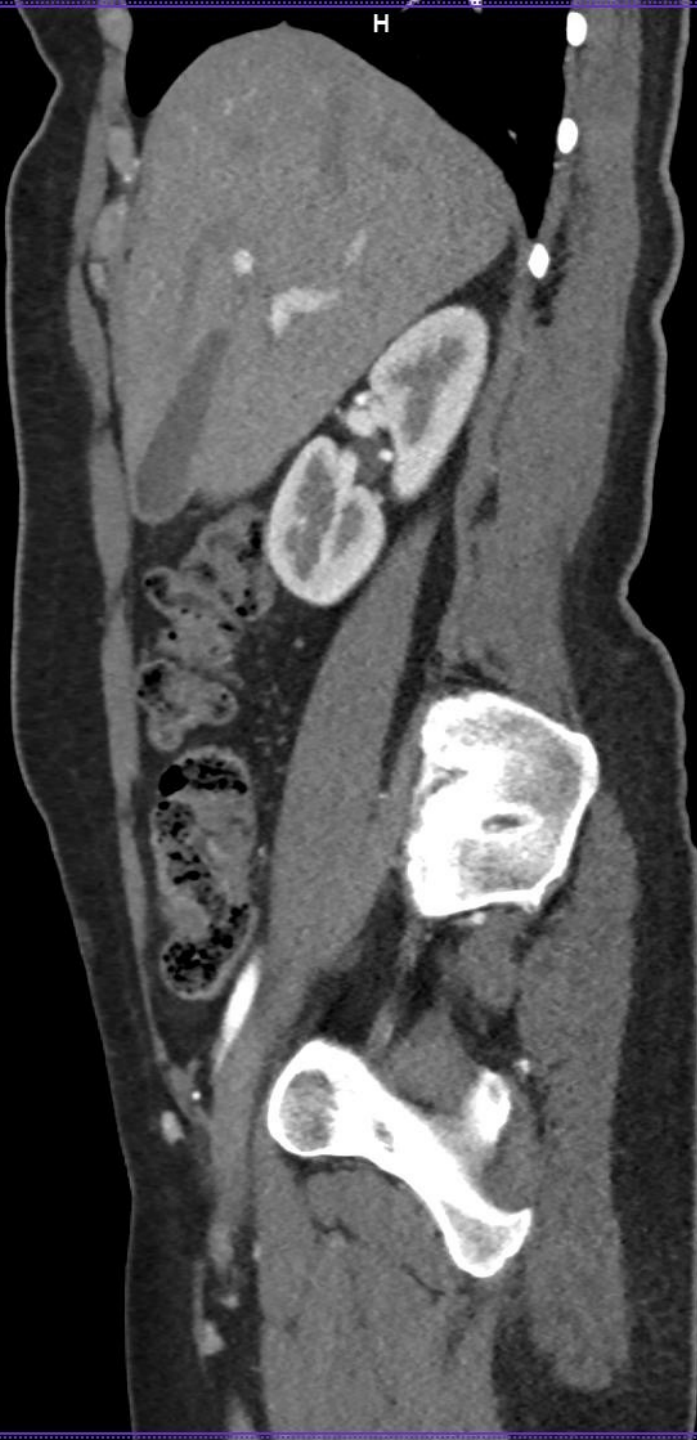

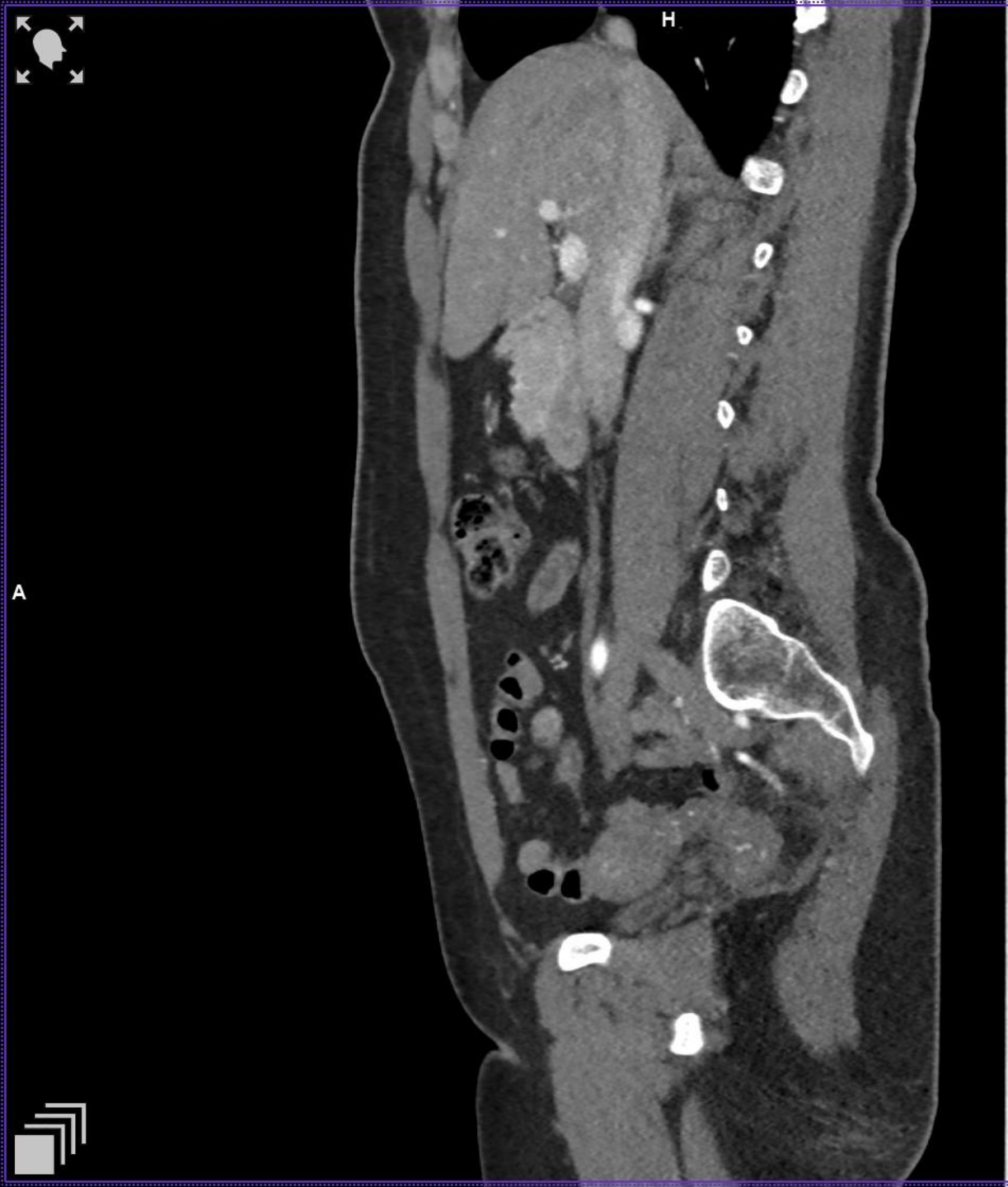

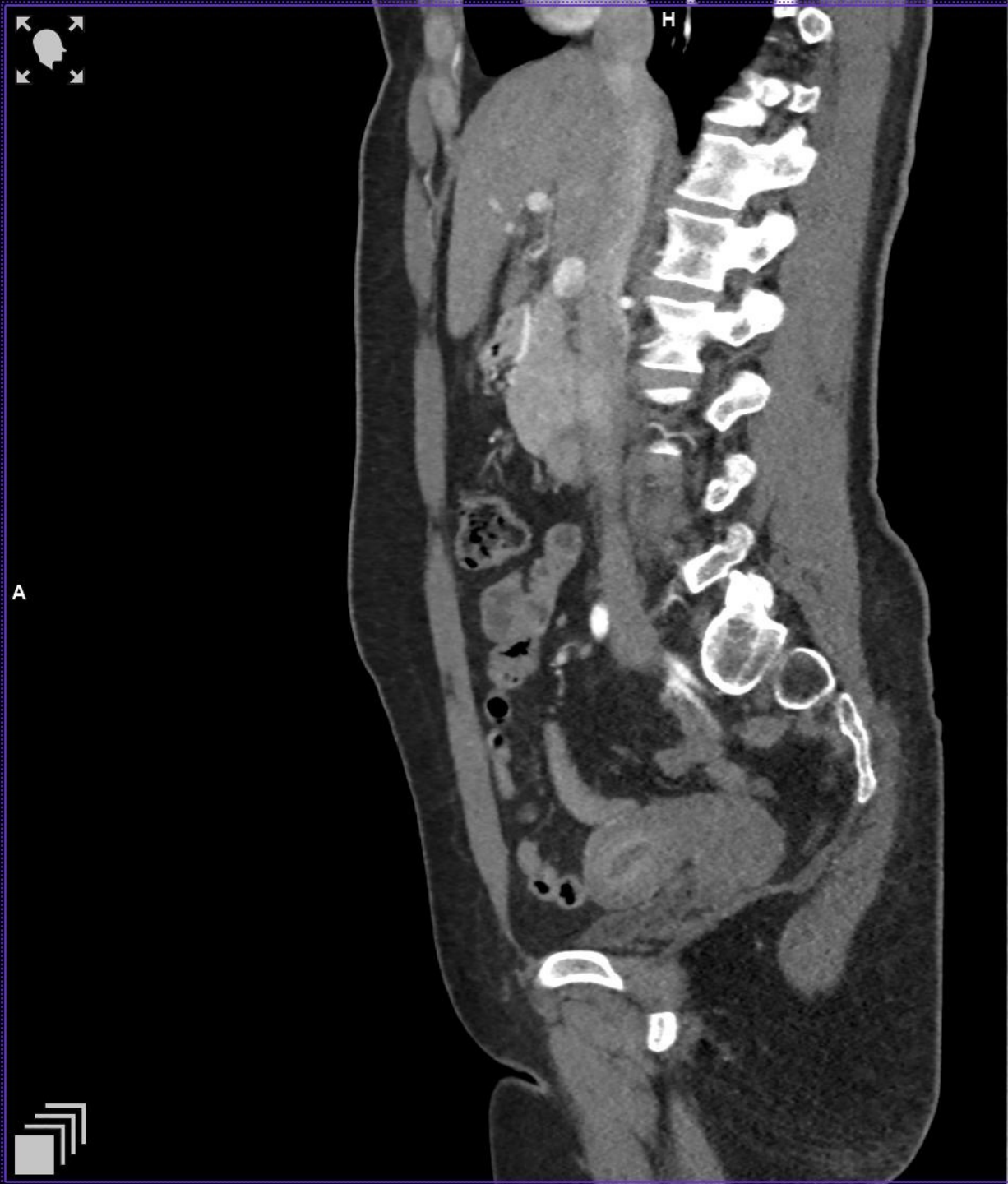

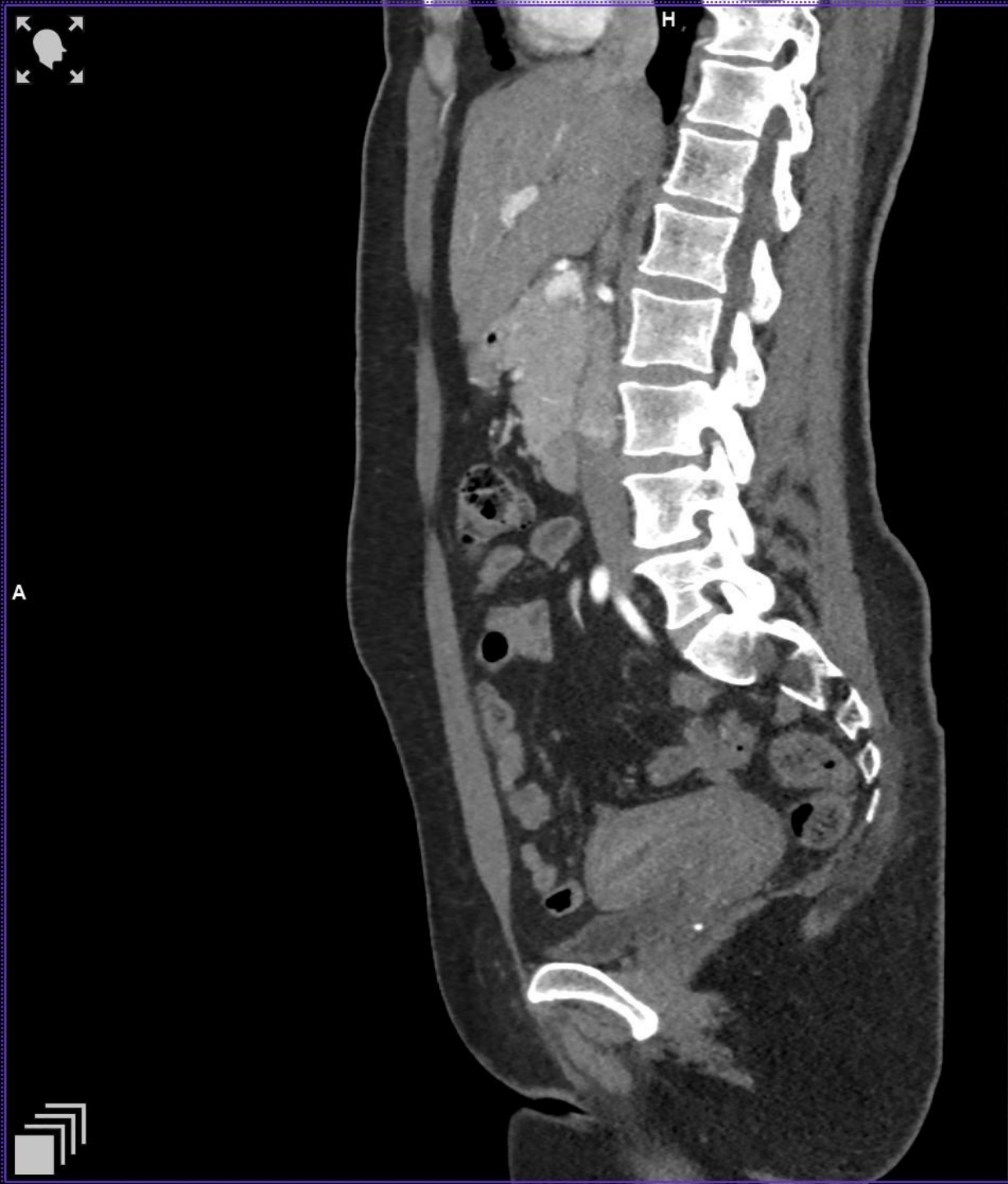

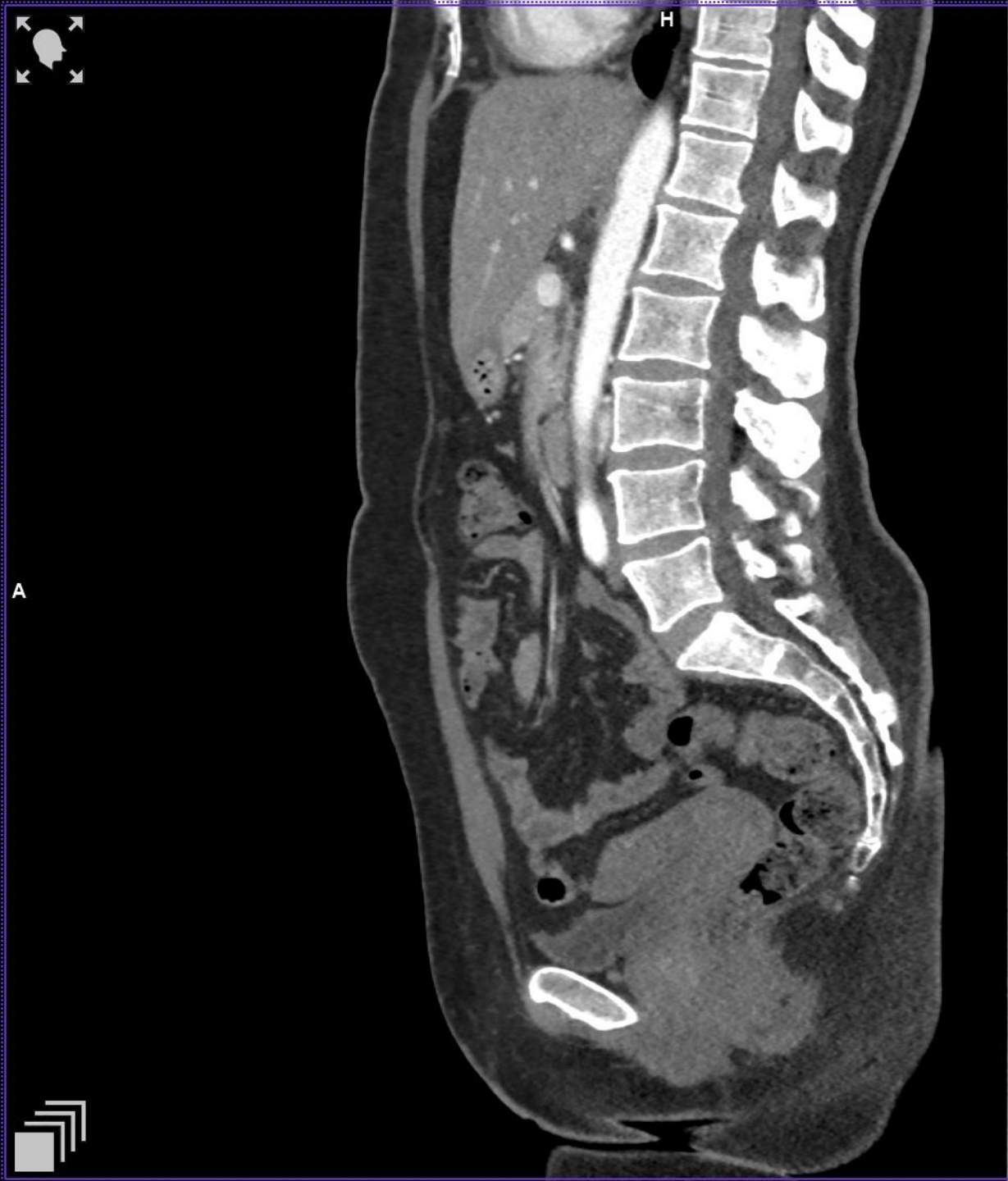

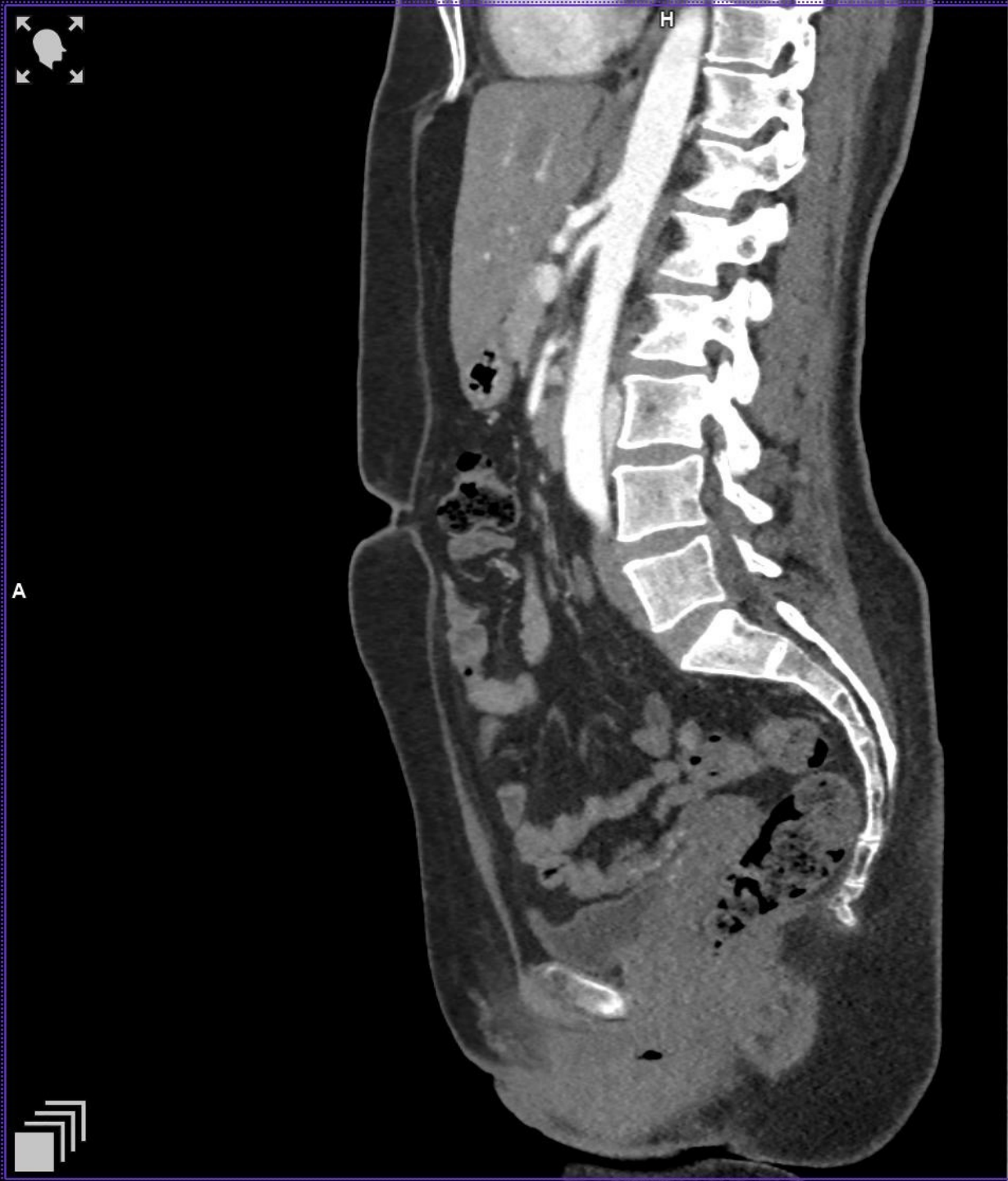

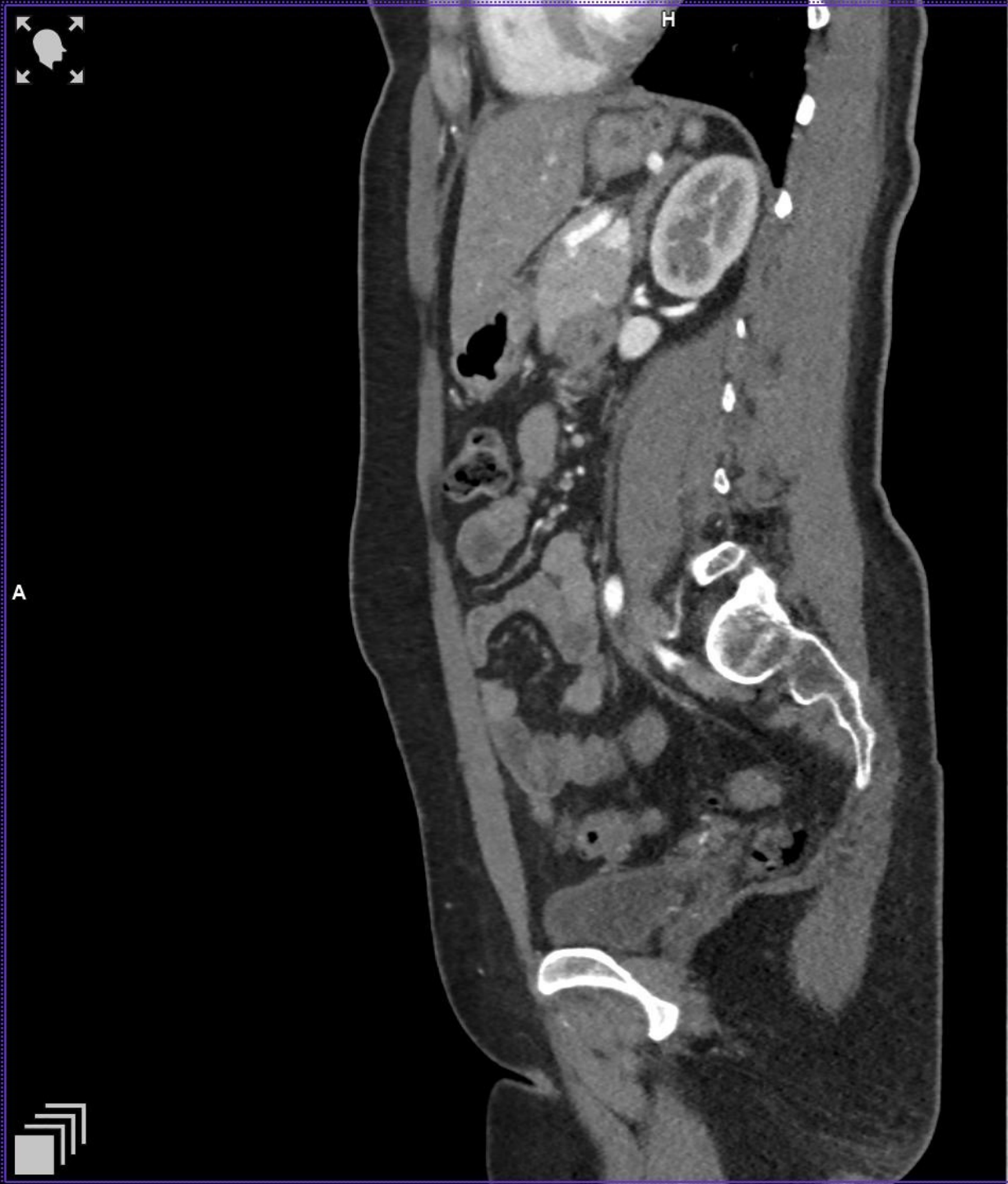

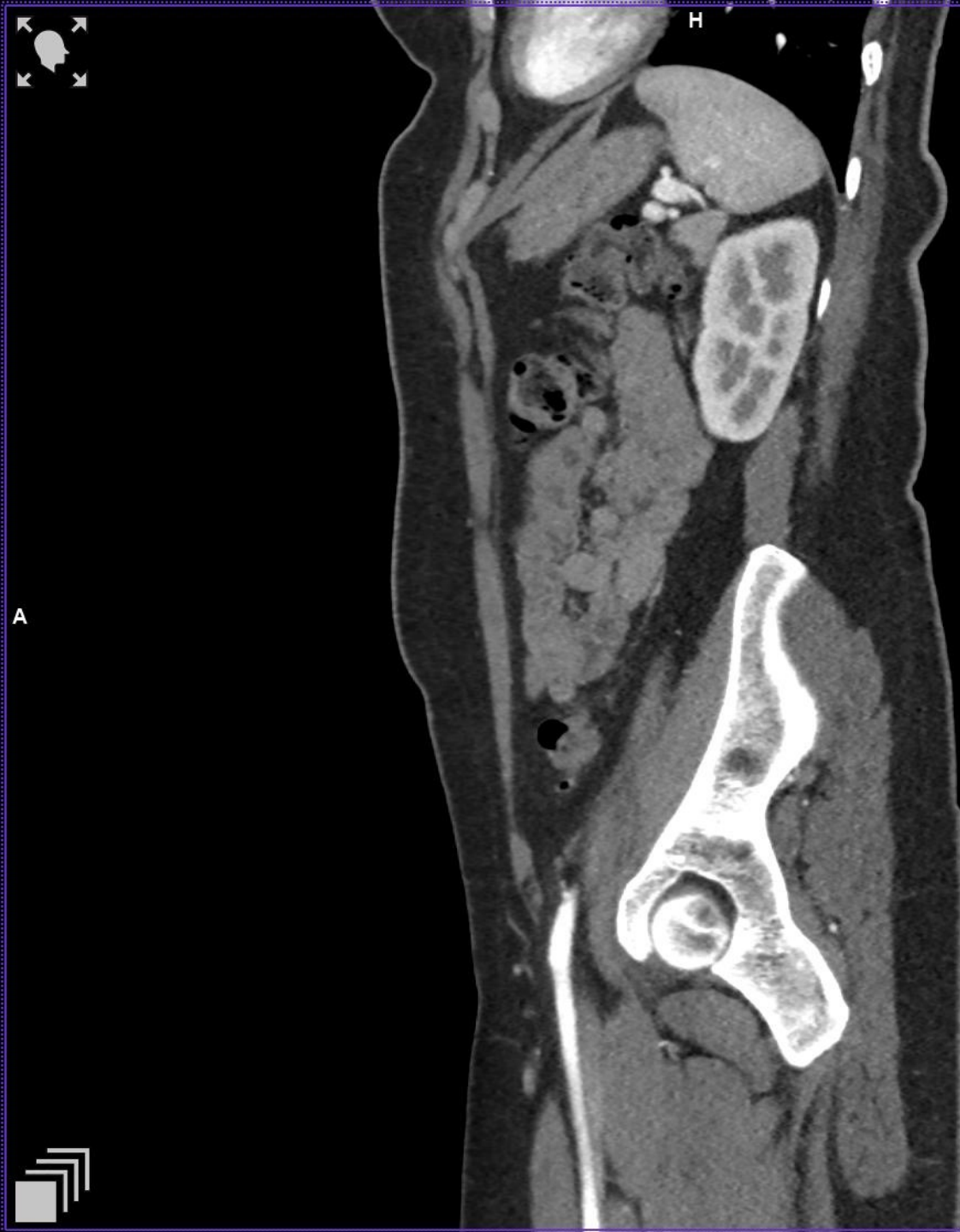

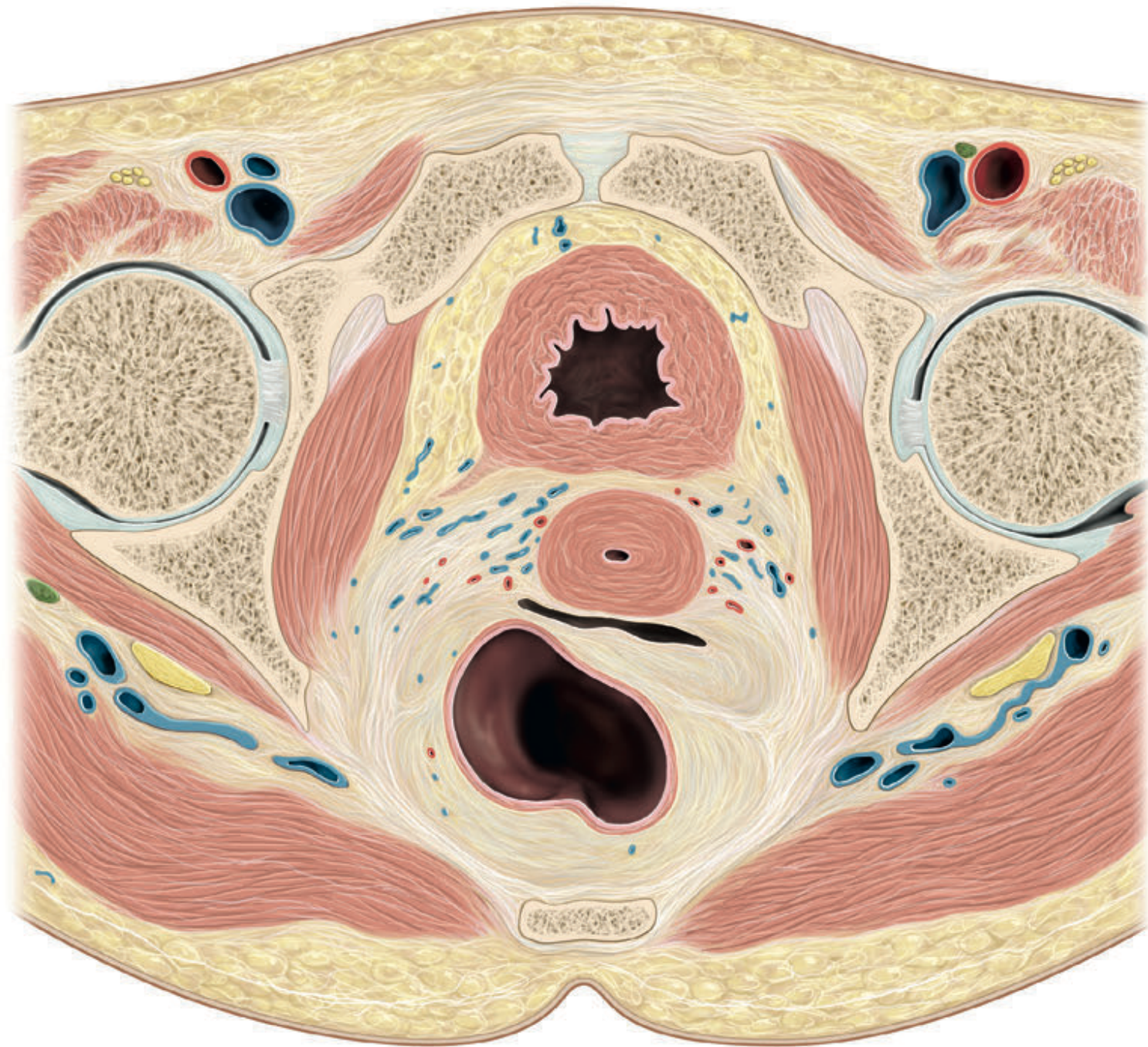

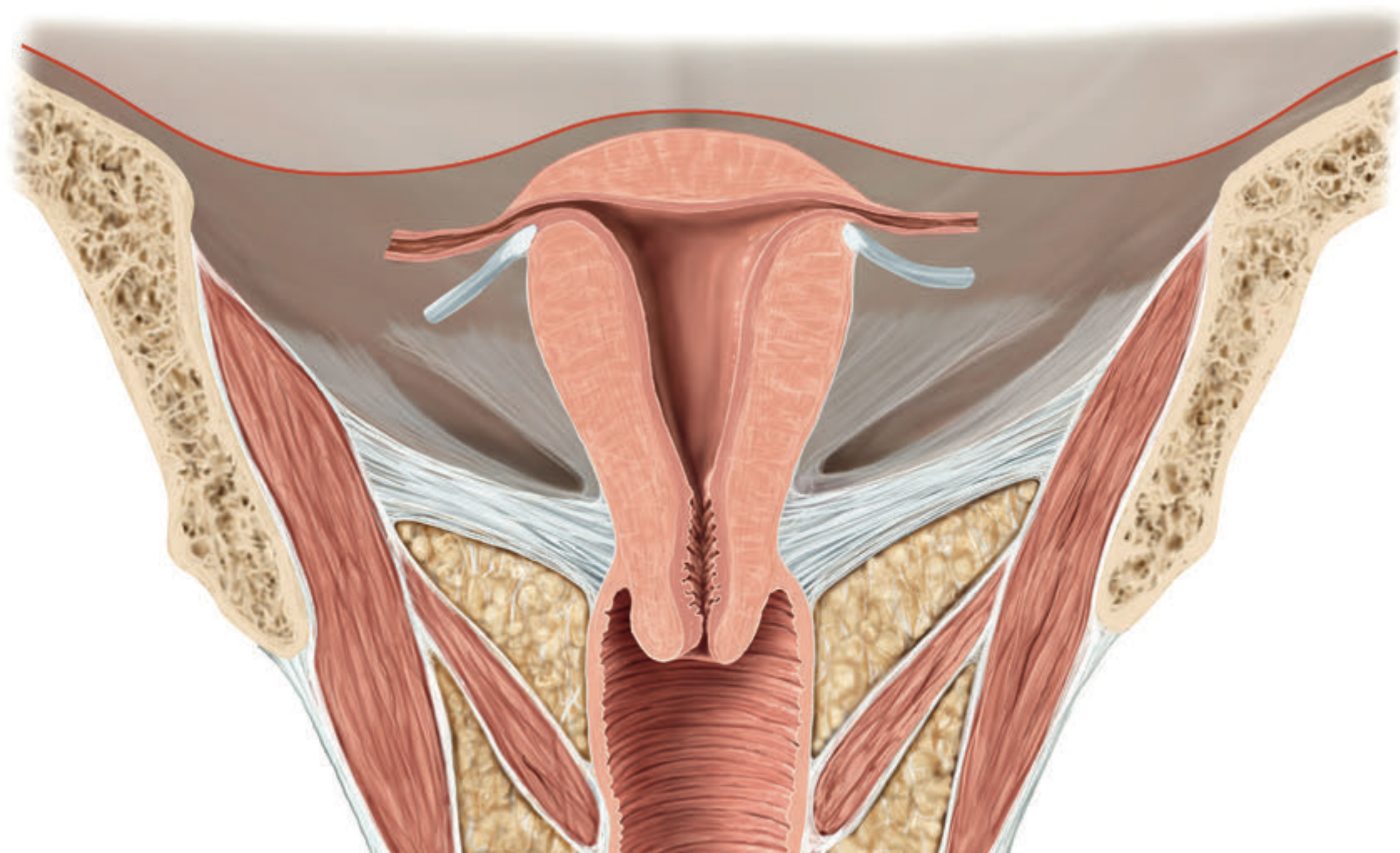

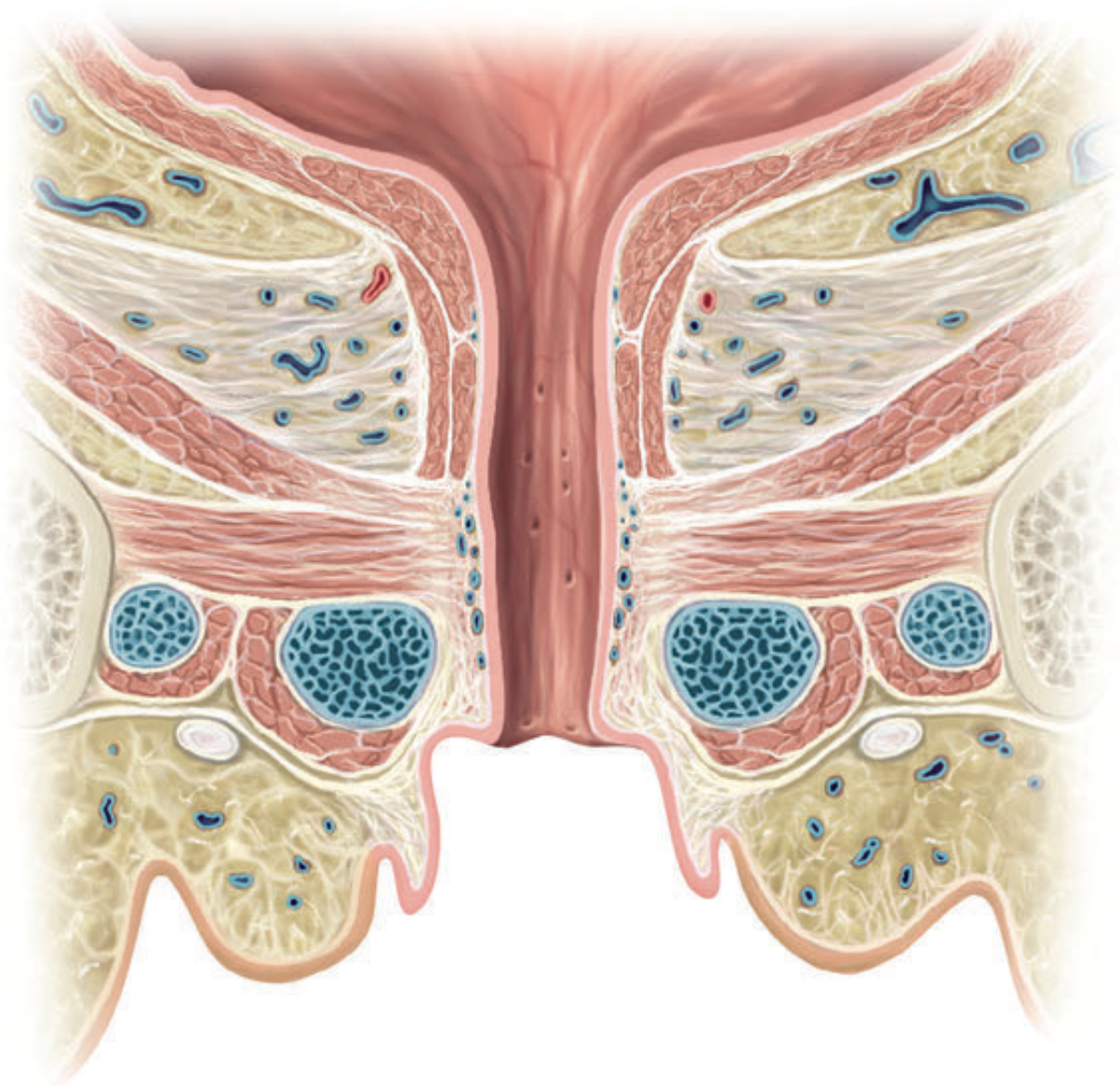

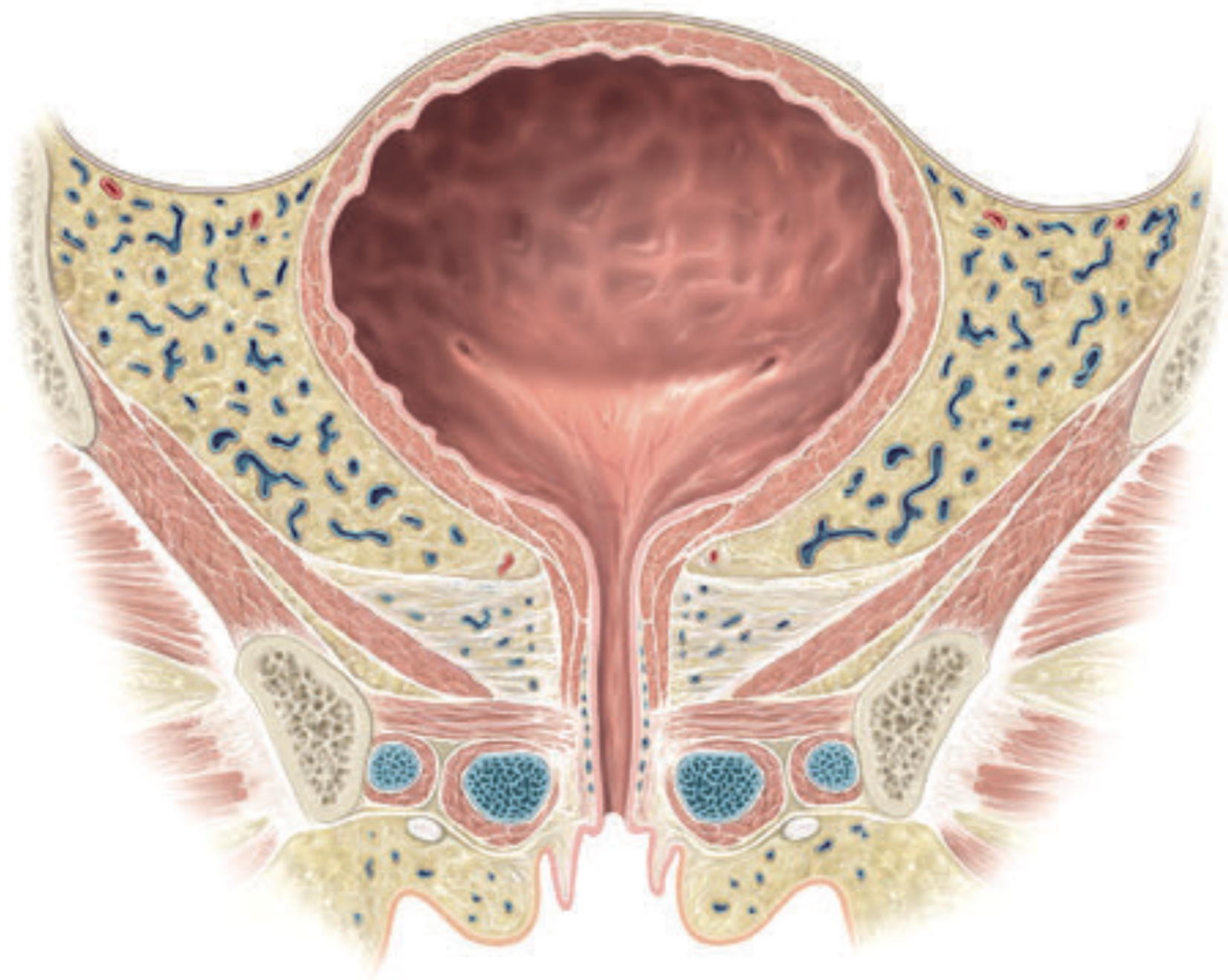

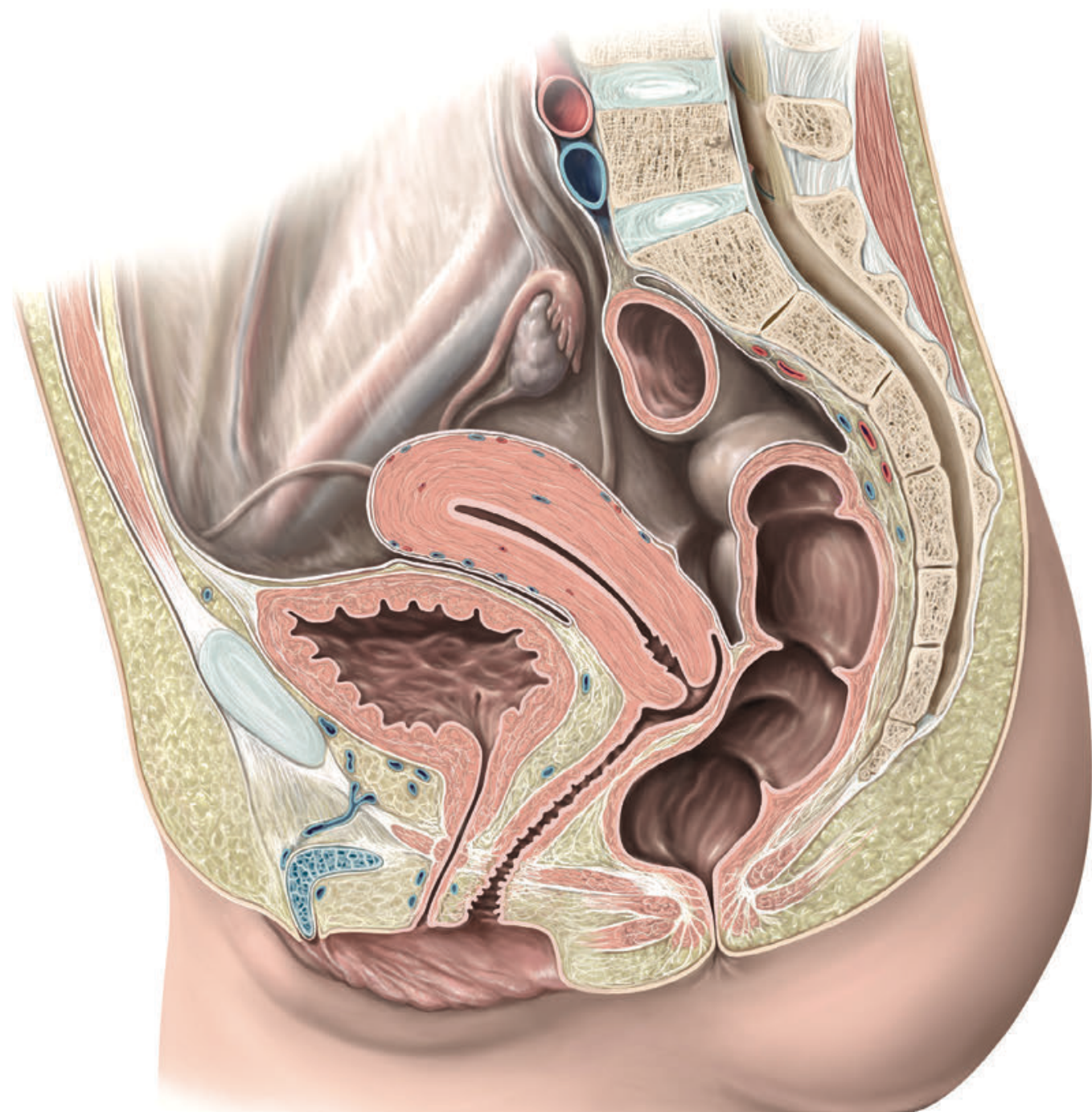

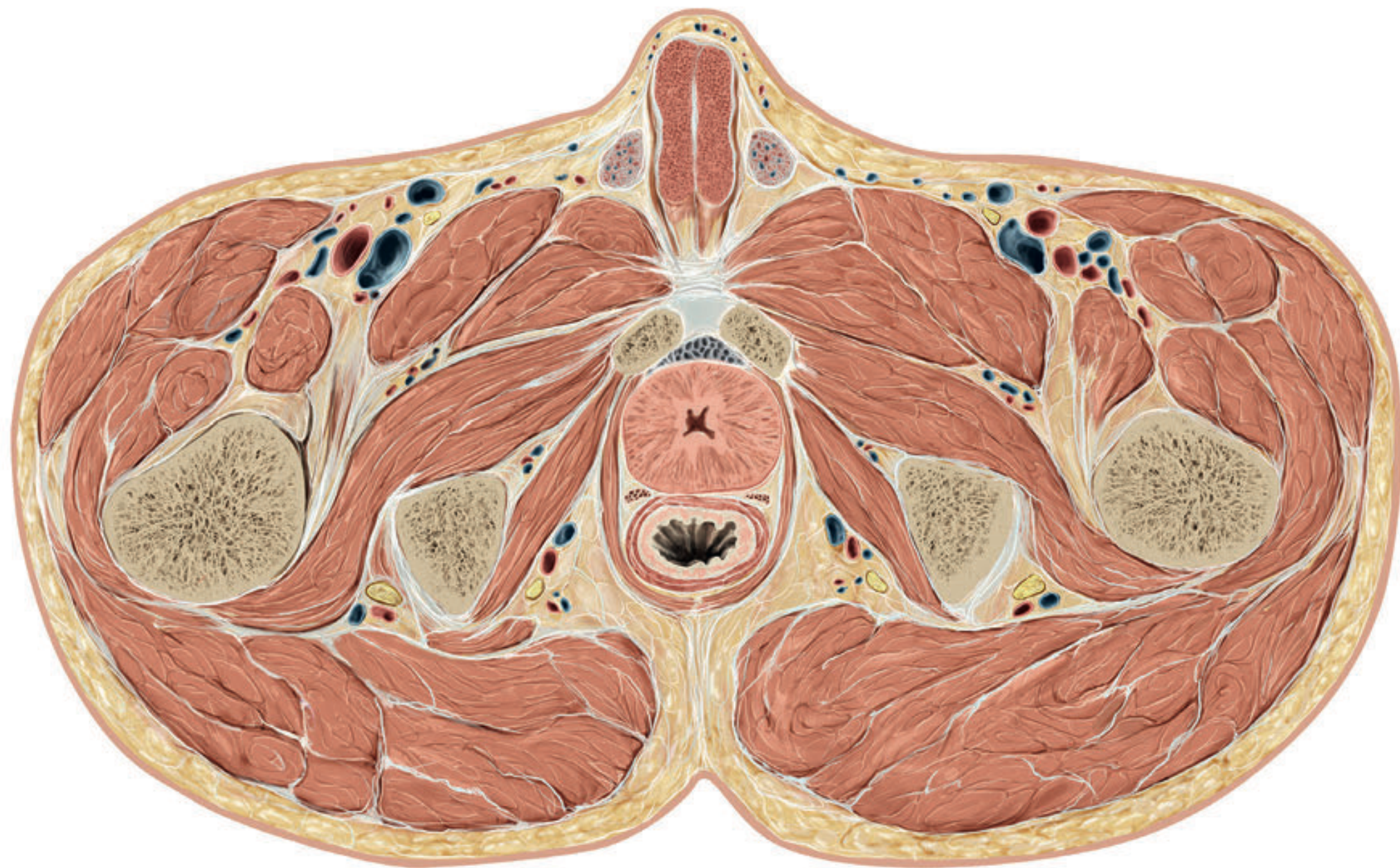

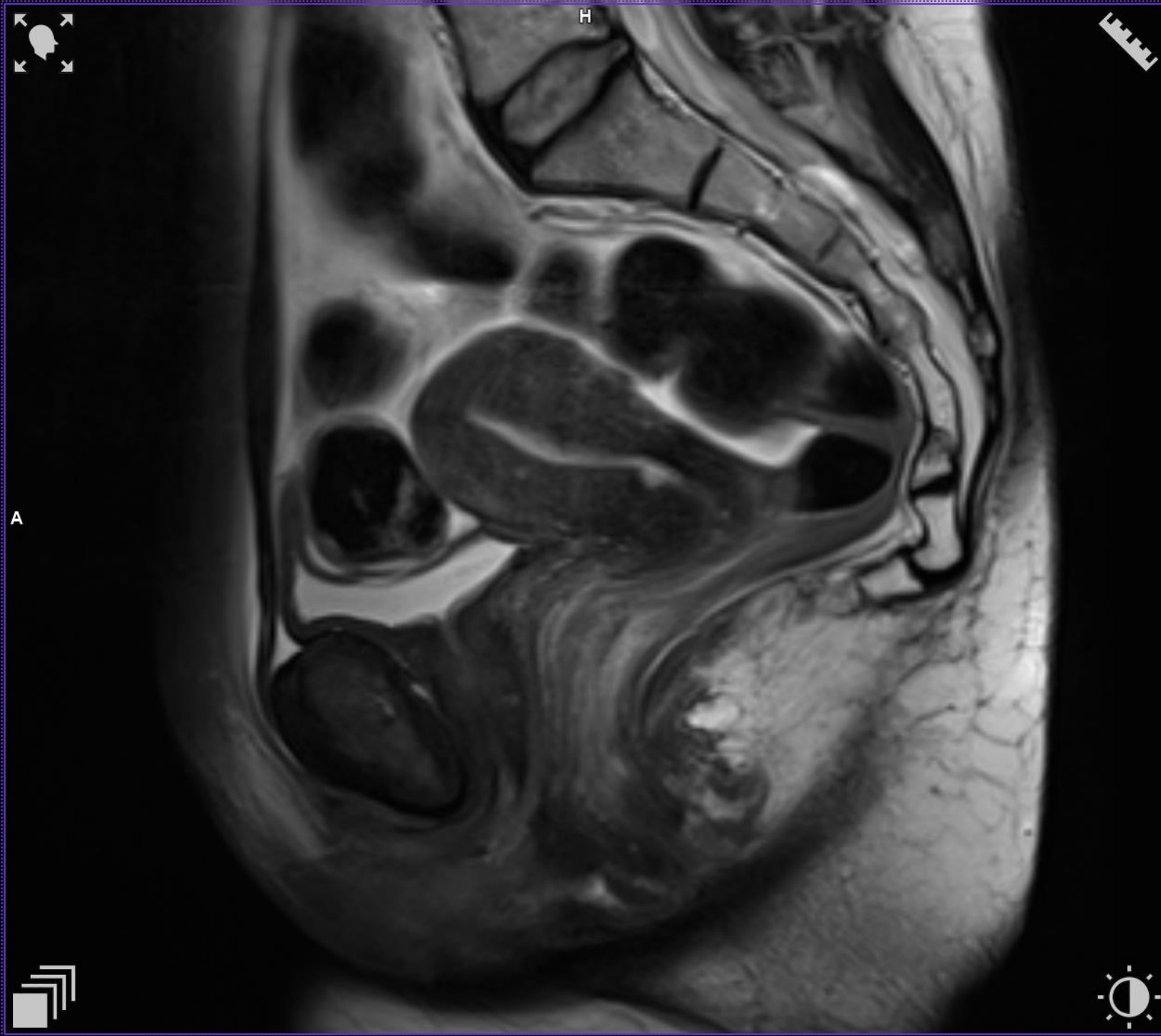

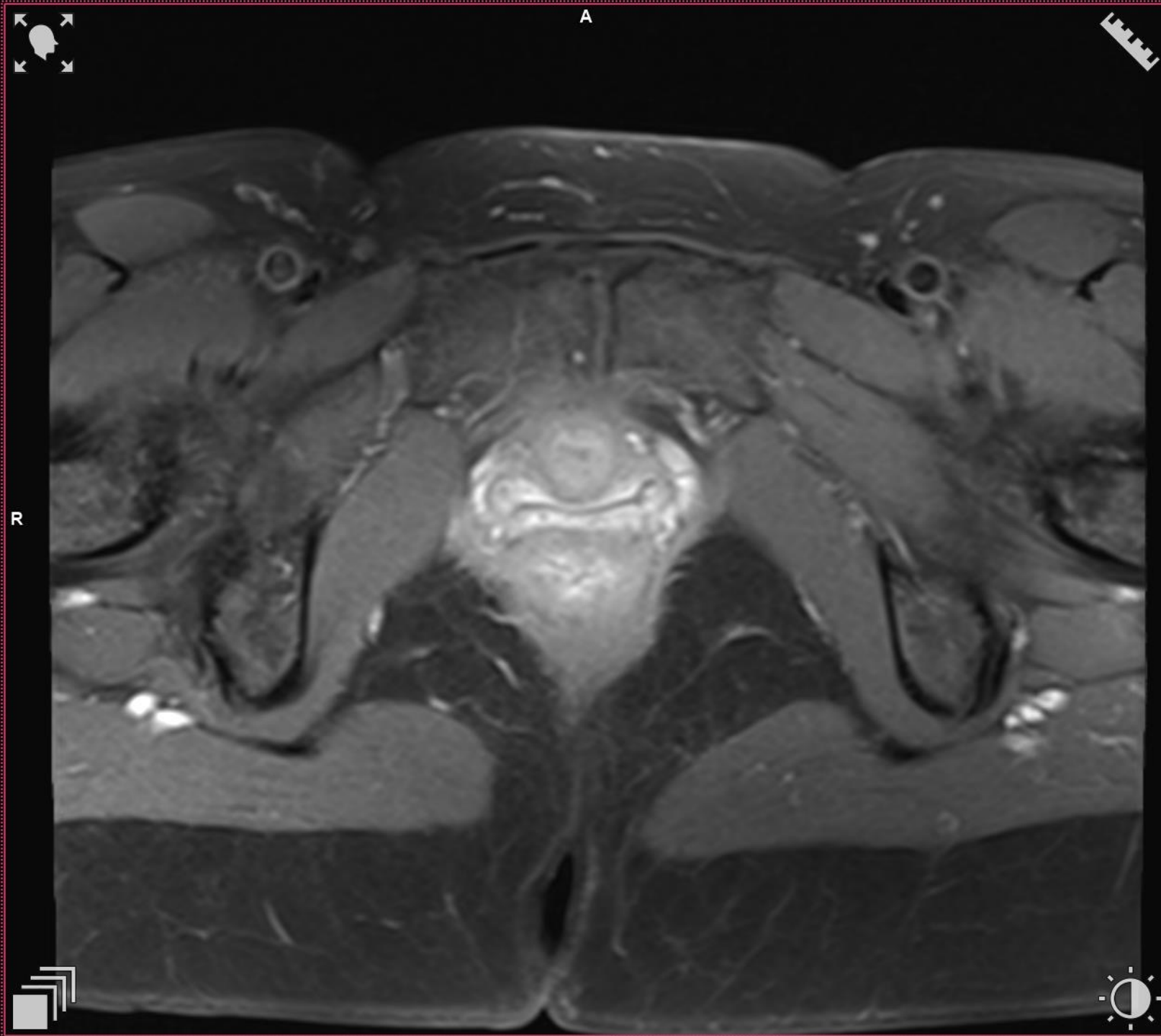

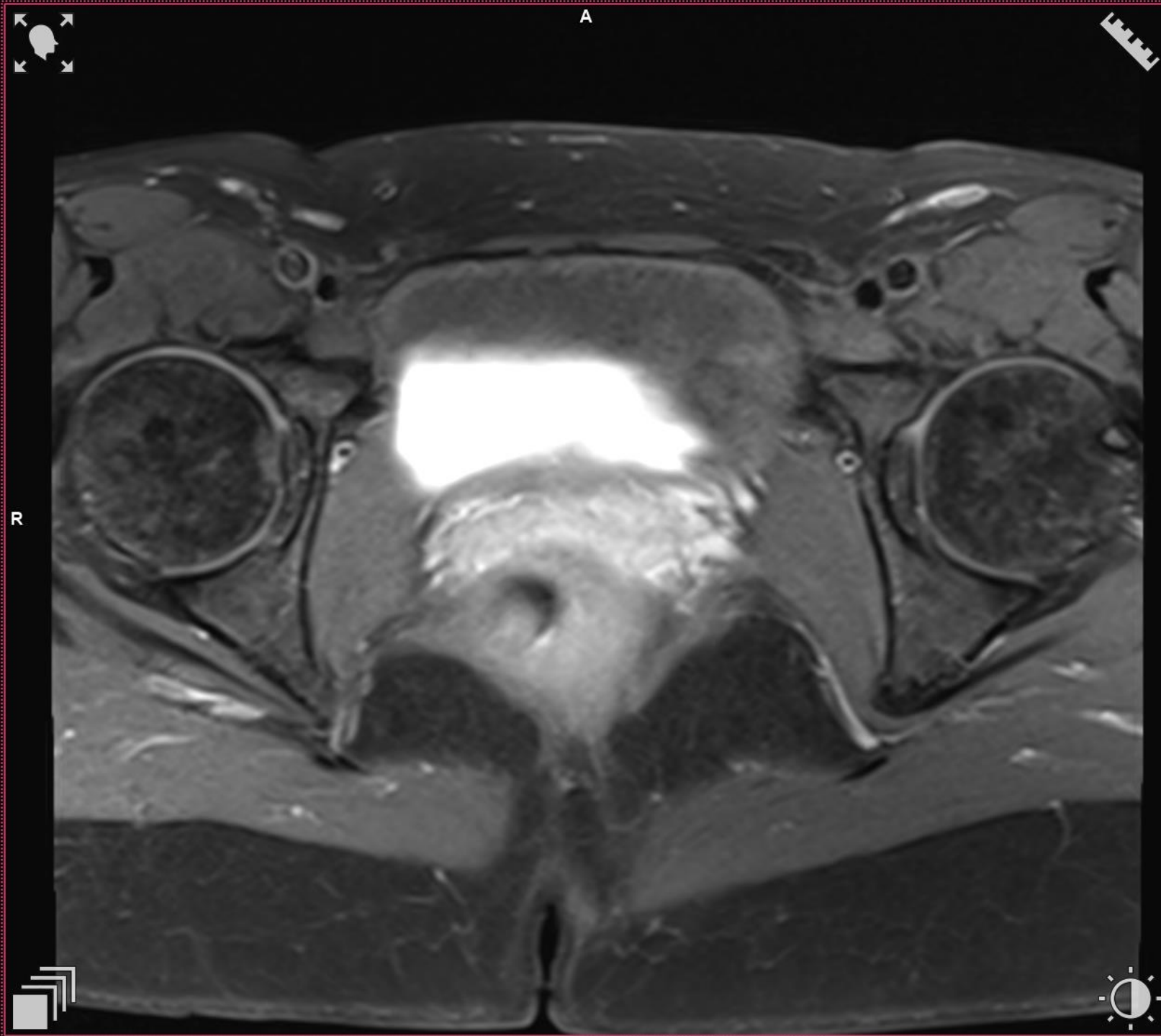

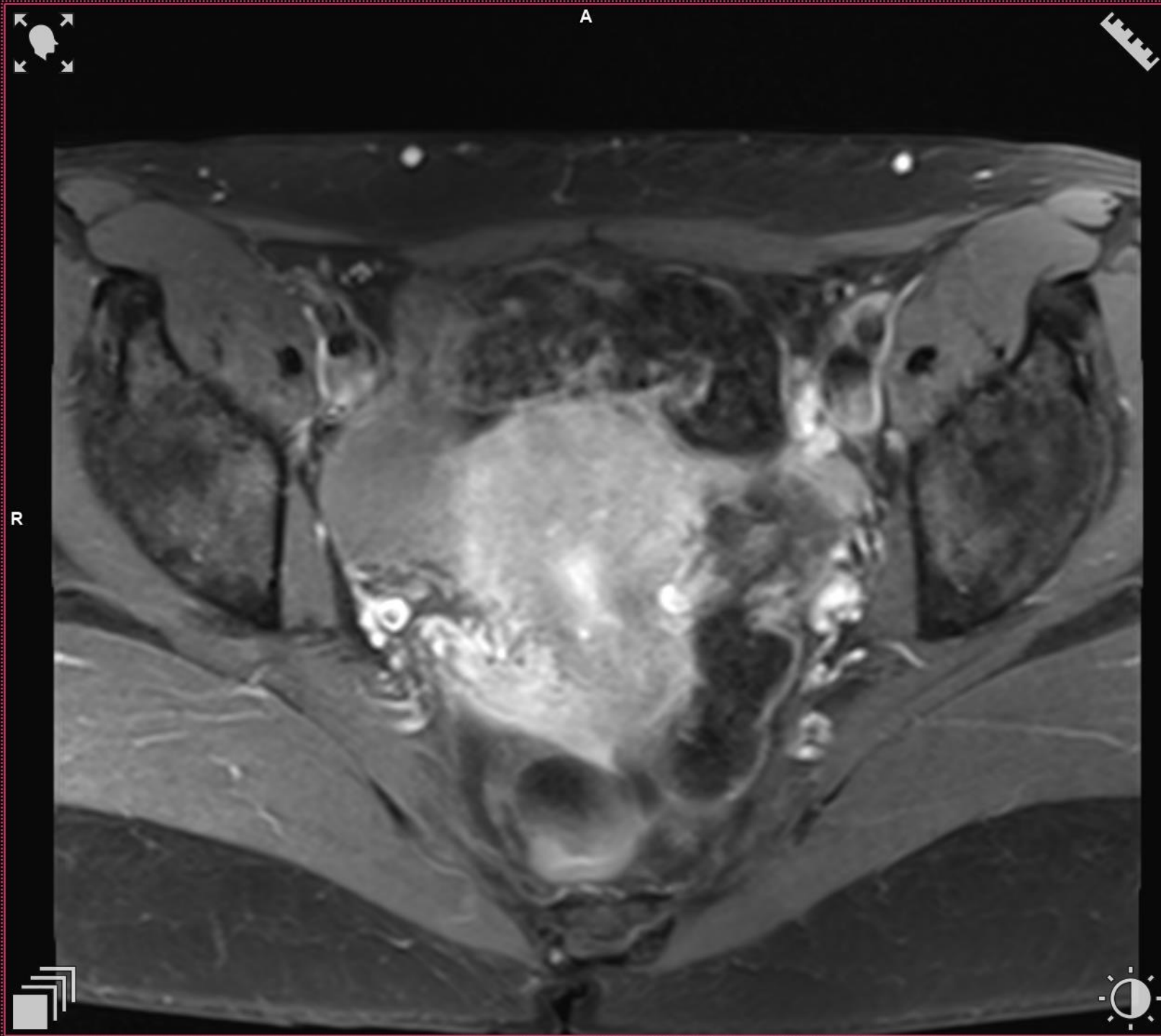

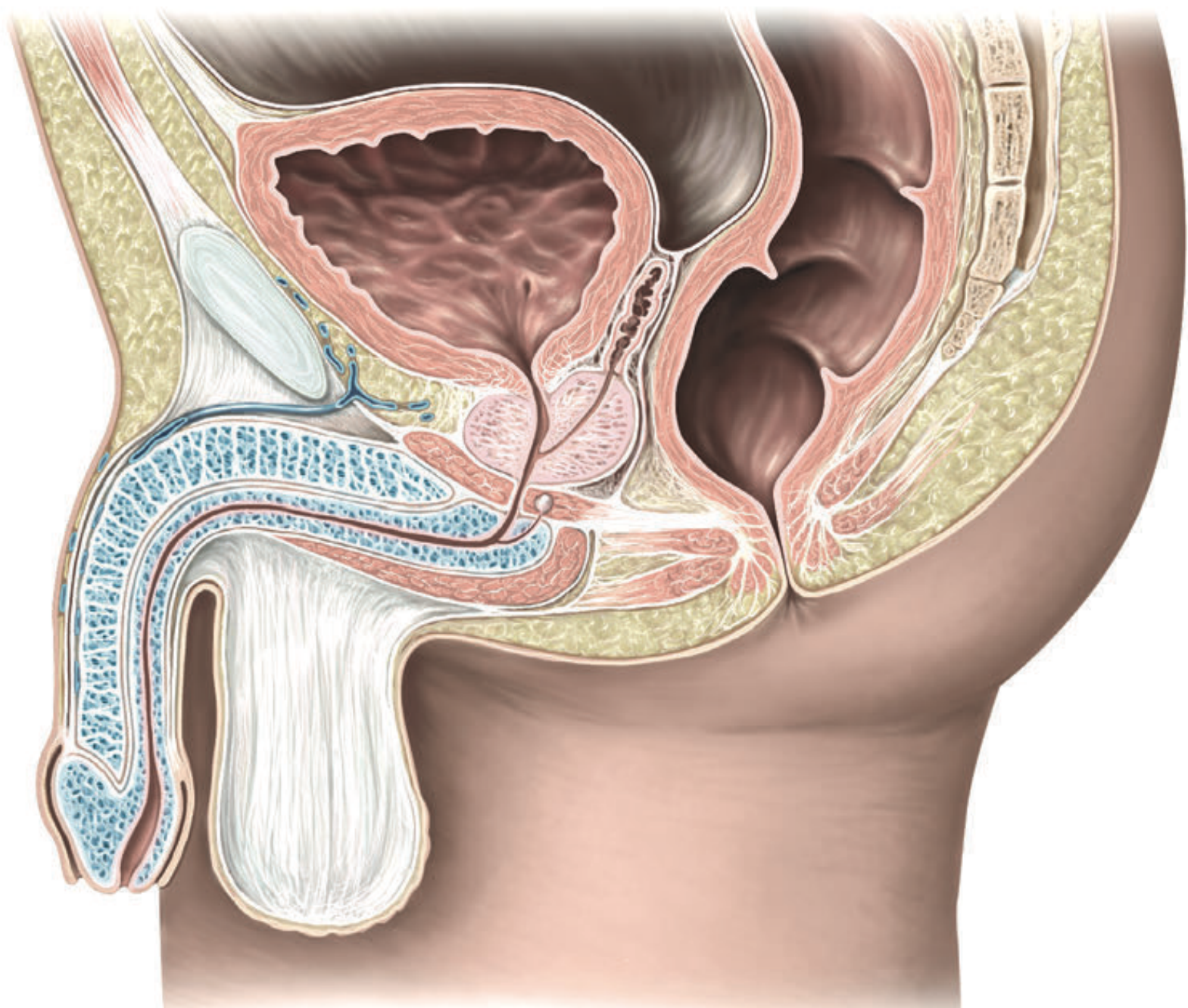

A



R





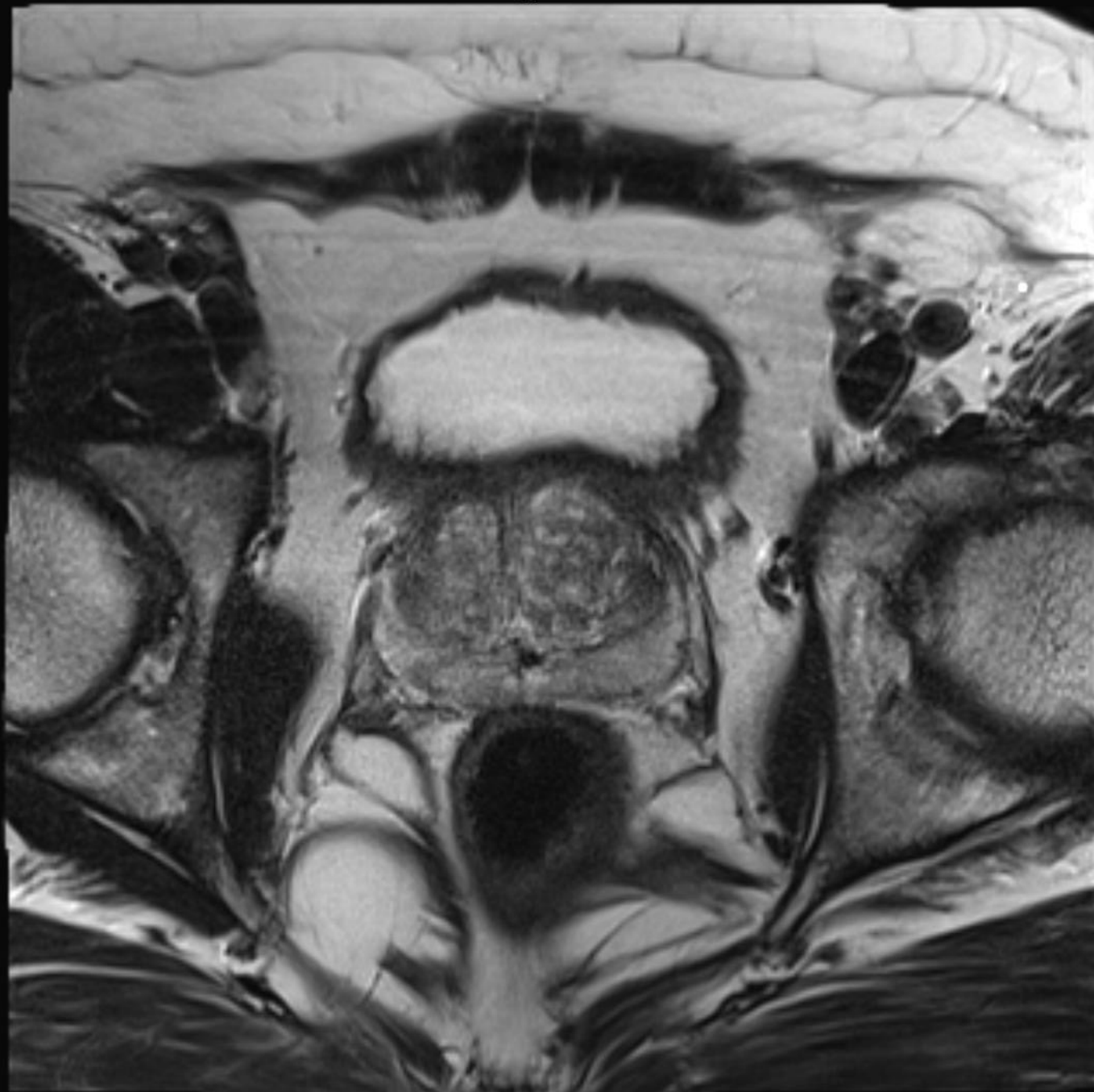

H



A

