1.1 Thymus



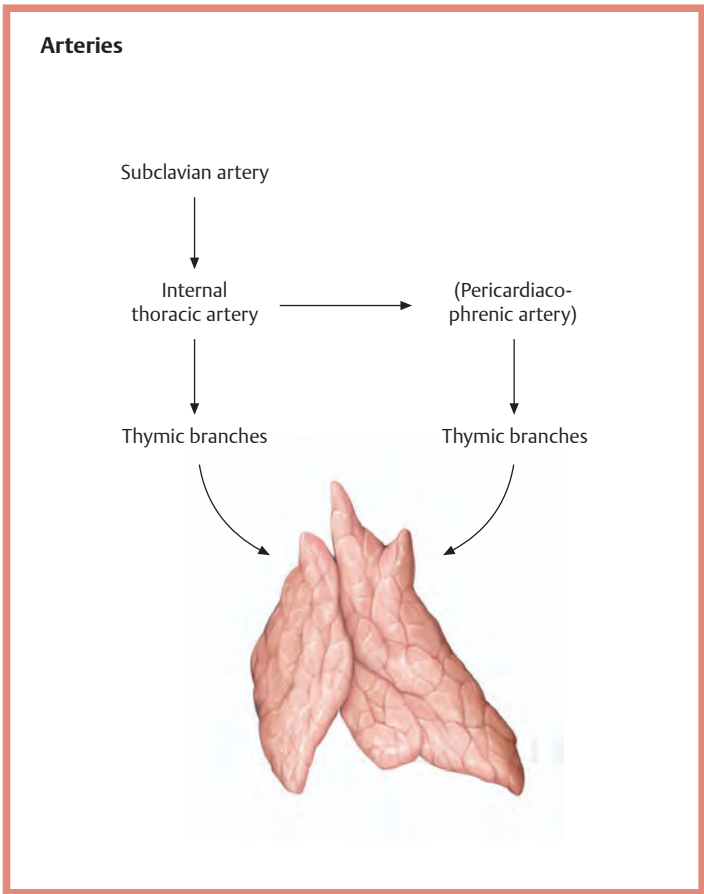

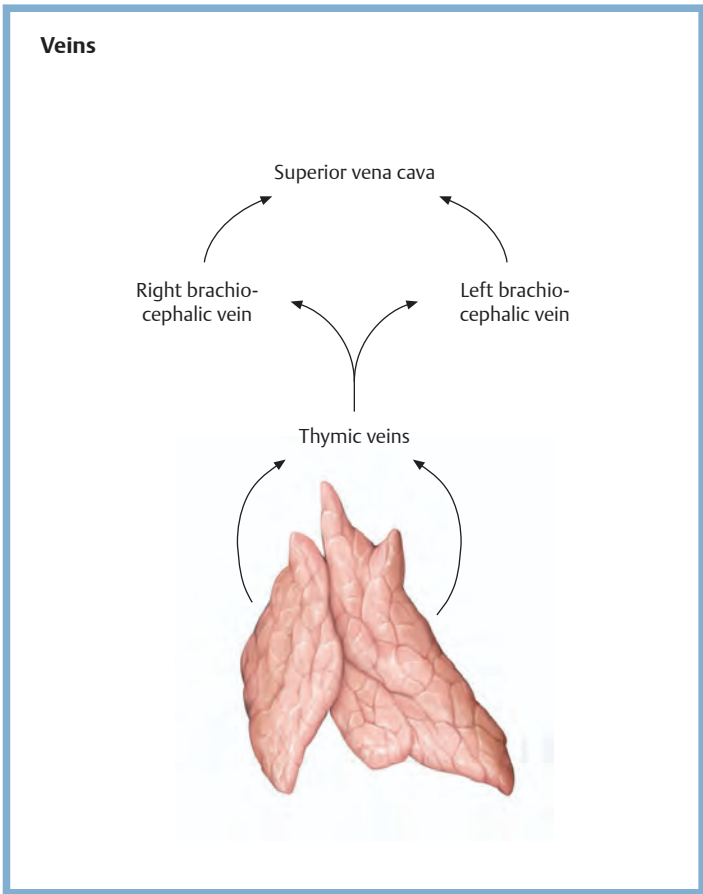

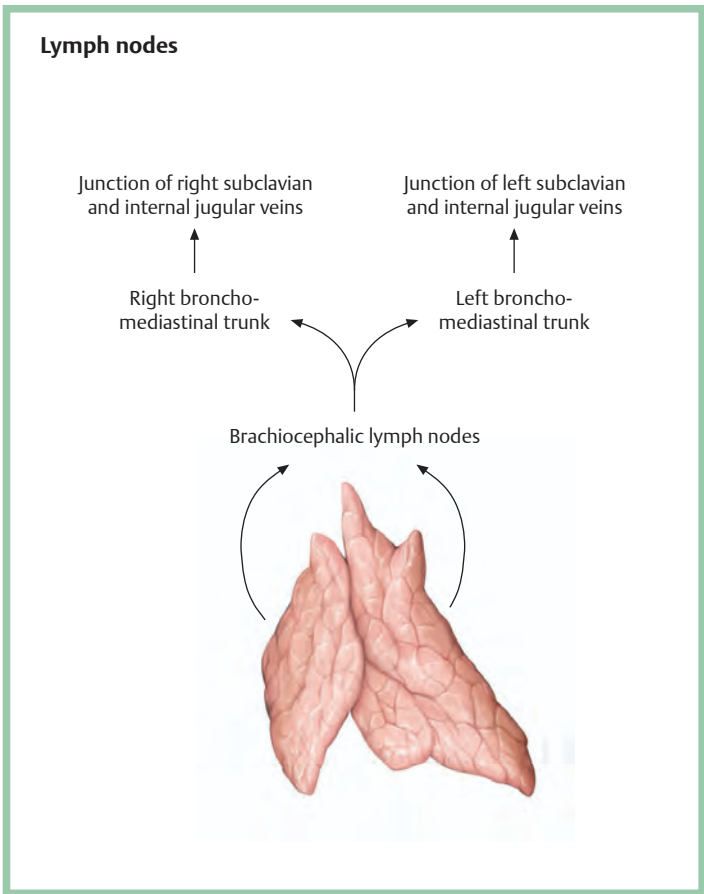

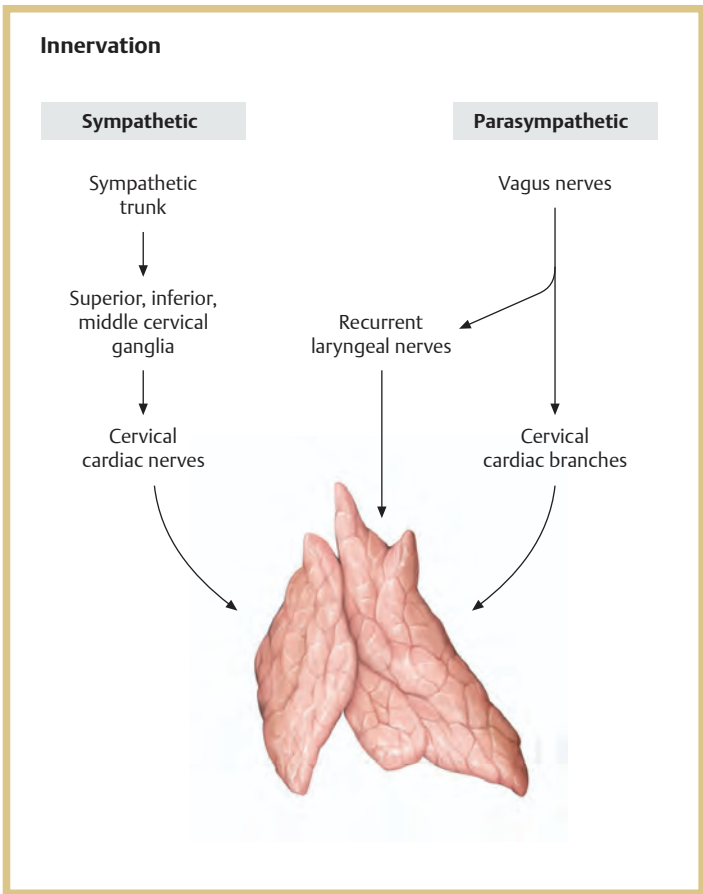

1.2 Esophagus



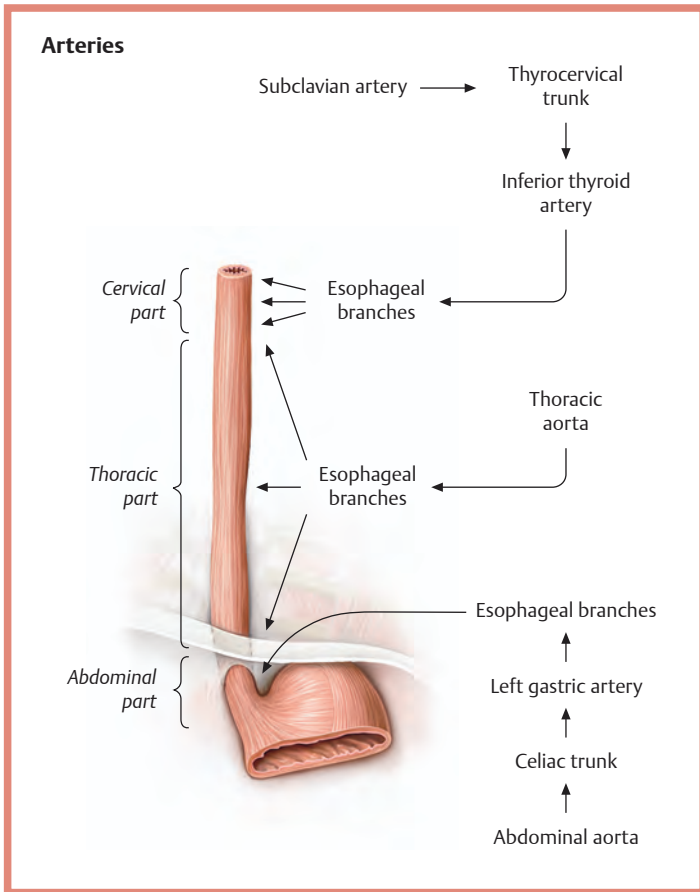

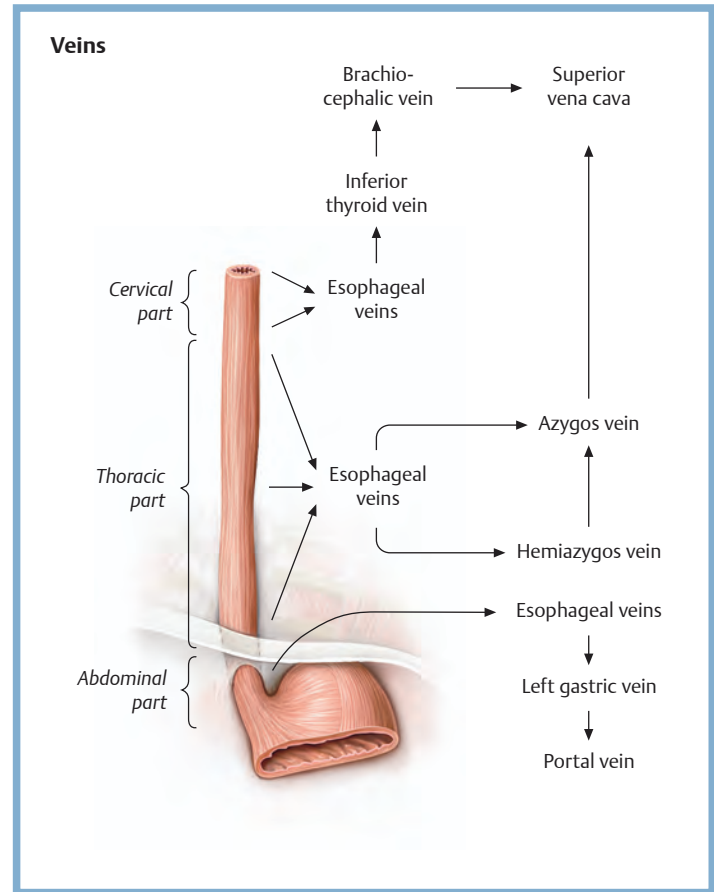

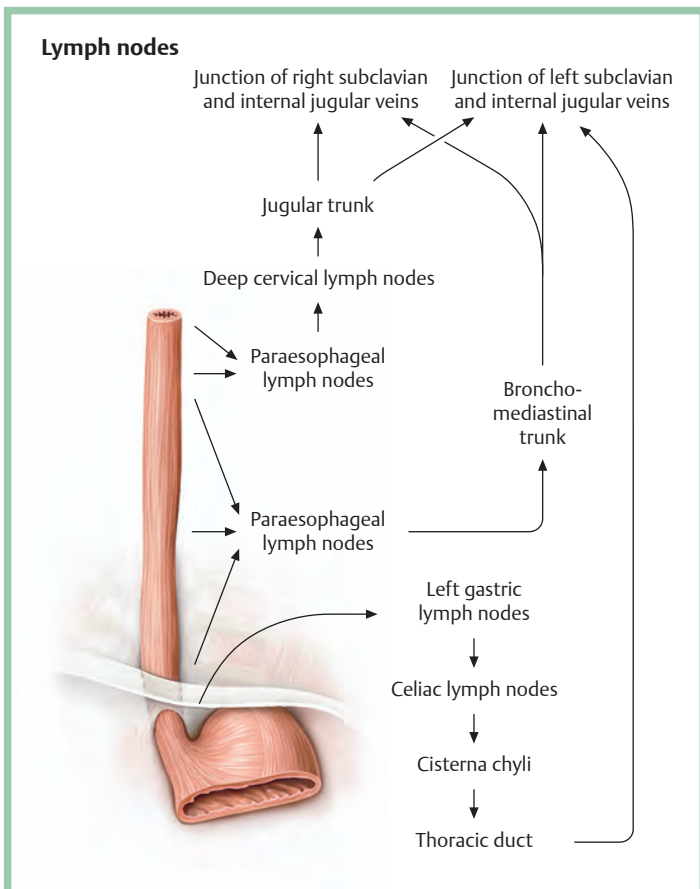

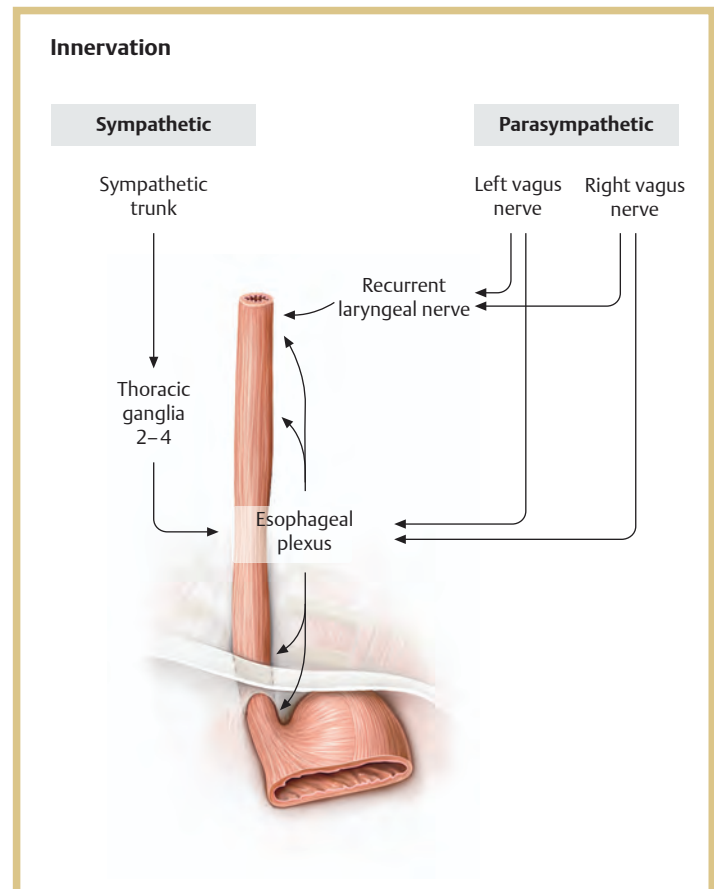

1.3 Heart



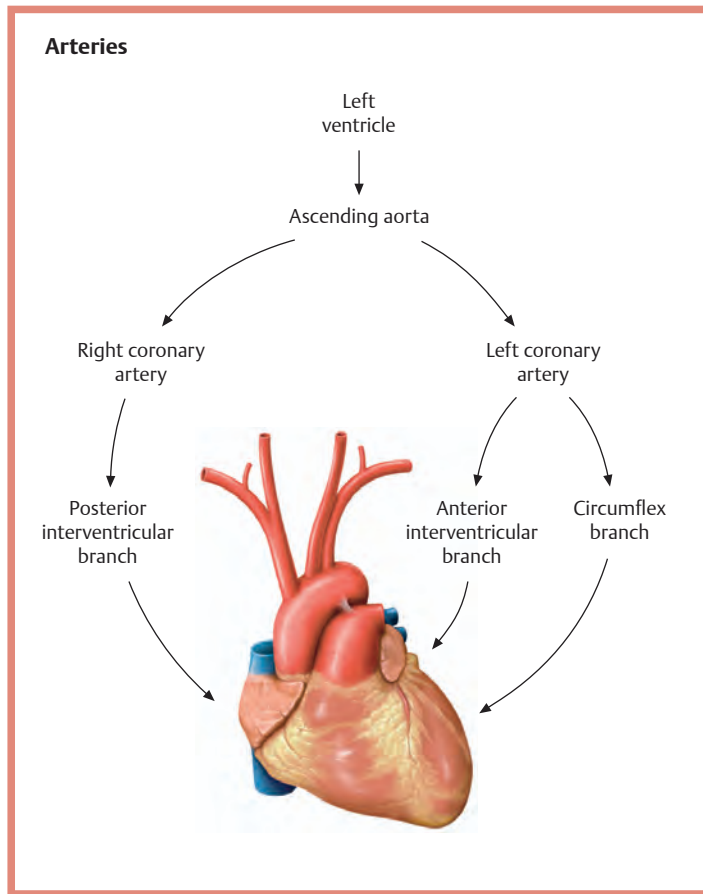

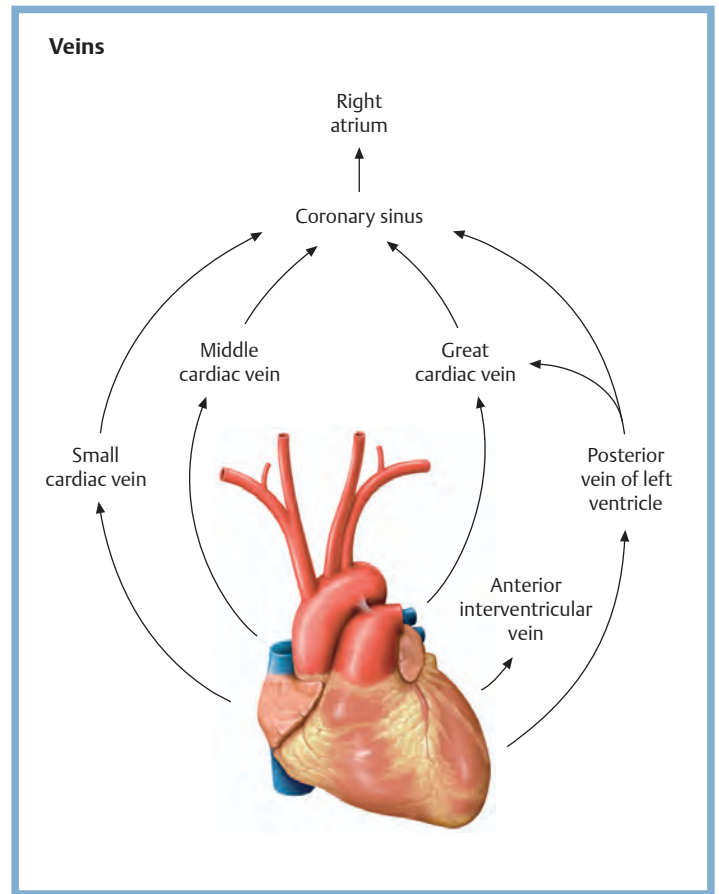

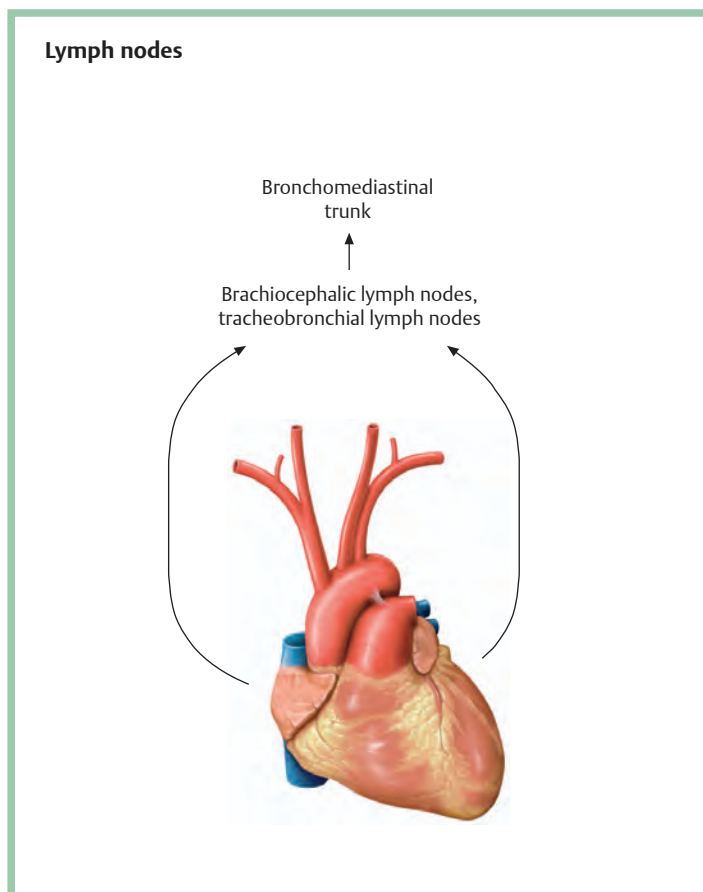

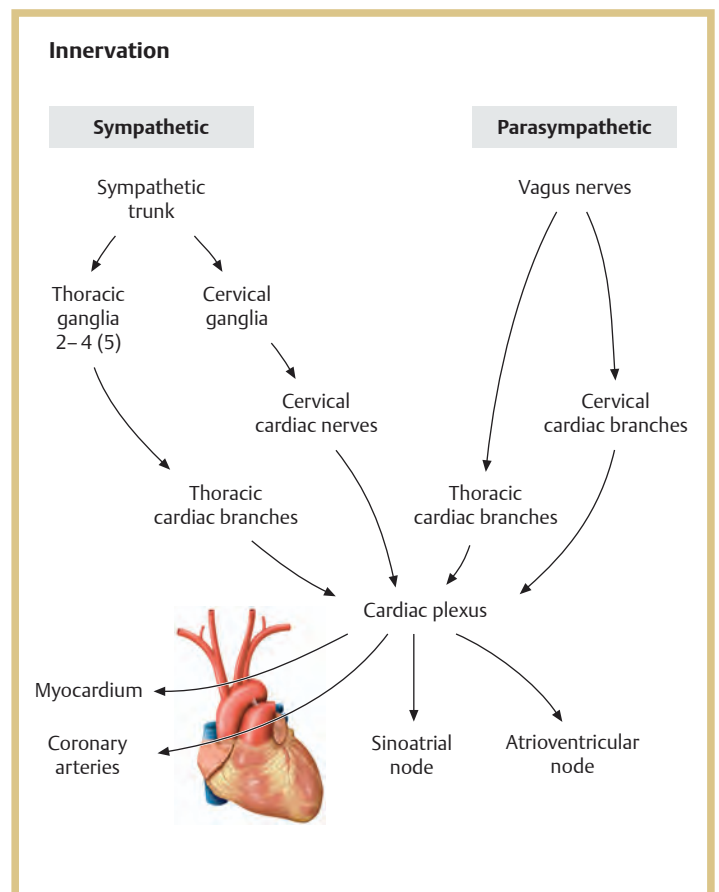

1.4 Pericardium



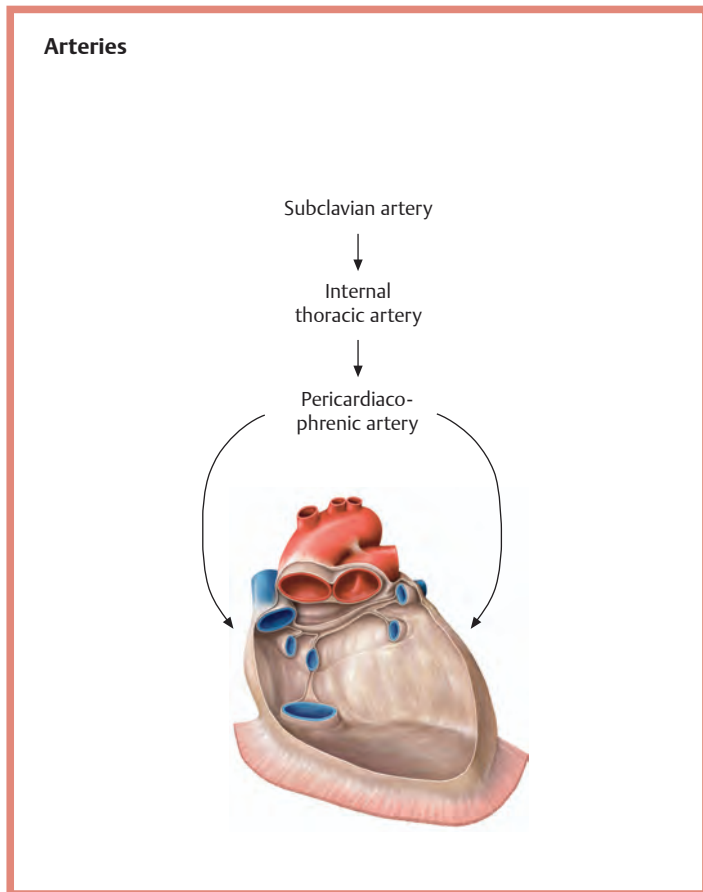

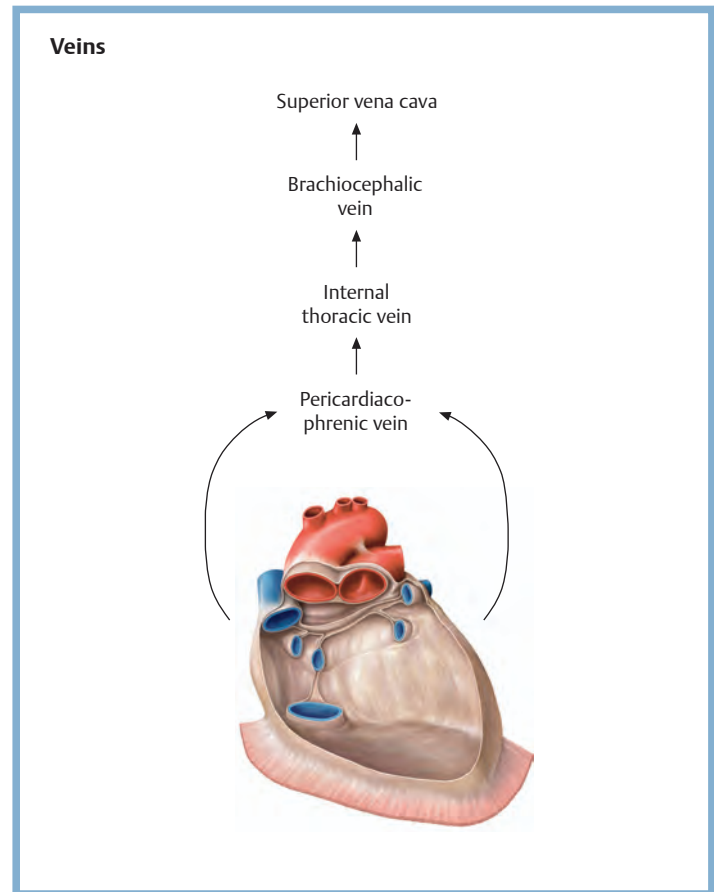

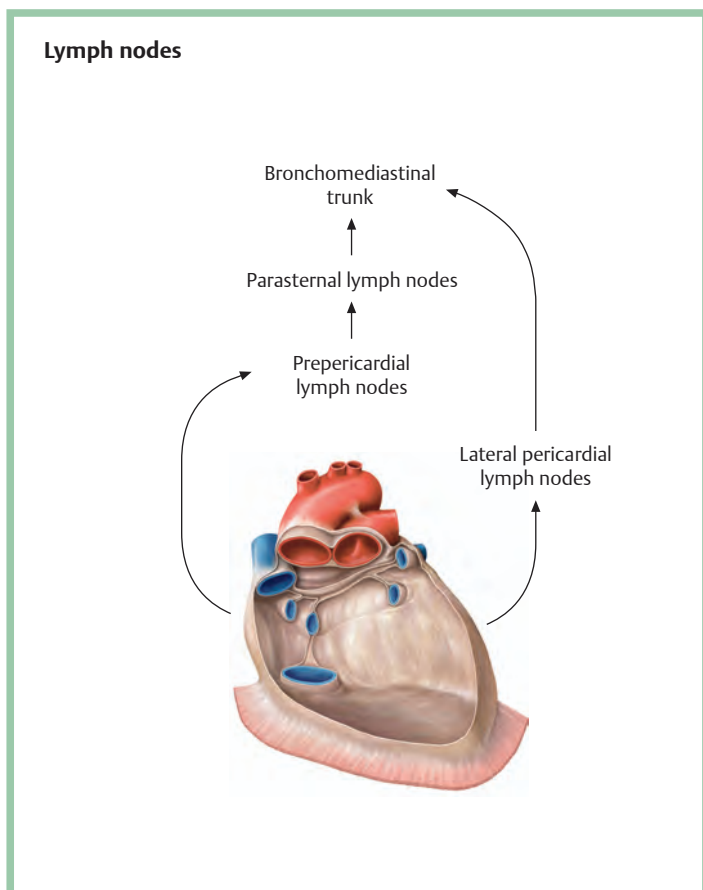

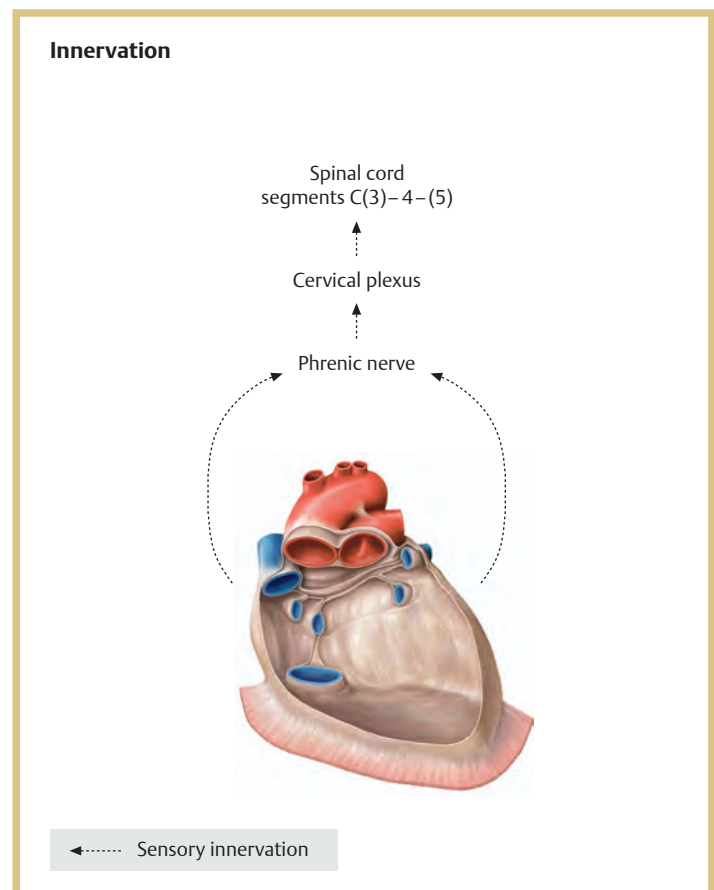

1.5 Lung and Trachea



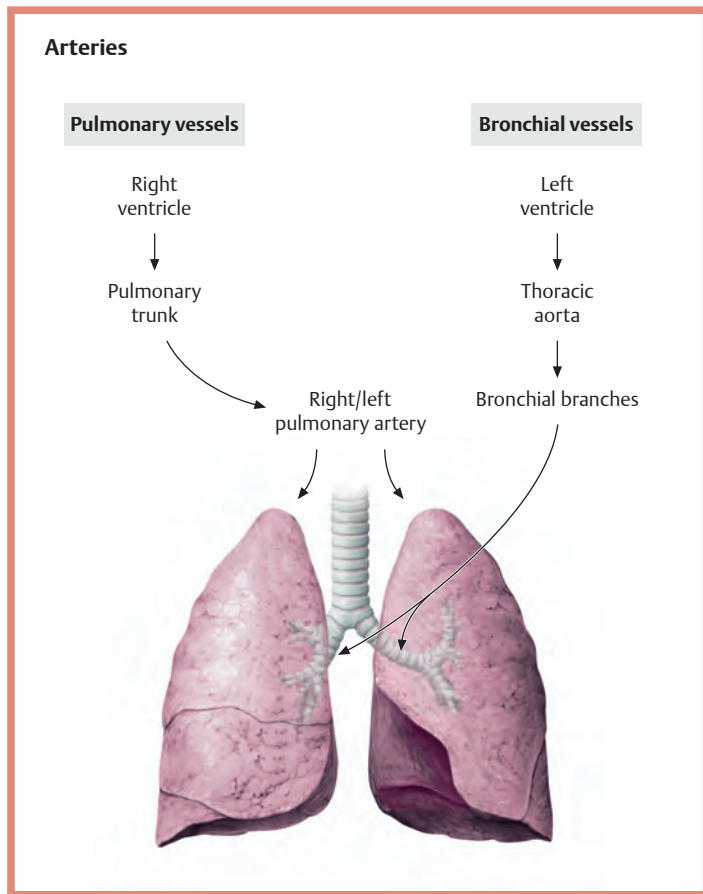

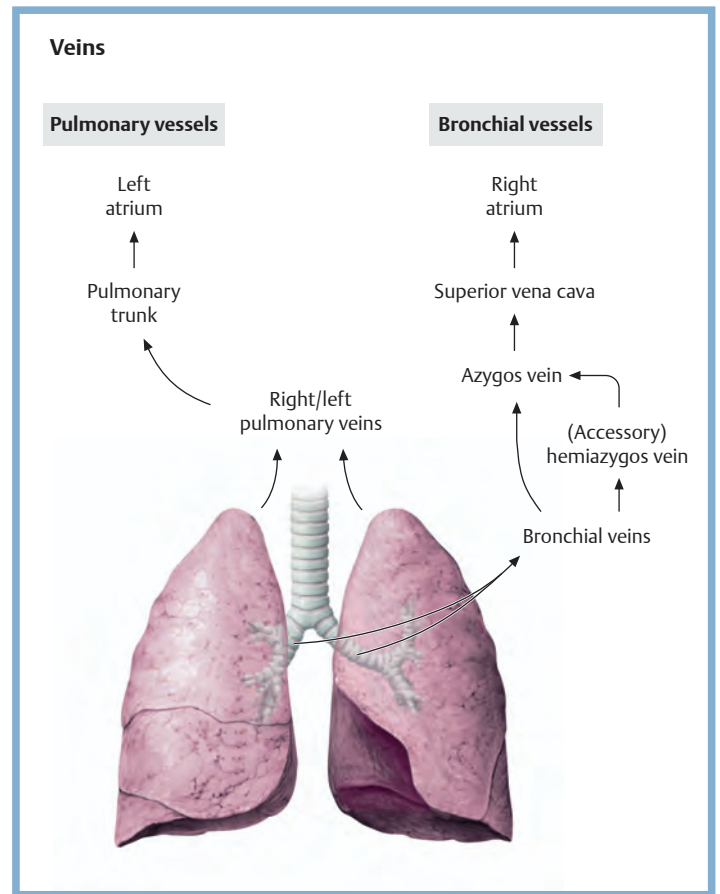

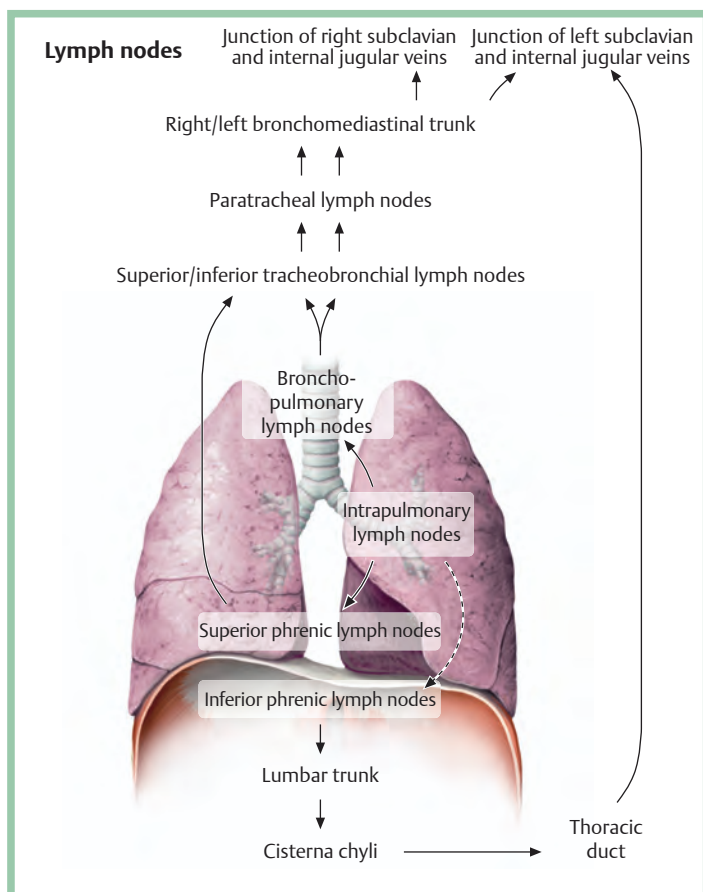

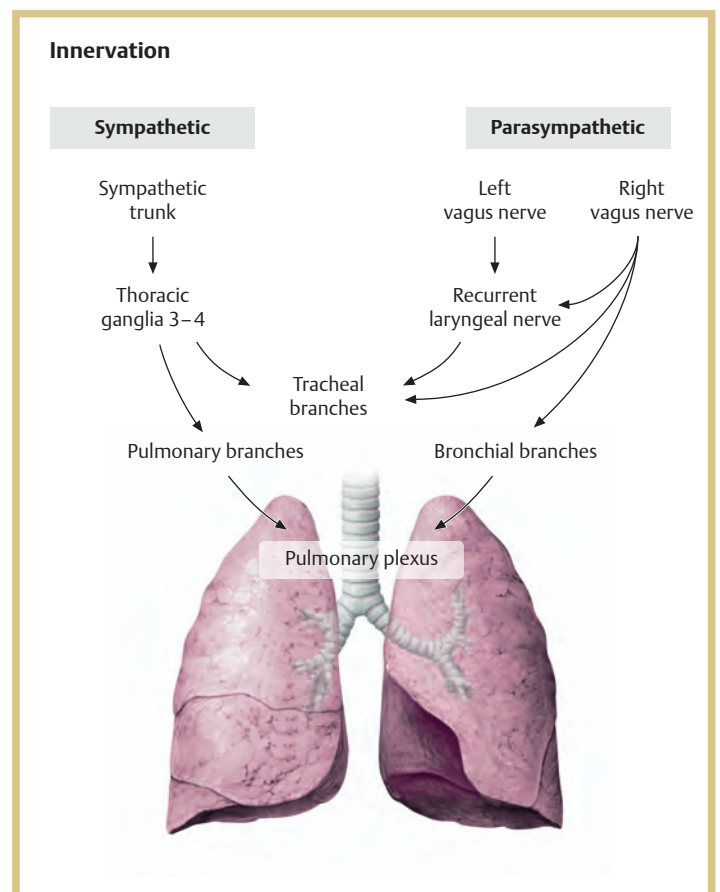

1.6 Diaphragm



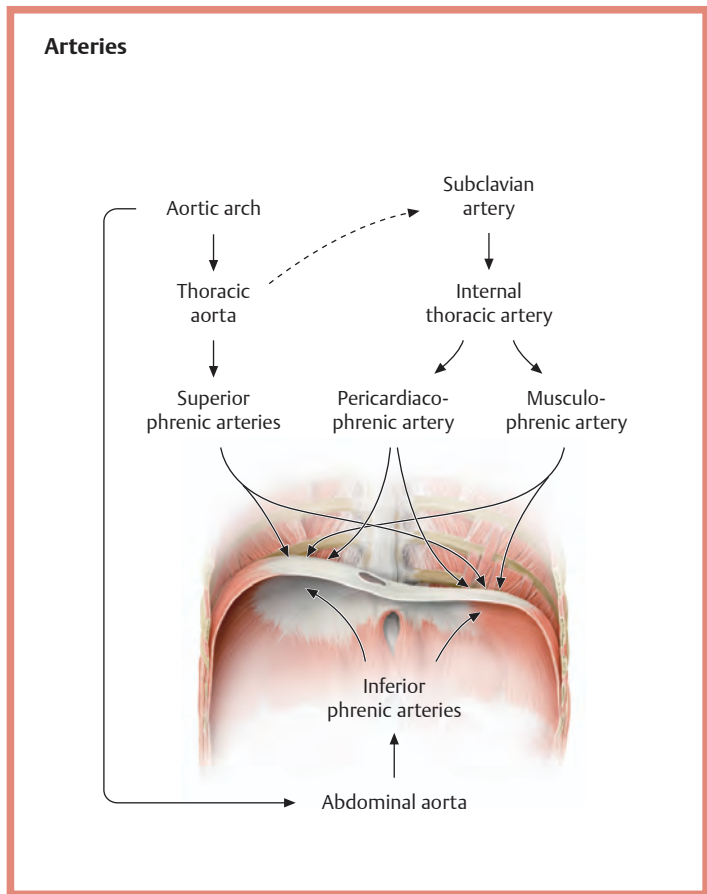

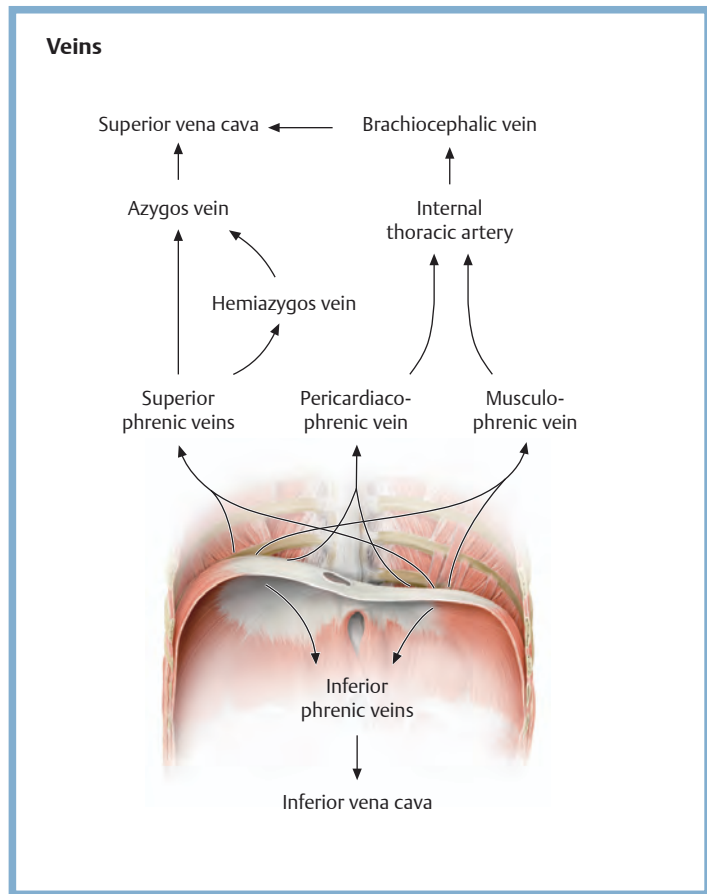

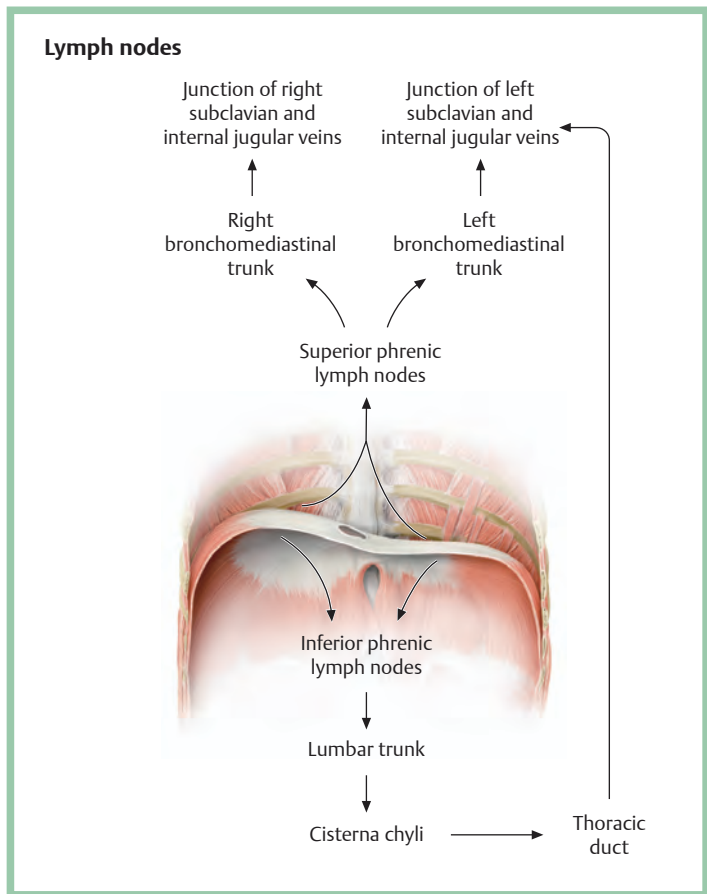

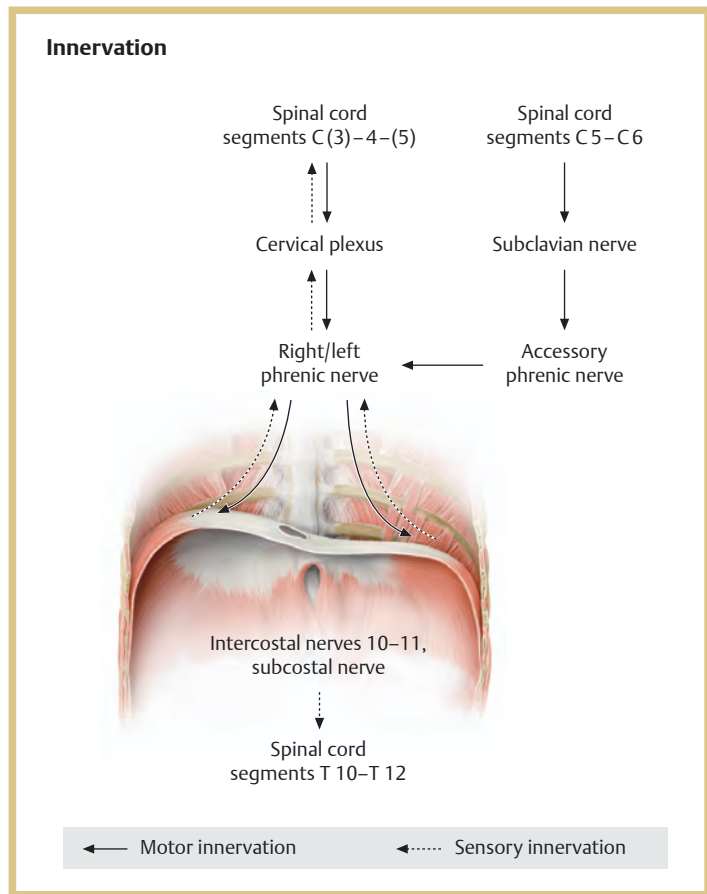

1.7 Liver, Gallbladder, and Spleen



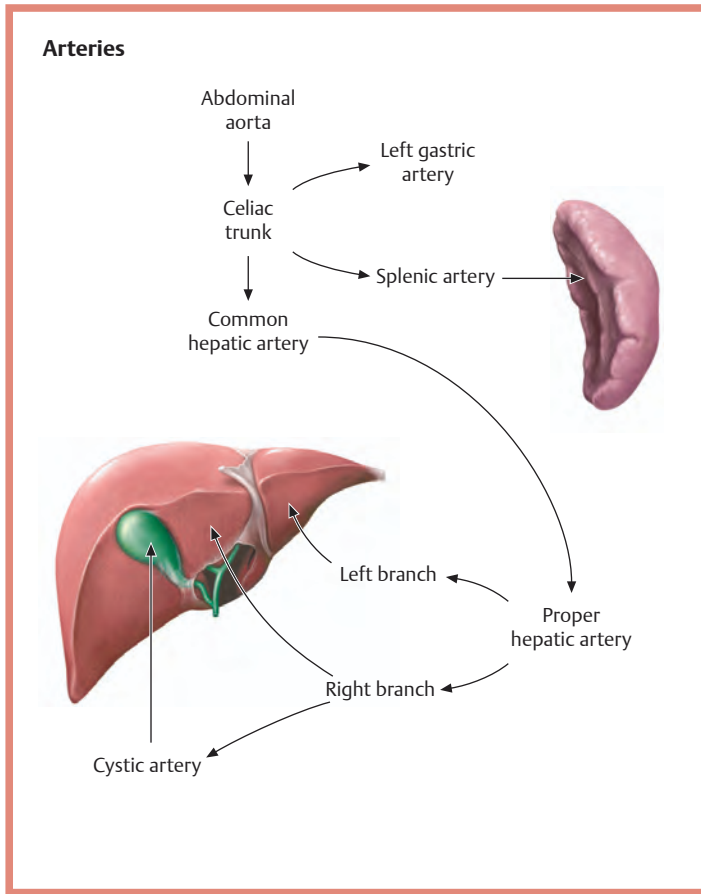

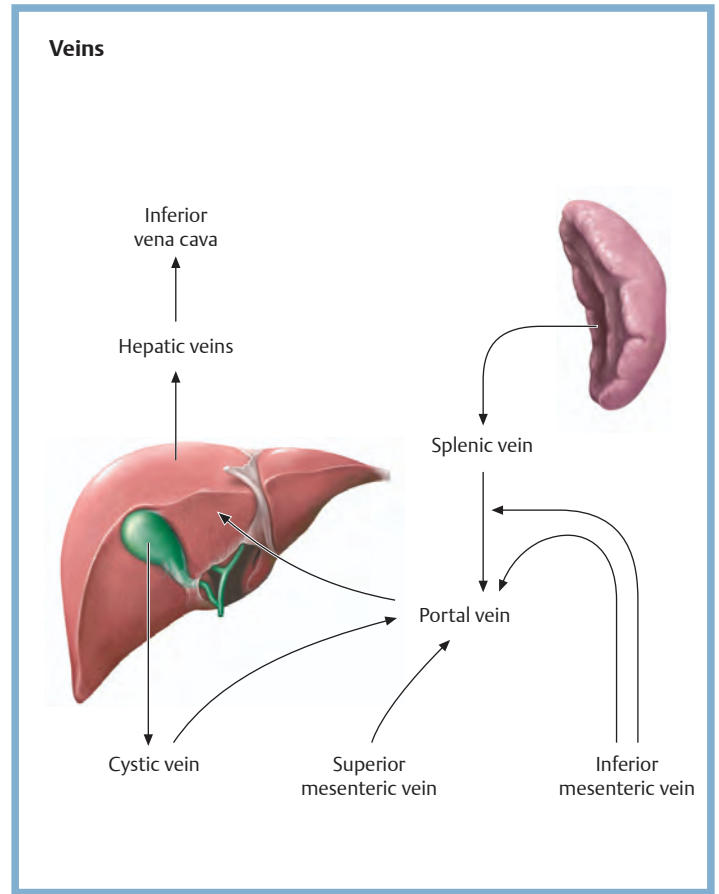

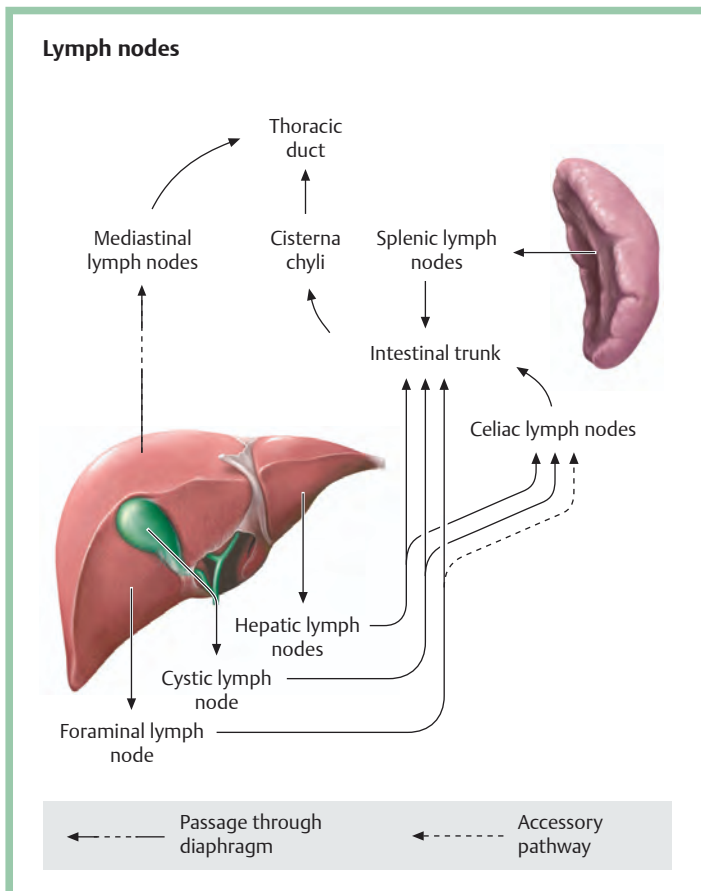

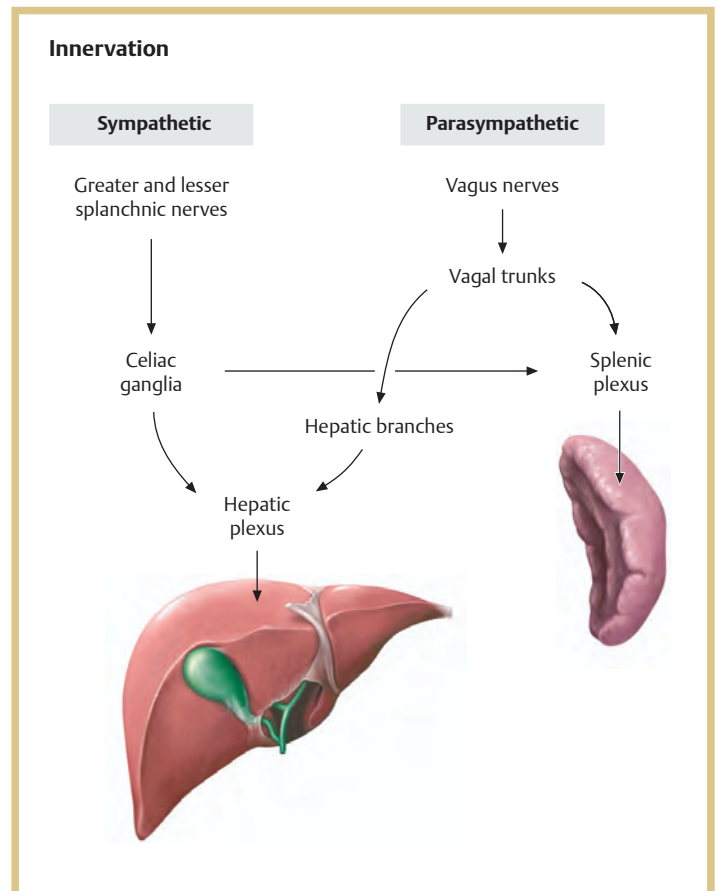

1.8 Stomach



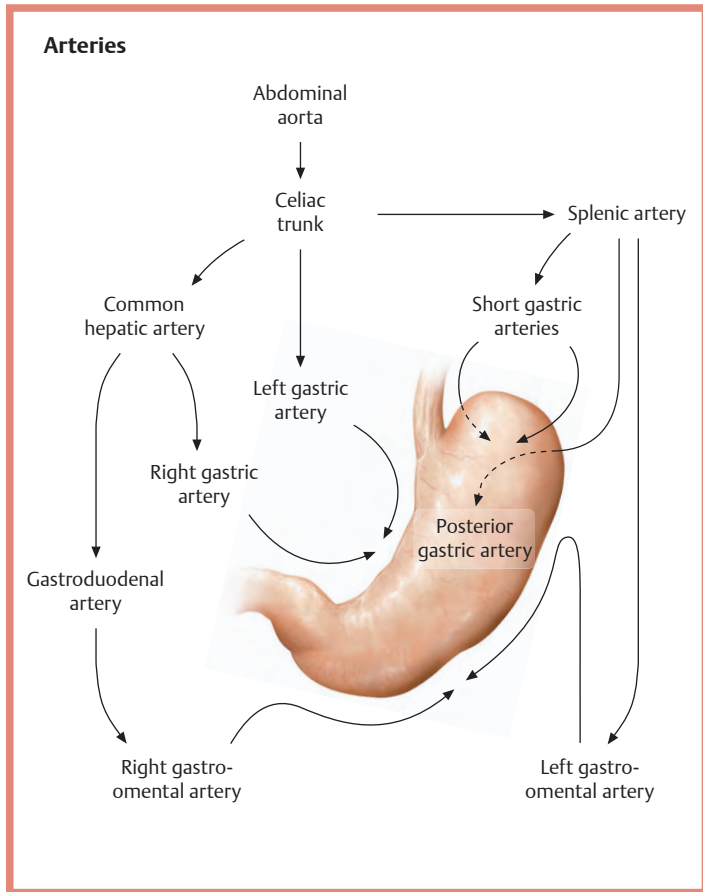

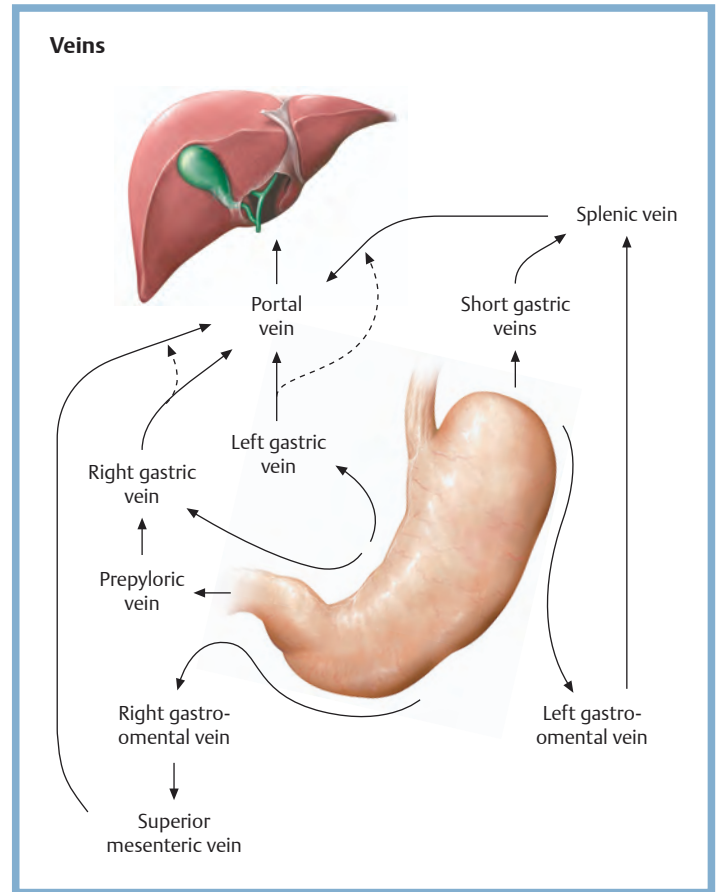

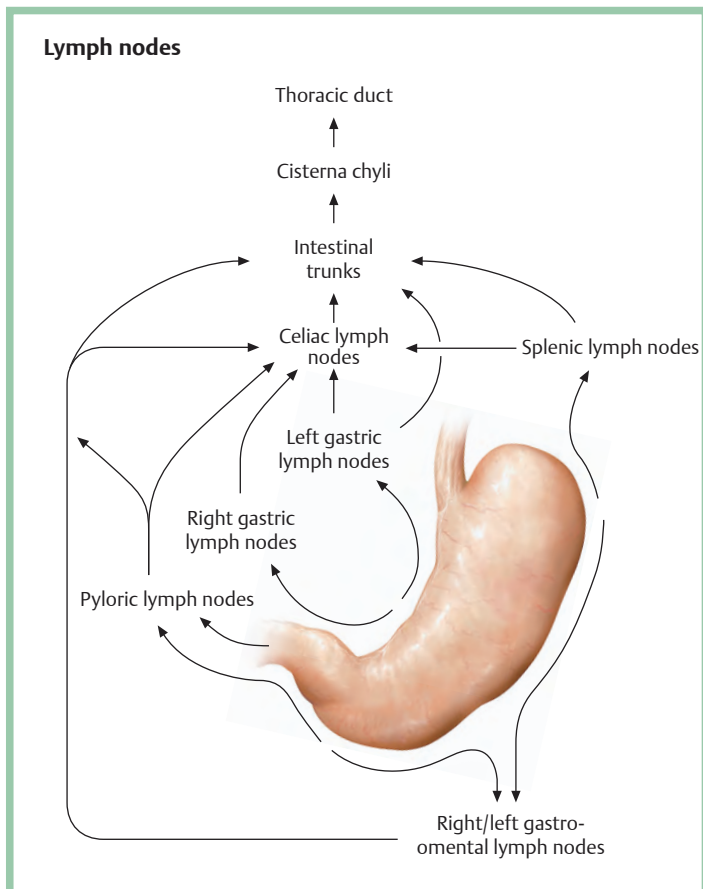

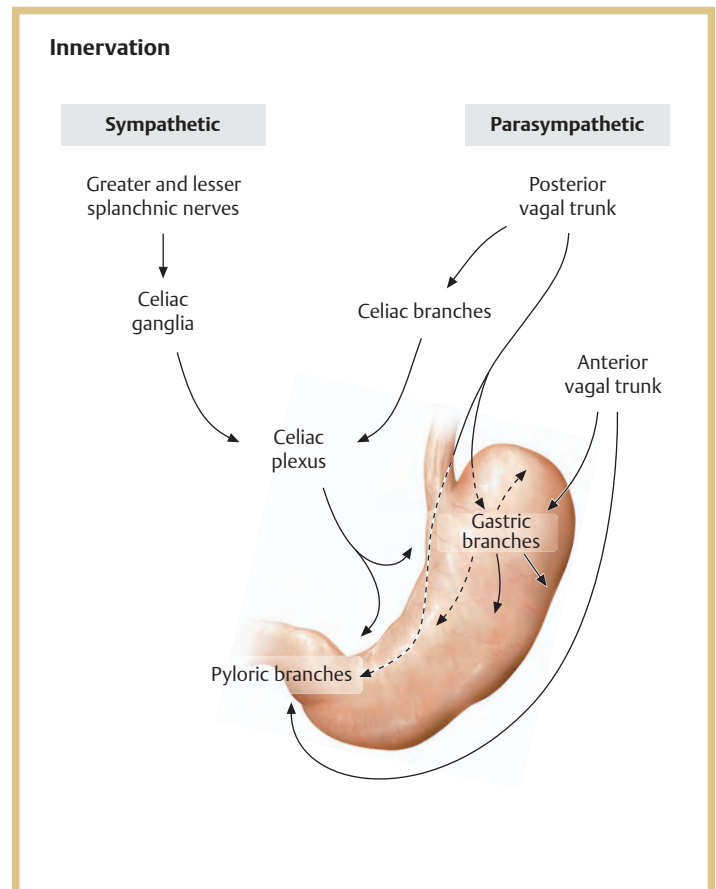

1.9 Duodenum and Pancreas



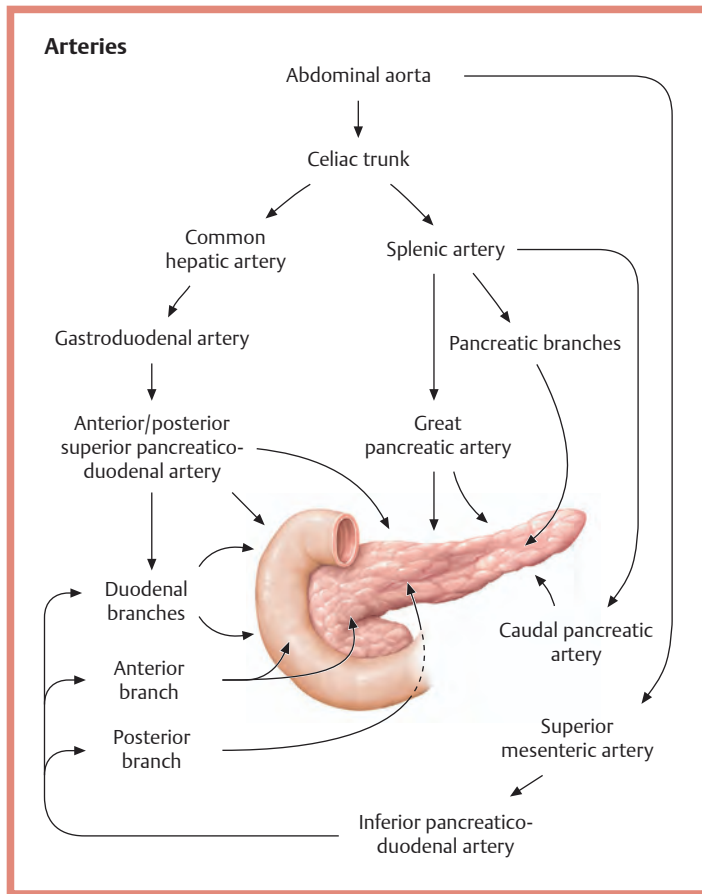

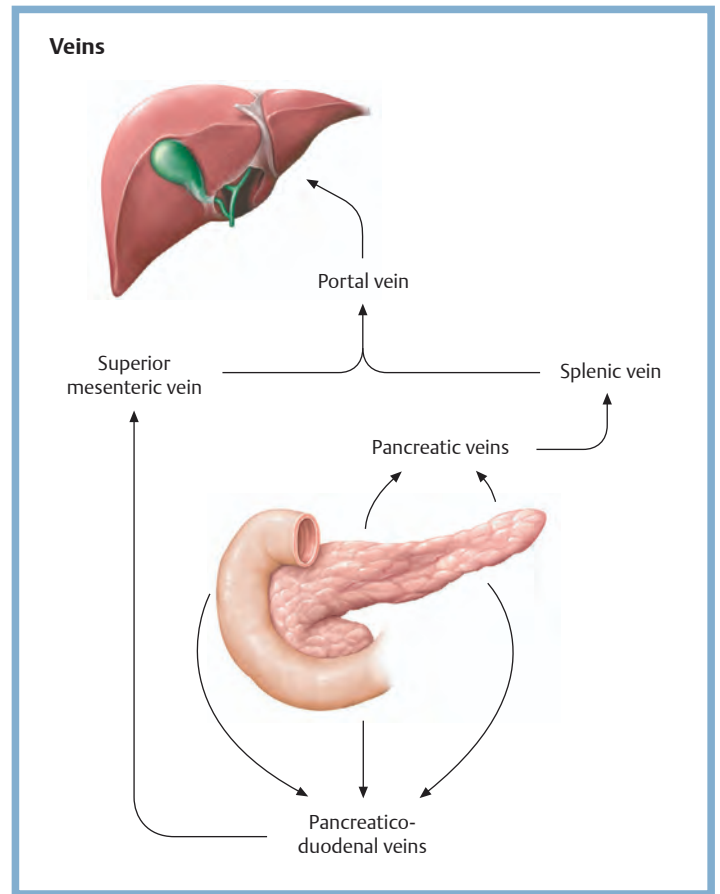

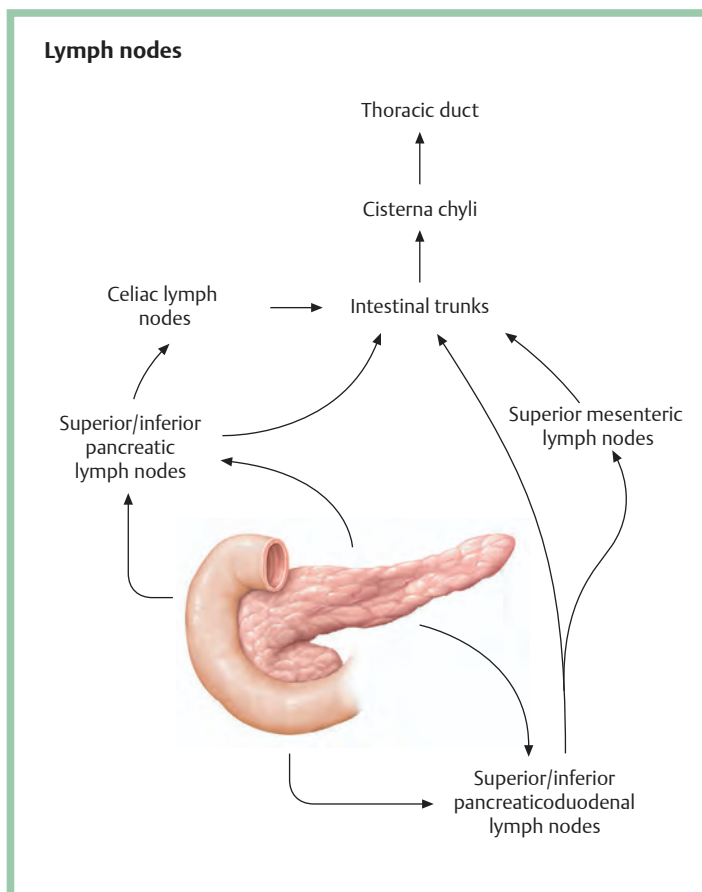

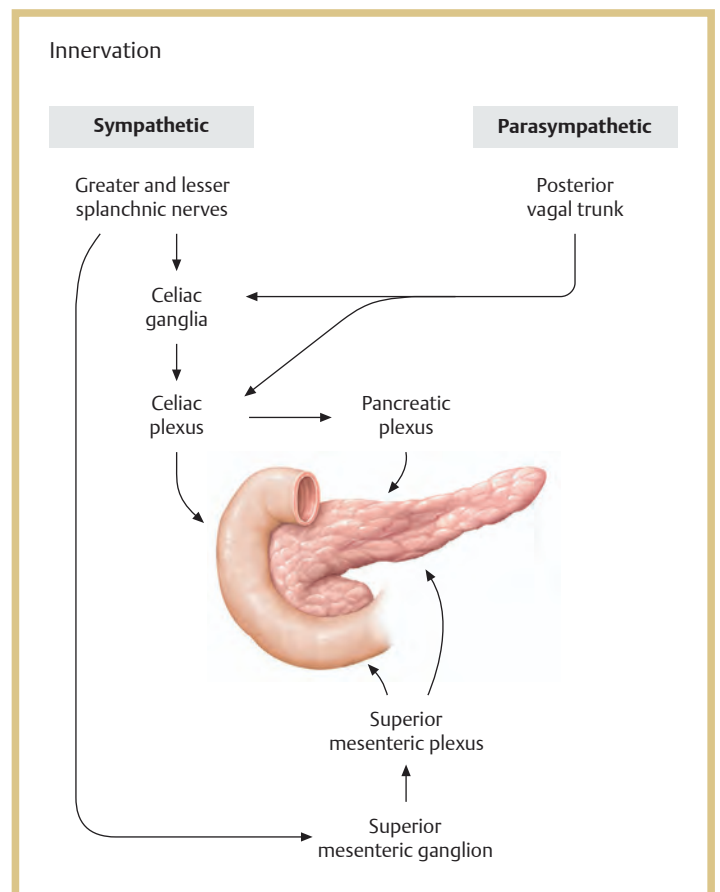

1.10 Jejunum and Ileum



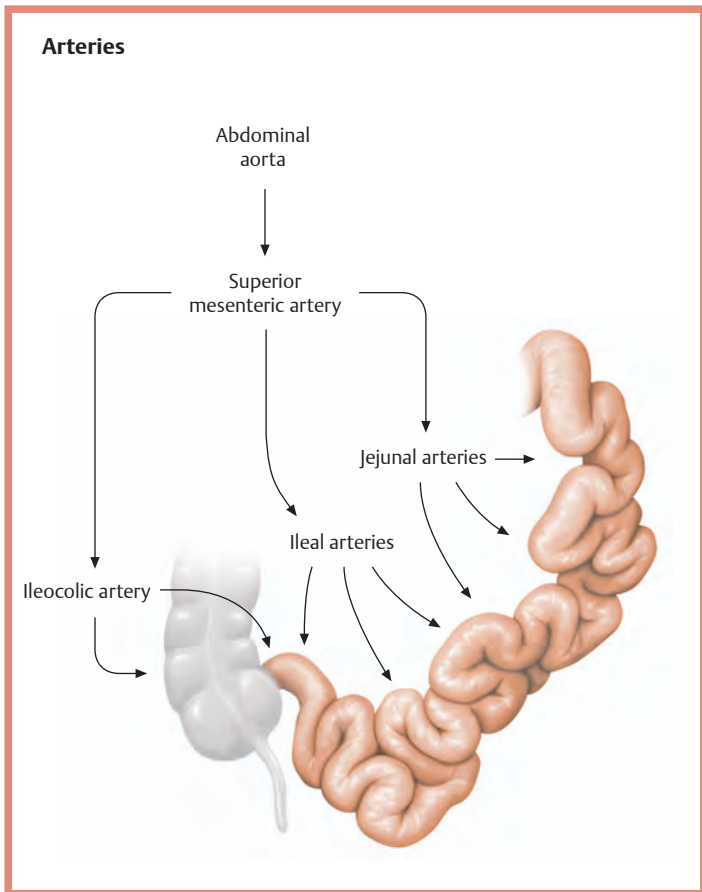

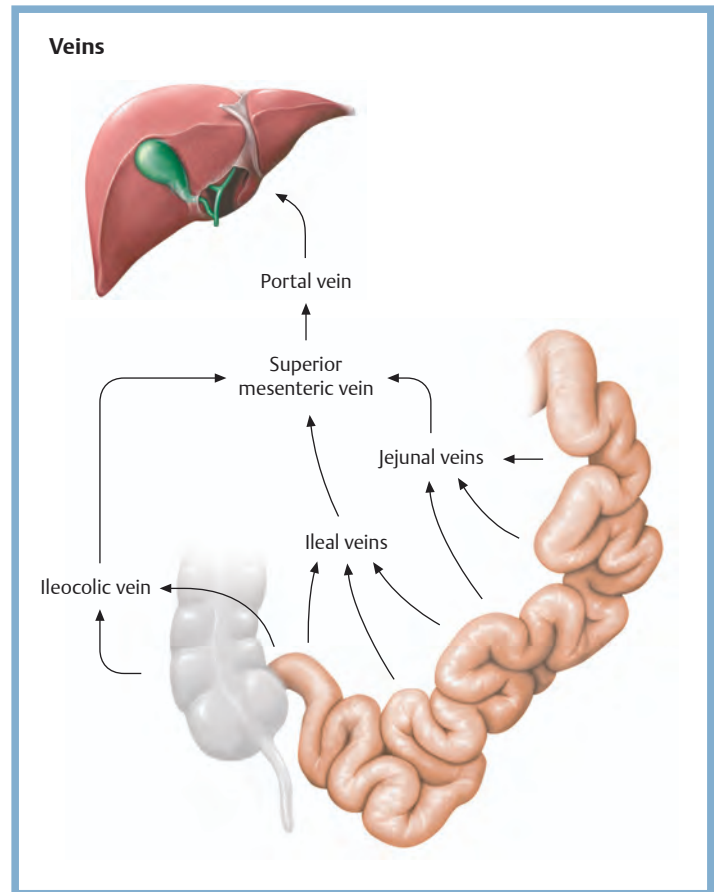

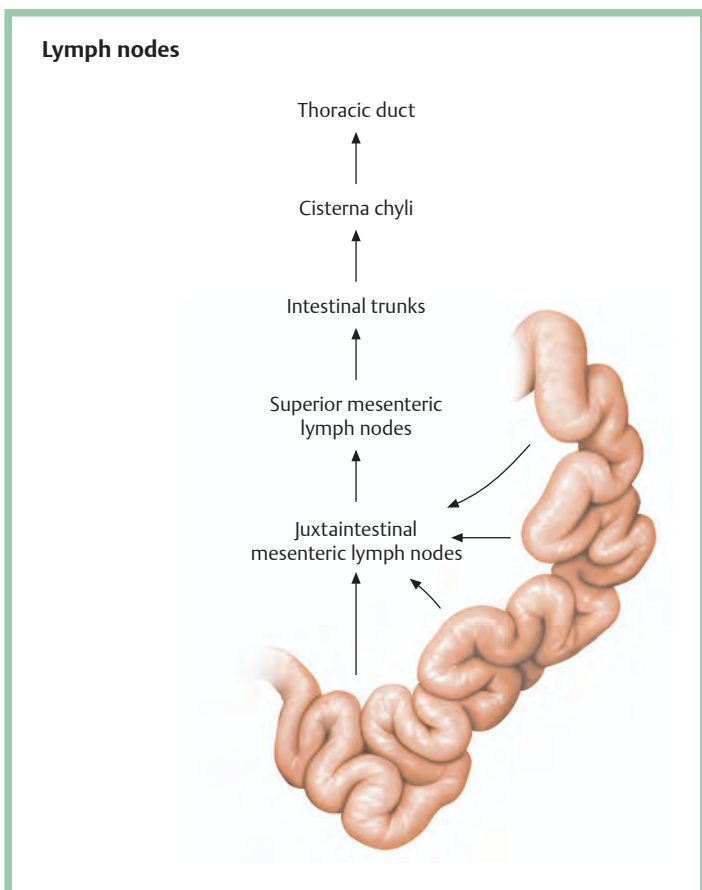

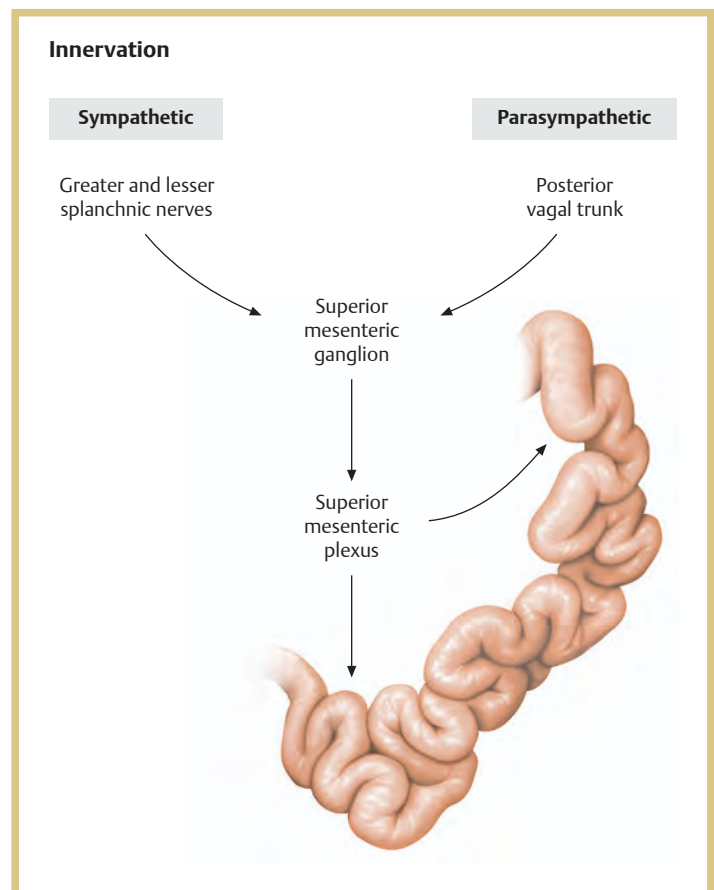

1.11 Cecum, Vermiform Appendix, Ascending and Transverse Colon



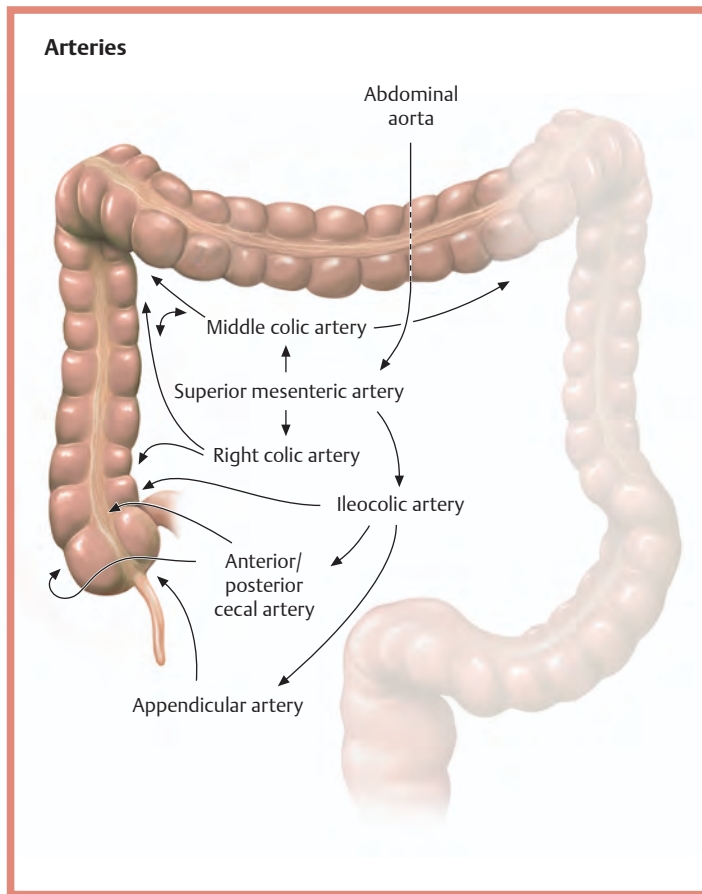

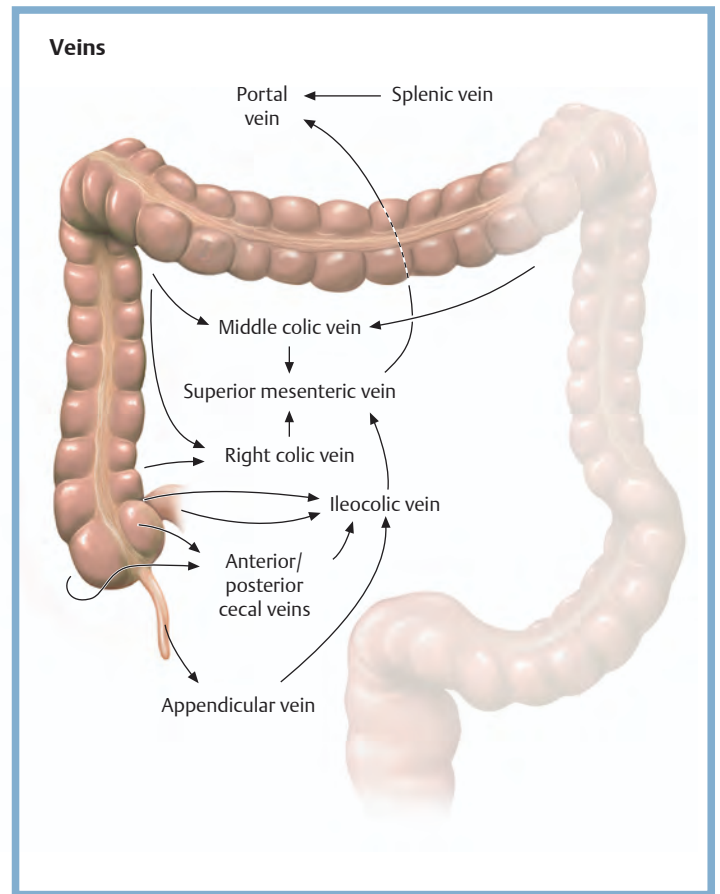

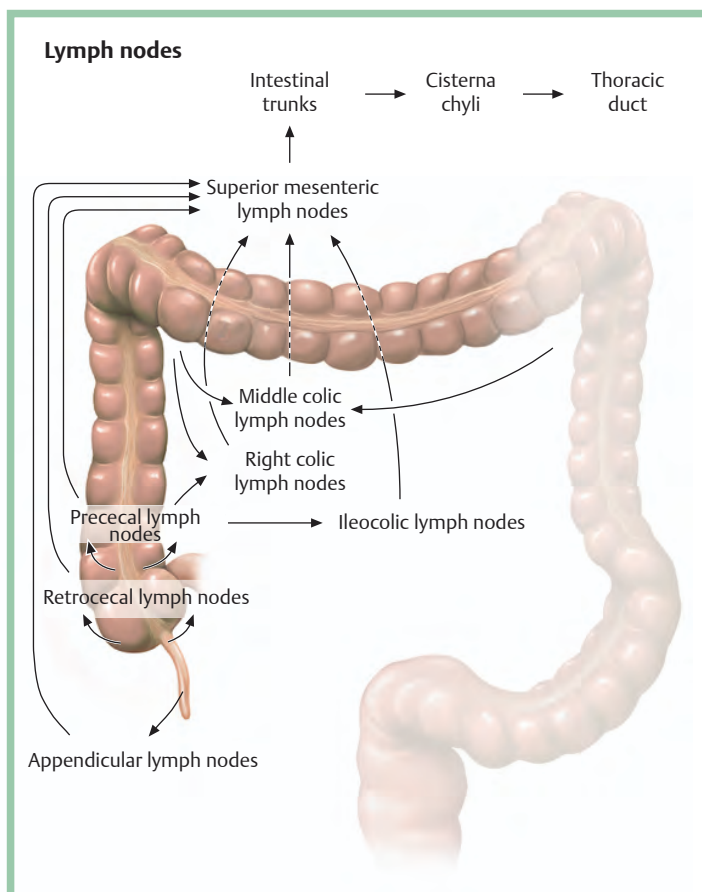

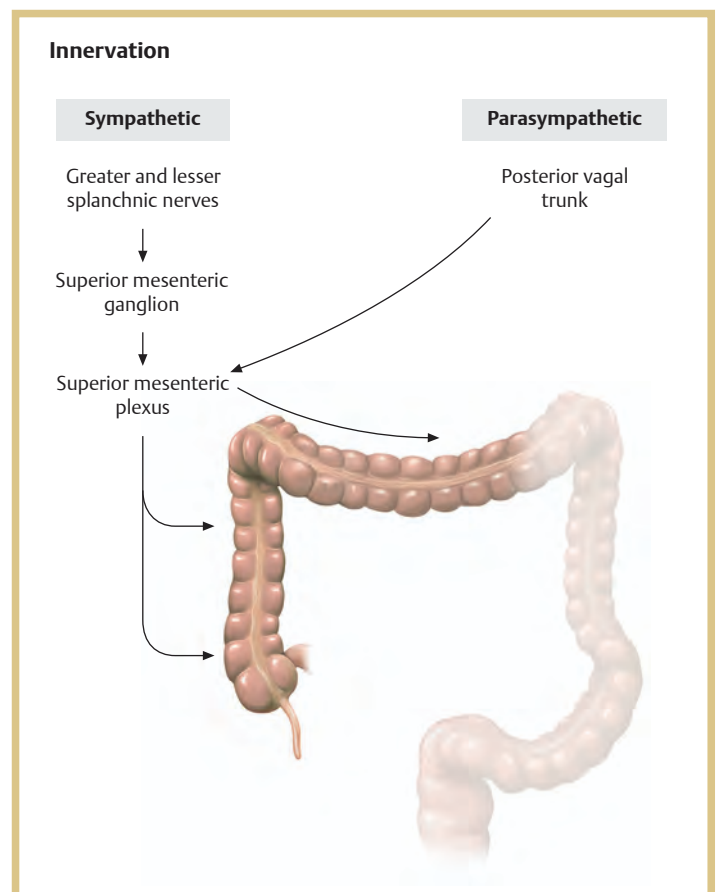

1.12 Descending Colon and Sigmoid Colon



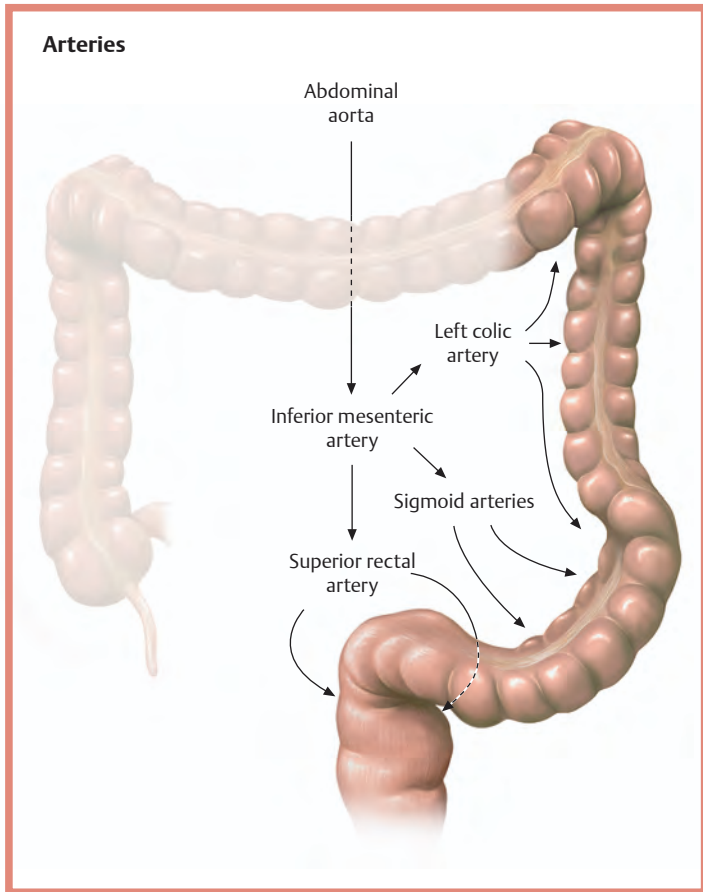

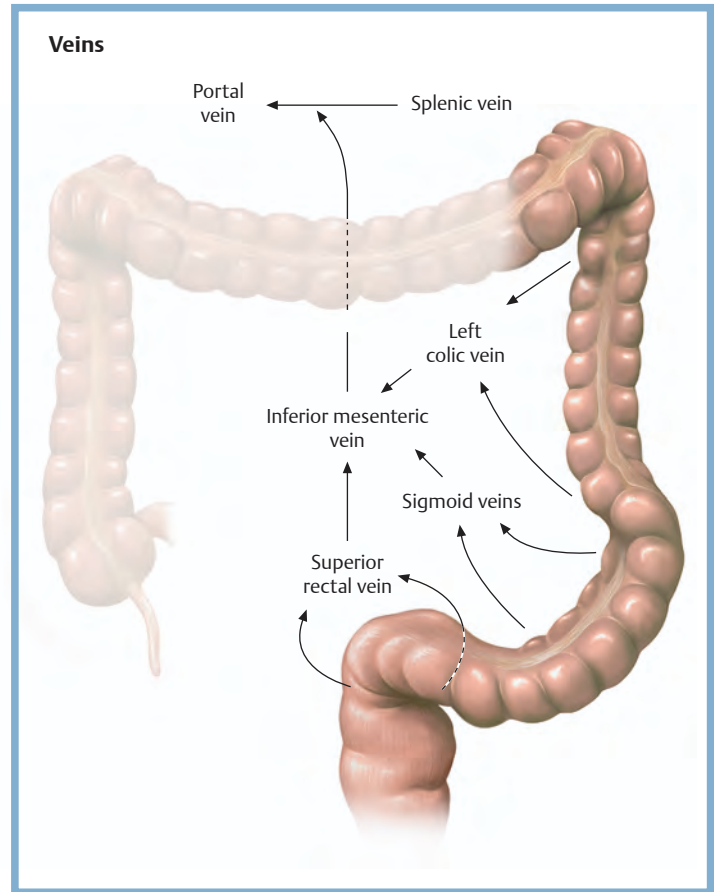

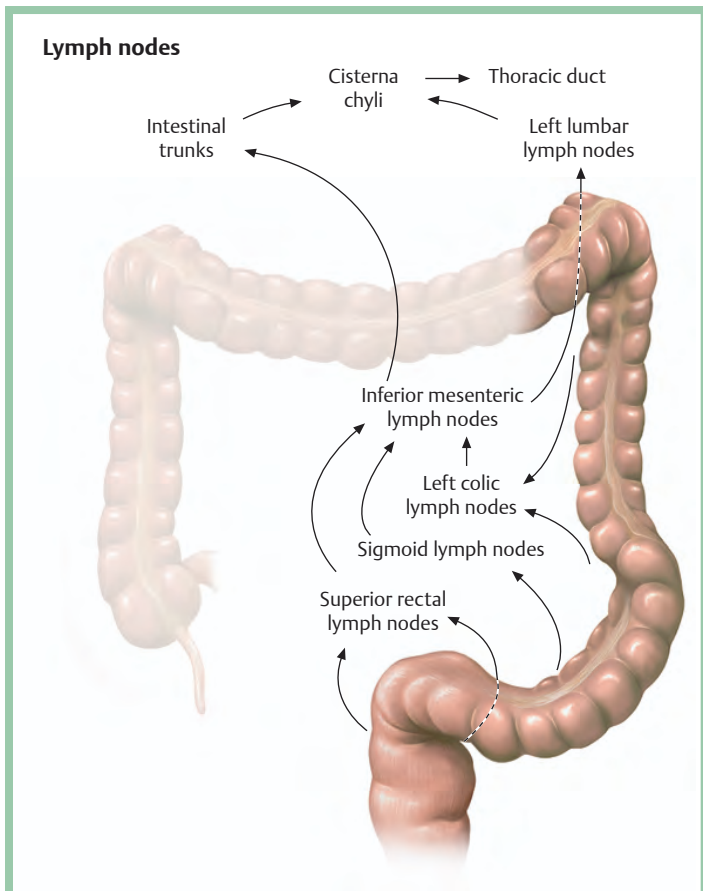

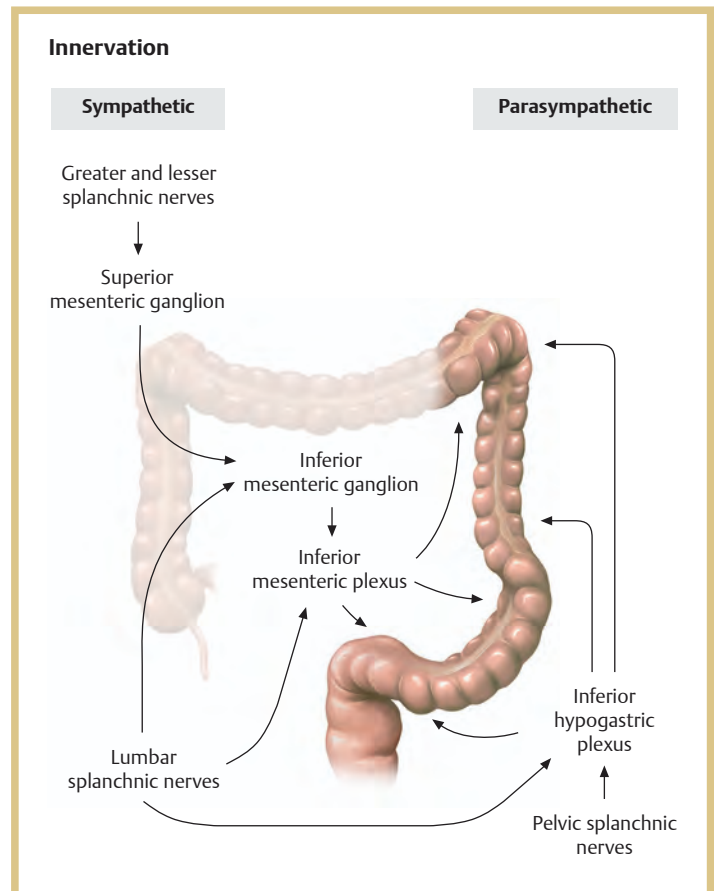

1.13 Rectum



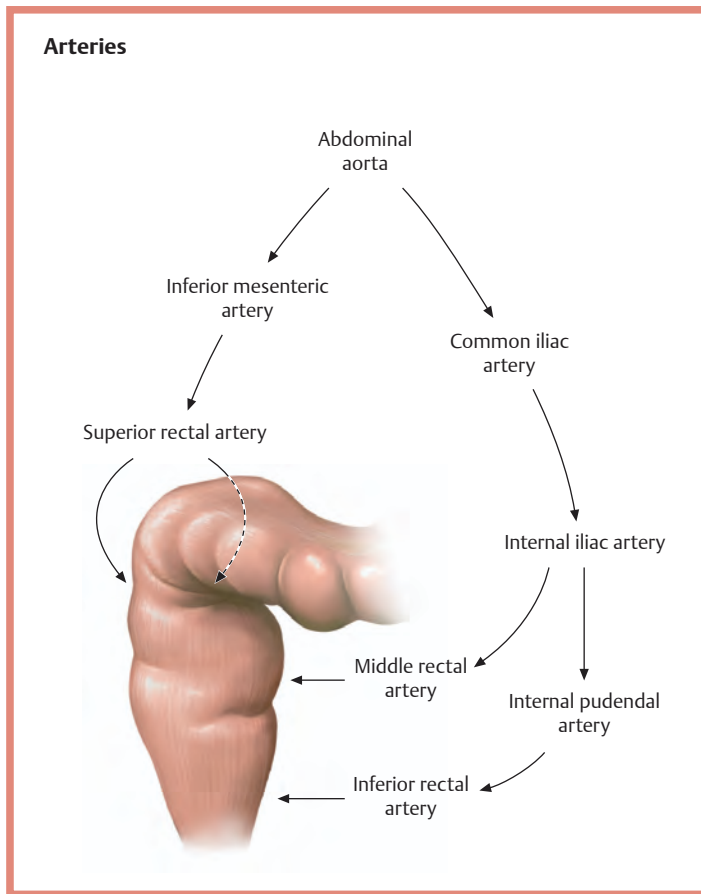

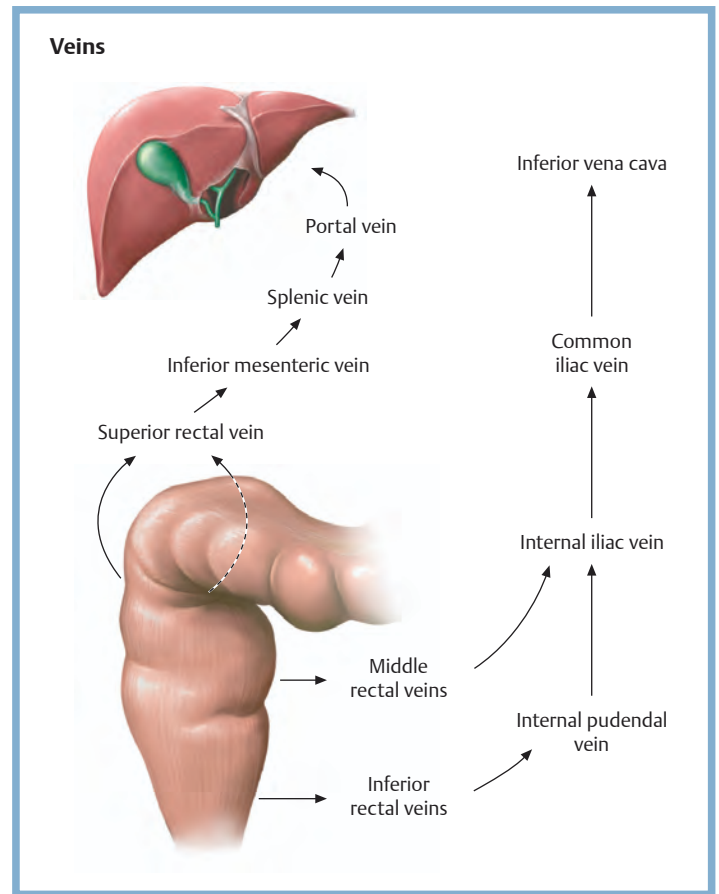

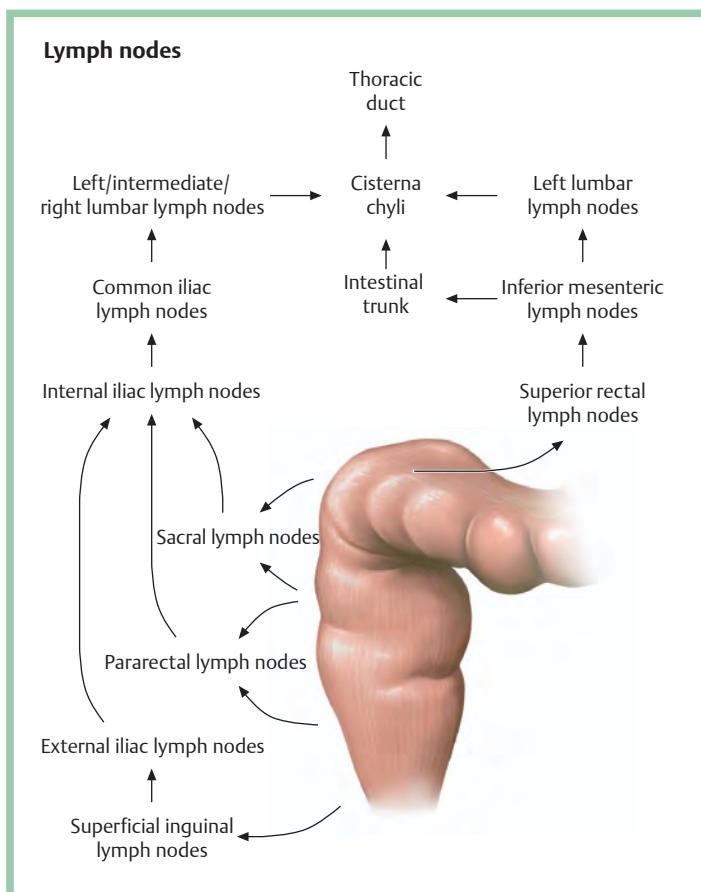

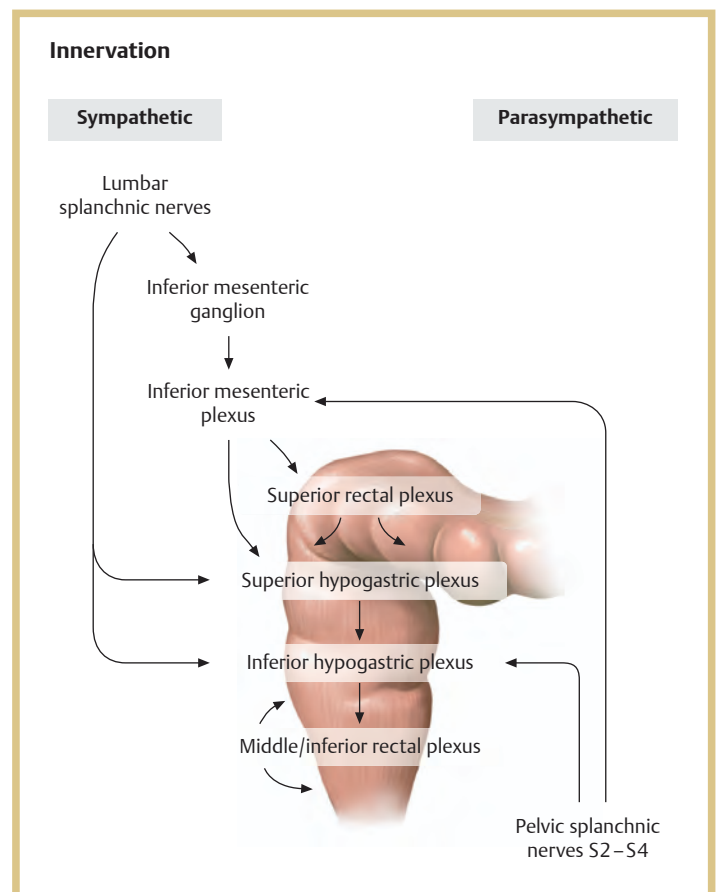

1.14 Kidney, Ureter, and Suprarenal Gland



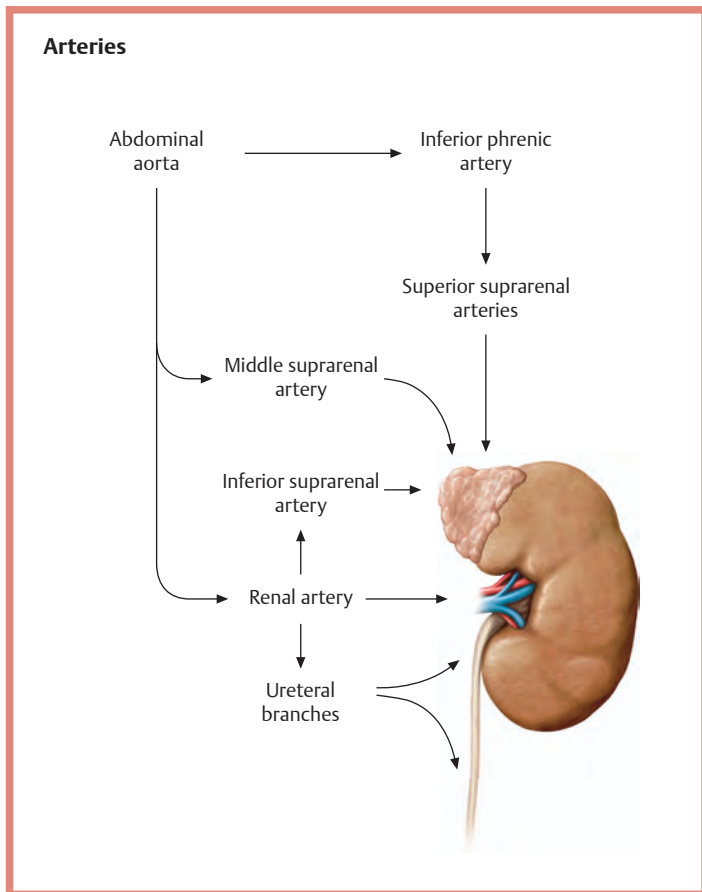

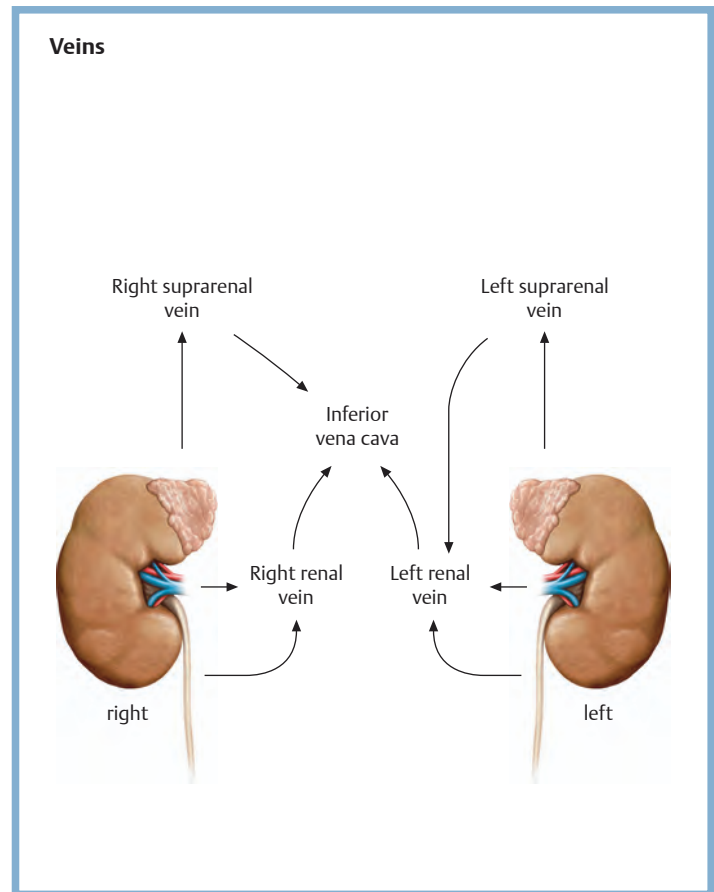

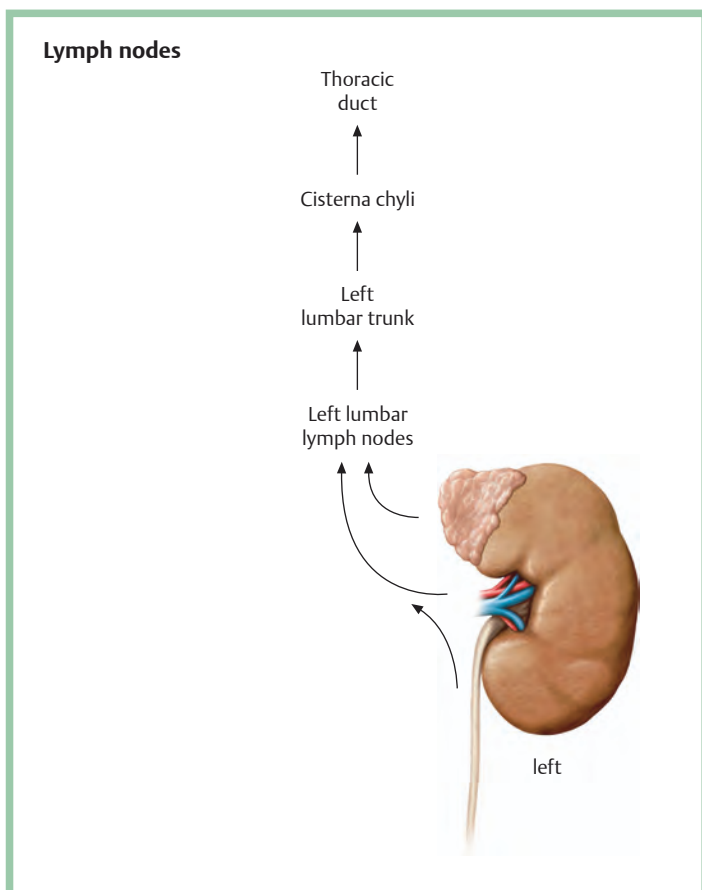

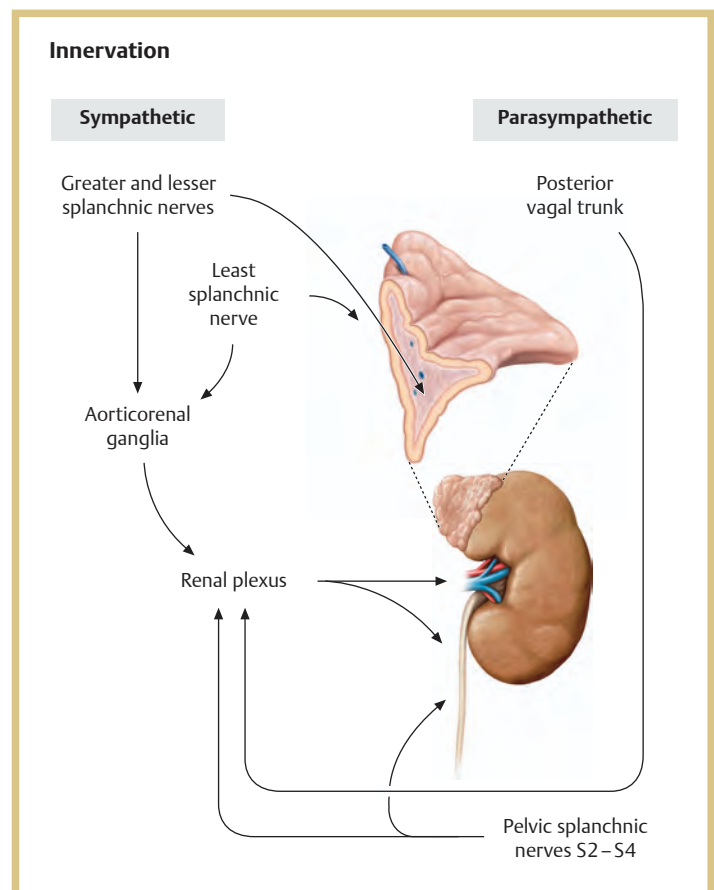

1.15 Urinary Bladder, Prostate, and Seminal Vesicle



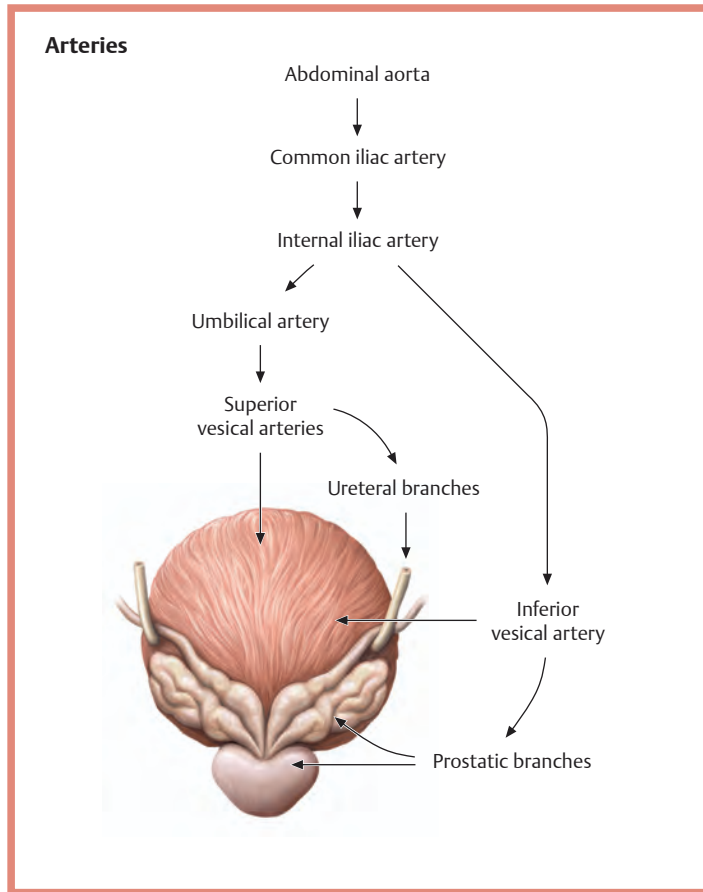

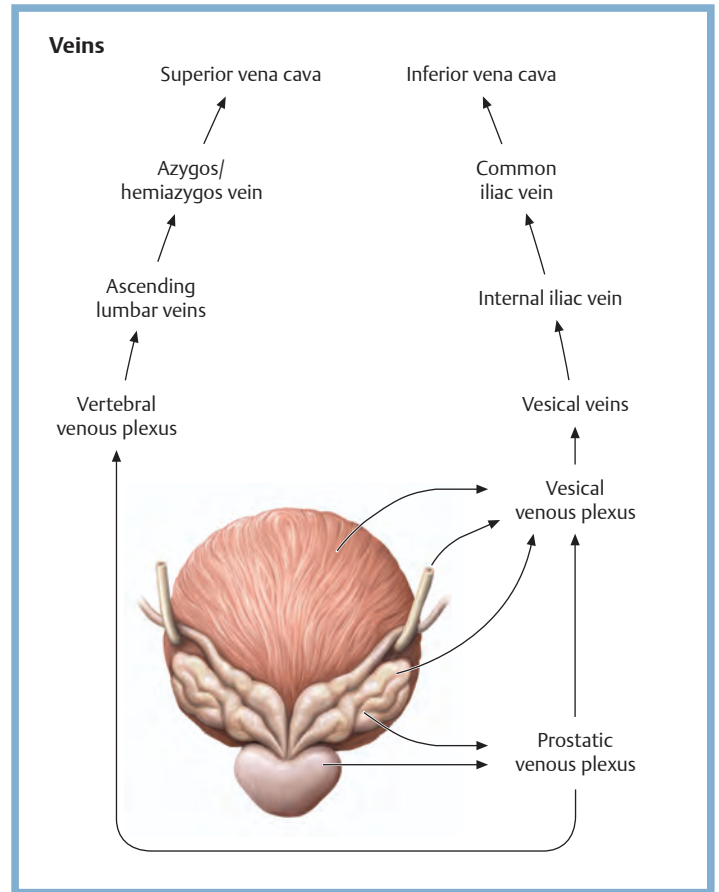

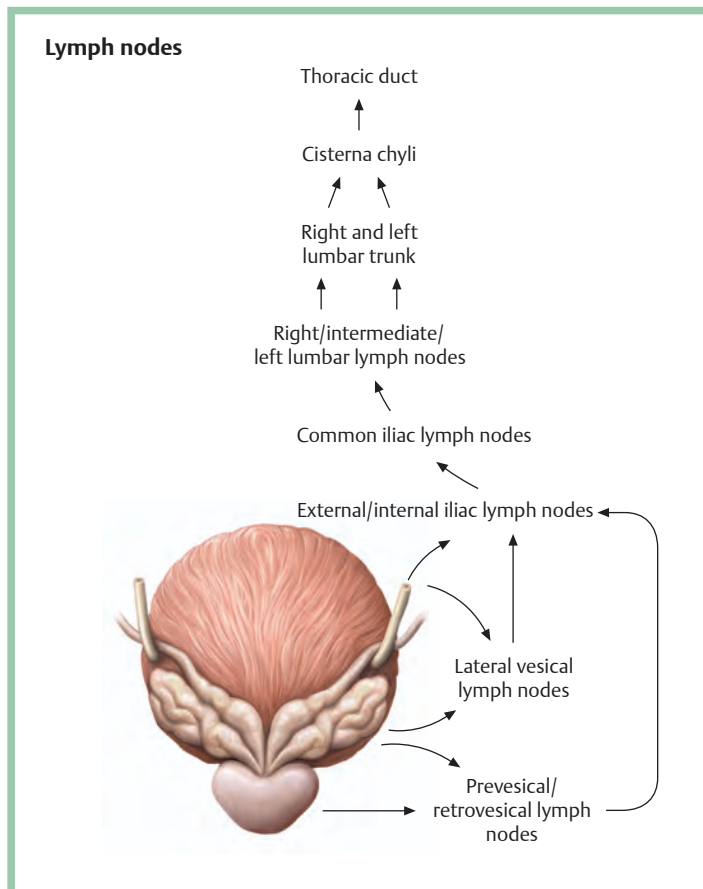

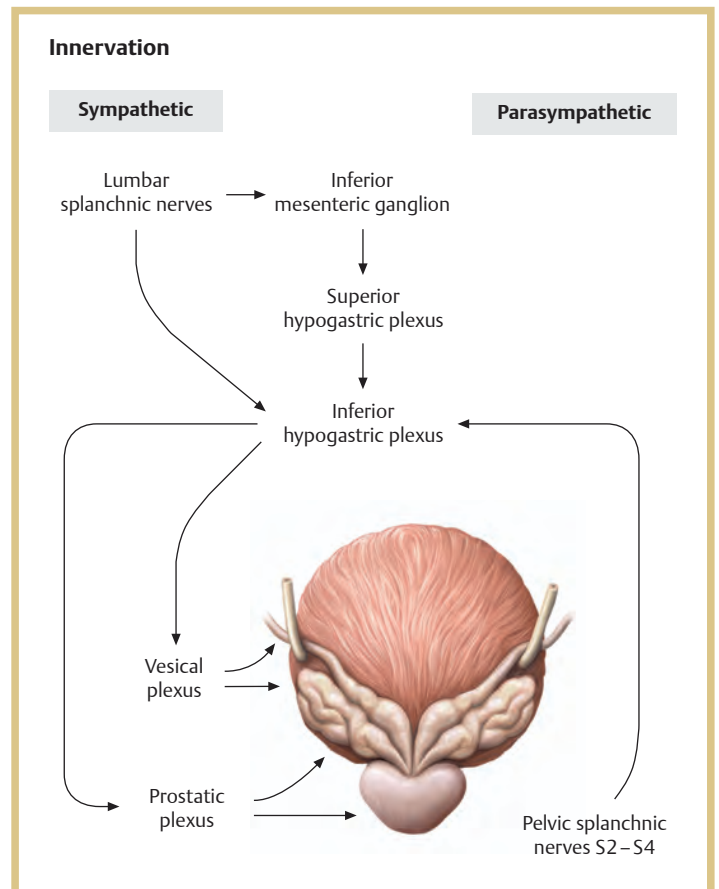

1.16 Testis, Epididymis, and Ductus Deferens



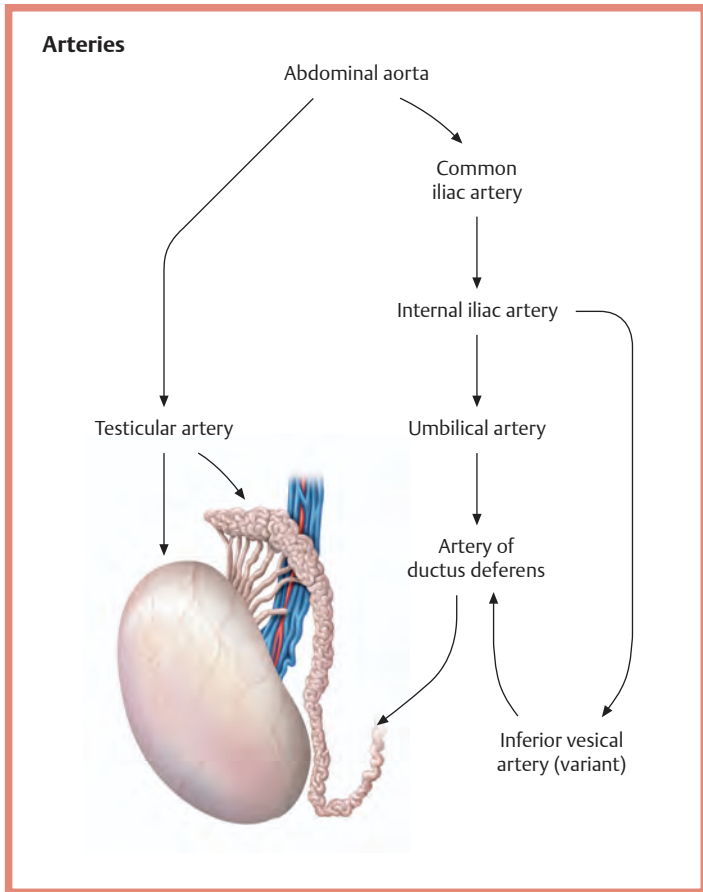

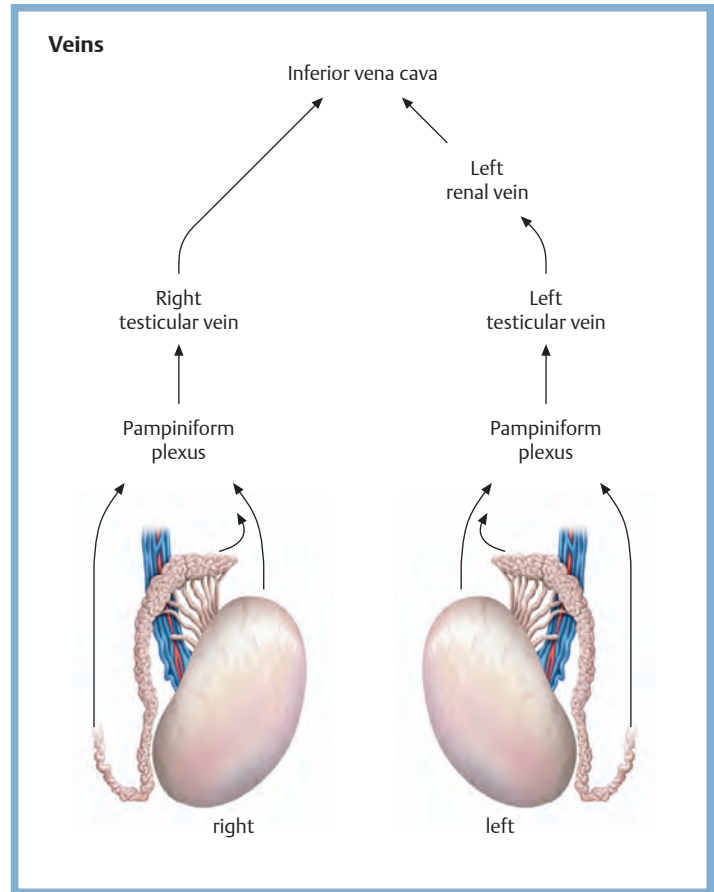

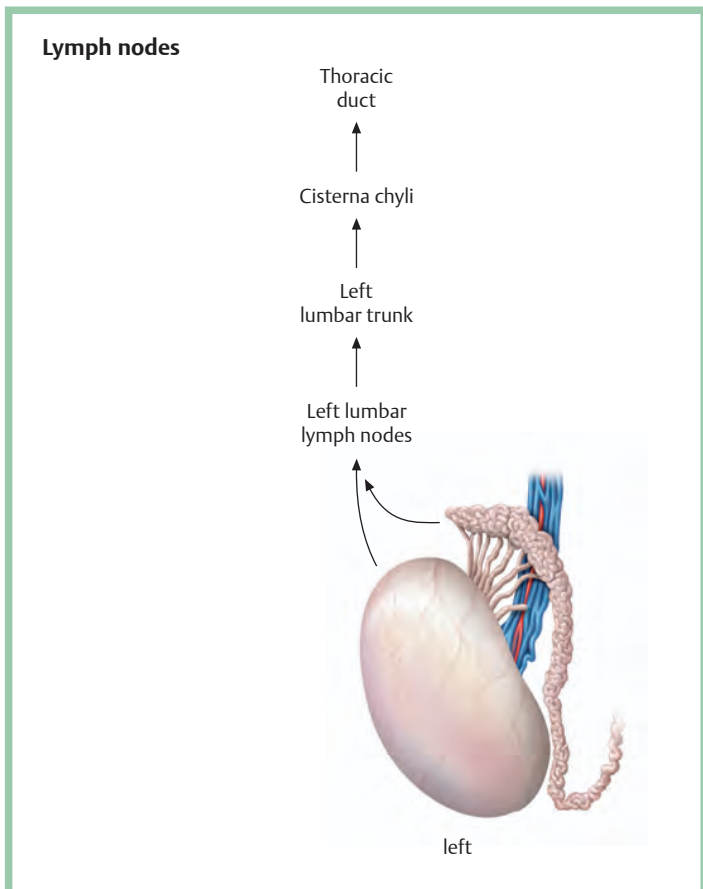

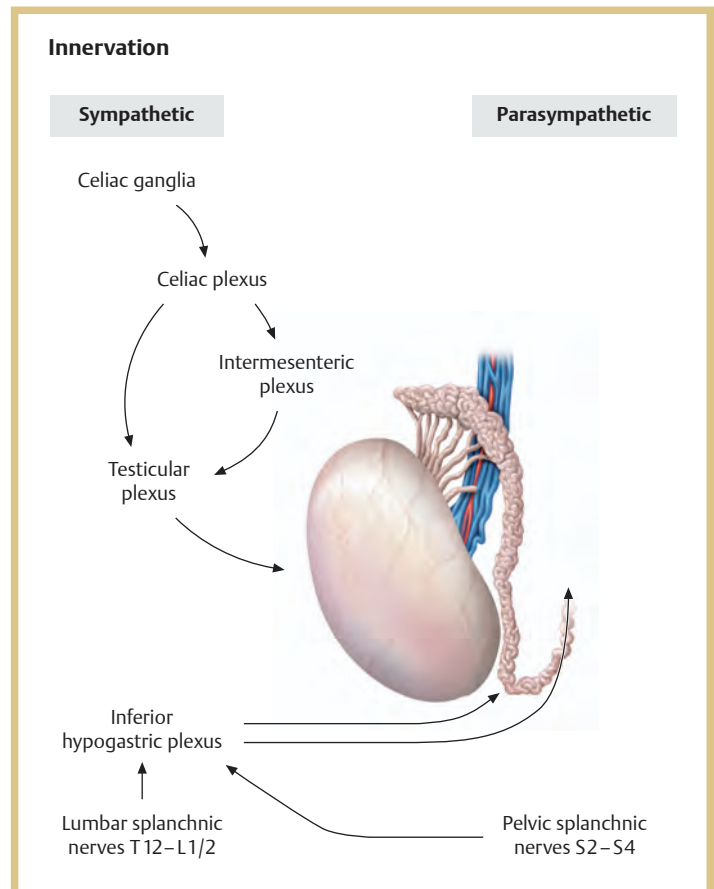

1.17 Uterus, Uterine Tube, and Vagina



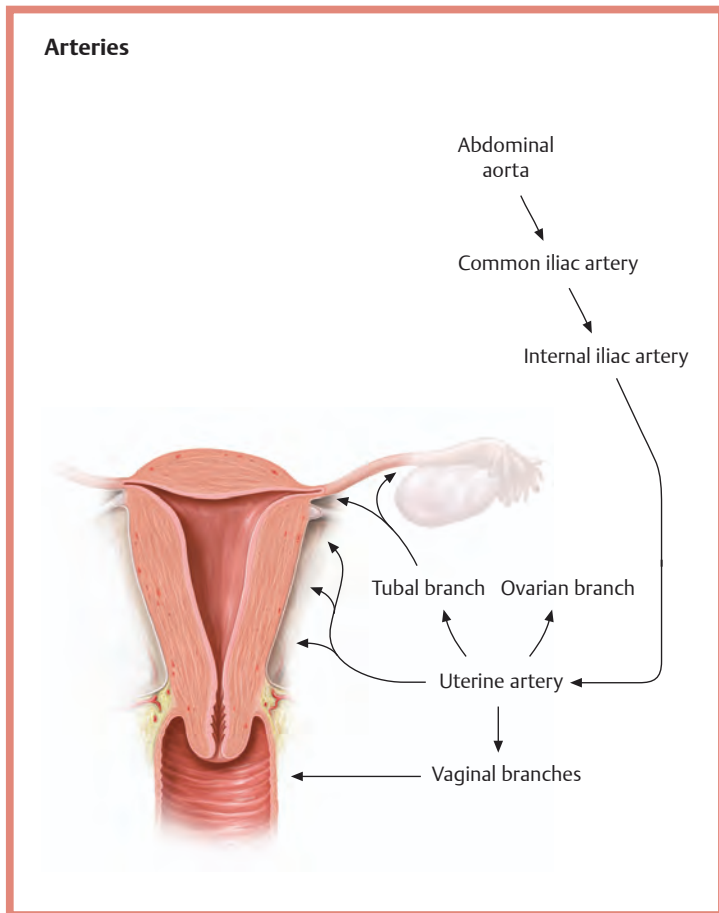

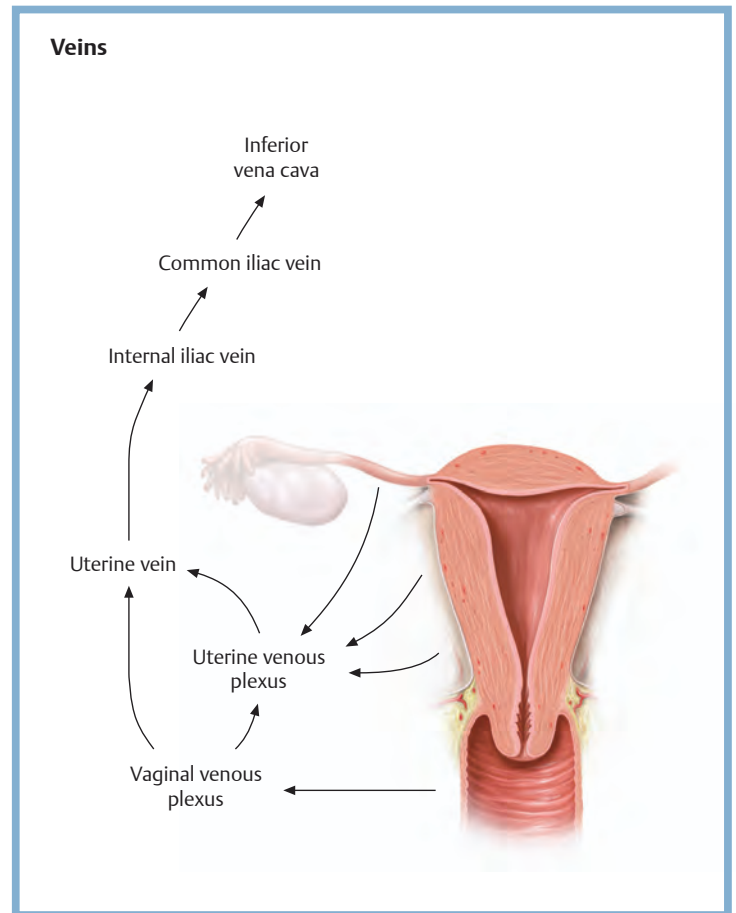

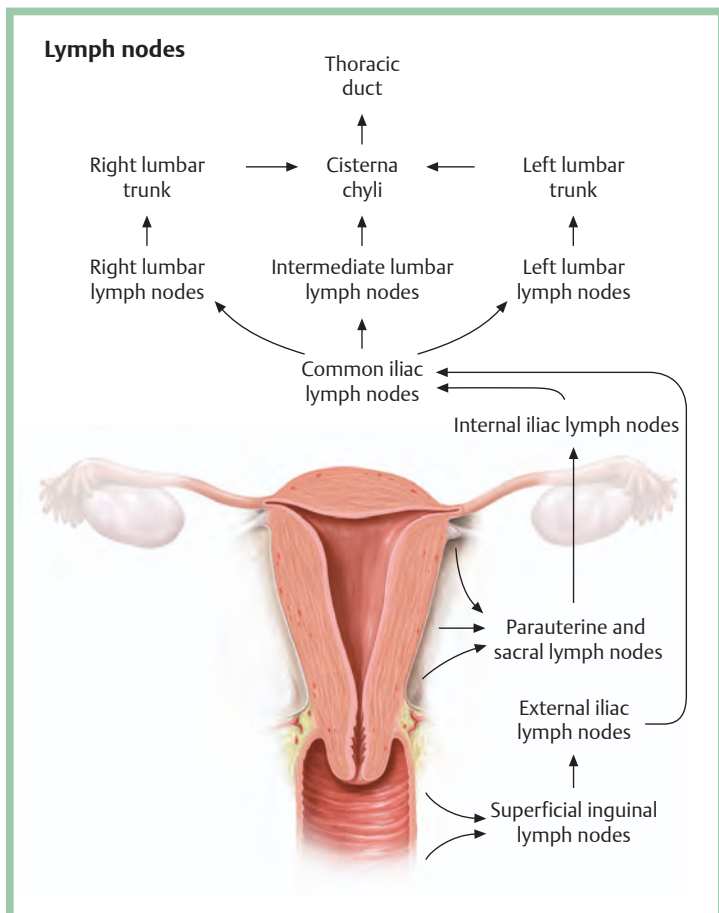

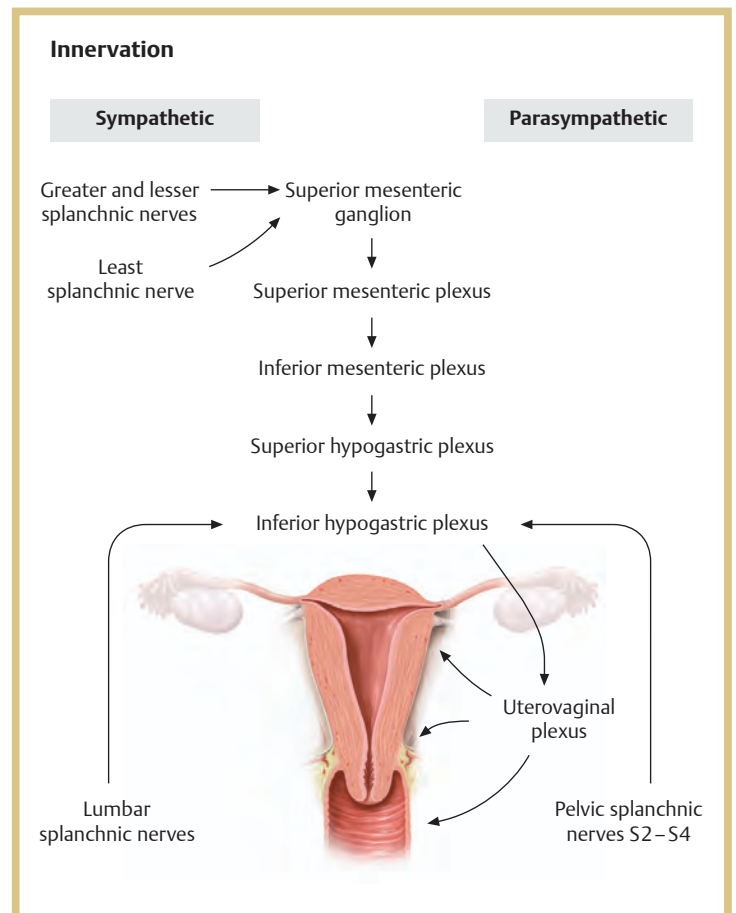

1.18 Uterine Tube and Ovary

